World Journal of *Gastroenterology*

World J Gastroenterol 2022 September 14; 28(34): 4929-5092





Published by Baishideng Publishing Group Inc

JG

World Journal of Gastroenterology

Contents

Weekly Volume 28 Number 34 September 14, 2022

REVIEW

4929 Therapeutic strategies for post-transplant recurrence of hepatocellular carcinoma

Sposito C, Citterio D, Virdis M, Battiston C, Droz Dit Busset M, Flores M, Mazzaferro V

MINIREVIEWS

4943 Diagnosis, treatment, and current concepts in the endoscopic management of gastroenteropancreatic neuroendocrine neoplasms

Iabichino G, Di Leo M, Arena M, Rubis Passoni GG, Morandi E, Turpini F, Viaggi P, Luigiano C, De Luca L

4959 Efficacy of cytapheresis in patients with ulcerative colitis showing insufficient or lost response to biologic therapy

Iizuka M, Etou T, Sagara S

ORIGINAL ARTICLE

Basic Study

Long noncoding RNA ZNFX1-AS1 promotes the invasion and proliferation of gastric cancer cells by 4973 regulating LIN28 and CAPR1N1

Zhuo ZL, Xian HP, Sun YJ, Long Y, Liu C, Liang B, Zhao XT

4993 Oxidized low-density lipoprotein stimulates CD206 positive macrophages upregulating CD44 and CD133 expression in colorectal cancer with high-fat diet Zheng SM, Chen H, Sha WH, Chen XF, Yin JB, Zhu XB, Zheng ZW, Ma J

5007 Ji-Chuan decoction ameliorates slow transit constipation via regulation of intestinal glial cell apoptosis Wang XM, Lv LX, Qin YS, Zhang YZ, Yang N, Wu S, Xia XW, Yang H, Xu H, Liu Y, Ding WJ

Retrospective Cohort Study

5023 Pregnancy and fetal outcomes of chronic hepatitis C mothers with viremia in China Pan CQ, Zhu BS, Xu JP, Li JX, Sun LJ, Tian HX, Zhang XH, Li SW, Dai EH

Retrospective Study

- 5036 Trends in hospitalization for alcoholic hepatitis from 2011 to 2017: A USA nationwide study Wakil A, Mohamed M, Tafesh Z, Niazi M, Olivo R, Xia W, Greenberg P, Pyrsopoulos N
- 5047 Analysis of invasiveness and tumor-associated macrophages infiltration in solid pseudopapillary tumors of pancreas

Yang J, Tan CL, Long D, Liang Y, Zhou L, Liu XB, Chen YH



Contents

Weekly Volume 28 Number 34 September 14, 2022

Observational Study

Impact of adalimumab on disease burden in moderate-to-severe ulcerative colitis patients: The one-year, 5058 real-world UCanADA study

Bessissow T, Nguyen GC, Tarabain O, Peyrin-Biroulet L, Foucault N, McHugh K, Ruel J

CASE REPORT

5076 Gastrointestinal tumors in transplantation: Two case reports and review of literature Stammler R, Anglicheau D, Landi B, Meatchi T, Ragot E, Thervet E, Lazareth H

5086 Spontaneous expulsion of a duodenal lipoma after endoscopic biopsy: A case report Chen ZH, Lv LH, Pan WS, Zhu YM



Contents

Weekly Volume 28 Number 34 September 14, 2022

ABOUT COVER

Editorial Board Member of World Journal of Gastroenterology, Abhinav Vasudevan, BMed, MPH, FRACP, PhD, Staff Physician and Medical Lead in Inflammatory Bowel Diseases, Department of Gastroenterology and Hepatology, Eastern Health, Box Hill 3128, Australia

AIMS AND SCOPE

The primary aim of World Journal of Gastroenterology (WJG, World J Gastroenterol) is to provide scholars and readers from various fields of gastroenterology and hepatology with a platform to publish high-quality basic and clinical research articles and communicate their research findings online. WJG mainly publishes articles reporting research results and findings obtained in the field of gastroenterology and hepatology and covering a wide range of topics including gastroenterology, hepatology, gastrointestinal endoscopy, gastrointestinal surgery, gastrointestinal oncology, and pediatric gastroenterology.

INDEXING/ABSTRACTING

The WJG is now abstracted and indexed in Science Citation Index Expanded (SCIE, also known as SciSearch®), Current Contents/Clinical Medicine, Journal Citation Reports, Index Medicus, MEDLINE, PubMed, PubMed Central, Scopus, Reference Citation Analysis, China National Knowledge Infrastructure, China Science and Technology Journal Database, and Superstar Journals Database. The 2022 edition of Journal Citation Reports® cites the 2021 impact factor (IF) for WJG as 5.374; IF without journal self cites: 5.187; 5-year IF: 5.715; Journal Citation Indicator: 0.84; Ranking: 31 among 93 journals in gastroenterology and hepatology; and Quartile category: Q2. The WJG's CiteScore for 2021 is 8.1 and Scopus CiteScore rank 2021: Gastroenterology is 18/149.

RESPONSIBLE EDITORS FOR THIS ISSUE

Production Editor: Hua-Ge Yu; Production Department Director: Xu Guo; Editorial Office Director: Jia-Ru Fan.

NAME OF JOURNAL	INSTRUCTIONS TO AUTHORS
World Journal of Gastroenterology	https://www.wjgnet.com/bpg/gerinfo/204
ISSN	GUIDELINES FOR ETHICS DOCUMENTS
ISSN 1007-9327 (print) ISSN 2219-2840 (online)	https://www.wjgnet.com/bpg/GerInfo/287
LAUNCH DATE	GUIDELINES FOR NON-NATIVE SPEAKERS OF ENGLISH
October 1, 1995	https://www.wjgnet.com/bpg/gerinfo/240
FREQUENCY	PUBLICATION ETHICS
Weekly	https://www.wjgnet.com/bpg/GerInfo/288
EDITORS-IN-CHIEF	PUBLICATION MISCONDUCT
Andrzej S Tarnawski	https://www.wjgnet.com/bpg/gerinfo/208
EDITORIAL BOARD MEMBERS	ARTICLE PROCESSING CHARGE
http://www.wjgnet.com/1007-9327/editorialboard.htm	https://www.wjgnet.com/bpg/gerinfo/242
PUBLICATION DATE	STEPS FOR SUBMITTING MANUSCRIPTS
September 14, 2022	https://www.wjgnet.com/bpg/GerInfo/239
COPYRIGHT	ONLINE SUBMISSION
© 2022 Baishideng Publishing Group Inc	https://www.f6publishing.com

© 2022 Baishideng Publishing Group Inc. All rights reserved. 7041 Koll Center Parkway, Suite 160, Pleasanton, CA 94566, USA E-mail: bpgoffice@wjgnet.com https://www.wjgnet.com



WJG

World Journal of Gastroenterology

Submit a Manuscript: https://www.f6publishing.com

World J Gastroenterol 2022 September 14; 28(34): 5047-5057

DOI: 10.3748/wjg.v28.i34.5047

ISSN 1007-9327 (print) ISSN 2219-2840 (online)

ORIGINAL ARTICLE

Retrospective Study Analysis of invasiveness and tumor-associated macrophages infiltration in solid pseudopapillary tumors of pancreas

Jie Yang, Chun-Lu Tan, Dan Long, Yan Liang, Li Zhou, Xu-Bao Liu, Yong-Hua Chen

Specialty type: Gastroenterology and hepatology

Provenance and peer review: Unsolicited article; Externally peer reviewed.

Peer-review model: Single blind

Peer-review report's scientific quality classification

Grade A (Excellent): A Grade B (Very good): 0 Grade C (Good): C Grade D (Fair): 0 Grade E (Poor): 0

P-Reviewer: Kitamura K, Japan; Rahmati M, Iran

Received: May 17, 2022 Peer-review started: May 17, 2022 First decision: August 1, 2022 Revised: August 5, 2022 Accepted: August 25, 2022 Article in press: August 25, 2022 Published online: September 14, 2022



Jie Yang, Chun-Lu Tan, Xu-Bao Liu, Yong-Hua Chen, Department of Pancreatic Surgery, West China Hospital, Sichuan University, Chengdu 610041, Sichuan Province, China

Dan Long, Key Laboratory of Transplant Engineering and Immunology of the Ministry of Health, West China Hospital, Sichuan University, Chengdu 610041, Sichuan Province, China

Yan Liang, Li Zhou, Core Facilities, West China Hospital, Sichuan University, Chengdu 610041, Sichuan Province, China

Corresponding author: Yong-Hua Chen, MD, Professor, Department of Pancreatic Surgery, West China Hospital, Sichuan University, No. 37 Guoxue Alley, Wuhou District, Chengdu 610041, Sichuan Province, China. chenyonghua2007@163.com

Abstract

BACKGROUND

Solid pseudopapillary tumor (SPT) is a rare pancreatic tumor. Considering its malignant behaviors, SPT has been classified as a low-grade malignant tumor. Indeed, only 9.2% of all SPT patients are initially diagnosed as malignant with invasion or metastasis. Thus, one of the challenges in managing SPT patients is predicting malignant behavior.

AIM

To investigate the malignant behavior and tumor-associated macrophage (TAM) infiltration between different histopathologic features of SPT patients.

METHODS

Twenty-five formalin-fixed paraffin-embedded tissue samples from 22 patients pathologically diagnosed with an SPT between 2009 and 2019 at West China Hospital were included in this retrospective study. Integrity of the capsule and growth pattern of the tumor cells was assessed microscopically in hematoxylineosin (HE)-stained sections. Based on the histopathological features, the SPT patients were divided into two groups: capsule or invasion. Clinical features, malignant behavior, and TAM infiltration were compared between the two groups.

RESULTS

Among the 22 SPT patients, 11 were identified for each group, having either a capsule or invasion histopathologic feature. Malignant behavior was more frequent in the invasion group, including 2 patients who had peripheral organ



invasion, 3 with liver metastasis, and 1 with both lymph node and spleen metastases (P = 0.045). Ki-67 index of more than 3% was also more frequent in the invasion group (P = 0.045). Immunohistochemical analysis showed that the invasion group had a significant increase of CD68-positive TAMs in intratumor and peritumor sites in comparison with the capsule group (all P < 0.0001). Similarly, CD163-positive M2-like macrophages were also markedly increased in the intratumor and peritumor sites in the invasion group (all P < 0.0001). At the liver metastasis site, both intratumor and peritumor tissues showed relatively high-level CD68-positive TAMs and CD163positive M2-like macrophages infiltration. However, the differences between the intratumor, peritumor and normal hepatic tissues did not reach statistical significance (all P > 0.05).

CONCLUSION

SPT patients with invasion evident under microscope were more likely to exhibit malignant behavior and TAM infiltration, especially M2-like macrophages. This finding can help in future investigations of the underlying mechanism of TAM-mediated SPT malignant behavior.

Key Words: Pancreatic neoplasms; Solid pseudopapillary tumors; Malignancy; Tumor-associated macrophages; Histological labeling; Immunohistochemistry

©The Author(s) 2022. Published by Baishideng Publishing Group Inc. All rights reserved.

Core Tip: In the present study, we reviewed 22 solid pseudopapillary tumor (SPT) patients to investigate the malignant behavior and tumor-associated macrophage (TAM) infiltration between different histopathologic features. The results showed that invasion detected under microscope was associated with the malignant behavior and TAM infiltration. The phenomenon of increased infiltration of TAMs, especially M2-like macrophages in the invasion feature, might help us to investigate the underlying mechanism of TAM-mediated SPT malignant behavior, as well as to potentially treat recurrent and metastatic SPT by targeting TAMs.

Citation: Yang J, Tan CL, Long D, Liang Y, Zhou L, Liu XB, Chen YH. Analysis of invasiveness and tumorassociated macrophages infiltration in solid pseudopapillary tumors of pancreas. World J Gastroenterol 2022; 28(34): 5047-5057

URL: https://www.wjgnet.com/1007-9327/full/v28/i34/5047.htm DOI: https://dx.doi.org/10.3748/wjg.v28.i34.5047

INTRODUCTION

Solid pseudopapillary tumor (SPT) is a rare pancreatic tumor, first reported by Frantz in 1959[1]. Considering its malignant behaviors, including the invasion of peripheral organs and metastasis at diagnosis or recurrence after surgical resection, the World Health Organization (WHO) has classified SPT as a low-grade malignant tumor [2,3]. The overall prognosis of SPT patients is good, with 5-year and 10-year survival rates up to 89.5% and 86.3%, respectively[4]. Reportedly, among all SPT patients, only 9.2% are initially diagnosed as malignant with invasion or metastasis[3]. Thus, one of the challenges in managing SPT patients lies in predicting malignant behavior.

Currently, clinical features are being studied to predict the malignant behaviors of SPT. For instance, patients over 40 years of age have been found to be more likely to develop malignant SPT[5,6]. The computed tomography (CT) imaging features of multiple and geographic uptake type and progressive enhancement during the delayed phase have shown potential predictive power [6,7]. One of the most frequently mentioned predictive factors is capsule or incomplete capsule of SPT, with the latter being significantly correlated with malignancy [1,5,8-10]. However, the capsule or incomplete capsule state is primarily assessed on CT imaging. Assessment of the integrity of a capsule and growth pattern of tumor cells, especially on SPT margins under the microscope, might reflect the real biological behavior of SPT.

Macrophages that infiltrate or surround the tumor microenvironment are termed as tumor-associated macrophages (TAMs)[11]. TAMs, especially those of the M2-like macrophage subtype, could enhance tumor invasion and metastasis^[12]. However, only limited studies are available regarding the role of TAMs in the SPT microenvironment and their relationship with malignant behavior of SPT. Herein, we classified SPT patients in either a capsule group or invasion group based on the integrity of capsule and growth pattern of tumor cells determined microscopically, and compared the clinical features and malignant behaviors between the two groups. Furthermore, we used immunohistochemical (IHC) staining to analyze the infiltration of TAMs, especially the M2-like macrophages, in primary SPT and



WJG | https://www.wjgnet.com

MATERIALS AND METHODS

Patients and tissues

Twenty-five formalin-fixed paraffin-embedded tissue samples (including 22 tumors and peritumor tissues, and 3 metastatic sites) from 22 patients pathologically diagnosed with an SPT according to WHO 2010 criteria between 2009 and 2019 at West China Hospital were included in this retrospective study. All the samples were obtained by surgery and reviewed by two expert pathologists blinded to the original data. This study was approved by the biomedical ethics committee from our hospital with written informed consent from all subjects (2014 Trial No. 37).

Data collection and definition

Based on the integrity of the capsule and growth pattern of tumor cells, especially on tumor margins, evident in hematoxylin-eosin (HE)-stained sections under a microscope, SPT patients were divided into two groups: the capsule or invasion group. The invasion feature was defined as a tumor with an incomplete fibrous capsule with tumor cells invasively present in normal pancreatic tissue, as determined microscopically. On the other hand, a capsule feature is considered when the tumor has an intact fibrous envelope (Figure 1).

The malignant behaviors of SPT at diagnosis, including deep infiltration into the surrounding tissue and lymph node or distant organ metastasis, were recorded. The Ki-67 index was measured based on a manual visual counting method^[13], and 3% was chosen as the cut-off value, according to findings from a recent study [14].

Clinical data was collected, including sex, age, serum tumor marker CA19-9, CA125, carcinoembryonic antigen, and neuron-specific enolase (NSE). Tumor size (largest diameter of the tumor), tumor location (head and neck or body and tail), component of the tumor (solid and cystic or solid), capsule or incomplete capsule, and calcification were also measured based on the CT imaging data and surgical specimens.

IHC analysis

IHC staining was used to evaluate the intratumoral and peritumoral presence of TAMs (CD68-positive) and M2-like macrophages (CD163-positive), a subtype of TAM, in primary and metastasis site tissues. Five micrometer-thick sequential tissue sections were obtained from paraffin-embedded tissue samples and used for the IHC analysis as described in previous studies [15,16]. The primary antibodies used in IHC staining were antibodies against CD68 (rabbit anti-human, D4B9C, dilution 1:400; Cell Signaling Technology, Danvers, MA, United States) and CD163 (rabbit anti-human, D6U1J, dilution 1:500; Cell Signaling Technology). Anti-rabbit IgG, horseradish peroxidase-linked antibody was used as the secondary antibody. For the assessment of expression of CD68- and CD163-positive cells, the tissue sections were screened using each immunohistochemistry slide at the low power fields (× 4), and the hot spots were selected. Immune cell staining was scored by counting the number of stained immune cells in three high power fields (× 400) in the hot spots. IHC sections were independently assessed by three authors (Yang J, Chen YH, and Zhou L).

Statistical methods

All statistical analyses were carried out using Statistical Package for Social Sciences (SPSS) Version 24 (IBM Corp., Armonk, NY, United States). Categorical variables are expressed as percentages (%), and continuous variables are expressed as medians. Normality and homogeneity of the data were assessed by Shapiro-Wilk's and Levene's tests, respectively. Fisher's exact test and Mann-Whitney test were used to detect di \Box erences in categorical and continuous variables between groups of patients. A *P* value < 0.05 was considered statistically significant.

RESULTS

Patient characteristics

Among the 22 SPT patients, 11 were identified for each group based on the capsule or invasion histopathologic feature, respectively. The clinical and pathological characteristics between the capsule and invasion groups are shown in Table 1. The patients included 4 males and 18 females, ranging in age from 12 years to 65 years (median age of 35 years) and showed no difference between the two groups (P = 0.586 and P= 0.146, respectively). Only 3 patients showed CA19-9 or CA125 elevation in the invasion group. Interestingly, 2 patients in the capsule group and 5 in the invasion group showed positivity for NSE, although the difference did not reach statistical significance (P = 0.361). All 22 patients received surgical treatment, which included 4 pancreaticoduodenectomies, 10 distal pancreatectomies, 7 central



	Capsule group, <i>n</i> = 11	Invasion group, <i>n</i> = 11	P value
Age, yr (Median, range)	26 (12, 46)	36 (15, 65)	0.146
Sex (Female)	10	8	0.586
Positive serum tumor marker			
CA19-9	0	1	1.000
CA125	0	2	0.476
CEA	0	0	-
NSE	2	5	0.361
Surgical procedure			-
Pancreaticoduodenectomy	1	3	
Distal pancreatectomy	5	5	
Total pancreatectomy	1	0	
Central pancreatectomy	4	3	

central panereateetonity	1	5	
Combined segmental hepatectomy	0	3	
Tumor size (Median, range)	4.8 (2.0-8.1)	4.0 (1.3-8.8)	0.834
Tumor location			1.000
Head and neck	6	5	
Body and tail	5	6	
Component of the tumor			0.387
Solid	3	6	
Solid and cystic	8	5	
Calcification	3	2	1.000
Capsule assessed by CT imaging	9	2	0.004
Peripheral organ invasion	0	2	0.476
Metastasis	0	4 ^a	0.045
Lymph node	0	1	
Liver	0	3	
Spleen	0	1	
Ki-67 Index > 3%	0	4	0.045

^a1 patient had both spleen and lymph node metastasis.

CEA: Carcino-embryonic antigen; CT: Computed tomography; NSE: Neuron-specific enolase.

pancreatectomies, and 1 total pancreatectomy. All 3 patients with liver metastasis received combined segmental hepatectomy.

No difference was evident in tumor size, location, component, nor calcification between the two groups. However, compared with the capsule group, malignant behavior of SPTs was more frequent in the invasion group, including in 2 patients with peripheral organ invasion, 3 with liver metastasis, and 1 with lymph node and spleen metastases (P = 0.045). Furthermore, Ki-67 index more than 3% was also more frequent in the invasion group (P = 0.045).

TAM infiltration in primary tumor site

Since the invasion group had increased malignant behavior compared with the capsule group, we compared the infiltration of TAMs in the SPT microenvironment between the two groups. All primary tumor samples of the 22 patients showed positivity for macrophage and M2-like macrophage infiltration in IHC analysis. Although the intratumoral macrophage infiltration was increased in both groups compared with normal pancreatic tissue, the invasion group had a significant increase of intratumoral macrophage infiltration compared with the capsule group (all P < 0.0001; Figure 2A-C). A similar trend

WJG https://www.wjgnet.com

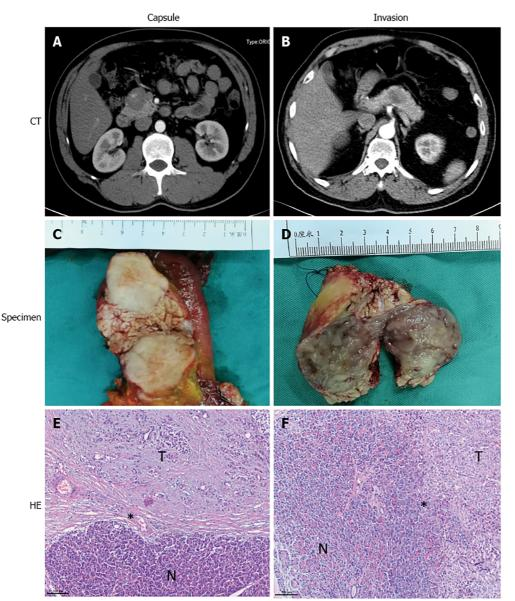

DOI: 10.3748/wjg.v28.i34.5047 Copyright ©The Author(s) 2022.

Figure 1 Computed tomography imaging, specimen and histopathologic features of capsulized and invasive solid pseudopapillary tumors. A, C and E: For the capsulized solid pseudopapillary tumors (SPTs), computed tomography (CT) imaging (A) and specimen (C) showed a clear distinction from surrounding pancreatic tissue, and an intact fibrous envelope on the tumor margin on hematoxylin and eosin (HE)-stained section (E); B, D and F: Invasive SPT was indistinguishable from surrounding normal pancreatic tissue on CT imaging (B) and in the specimen (D), and tumor cells showed infiltrative growth into normal pancreatic tissue on HE-stained section (F). N: Normal pancreas tissue; T: Tumor. *Tumor margin.

> was observed for infiltrated peritumor macrophages. The TAM infiltration in peritumoral tissue, especially in the tumor margin, was markedly increased in the invasion group compared with capsule group (*P* < 0.0001; Figure 2D-F).

> As a subtype of TAMs, the expression of CD163-positive M2-like macrophages was relatively low compared with CD68-positive TAMs. Elevation in both intratumor and peritumor sites in both the invasion group and capsule group compared with the normal pancreas tissue was evident by IHC (all P < 0.0001; Figure 3). Similarly, the expression of CD163-positive M2-like macrophages was also markedly increased in the intratumor and peritumor sites in the invasion group in comparison to the capsule group (all *P* < 0.0001; Figure 3).

TAM infiltration in liver metastasis site

Tumors in the liver metastasis sites also showed invasion features. Tumor cells were observed as invasively grown into normal hepatic cells, and no complete fibrous capsule was found on HE-stained sections (Figure 4A and B). Liver metastasis of 3 SPT patients showed positivity for macrophage and M2-like macrophage infiltration. Like the primary tumor site of the invasion group, both intratumor and peritumor areas of the metastasis site had relatively high-level CD68-positive TAM infiltration.

WJG | https://www.wjgnet.com

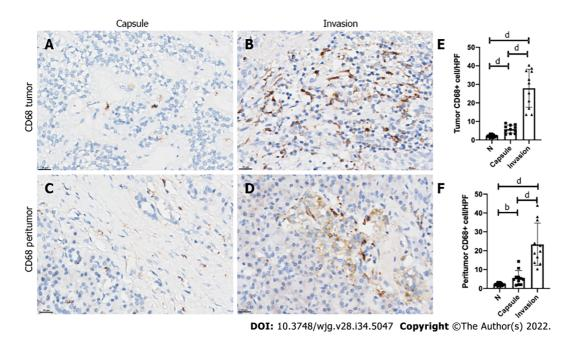

Figure 2 Invasion group showed increased tumor-associated CD68-positive macrophage infiltration compared with capsule group by immunohistochemical analysis. A-F: Immunohistochemical-stained imaging and analysis of tumor (A-C) and peritumor (D-F) infiltrated with CD68-positive macrophages in representative patients from the capsule (A, D) and invasion (B, E) groups. N: Normal pancreas tissue. ^bP< 0.01; ^dP < 0.0001.

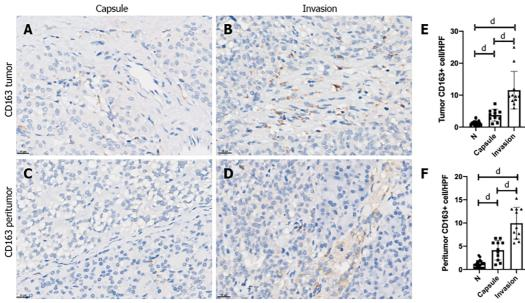

DOI: 10.3748/wjg.v28.i34.5047 Copyright ©The Author(s) 2022.

Figure 3 Invasion group showed increased tumor-associated CD163-positive M2-like macrophage infiltration compared with capsule group by immunohistochemical analysis. A-F: Immunohistochemical-stained images and analysis of tumor (A-C) and peritumor (D-F) tissues infiltrated with CD163-positive M2-like macrophages in representative patients from the capsule (A, D) and invasion (B, E) groups. N: Normal pancreas tissue. ^dP < 0.0001.

> However, there was no difference between the intratumor, peritumor and normal hepatic tissues. The CD163-positive M2-like macrophages had relatively high expression in both the intratumor and peritumor metastasis sites. No statistically significant difference was found upon comparison of the CD163-positive M2-like macrophage infiltration of intratumor, peritumor and normal hepatic tissues.

DISCUSSION

In the present study, we found that the invasion feature evident under a microscope was associated



Zaishidena® WJG | https://www.wjgnet.com

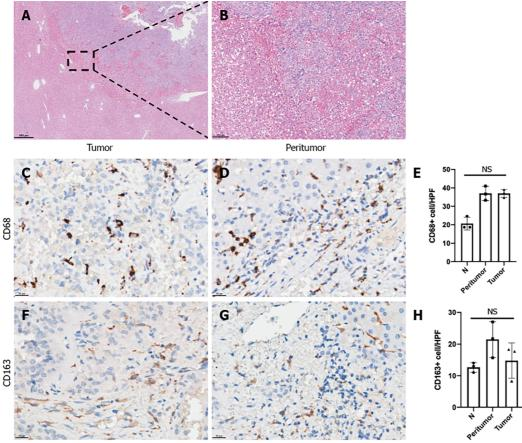

DOI: 10.3748/wjg.v28.i34.5047 Copyright ©The Author(s) 2022.

Figure 4 Tumor-associated macrophage infiltration in liver metastasis sites of solid pseudopapillary tumor patients. A and B: Hematoxylineosin staining of the liver metastasis site of representative solid pseudopapillary tumor (SPT) patients; C-H: Immunohistochemical-stained imaging and analysis of intratumor and peritumor CD68 (C-E) and CD163 (F-H) expression in the liver metastasis site of representative SPT patients. N: Normal hepatic tissue; NS: No significance

> with malignant behavior of SPT. Additionally, we elaborated the spatial distribution of TAMs in the SPT tumor microenvironment and showed distinct expression of TAMs and M2-like macrophages between tissues with invasion and capsule features. Furthermore, we also described the intratumor and peritumor distribution of TAMs and M2-like macrophages in the liver metastases site. Considering the malignant behavior of SPTs, this study may provide a histopathological basis for identification of malignant SPTs. The phenomenon of increased infiltration of TAMs, especially M2-like macrophages, in the invasion feature might help in subsequent investigations of the underlying mechanism of TAMmediated SPT malignant behavior, as well as to potentially treat recurrent and metastatic SPT by targeting TAMs.

> The incomplete capsule feature assessed by CT imaging has been widely used and is considered able to predict malignant behavior of SPT[4]. Ye et al[1] showed this incomplete capsule group had a larger tumor size, an exogenous growth pattern, a malignant tendency during intraoperative frozen biopsy, and more likely to have invasion into the vasculature or organs. Indeed, in our study, the capsule or incomplete capsule measured by CT imaging was consistent with the capsule or invasion feature detected upon evaluation under a microscope. However, 2 patients in each group had distinct results. Considering the increased malignant behaviors of these SPT patients, we are concerned that assessment by CT imaging might miss patients with invasion features that could be detected with a microscope.

> Other tumor types, such as small renal cell carcinoma, colorectal cancer and urinary bladder carcinoma, also have histopathological features of capsule or invasion as growth patterns, and the invasive growth feature has been shown as associated with worse prognosis of patients[17-19].

> The intact fibrous envelope in extracellular matrix (ECM) might serve as a barrier for tumor cell invasion[20]. In our study, none of the 11 SPT patients with a capsule feature showed malignant behavior, such as invasion to surrounding tissues and distant metastasis. TAMs can secrete several proteolytic enzymes, including matrix metalloproteinases (MMPs, such as MMP7, MMP2, and MMP9), which can mediate the ECM degradation^[21]. Particularly, M2-like macrophages could produce chitinase 3-like protein 1 to upregulate MMP expression and promote the invasiveness of gastric and breast cancer cells^[22]. The expression of TAMs and M2-like macrophages in peritumor tissues of patients in the invasion group were significantly higher than those in the capsule group, which may be



WJG https://www.wjgnet.com

related to the pathological characteristics of incomplete fibrous capsule and tumor cells' invasive growth pattern, and thus the malignant behaviors. Furthermore, the epithelial-mesenchymal transition hotpot, another mechanism associated with tumor cell invasiveness that mainly occurred at the peritumor site, was also accompanied by TAM infiltration in abundance in hepatocellular carcinoma patients[23]. Of interest, a recent study found that lipid-loaded TAMs could also sustain invasiveness in prostate cancer[24].

Metastasis to the liver through the portal venous system is a common route for the metastasis of pancreatic tumors. Indeed, 3 SPT patients in our study had liver metastasis. TAMs were involved in vascularization in a tumor environment and intravasation of tumor cells, two major mechanisms for tumor metastasis[11,25]. Vascular endothelial growth factor-A (VEGFA) is one of the primary factors driving expansion of the tumor vascular vascularization[26]. Infiltration of TAMs was associated with increased VEGFA expression and vascular density in tumor microenvironment[27,28]. This is probably because the TAMs could promote the expression of VEGFA in vascular endothelial cells by producing WNT7B[29]. Indeed, elevated expressions of fibroblast growth factor, placental growth factor, and anti-inflammatory cytokines, such as transforming growth factor-beta (TGF- β) and IL-10 in M2-like macrophages, could potentially enhance the vascularization[30,31]. Furthermore, tumor-associated M2-like macrophages could directly facilitate tumor metastasis by binding tumor cells and mediating their intravasation[32]. Therefore, when an SPT has an invasion feature, the increase of TAMs, especially M2-like macrophages, might facilitate metastasis compared with an SPT that has a capsule feature.

In addition to the vascularization and intravasation in primary tumor sites, the metastasis process includes the formation of a pre-metastatic niche followed by the growth phase[33]. TAMs in the pre-metastatic niche show an immunosuppressive phenotype characterized by elevated programmed death ligand-1 and nitric oxide synthase expression[34]. Macrophages are recruited during expansion of the metastatic site in the liver, through the CCL2–CCR2 signaling pathway[35]. Blocking the CCL2–CCR2 signaling axis was shown to reduce macrophage infiltration and metastatic expansion[36]. Few studies have reported the polarization of macrophages within or around liver metastasis sites[37]. In our study, we observed relatively more infiltration of TAMs, especially M2-like macrophages, in both intratumor and peritumor sites after the formation of SPT liver metastases. More importantly, to understand the role of TAMs in the formation of liver metastases, dynamic observation of the temporal and spatial changes of TAMs from a pre-metastatic niche to a pro-metastasis site is required.

Recently, Yang *et al*[14] classified SPT patients by the Ki-67 index based on their similar biological behavior in the 2017 WHO's pancreatic neuroendocrine tumor grade. In that study, the Ki-67 index was significantly associated with recurrence of SPT[14]. Regarding the Ki-67 index in the malignant behavior of SPT, in our research, a Ki-67 index more than 3% was observed in 4 patients in the invasion group, including 1 patient with peripheral organ invasion, 1 with both lymph node and spleen metastases, and 2 with liver metastasis. However, the Ki-67 index was only 1% in the remaining patient with peripheral organ invasion and liver metastasis. Indeed, previous meta-analyses that evaluated the Ki-67 index to predict malignant behavior of SPTs demonstrated distinct results, which might be due to the limited number of patients included and differences in the methods used to assess the Ki-67 index[38,39]. A multicenter study is needed to reveal the role of Ki-67 index in SPT patients. TAMs might be involved in the regulation of tumor cell Ki-67 expression. Lindsten *et al*[40] showed that increased infiltration of macrophages was associated with decreased progesterone receptor (commonly known as PR) expression and increased Ki-67 expression in breast tumor cells. Considering the regular expression of PR in SPT[41], the potential influence of TAMs on Ki-67 index in SPT needs further investigation.

Limitations of the present study should be noted. One of the limitations of this study was that the retrospective design and the paucity of the number of patients did not allow us to investigate causal associations between the TAMs and the invasiveness of SPT. In addition, a single immunohistochemical marker to identify target cells might not reflect the real proportion of M2-like macrophages in TAMs, so we did not compare this proportion between invasion and capsule groups in our study. The dichotomy of M1 and M2 classification of human TAM polarizations was not as obvious as in mouse, so we used M2-like macrophages instead. Further analysis of the specific distribution and function of TAMs in SPT patients using flow cytometry and a single-cell sequencing method might be used.

CONCLUSION

SPT patients with the invasion feature were more likely to demonstrate malignant behavior. These patients also showed increased infiltration of TAMs, especially M2-like macrophages, in both intratumor and peritumor sites compared with patients with the capsule feature.

Zaishidene® WJG | https://www.wjgnet.com

ARTICLE HIGHLIGHTS

Research background

Solid pseudopapillary tumor (SPT) has been classified as a low-grade malignant tumor, and indeed only 9.2% patients of all SPT patients are initially diagnosed as malignant with invasion or metastasis. Thus, one of the challenges in managing SPT patients is predicting malignant behavior. One of the most frequently mentioned predictive factors is whether the tumor had a capsule or incomplete capsule as assessed by computed tomography imaging. However, assessing the integrity of the capsule and growth pattern of tumor cells, especially on SPT margins, using a microscope might reflect the real biological behavior of SPT. Tumor-associated macrophages (TAMs), especially the M2-like macrophages subtype, could enhance tumor invasion and metastasis; however, only limited studies are available regarding the role of the TAMs in the SPT microenvironment and their relationship with malignant behaviors of SPT.

Research motivation

The present study suggests that an invasiveness feature, as determined using a microscope is a good predictive factor for the malignant behavior of an SPT and illustrates the macrophage infiltration in the tumor microenvironment of an SPT.

Research objectives

Instead of assessing the integrity of the capsule on computed tomographic imaging, we divided SPT patients into two groups, either with invasion or capsule, based on the integrity of capsule and growth pattern of the tumor cells, especially on the tumor margins, under the microscope; we then investigated differences in the malignant behavior and TAM infiltration between these two groups.

Research methods

Hematoxylin-eosin-stained sections of SPT patients were used to assess the integrity of the capsule and growth pattern of tumor cells, especially on tumor margins. Immunohistochemical staining was used to evaluate the intratumoral and peritumoral presence of TAMs (CD68-positive) and M2-like macrophages (CD163-positive).

Research results

Malignant behavior was present more frequently in the invasion group, including in 2 patients with peripheral organ invasion, 3 with liver metastasis, and 1 with both lymph node and spleen metastases. Immunohistochemical analysis found that the invasion group had a significant increase of CD68positive TAMs and CD163-positive M2-like macrophages in intratumoral and peritumoral sites in comparison with the capsule group.

Research conclusions

SPT patients with invasion detected using a microscope were more likely to have a tumor that demonstrated malignant behavior and TAM infiltration, especially of M2-like macrophages.

Research perspectives

This study may provide a histopathological basis for identification of malignant SPT. The phenomenon of increased infiltration of TAMs, especially M2-like macrophages in the invasion feature, might help us to investigate the underlying mechanism of TAM-mediated SPT malignant behavior, as well as to potentially treat recurrent and metastatic SPT by targeting TAMs.

FOOTNOTES

Author contributions: Yang J, Tan CL, Long D, Liang Y, Zhou Li, Liu XB, and Chen YH designed the research study; Yang J, Tan CL, Liu XB, and Chen YH performed the research; Yang J, Long D, Liang Y, Zhou Li, and Chen YH analyzed the data and wrote the manuscript; all authors have read and approved the final manuscript.

Supported by Natural Science Foundation of China, No. 82071746; Key Research and Development Projects in Sichuan Province, No. 2019YFS0043; and 1 3 5 Project for Disciplines of Excellence-Clinical Research Incubation Project, West China Hospital, Sichuan University, No. ZY2017302.

Institutional review board statement: The study was reviewed and approved by the Medical Ethics Committee of West China Hospital at Sichuan University (2014 Trial No. 37).

Informed consent statement: All study participants or their legal guardians provided informed written consent about personal and medical data collection prior to study enrollment.



WJG | https://www.wjgnet.com

Conflict-of-interest statement: All authors report no relevant conflict of interest for this article.

Data sharing statement: No additional data are available.

Open-Access: This article is an open-access article that was selected by an in-house editor and fully peer-reviewed by external reviewers. It is distributed in accordance with the Creative Commons Attribution NonCommercial (CC BY-NC 4.0) license, which permits others to distribute, remix, adapt, build upon this work non-commercially, and license their derivative works on different terms, provided the original work is properly cited and the use is noncommercial. See: https://creativecommons.org/Licenses/by-nc/4.0/

Country/Territory of origin: China

ORCID number: Jie Yang 0000-0001-9352-162X; Chun-Lu Tan 0000-0002-7315-1964; Yong-Hua Chen 0000-0001-8485-0755.

S-Editor: Wu YXJ L-Editor: A P-Editor: Wu YXJ

REFERENCES

- 1 Ye J, Ma M, Cheng D, Yuan F, Deng X, Zhan Q, Shen B, Peng C. Solid-pseudopapillary tumor of the pancreas: clinical features, pathological characteristics, and origin. J Surg Oncol 2012; 106: 728-735 [PMID: 22688864 DOI: 10.1002/jso.23195]
- 2 Papavramidis T, Papavramidis S. Solid pseudopapillary tumors of the pancreas: review of 718 patients reported in English literature. J Am Coll Surg 2005; 200: 965-972 [PMID: 15922212 DOI: 10.1016/j.jamcollsurg.2005.02.011]
- 3 Yu PF, Hu ZH, Wang XB, Guo JM, Cheng XD, Zhang YL, Xu Q. Solid pseudopapillary tumor of the pancreas: a review of 553 cases in Chinese literature. World J Gastroenterol 2010; 16: 1209-1214 [PMID: 20222163 DOI: 10.3748/wjg.v16.i10.1209]
- You L, Yang F, Fu DL. Prediction of malignancy and adverse outcome of solid pseudopapillary tumor of the pancreas. World J Gastrointest Oncol 2018; 10: 184-193 [PMID: 30079144 DOI: 10.4251/wjgo.v10.i7.184]
- Wang J, Chen X, Wang C, Cui W, Ren S, Wang Z, Li H. Differentiation of aggressive from non-aggressive pancreatic 5 solid pseudopapillary neoplasms using computed tomography. Abdom Radiol (NY) 2019; 44: 2448-2458 [PMID: 30850890 DOI: 10.1007/s00261-019-01969-6]
- Kim JS, Hao EI, Rho SY, Hwang HK, Lee WJ, Yoon DS, Kang CM. Clinical Pattern of Preoperative Positron Emission Tomography/Computed Tomography (PET/CT) Can Predict the Aggressive Behavior of Resected Solid Pseudopapillary Neoplasm of the Pancreas. Cancers (Basel) 2021; 13 [PMID: 33925678 DOI: 10.3390/cancers13092119]
- Rastogi A, Assing M, Taggart M, Rao B, Sun J, Elsayes K, Tamm E, Bhosale P. Does Computed Tomography Have the Ability to Differentiate Aggressive From Nonaggressive Solid Pseudopapillary Neoplasm? J Comput Assist Tomogr 2018; 42: 405-411 [PMID: 29287021 DOI: 10.1097/RCT.00000000000698]
- Park JK, Cho EJ, Ryu JK, Kim YT, Yoon YB. Natural history and malignant risk factors of solid pseudopapillary tumors of the pancreas. Postgrad Med 2013; 125: 92-99 [PMID: 23816775 DOI: 10.3810/pgm.2013.03.2634]
- Song H, Dong M, Zhou J, Sheng W, Zhong B, Gao W. Solid Pseudopapillary Neoplasm of the Pancreas: Clinicopathologic Feature, Risk Factors of Malignancy, and Survival Analysis of 53 Cases from a Single Center. Biomed Res Int 2017; 2017: 5465261 [PMID: 29094047 DOI: 10.1155/2017/5465261]
- 10 Song H, Dong M. The Prognostic Factors of Preoperative Prognostic Nutritional Index and Radiological Findings of Solid Pseudopapillary Tumors of Pancreas: A Single-Center Experience of 14 Years. Cancer Manag Res 2020; 12: 5689-5699 [PMID: 32765072 DOI: 10.2147/CMAR.S256650]
- 11 Lin Y, Xu J, Lan H. Tumor-associated macrophages in tumor metastasis: biological roles and clinical therapeutic applications. J Hematol Oncol 2019; 12: 76 [PMID: 31300030 DOI: 10.1186/s13045-019-0760-3]
- 12 Qian BZ, Pollard JW. Macrophage diversity enhances tumor progression and metastasis. Cell 2010; 141: 39-51 [PMID: 20371344 DOI: 10.1016/j.cell.2010.03.014]
- Reid MD, Bagci P, Ohike N, Saka B, Erbarut Seven I, Dursun N, Balci S, Gucer H, Jang KT, Tajiri T, Basturk O, Kong 13 SY, Goodman M, Akkas G, Adsay V. Calculation of the Ki67 index in pancreatic neuroendocrine tumors: a comparative analysis of four counting methodologies. Mod Pathol 2015; 28: 686-694 [PMID: 25412850 DOI: 10.1038/modpathol.2014.156]
- 14 Yang F, Wu W, Wang X, Zhang Q, Bao Y, Zhou Z, Jin C, Ji Y, Windsor JA, Lou W, Fu D. Grading Solid Pseudopapillary Tumors of the Pancreas: the Fudan Prognostic Index. Ann Surg Oncol 2021; 28: 550-559 [PMID: 32424583 DOI: 10.1245/s10434-020-08626-z]
- 15 Rahmati M, Rashno A. Automated image segmentation method to analyse skeletal muscle cross section in exerciseinduced regenerating myofibers. Sci Rep 2021; 11: 21327 [PMID: 34716401 DOI: 10.1038/s41598-021-00886-3]
- Rahmati M, Taherabadi SJ. The effects of exercise training on Kinesin and GAP-43 expression in skeletal muscle fibers of 16 STZ-induced diabetic rats. Sci Rep 2021; 11: 9535 [PMID: 33953268 DOI: 10.1038/s41598-021-89106-6]
- Krüger S, Noack F, Böhle A, Feller AC. Histologic tumor growth pattern is significantly associated with disease-related 17 survival in muscle-invasive transitional cell carcinoma of the urinary bladder. Oncol Rep 2004; 12: 609-613 [PMID: 15289845



- 18 Morikawa T, Kuchiba A, Qian ZR, Mino-Kenudson M, Hornick JL, Yamauchi M, Imamura Y, Liao X, Nishihara R, Meyerhardt JA, Fuchs CS, Ogino S. Prognostic significance and molecular associations of tumor growth pattern in colorectal cancer. Ann Surg Oncol 2012; 19: 1944-1953 [PMID: 22189472 DOI: 10.1245/s10434-011-2174-5]
- 19 Li G, Xiao T, Wang K, Zhang R, Wang A, Yan C, Wang C. Histopathological validation of safe margin for nephronsparing surgery based on individual tumor growth pattern. World J Surg Oncol 2021; 19: 255 [PMID: 34454535 DOI: 10.1186/s12957-021-02375-3
- 20 Mierke CT. The matrix environmental and cell mechanical properties regulate cell migration and contribute to the invasive phenotype of cancer cells. Rep Prog Phys 2019; 82: 064602 [PMID: 30947151 DOI: 10.1088/1361-6633/ab1628]
- 21 Kessenbrock K, Plaks V, Werb Z. Matrix metalloproteinases: regulators of the tumor microenvironment. Cell 2010; 141: 52-67 [PMID: 20371345 DOI: 10.1016/j.cell.2010.03.015]
- 22 Chen Y, Zhang S, Wang Q, Zhang X. Tumor-recruited M2 macrophages promote gastric and breast cancer metastasis via M2 macrophage-secreted CHI3L1 protein. J Hematol Oncol 2017; 10: 36 [PMID: 28143526 DOI: 10.1186/s13045-017-0408-0
- Fu XT, Dai Z, Song K, Zhang ZJ, Zhou ZJ, Zhou SL, Zhao YM, Xiao YS, Sun QM, Ding ZB, Fan J. Macrophage-secreted IL-8 induces epithelial-mesenchymal transition in hepatocellular carcinoma cells by activating the JAK2/STAT3/Snail pathway. Int J Oncol 2015; 46: 587-596 [PMID: 25405790 DOI: 10.3892/ijo.2014.2761]
- Masetti M, Carriero R, Portale F, Marelli G, Morina N, Pandini M, Iovino M, Partini B, Erreni M, Ponzetta A, Magrini E, 24 Colombo P, Elefante G, Colombo FS, den Haan JMM, Peano C, Cibella J, Termanini A, Kunderfranco P, Brummelman J, Chung MWH, Lazzeri M, Hurle R, Casale P, Lugli E, DePinho RA, Mukhopadhyay S, Gordon S, Di Mitri D. Lipid-loaded tumor-associated macrophages sustain tumor growth and invasiveness in prostate cancer. J Exp Med 2022; 219 [PMID: 34919143 DOI: 10.1084/jem.20210564]
- Fu LQ, Du WL, Cai MH, Yao JY, Zhao YY, Mou XZ. The roles of tumor-associated macrophages in tumor angiogenesis 25 and metastasis. Cell Immunol 2020; 353: 104119 [PMID: 32446032 DOI: 10.1016/j.cellimm.2020.104119]
- Claesson-Welsh L, Welsh M. VEGFA and tumour angiogenesis. J Intern Med 2013; 273: 114-127 [PMID: 23216836 26 DOI: 10.1111/joim.12019]
- 27 Valković T, Dobrila F, Melato M, Sasso F, Rizzardi C, Jonjić N. Correlation between vascular endothelial growth factor, angiogenesis, and tumor-associated macrophages in invasive ductal breast carcinoma. Virchows Arch 2002; 440: 583-588 [PMID: 12070596 DOI: 10.1007/s004280100458]
- 28 Laoui D, Van Overmeire E, Di Conza G, Aldeni C, Keirsse J, Morias Y, Movahedi K, Houbracken I, Schouppe E, Elkrim Y, Karroum O, Jordan B, Carmeliet P, Gysemans C, De Baetselier P, Mazzone M, Van Ginderachter JA. Tumor hypoxia does not drive differentiation of tumor-associated macrophages but rather fine-tunes the M2-like macrophage population. Cancer Res 2014; 74: 24-30 [PMID: 24220244 DOI: 10.1158/0008-5472.CAN-13-1196]
- Yeo EJ, Cassetta L, Qian BZ, Lewkowich I, Li JF, Stefater JA 3rd, Smith AN, Wiechmann LS, Wang Y, Pollard JW, Lang 29 RA. Myeloid WNT7b mediates the angiogenic switch and metastasis in breast cancer. Cancer Res 2014; 74: 2962-2973 [PMID: 24638982 DOI: 10.1158/0008-5472.CAN-13-2421]
- Jetten N, Verbruggen S, Gijbels MJ, Post MJ, De Winther MP, Donners MM. Anti-inflammatory M2, but not pro-30 inflammatory M1 macrophages promote angiogenesis in vivo. Angiogenesis 2014; 17: 109-118 [PMID: 24013945 DOI: 10.1007/s10456-013-9381-6
- 31 Cui X, Morales RT, Qian W, Wang H, Gagner JP, Dolgalev I, Placantonakis D, Zagzag D, Cimmino L, Snuderl M, Lam RHW, Chen W. Hacking macrophage-associated immunosuppression for regulating glioblastoma angiogenesis. Biomaterials 2018; 161: 164-178 [PMID: 29421553 DOI: 10.1016/j.biomaterials.2018.01.053]
- 32 Wang J, Cao Z, Zhang XM, Nakamura M, Sun M, Hartman J, Harris RA, Sun Y, Cao Y. Novel mechanism of macrophage-mediated metastasis revealed in a zebrafish model of tumor development. Cancer Res 2015; 75: 306-315 [PMID: 25492861 DOI: 10.1158/0008-5472.CAN-14-2819]
- Tsilimigras DI, Brodt P, Clavien PA, Muschel RJ, D'Angelica MI, Endo I, Parks RW, Doyle M, de Santibañes E, Pawlik TM. Liver metastases. Nat Rev Dis Primers 2021; 7: 27 [PMID: 33859205 DOI: 10.1038/s41572-021-00261-6]
- Morrissey SM, Zhang F, Ding C, Montoya-Durango DE, Hu X, Yang C, Wang Z, Yuan F, Fox M, Zhang HG, Guo H, 34 Tieri D, Kong M, Watson CT, Mitchell RA, Zhang X, McMasters KM, Huang J, Yan J. Tumor-derived exosomes drive immunosuppressive macrophages in a pre-metastatic niche through glycolytic dominant metabolic reprogramming. Cell Metab 2021; 33: 2040-2058.e10 [PMID: 34559989 DOI: 10.1016/j.cmet.2021.09.002]
- 35 Grossman JG, Nywening TM, Belt BA, Panni RZ, Krasnick BA, DeNardo DG, Hawkins WG, Goedegebuure SP, Linehan DC, Fields RC. Recruitment of CCR2⁺ tumor associated macrophage to sites of liver metastasis confers a poor prognosis in human colorectal cancer. Oncoimmunology 2018; 7: e1470729 [PMID: 30228938 DOI: 10.1080/2162402X.2018.1470729]
- Zhao L, Lim SY, Gordon-Weeks AN, Tapmeier TT, Im JH, Cao Y, Beech J, Allen D, Smart S, Muschel RJ. Recruitment 36 of a myeloid cell subset (CD11b/Gr1 mid) via CCL2/CCR2 promotes the development of colorectal cancer liver metastasis. Hepatology 2013; 57: 829-839 [PMID: 23081697 DOI: 10.1002/hep.26094]
- 37 Brodt P. Role of the Microenvironment in Liver Metastasis: From Pre- to Prometastatic Niches. Clin Cancer Res 2016; 22: 5971-5982 [PMID: 27797969 DOI: 10.1158/1078-0432.Ccr-16-0460]
- Zou C, Yang F, Wu W, Fu D. Ki-67 and malignancy in solid pseudopapillary tumor of the pancreas: A systematic review 38 and meta-analysis. Pancreatology 2020; 20: 683-685 [PMID: 32247627 DOI: 10.1016/j.pan.2020.03.015]
- 39 Yepuri N, Naous R, Meier AH, Cooney RN, Kittur D, Are C, Jain A, Dhir M. A systematic review and meta-analysis of predictors of recurrence in patients with Solid Pseudopapillary Tumors of the Pancreas. HPB (Oxford) 2020; 22: 12-19 [PMID: 31350105 DOI: 10.1016/j.hpb.2019.06.005]
- Lindsten T, Hedbrant A, Ramberg A, Wijkander J, Solterbeck A, Eriksson M, Delbro D, Erlandsson A. Effect of macrophages on breast cancer cell proliferation, and on expression of hormone receptors, uPAR and HER-2. Int J Oncol 2017; 51: 104-114 [PMID: 28498427 DOI: 10.3892/ijo.2017.3996]
- Zalatnai A, Kis-Orha V. Solid-pseudopapillary Neoplasms of the Pancreas is still an Enigma: a Clinicopathological 41 Review. Pathol Oncol Res 2020; 26: 641-649 [PMID: 31209654 DOI: 10.1007/s12253-019-00671-8]





Published by Baishideng Publishing Group Inc 7041 Koll Center Parkway, Suite 160, Pleasanton, CA 94566, USA Telephone: +1-925-3991568 E-mail: bpgoffice@wjgnet.com Help Desk: https://www.f6publishing.com/helpdesk https://www.wjgnet.com

