World Journal of *Gastroenterology*

World J Gastroenterol 2024 February 21; 30(7): 614-778



EDITORIAL

- 614 Pathophysiology of severe gallstone pancreatitis: A new paradigm
Isogai M
- 624 Trauma to the solid abdominal organs: The missed dark box of colonoscopy
Emara MH, Mazid U, Elshaer YA, Elkerdawy MA, Malik DF, Mahros AM
- 631 From prediction to prevention: Machine learning revolutionizes hepatocellular carcinoma recurrence monitoring
Ramírez-Mejía MM, Méndez-Sánchez N
- 636 Muscle strength and non-alcoholic fatty liver disease/metabolic-associated fatty liver disease
Hao XY, Zhang K, Huang XY, Yang F, Sun SY

MINIREVIEWS

- 644 Colon and rectal cancer: An emergent public health problem
Pinheiro M, Moreira DN, Ghidini M
- 652 Recent advances in age-related metabolic dysfunction-associated steatotic liver disease
He QJ, Li YF, Zhao LT, Lin CT, Yu CY, Wang D
- 663 Current landscape of preoperative neoadjuvant therapies for initial resectable colorectal cancer liver metastasis
Cheng XF, Zhao F, Chen D, Liu FL

ORIGINAL ARTICLE

Retrospective Study

- 673 Endoscopic features and treatments of gastric cystica profunda
Geng ZH, Zhu Y, Fu PY, Qu YF, Chen WF, Yang X, Zhou PH, Li QL

Observational Study

- 685 Red cell distribution width/platelet ratio estimates the 3-year risk of decompensation in Metabolic Dysfunction-Associated Steatotic Liver Disease-induced cirrhosis
Dallio M, Romeo M, Vaia P, Auletta S, Mammone S, Cipullo M, Sapio L, Ragone A, Niosi M, Naviglio S, Federico A

Prospective Study

- 705 Gastrointestinal contrast-enhanced ultrasonography for diagnosis and treatment of peptic ulcer in children
Zhang YH, Xu ZH, Ni SS, Luo HX

Basic Study

- 714** Erlotinib combination with a mitochondria-targeted ubiquinone effectively suppresses pancreatic cancer cell survival
Leung PY, Chen W, Sari AN, Sitaram P, Wu PK, Tsai S, Park JI
- 728** Milk fat globule epidermal growth factor 8 alleviates liver injury in severe acute pancreatitis by restoring autophagy flux and inhibiting ferroptosis in hepatocytes
Cui Q, Liu HC, Liu WM, Ma F, Lv Y, Ma JC, Wu RQ, Ren YF

SYSTEMATIC REVIEWS

- 742** Diagnostic and therapeutic role of endoscopic ultrasound in liver diseases: A systematic review and meta-analysis
Gadour E, Awad A, Hassan Z, Shrwani KJ, Miutescu B, Okasha HH

META-ANALYSIS

- 759** Metformin and pancreatic neuroendocrine tumors: A systematic review and meta-analysis
Cigrovski Berkovic M, Coppola A, Sesa V, Mrzljak A, Lai Q

LETTER TO THE EDITOR

- 770** Complementary comments on metastatic liver lesions with exceptional and rare cases
Memis KB, Aydin S
- 774** Endoscopic ultrasonography-related diagnostic accuracy and clinical significance on small rectal neuroendocrine neoplasms
Weng J, Chen YF, Li SH, Lv YH, Chen RB, Xu GL, Lin SY, Bai KH

ABOUT COVER

Editorial Board Member of *World Journal of Gastroenterology*, Júlio Maria Fonseca Chebli, MD, PhD, Associate Professor, Professor, Research Scientist, Department of Medicine, Inflammatory Bowel disease Center, University Hospital of the Federal University, Juiz de Fora 36036-247, Minas Gerais, Brazil. julio.chebli@medicina.ufjf.br

AIMS AND SCOPE

The primary aim of *World Journal of Gastroenterology* (WJG, *World J Gastroenterol*) is to provide scholars and readers from various fields of gastroenterology and hepatology with a platform to publish high-quality basic and clinical research articles and communicate their research findings online. WJG mainly publishes articles reporting research results and findings obtained in the field of gastroenterology and hepatology and covering a wide range of topics including gastroenterology, hepatology, gastrointestinal endoscopy, gastrointestinal surgery, gastrointestinal oncology, and pediatric gastroenterology.

INDEXING/ABSTRACTING

The WJG is now abstracted and indexed in Science Citation Index Expanded (SCIE), MEDLINE, PubMed, PubMed Central, Scopus, Reference Citation Analysis, China Science and Technology Journal Database, and Superstar Journals Database. The 2023 edition of Journal Citation Reports® cites the 2022 impact factor (IF) for WJG as 4.3; Quartile category: Q2. The WJG's CiteScore for 2021 is 8.3.

RESPONSIBLE EDITORS FOR THIS ISSUE

Production Editor: Yi-Xuan Cai; **Production Department Director:** Xu Guo; **Editorial Office Director:** Jia-Ru Fan.

NAME OF JOURNAL

World Journal of Gastroenterology

ISSN

ISSN 1007-9327 (print) ISSN 2219-2840 (online)

LAUNCH DATE

October 1, 1995

FREQUENCY

Weekly

EDITORS-IN-CHIEF

Andrzej S Tarnawski

EXECUTIVE ASSOCIATE EDITORS-IN-CHIEF**EDITORIAL BOARD MEMBERS**

<http://www.wjgnet.com/1007-9327/editorialboard.htm>

PUBLICATION DATE

February 21, 2024

COPYRIGHT

© 2024 Baishideng Publishing Group Inc

PUBLISHING PARTNER

Shanghai Pancreatic Cancer Institute and Pancreatic Cancer Institute, Fudan University
Biliary Tract Disease Institute, Fudan University

INSTRUCTIONS TO AUTHORS

<https://www.wjgnet.com/bpg/gerinfo/204>

GUIDELINES FOR ETHICS DOCUMENTS

<https://www.wjgnet.com/bpg/GerInfo/287>

GUIDELINES FOR NON-NATIVE SPEAKERS OF ENGLISH

<https://www.wjgnet.com/bpg/gerinfo/240>

PUBLICATION ETHICS

<https://www.wjgnet.com/bpg/GerInfo/288>

PUBLICATION MISCONDUCT

<https://www.wjgnet.com/bpg/gerinfo/208>

Xian-Jun Yu (Pancreatic Oncology), Jian-Gao Fan (Chronic Liver Disease), Hou-Bao Liu (Biliary Tract Disease)

ARTICLE PROCESSING CHARGE

<https://www.wjgnet.com/bpg/gerinfo/242>

STEPS FOR SUBMITTING MANUSCRIPTS

<https://www.wjgnet.com/bpg/GerInfo/239>

ONLINE SUBMISSION

<https://www.f6publishing.com>

PUBLISHING PARTNER'S OFFICIAL WEBSITE

<https://www.shca.org.cn>
<https://www.zs-hospital.sh.cn>



Retrospective Study

Endoscopic features and treatments of gastric cystica profunda

Zi-Han Geng, Yan Zhu, Pei-Yao Fu, Yi-Fan Qu, Wei-Feng Chen, Xia Yang, Ping-Hong Zhou, Quan-Lin Li

Specialty type: Gastroenterology and hepatology

Provenance and peer review:

Unsolicited article; Externally peer reviewed.

Peer-review model: Single blind

Peer-review report's scientific quality classification

Grade A (Excellent): 0
Grade B (Very good): 0
Grade C (Good): 0
Grade D (Fair): 0
Grade E (Poor): 0

P-Reviewer: Shahidi N, Canada

Received: December 11, 2023

Peer-review started: December 11, 2023

First decision: December 19, 2023

Revised: December 25, 2023

Accepted: January 22, 2024

Article in press: January 22, 2024

Published online: February 21, 2024



Zi-Han Geng, Yan Zhu, Pei-Yao Fu, Yi-Fan Qu, Wei-Feng Chen, Xia Yang, Ping-Hong Zhou, Quan-Lin Li, Endoscopy Center and Endoscopy Research Institute, Zhongshan Hospital, Fudan University, Shanghai 200032, China

Corresponding author: Ping-Hong Zhou, FASGE, MD, Chief Physician, Doctor, Surgeon, Teacher, Endoscopy Center and Endoscopy Research Institute, Zhongshan Hospital, Fudan University, No. 180 Fenglin Road, Xuhui District, Shanghai 200032, China.

zhou.pinghong@zs-hospital.sh.cn

Abstract

BACKGROUND

Gastric cystica profunda (GCP) represents a rare condition characterized by cystic dilation of gastric glands within the mucosal and/or submucosal layers. GCP is often linked to, or may progress into, early gastric cancer (EGC).

AIM

To provide a comprehensive evaluation of the endoscopic features of GCP while assessing the efficacy of endoscopic treatment, thereby offering guidance for diagnosis and treatment.

METHODS

This retrospective study involved 104 patients with GCP who underwent endoscopic resection. Alongside demographic and clinical data, regular patient follow-ups were conducted to assess local recurrence.

RESULTS

Among the 104 patients diagnosed with GCP who underwent endoscopic resection, 12.5% had a history of previous gastric procedures. The primary site predominantly affected was the cardia (38.5%, $n = 40$). GCP commonly exhibited intraluminal growth (99%), regular presentation (74.0%), and ulcerative mucosa (61.5%). The leading endoscopic feature was the mucosal lesion type (59.6%, $n = 62$). The average maximum diameter was 20.9 ± 15.3 mm, with mucosal involvement in 60.6% ($n = 63$). Procedures lasted 73.9 ± 57.5 min, achieving complete resection in 91.3% ($n = 95$). Recurrence (4.8%) was managed *via* either surgical intervention ($n = 1$) or through endoscopic resection ($n = 4$). Final pathology confirmed that 59.6% of GCP cases were associated with EGC. Univariate analysis indicated that elderly males were more susceptible to GCP associated with EGC. Conversely, multivariate analysis identified lesion morphology and endoscopic features as significant risk factors. Survival analysis demonstrated no statistically significant difference in recurrence between GCP

with and without EGC ($P = 0.72$).

CONCLUSION

The findings suggested that endoscopic resection might serve as an effective and minimally invasive treatment for GCP with or without EGC.

Key Words: Gastric cystica profunda; Early gastric cancer; Endoscopic features; Endoscopic resection; Endoscopy

©The Author(s) 2024. Published by Baishideng Publishing Group Inc. All rights reserved.

Core Tip: Gastric cystica profunda (GCP) associated early gastric cancer (EGC) was found to be relatively common. Irregular morphology and mucosal lesion type might be the risk factors for development of EGC in GCP. Endoscopic resection can be recommended as an effective and minimally invasive treatment for GCP with or without EGC.

Citation: Geng ZH, Zhu Y, Fu PY, Qu YF, Chen WF, Yang X, Zhou PH, Li QL. Endoscopic features and treatments of gastric cystica profunda. *World J Gastroenterol* 2024; 30(7): 673-684

URL: <https://www.wjgnet.com/1007-9327/full/v30/i7/673.htm>

DOI: <https://dx.doi.org/10.3748/wjg.v30.i7.673>

INTRODUCTION

Gastric cystica profunda (GCP) represents a rare gastric lesion characterized by hyperplasia of connective tissues within the interstitium of the glands, involving the submucosal layer and occasionally extending to the muscularis propria of the stomach[1]. Initially, GCP was believed to be an inflammatory pseudotumor associated with ischemia, chronic inflammation, and mucosal defects that may arise from surgical procedures, biopsies, or polypectomies[2]. Widespread chronic active or atrophic gastritis is considered a significant contributing factor to the development of GCP[3]. Over recent years, the emergence of advanced endoscopic techniques such as endoscopic ultrasonography (EUS) and endoscopic resection has led to a gradual increase in the detection of non-surgically resected GCP cases.

Patients with GCP may either remain asymptomatic or present with non-specific digestive symptoms, including abdominal pain and belching[4]. Owing to the unremarkable clinical characteristics and nonspecific endoscopic manifestations, most clinicians possess limited understanding of GCP. Furthermore, GCP has been regarded as a potential premalignant lesion[5]; hence, the endoscopic diagnosis and early excision of GCP are deemed crucial[6,7]. In this study, we conducted a retrospective analysis of 104 cases of GCP treated by endoscopic resection at our center from October 2011 to December 2022. Our analysis was based on their clinical manifestations, endoscopic findings, pathological results, and treatments. The primary objectives were to delineate the endoscopic features of GCP associated with early gastric cancer (EGC) and to assess the impact of endoscopic resection on the diagnosis and treatment of GCP with EGC.

MATERIALS AND METHODS

Patients

We conducted a single-center retrospective study involving 104 consecutive patients diagnosed with GCP who underwent endoscopic resection at Zhongshan Hospital, Fudan University (Shanghai, China) between October 2011 and December 2022. Only patients with complete demographic and clinical information, along with available follow-up data, were included in the study. Patients were assessed based on findings from endoscopy, computed tomography (CT) scans, or EUS during the preoperative phase. All patients with suspected GCP following endoscopic examination underwent biopsy for pathological confirmation. Lesion characteristics, endoscopic methods, complications, *en-bloc* resection rate, complete resection rate, and the occurrence of local recurrence were evaluated for all patients. This study was approved by the Ethics Committee of Zhongshan Hospital in accordance with the Declaration of Helsinki (B2021-029), and written consent was obtained from all participating patients.

Lesion classification and pathological examination

In this study, lesions were categorized into four types: Mucosal lesion type, polypoid type, submucosal lesion type, and thickened mucosa with rough wrinkles type (Figure 1A-D). According to the pathological diagnostic criteria for GCP, the presence of cystic structure expansion within the mucosal muscle layer and submucosal layer could confirm the diagnosis [8]. Building upon this criterion, the presence of cancerous changes in the gastric mucosal glands, with the lesion tissue confined to the mucosal and submucosal layers, led to a diagnosis of GCP with EGC (Figure 2). Each case was independently reevaluated by two experienced pathologists in a blinded manner, without access to clinical or endoscopic information.

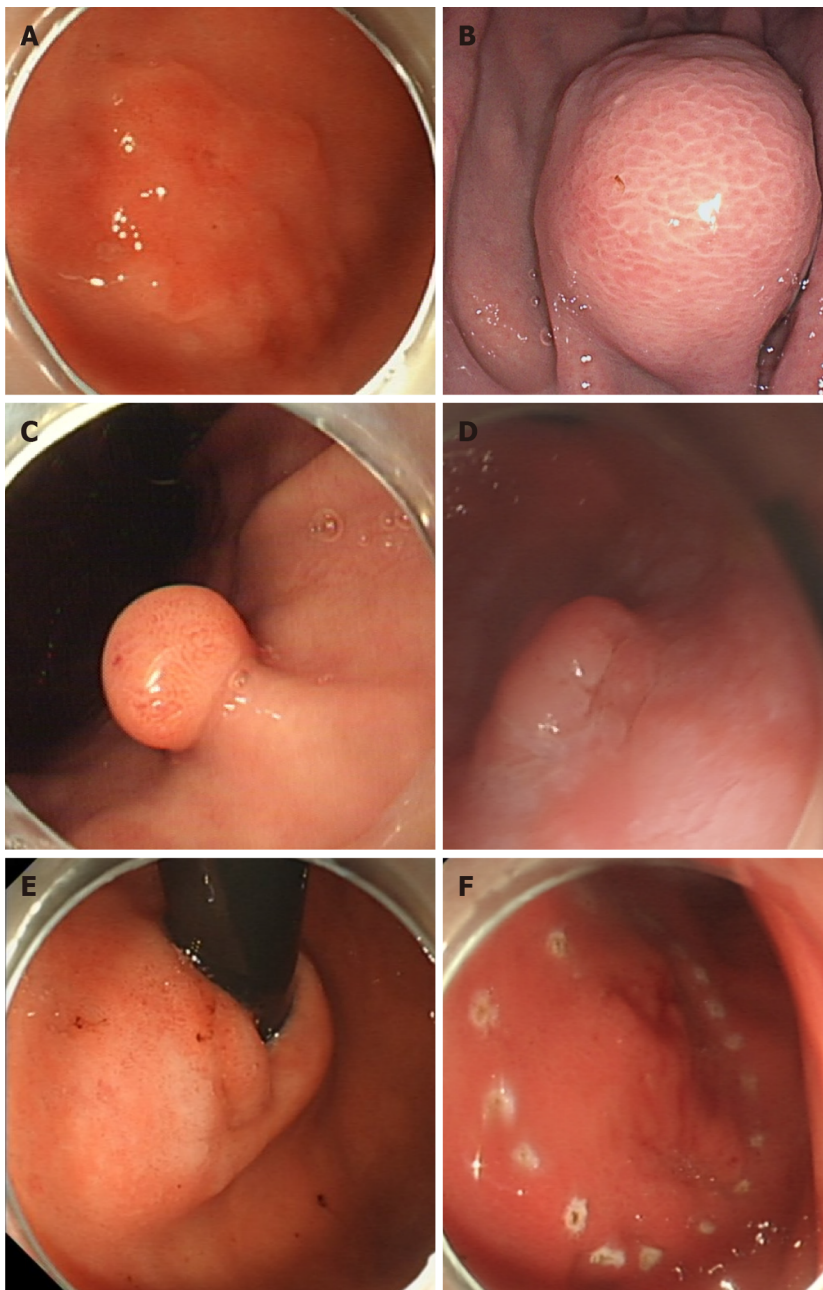

Figure 1 Classification of gastric cystica profunda lesions. A: Mucosal lesion type; B: Submucosal lesion type; C: Polypoid type; D: Thickened mucosa with rough wrinkles type; E and F: Irregular mucosal lesion type in gastric cystica profunda.

Moreover, irregular shapes of GCP primarily encompassed three types: Mucosal lesion type, polypoid type, and submucosal lesion type. The irregular mucosal lesion type manifested as uneven surfaces with raised and depressed areas, often accompanied by surface erosion or ulcers. Irregular polypoid type GCP referred to type III and IV polyps in the Yamada classification[9]. As for the irregularity of the submucosal lesion type, it mainly denoted an irregular shape, presenting as lobulated or branching[10].

Endoscopic resection method and outcome assessments

The choice of endoscopic resection for GCP depended on the appearance during endoscopy. If it appeared as a mucosal lesion, submucosal tumor, or thickened and folded mucosa, then endoscopic submucosal dissection (ESD) would be employed. During ESD, operators cut the mucosa, dissected the submucosal layer, and subsequently removed the tumor after locating the lesions. If it appeared to be polyp-like and raised, then endoscopic mucosal resection (EMR) or electric cutting would be performed.

Following endoscopic resection, a nasogastric tube was inserted to both decompress and monitor potential delayed bleeding from the wound. Additionally, we monitored postoperative symptoms. In cases where patients experienced persistent fever, hematemesis, melena, or pain, emergency endoscopy and CT scans were conducted. Moreover, proton pump inhibitors, antibiotics, and hemocoagulase injections were administered.

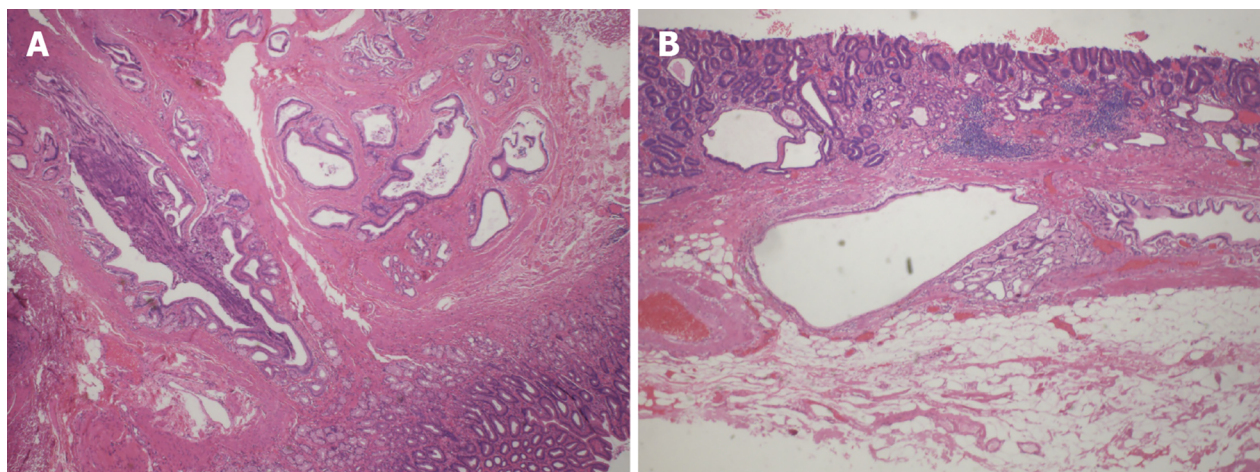

Figure 2 Pathological images of gastric cystica profunda and gastric cystica profunda with early gastric cancer. A: Gastric cystica profunda; B: Gastric cystica profunda with early gastric cancer.

Endoscopic outcome assessments included: (1) The duration of procedure and hospital stay; (2) *en-bloc* resection (the excision of the tumor was performed in one piece without fragmentation) and complete resection (based on *en-bloc* resection, the excision was performed in a manner that ensures the absence of discernible residual tumors upon macroscopic evaluation at the resection site, coupled with negative margins upon pathologic examination); and (3) complications and local recurrence.

Follow-up

Patients underwent regular follow-up for the assessment of wound healing and the detection of local recurrence through endoscopy at 6 months post-resection. In cases where patients experienced relapses, EUS and CT scans were conducted to check for recurrent lesions.

Statistical analysis

Continuous variables were presented as means and SD, while categorical variables were displayed as numbers and percentages. Statistical analysis was performed using SPSS 26.0 and R 4.0.2.

RESULTS

Clinical characteristics of the patients

A total of 104 consecutive patients, including 27 women and 77 men, with a mean age of 63.4 ± 11.0 years, were diagnosed with GCP and underwent endoscopic resection at Zhongshan Hospital, Fudan University in Shanghai, China. Among these patients, 12.5% had a history of prior gastric endoscopic or surgical treatment. The majority of patients were asymptomatic ($n = 66$, 63.5%), while 28 (26.9%) reported experiencing epigastric discomfort. Additionally, other symptoms such as regurgitation and melena were also observed (Table 1).

Characteristics of lesions

The most commonly involved sites were the cardia ($n = 40$, 38.5%), followed by the gastric body ($n = 35$, 33.7%), gastric antrum ($n = 21$, 20.2%), and gastric fundus ($n = 8$, 7.7%). Furthermore, 13 patients (12.5%) with GCP had a history of gastric endoscopic or surgical treatment. Among them, three patients had a history of gastrectomy, where GCP occurred specifically at the cardia, particularly at the anastomotic site. Additionally, ten patients with GCP had undergone previous gastric endoscopic procedures, and seven of these GCP cases (70%) were located at the sites of prior gastric endoscopic interventions.

It was observed that 99% of GCP cases manifested an intraluminal growth pattern. In terms of morphology, 74.0% of GCP presented as regular, while 61.5% exhibited an ulcerative mucosa. The most common endoscopic feature was the mucosal lesion type ($n = 62$, 59.6%), including IIa ($n = 29$), IIa+IIc ($n = 4$), and IIc ($n = 29$), followed by polypoid type ($n = 23$, 22.1%), submucosal lesion type ($n = 17$, 16.3%), and thickened mucosa with rough wrinkles type ($n = 1$, 1.0%). The maximum diameter ranged from 20.9 ± 15.3 mm. The mucosa was the most commonly involved layer ($n = 63$, 60.6%), followed by the submucosa ($n = 40$, 38.5%), and muscularis propria ($n = 1$, 1.0%; Table 1).

We conducted further comparisons of the endoscopic features between the regular ($n = 77$) and irregular ($n = 27$) lesions. We found that the irregular lesion group predominantly consisted of mucosal lesion type ($n = 17$, 63.0%), polypoid type ($n = 4$, 14.8%), and submucosal lesion type ($n = 6$, 22.2%; Supplementary Table 1).

Table 1 Demographic information, lesion characteristics, and procedural outcomes of early gastric cancer, *n* (%)

GCP (<i>n</i> = 104)	
Demographic information	
Male	77 (74.0)
Age (yr), mean \pm SD	63.4 \pm 11.0
History of gastric endoscopic or surgical treatment	13 (12.5)
Symptom	
Asymptomatic	66 (63.5)
Epigastric discomfort	28 (26.9)
Regurgitation	8 (7.7)
Melena	2 (1.9)
Lesion characteristics	
Growth pattern	
Intraluminal growth	103 (99.0)
Extraluminal growth	1 (1.0)
Morphology	
Regular	77 (74.0)
Irregular	27 (26.0)
Mucosa	
Smooth	40 (38.5)
Ulcerative	64 (61.5)
Max diameter (mm), mean \pm SD	20.9 \pm 15.3
Location	
Cardia	40 (38.5)
Gastric fundus	8 (7.7)
Gastric body	35 (33.7)
Gastric antrum	21 (20.2)
Endoscopic features	
Mucosal lesion type	62 (59.6)
IIa	29 (46.8)
IIa + IIc	4 (6.5)
IIc	29 (46.8)
Polypoid type	23 (22.1)
Submucosal lesion type	17 (16.3)
Thickened mucosa with rough wrinkles type	2 (1.9)
Infiltration depth	
Mucosa	63 (60.6)
Submucosa	40 (38.5)
Muscularis propria	1 (1.0)
GCP with EGC	62 (59.6)
Procedural outcomes	
Endoscopic methods	
Electric cutting	7 (6.7)

EMR	11 (10.6)
ESD	80 (76.9)
ESE	6 (5.8)
<i>En-bloc</i> resection	95 (91.3)
Complete resection	95 (91.3)
Suture method	
Unstitched	62 (59.6)
Metal clip	40 (38.5)
Nylon rope	1 (1.0)
Metal clip and nylon rope	1 (1.0)
Surgery time (min), mean \pm SD	73.9 \pm 57.5
Complications	1 (1.0)
Hospital stay (d), mean \pm SD	3.4 \pm 2.3
Additional surgery	1 (1.0)
Recurrence	5 (4.8)

EMR: Endoscopic mucosal resection; ESD: Endoscopic submucosal dissection; ESE: Endoscopic submucosal excavation; GCP: Gastric cystica profunda; EGC: Early gastric cancer.

Endoscopic methods and outcomes

Endoscopic resection stands as the primary treatment for GCP. In this study, all 104 patients underwent endoscopic resection, including electric cutting ($n = 7$, 6.7%), EMR ($n = 11$, 10.6%), ESD ($n = 80$, 76.9%), and endoscopic submucosal excavation ($n = 6$, 5.8%). The suture methods employed included a metal clip ($n = 40$, 38.5%), nylon rope ($n = 1$, 1.0%), and a combination of a metal clip and nylon rope ($n = 1$, 1.0%). The average duration ranged from 73.9 ± 57.5 min. Overall, *en-bloc* resection was performed for 95 GCP cases (91.3%), and complete resection was achieved in 95 cases (91.3%; [Table 1](#)). Further analysis revealed no statistical difference in the rates of *en-bloc* and complete resection between irregular and regular GCP groups ([Supplementary Table 1](#)).

The average duration of hospital stay was 3.4 ± 2.3 d. One patient (1.0%) experienced delayed wound bleeding and required the use of a nylon rope to stop the bleeding. Another patient (1.0%) underwent additional surgery subsequent to endoscopic resection due to pathologic findings indicating invasion of gastric cancer into the submucosa. Recurrence was observed in five patients (4.8%). Among these cases, only one patient had undergone incomplete resection. Ultimately, one patient received treatment through surgery, while the remaining four underwent endoscopic resection ([Table 1](#)). Patients undergoing surgery received a pathological diagnosis of gastric cancer, whereas those undergoing endoscopic resection were all diagnosed with GCP without concomitant EGC.

Comparisons between GCP with EGC and GCP without EGC groups

According to the pathologic examination, 59.6% of patients were found to have concomitant EGC. Moreover, we observed significant differences in six variables (sex, age, morphology, mucosa, location, and endoscopic features) between the groups with GCP and those with GCP accompanied by EGC ([Table 2](#)). As mucosa and endoscopic features exhibited a significant correlation, the multivariate logistic regression considered five explanatory variables (sex, age, morphology, location, and endoscopic features). The analysis demonstrated that irregular morphology and mucosal lesion type were significant risk factors for GCP accompanied by EGC ($P < 0.05$; [Table 3](#), [Figure 1E](#) and [F](#)). The sensitivity analysis depicted the variable importance of risk factors for GCP accompanied by EGC (as shown in [Figure 3](#)). Furthermore, survival analysis indicated no statistical difference in recurrence between the groups with GCP accompanied by EGC and those without EGC ($P = 0.72$; [Figure 4](#)).

DISCUSSION

Given the limited literature and reports on GCP, our research might hold significance in raising awareness of GCP as a high-risk factor for EGC. Clinical differentiation from conditions such as hypertrophic gastritis, mesenchymal tumors, gastric cancer, and ectopic pancreas is crucial. Due to GCP's malignant potential, prompt removal through endoscopy or surgery is essential, coupled with regular postoperative follow-up[11]. In this study, we delineated the endoscopic features of GCP and evaluated the impact of endoscopic resection on the diagnosis and treatment of GCP.

Table 2 Demographic information, lesion characteristics, and procedural outcomes of the early gastric cancer without early gastric cancer s and early gastric cancer with early gastric cancer s groups, *n* (%)

	GCP without EGCs (<i>n</i> = 42)	GCP with EGCs (<i>n</i> = 62)	<i>P</i> value
Demographic information			
Male	23 (54.8)	54 (87.1)	< 0.001
Age (yr), mean ± SD	58.5 ± 11.9	66.7 ± 9.1	< 0.001
History of gastric endoscopic or surgical treatment	4 (9.5)	9 (14.5)	0.450
Symptom			0.158
Asymptomatic	23 (54.8)	43 (69.4)	
Epigastric discomfort	15 (35.7)	13 (21.0)	
Regurgitation	4 (9.5)	4 (6.5)	
Melena	0 (0)	2 (3.2)	
Lesion characteristics			
Growth pattern			1.000
Intraluminal growth	42 (100)	61 (98.4)	
Extraluminal growth	0 (0)	1 (1.6)	
Morphology			0.007
Regular	37 (88.1)	40 (64.5)	
Irregular	5 (11.9)	22 (35.5)	
Mucosa			< 0.001
Smooth	27 (64.3)	13 (21.0)	
Ulcerative	15 (35.7)	49 (79.0)	
Max diameter (mm), mean ± SD	18.0 ± 14.4	22.9 ± 15.7	0.110
Location			0.003
Cardia	9 (21.4)	31 (50.0)	
Gastric fundus	7 (16.7)	1 (1.6)	
Gastric body	16 (38.1)	19 (30.6)	
Gastric antrum	10 (23.8)	11 (17.7)	
Endoscopic features			< 0.001
Mucosal lesion type	8 (19.0)	54 (87.1)	
IIa	6 (75.0)	23 (42.6)	
IIa + IIc	0 (0)	4 (7.4)	
IIc	2 (25.0)	27 (50.0)	
Polypoid type	19 (45.2)	4 (6.5)	
Submucosal lesion type	13 (31.0)	4 (6.5)	
Thickened mucosa with rough wrinkles type	2 (4.8)	0 (0)	
Infiltration depth			0.363
Mucosa	24 (57.1)	39 (62.9)	
Submucosa	17 (40.5)	23 (37.1)	
Muscularis propria	1 (2.4)	0 (0)	
Procedural outcomes			
Endoscopic methods			< 0.001
Electric cutting	7 (16.7)	0 (0)	

EMR	11 (26.2)	0 (0)	
ESD	18 (42.9)	62 (100)	
ESE	6 (14.3)	0 (0)	
<i>En-bloc</i> resection	38 (90.5)	57 (91.9)	1.000
Complete resection	38 (90.5)	57 (91.9)	1.000
Suture method			0.011
Unstitched	18 (42.9)	44 (71)	
Metal clip	23 (54.8)	17 (27.4)	
Nylon rope	1 (2.4)	0 (0)	
Metal clip and nylon rope	0 (0)	1 (1.6)	
Surgery time (min), mean \pm SD	38.5 \pm 38.6	96.6 \pm 56.3	< 0.001
Complications	1 (2.4)	0 (0)	0.404
Hospital stay (d), mean \pm SD	2.6 \pm 1.8	3.9 \pm 2.5	0.006
Additional surgery	0 (0)	1 (1.6)	1.000
Recurrence	2 (4.8)	3 (4.8)	1.000

EMR: Endoscopic mucosal resection; ESD: Endoscopic submucosal dissection; ESE: Endoscopic submucosal excavation; GCP: Gastric cystica profunda; EGC: Early gastric cancer.

Table 3 Multivariate logistic regression analysis for gastric cystica profunda with early gastric cancers

Factors	Multivariate analysis		
	OR [95%CI]	β coefficient	P value
Location			
Cardia	1		
Non-cardia	0.881 [0.226-3.424]	-0.126	0.853
Sex			
Male	3.323 [0.771-14.764]	1.201	0.104
Female	1		
Morphology			
Regular	1		
Irregular	15.278 [2.965-111.712]	2.726	0.003
Endoscopic features			
Mucosal lesion type	1		
Non-mucosal lesion type	0.029 [0.006-0.108]	-3.531	< 0.001
Age	1.026 [0.968-1.090]	0.025	0.392

OR: Odds ratio.

Out of the five patients with GCP who experienced recurrence, only one had a recurrence at the original resection site. The remaining four recurrences occurred at sites distinct from the original resection site. Additionally, the patient who experienced a recurrence at the original site had multiple lesions and was unable to undergo *en-bloc* resection at that time. Hence, it can be inferred that ESD is effective for lesions necessitating *en-bloc* resection.

GCP is typically regarded as a benign lesion, yet it can serve as a precancerous gastric condition. Given that GCP is commonly associated with gastric adenocarcinoma or EGC, its malignant potential should be underscored. In our study, we noted that 59.6% of GCP cases were linked with EGC. Through multivariate and sensitivity analyses, irregular morphology and mucosal lesion type emerged as significant risk factors for GCP accompanied by EGC. The mucosal lesion type encompassed IIa (mucosal flat elevation), IIa+IIc (mucosal flat elevation with mild depression), and IIc (mild

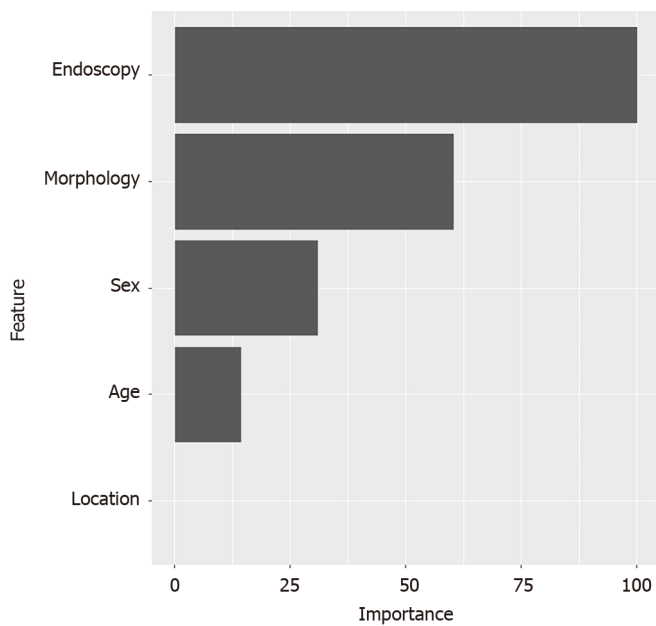

Figure 3 Significance of variable risk factors for gastric cystica profunda with early gastric cancer.

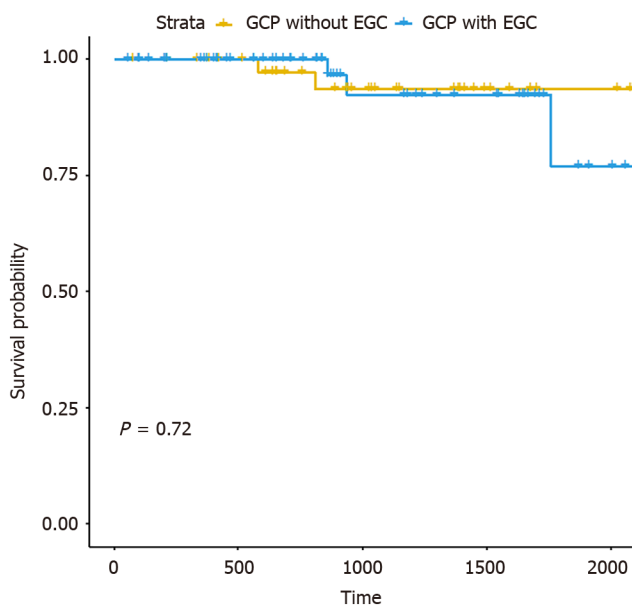

Figure 4 Survival analysis suggested that there was no statistical difference in recurrence between gastric cystica profunda groups with and without early gastric cancer ($P = 0.72$). GCP: Gastric cystica profunda; EGC: Early gastric cancer.

depression). Considering that EGC typically presents as mucosal lesions, it is evident that GCP featuring mucosal lesion types pose a heightened risk for EGC. An asymmetric expansion of glands in the mucosa and submucosa can lead to irregularities, resulting in the appearance of raised and depressed areas, often accompanied by erosion or ulcers. Consequently, the irregular morphology of GCP is deemed a high-risk factor for EGC. Whenever feasible, we recommend endoscopic resection for GCP, particularly when irregular morphology or mucosal lesion type is apparent, as this signifies a heightened risk of concurrent EGC.

The *en-bloc* resection and complete resection showed no difference between GCP with EGC and GCP without EGC groups. Additionally, there were no differences in complications, additional surgery, or recurrence between these two groups. These findings suggest that there is no disparity in the efficacy of endoscopic resection for GCP, regardless of the presence or absence of EGC. Therefore, similar to ESD for EGC with infiltration depth ≤ 500 μm , ESD emerges as a safe and effective minimally invasive treatment for GCP, irrespective of the presence of concurrent EGC.

To determine whether the irregular shape of GCP impacted *en-bloc* and complete resection rates, we compared the rates between groups with regular and irregular shapes. Our analysis revealed no statistically significant difference, suggesting that endoscopy can achieve *en-bloc* or complete resection even for GCPs with irregular shapes.

Despite the promising results, this study had certain limitations, including a small sample size and potential bias inherent in the retrospective design. Further research is imperative to gain a more comprehensive understanding of the natural progression of GCP and its malignant potential.

In summary, irregular shapes and mucosal lesion types observed during endoscopy might serve as high-risk factors for GCP with EGC. Future studies should aim to clarify the disease's natural progression and its malignant potential. Notably, ESD might be a secure and efficacious minimally invasive treatment, regardless of the presence of EGC.

CONCLUSION

The findings suggested that endoscopic resection might serve as an effective and minimally invasive treatment for GCP with or without EGC.

ARTICLE HIGHLIGHTS

Research background

Gastric cystica profunda (GCP) is an uncommon gastric lesion characterized by hyperplasia of connective tissues within the interstitium of the glands, involving the submucosal layer or even the muscularis propria of the stomach. Widespread chronic active or atrophic gastritis is considered a significant factor contributing to GCP. Patients with GCP may either be asymptomatic or present with non-specific digestive symptoms such as abdominal pain and belching. Due to the indistinct clinical characteristics and non-specific endoscopic manifestations, most clinicians have limited understanding of GCP. Additionally, GCP has been regarded as a potential premalignant lesion. Endoscopic identification of irregular shapes and mucosal lesion types may serve as high-risk factors for GCP associated with early gastric cancer (EGC). Irrespective of EGC presence, endoscopic submucosal dissection emerges as a secure and effective minimally invasive treatment.

Research motivation

Patients with GCP may either remain asymptomatic or present with non-specific digestive symptoms, including abdominal pain and belching. Owing to the unremarkable clinical characteristics and nonspecific endoscopic manifestations, most clinicians possess limited understanding of GCP. Furthermore, GCP has been regarded as a potential premalignant lesion; hence, the endoscopic diagnosis and early excision of GCP are deemed crucial. In this study, we conducted a retrospective analysis of 104 cases of GCP treated by endoscopic resection at our center from October 2011 to December 2022. Our analysis was based on their clinical manifestations, endoscopic findings, pathological results, and treatments. The primary objectives were to delineate the endoscopic features of GCP associated with EGC and to assess the impact of endoscopic resection on the diagnosis and treatment of GCP with EGC.

Research objectives

Given the limited literature and reports on GCP, our research might hold significance in raising awareness of GCP as a high-risk factor for EGC. Clinical differentiation from conditions such as hypertrophic gastritis, mesenchymal tumors, gastric cancer, and ectopic pancreas is crucial. Due to GCP's malignant potential, prompt removal through endoscopy or surgery is essential, coupled with regular postoperative follow-up. In this study, we delineated the endoscopic features of GCP and evaluated the impact of endoscopic resection on the diagnosis and treatment of GCP.

Research methods

This retrospective study involved 104 patients with GCP who underwent endoscopic resection. Alongside demographic and clinical data, regular patient follow-ups were conducted to assess local recurrence.

Research results

Among the 104 patients diagnosed with GCP who underwent endoscopic resection, 12.5% had a history of previous gastric procedures. The primary site predominantly affected was the cardia (38.5%, $n = 40$). GCP commonly exhibited intraluminal growth (99%), regular presentation (74.0%), and ulcerative mucosa (61.5%). The leading endoscopic feature was the mucosal lesion type (59.6%, $n = 62$). The average maximum diameter was 20.9 ± 15.3 mm, with mucosal involvement in 60.6% ($n = 63$). Procedures lasted 73.9 ± 57.5 min, achieving complete resection in 91.3% ($n = 95$). Recurrence (4.8%) was managed *via* either surgical intervention ($n = 1$) or through endoscopic resection ($n = 4$). Final pathology confirmed that 59.6% of GCP cases were associated with EGC. Univariate analysis indicated that elderly males were more susceptible to GCP associated with EGC. Conversely, multivariate analysis identified lesion morphology and endoscopic features as significant risk factors. Survival analysis demonstrated no statistically significant difference in recurrence between GCP with and without EGC ($P = 0.72$).

Research conclusions

The findings suggested that endoscopic resection might serve as an effective and minimally invasive treatment for GCP with or without EGC.

Research perspectives

Further research is imperative to gain a more comprehensive understanding of the natural progression of GCP and its malignant potential.

FOOTNOTES

Co-first authors: Zi-Han Geng and Yan Zhu.

Co-corresponding authors: Ping-Hong Zhou and Quan-Lin Li.

Author contributions: Geng ZH contributed equally to conceptualization, data curation, formal analysis, investigation, methodology, software, validation, and visualization, with a lead role in writing the original draft and leading the writing, review, and editing process; Zhu Y contributed equally to conceptualization and software, with equal roles in writing the original draft and writing, review, and editing; Fu PY contributed equally to conceptualization, software, and writing the original draft, with a lead role in writing, review, and editing; Qu YF contributed equally to conceptualization, software, and writing the original draft, with a lead role in writing, review, and editing; Chen WF contributed equally to conceptualization and data curation; Yang X contributed equally to conceptualization and supervision; Zhou PH contributed equally to conceptualization and supervision; Li QL contributed equally to conceptualization and supervision.

Supported by the 74th General Support of China Postdoctoral Science Foundation, No. 2023M740675; the National Natural Science Foundation of China, No. 82170555; Shanghai Academic/Technology Research Leader, No. 22XD1422400; Shuguang Program of Shanghai Education Development Foundation and Shanghai Municipal Education Commission, No. 2022SG06; and Shanghai "Rising Stars of Medical Talent" Youth Development Program, No. 20224Z0005.

Institutional review board statement: This study was approved by the Ethics Committee of Zhongshan Hospital in accordance with the Declaration of Helsinki (B2021-029), and written consent was obtained from all participating patients.

Informed consent statement: The written consent was obtained from all participating patients.

Conflict-of-interest statement: All the authors report no relevant conflicts of interest for this article.

Data sharing statement: No additional data are available.

Open-Access: This article is an open-access article that was selected by an in-house editor and fully peer-reviewed by external reviewers. It is distributed in accordance with the Creative Commons Attribution NonCommercial (CC BY-NC 4.0) license, which permits others to distribute, remix, adapt, build upon this work non-commercially, and license their derivative works on different terms, provided the original work is properly cited and the use is non-commercial. See: <https://creativecommons.org/licenses/by-nc/4.0/>

Country/Territory of origin: China

ORCID number: Pei-Yao Fu 0000-0002-8816-651X; Wei-Feng Chen 0000-0002-4485-9461; Ping-Hong Zhou 0000-0002-5434-0540; Quan-Lin Li 0000-0002-9108-8786.

S-Editor: Li L

L-Editor: A

P-Editor: Li L

REFERENCES

- 1 **Littler ER**, Gleibermann E. Gastritis cystica polyposa. (Gastric mucosal prolapse at gastroenterostomy site, with cystic and infiltrative epithelial hyperplasia). *Cancer* 1972; **29**: 205-209 [PMID: 5007382 DOI: 10.1002/1097-0142(197201)29:1<205::AID-CNCR2820290130>3.0.CO;2-J]
- 2 **Lee TH**, Lee JS, Jin SY. Gastritis cystica profunda with a long stalk. *Gastrointest Endosc* 2013; **77**: 821-2; discussion 822 [PMID: 23433598 DOI: 10.1016/j.gie.2013.01.004]
- 3 **Xu G**, Peng C, Li X, Zhang W, Lv Y, Ling T, Zhou Z, Zhuge Y, Wang L, Zou X, Zhang X, Huang Q. Endoscopic resection of gastritis cystica profunda: preliminary experience with 34 patients from a single center in China. *Gastrointest Endosc* 2015; **81**: 1493-1498 [PMID: 25686873 DOI: 10.1016/j.gie.2014.11.017]
- 4 **Wang R**, Lu H, Yu J, Huang W, Li J, Cheng M, Liang P, Li L, Zhao H, Gao J. Computed tomography features and clinical characteristics of gastritis cystica profunda. *Insights Imaging* 2022; **13**: 14 [PMID: 35072798 DOI: 10.1186/s13244-021-01149-5]
- 5 **Wu JJ**, Cheng YQ, Yang HJ, Lin M. Correlation between gastritis cystica profunda and the risk of lymph node metastasis in early gastric cancer. *Neoplasia* 2022; **69**: 1459-1465 [PMID: 36591799 DOI: 10.4149/neo_2022_220314N281]
- 6 **Park CH**, Park JM, Jung CK, Kim DB, Kang SH, Lee SW, Cho YK, Kim SW, Choi MG, Chung IS. Early gastric cancer associated with gastritis cystica polyposa in the unoperated stomach treated by endoscopic submucosal dissection. *Gastrointest Endosc* 2009; **69**: e47-e50 [PMID: 19243770 DOI: 10.1016/j.gie.2008.10.020]
- 7 **Wahi JE**, Pagacz M, Ben-David K. Gastric Adenocarcinoma Arising in a Background of Gastritis Cystica Profunda. *J Gastrointest Surg* 2020;

- 24: 2387-2388 [PMID: [32253645](#) DOI: [10.1007/s11605-020-04585-8](#)]
- 8 **Park JS**, Myung SJ, Jung HY, Yang SK, Hong WS, Kim JH, Kang GH, Ha HK, Min YI. Endoscopic treatment of gastritis cystica polyposa found in an unoperated stomach. *Gastrointest Endosc* 2001; **54**: 101-103 [PMID: [11427856](#) DOI: [10.1067/mge.2001.114412](#)]
- 9 **Fong TV**, Chuah SK, Chiou SS, Chiu KW, Hsu CC, Chiu YC, Wu KL, Chou YP, Ong GY, Changchien CS. Correlation of the morphology and size of colonic polyps with their histology. *Chang Gung Med J* 2003; **26**: 339-343 [PMID: [12934850](#)]
- 10 **Wang L**, Yan H, Cao DC, Huo L, Huo HZ, Wang B, Chen Y, Liu HL. Gastritis cystica profunda recurrence after surgical resection: 2-year follow-up. *World J Surg Oncol* 2014; **12**: 133 [PMID: [24885818](#) DOI: [10.1186/1477-7819-12-133](#)]
- 11 **Yu YN**, Wang XW, Chen YQ, Cui Z, Tian ZB, Zhao QX, Mao T, Xie M, Yin XY. A retrospective analysis of 13 cases of gastritis cystica profunda treated by endoscopic resection and surgery. *J Dig Dis* 2022; **23**: 186-190 [PMID: [35150051](#) DOI: [10.1111/1751-2980.13086](#)]



Published by **Baishideng Publishing Group Inc**
7041 Koll Center Parkway, Suite 160, Pleasanton, CA 94566, USA

Telephone: +1-925-3991568

E-mail: office@baishideng.com

Help Desk: <https://www.f6publishing.com/helpdesk>

<https://www.wjgnet.com>

