World Journal of Gastrointestinal Surgery

World J Gastrointest Surg 2022 May 27; 14(5): 374-527



Published by Baishideng Publishing Group Inc

WJGS

World Journal of Gastrointestinal Surgery

Contents

Monthly Volume 14 Number 5 May 27, 2022

OPINION REVIEW

374 Comparison between recent sphincter-sparing procedures for complex anal fistulas-ligation of intersphincteric tract vs transanal opening of intersphincteric space

Garg P

REVIEW

MINIREVIEWS

397 Role of surgical treatments in high-grade or advanced gastroenteropancreatic neuroendocrine neoplasms Que QY, Zhang LC, Bao JQ, Ling SB, Xu X

ORIGINAL ARTICLE

Retrospective Cohort Study

409 Laparoscopic vs open liver re-resection for cirrhotic patients with post-hepatectomy hepatocellular carcinoma recurrence: A comparative study

Cheng KC, Ho KM

419 Effect of overtime pancreaticoduodenectomy on the short-term prognosis of patients

Zhang JZ, Li S, Zhu WH, Leng XS, Zhang DF

429 Para-aortic lymph node involvement should not be a contraindication to resection of pancreatic ductal adenocarcinoma

Pande R, Chughtai S, Ahuja M, Brown R, Bartlett DC, Dasari BV, Marudanayagam R, Mirza D, Roberts K, Isaac J, Sutcliffe RP, Chatzizacharias NA

Retrospective Study

442 Prognostic factors for patients with mass-forming intrahepatic cholangiocarcinoma: A case series of 68 patients

Feng J, Liang B, Zhang HY, Liu Z, Jiang K, Zhao XQ

452 Short and long-term outcomes between laparoscopic and open total gastrectomy for advanced gastric cancer after neoadjuvant chemotherapy

Cui H, Zhang KC, Cao B, Deng H, Liu GB, Song LQ, Zhao RY, Liu Y, Chen L, Wei B

Are laparoscopic cholecystectomy and natural orifice transluminal endoscopic surgery gallbladder 470 preserving cholecystolithotomy truly comparable? A propensity matched study

Ullah S, Yang BH, Liu D, Lu XY, Liu ZZ, Zhao LX, Zhang JY, Liu BR



Recent advances in diagnosis and treatment of gastroenteropancreatic neuroendocrine neoplasms 383 Dai M, Mullins CS, Lu L, Alsfasser G, Linnebacher M

Contents

World Journal of Gastrointestinal Surgery

Monthly Volume 14 Number 5 May 27, 2022

Observational Study

482 Application of omental interposition to reduce pancreatic fistula and related complications in pancreaticoduodenectomy: A propensity score-matched study

Li Y, Liang Y, Deng Y, Cai ZW, Ma MJ, Wang LX, Liu M, Wang HW, Jiang CY

SCIENTOMETRICS

494 Global research production pertaining to gastrointestinal involvement in COVID-19: A bibliometric and visualised study

Zyoud SH, Al-Jabi SW, Shahwan MJ, Jairoun AA

CASE REPORT

506 Aorto-oesophageal fistula after corrosive ingestion: A case report Scriba MF, Kotze U, Naidoo N, Jonas E, Chinnery GE

514 Castleman disease of the pancreas mimicking pancreatic malignancy on ⁶⁸Ga-DOTATATE and ¹⁸Ffluorodeoxyglucose positron emission tomography/computed tomography: A case report Liu SL, Luo M, Gou HX, Yang XL, He K

LETTER TO THE EDITOR

521 Applying refined pancreaticogastrostomy techniques in pancreatic trauma Krige J, Bernon M, Jonas E

525 Providing higher value care for hepatocellular carcinoma rather than diagnosis: What can current radiologists do?

Yao S, Wei Y, Song B



Contents

World Journal of Gastrointestinal Surgery

Monthly Volume 14 Number 5 May 27, 2022

ABOUT COVER

Editorial Board Member of World Journal of Gastrointestinal Surgery, Chong-Chi Chiu, MD, Attending Doctor, Professor, Surgeon, Department of General Surgery, E-Da Cancer Hospital, Kaohsiung 82445, Taiwan. chiuchongchi@yahoo.com.tw

AIMS AND SCOPE

The primary aim of World Journal of Gastrointestinal Surgery (WJGS, World J Gastrointest Surg) is to provide scholars and readers from various fields of gastrointestinal surgery with a platform to publish high-quality basic and clinical research articles and communicate their research findings online.

WJGS mainly publishes articles reporting research results and findings obtained in the field of gastrointestinal surgery and covering a wide range of topics including biliary tract surgical procedures, biliopancreatic diversion, colectomy, esophagectomy, esophagostomy, pancreas transplantation, and pancreatectomy, etc.

INDEXING/ABSTRACTING

The WJGS is now abstracted and indexed in Science Citation Index Expanded (SCIE, also known as SciSearch®), Current Contents/Clinical Medicine, Journal Citation Reports/Science Edition, PubMed, and PubMed Central. The 2021 edition of Journal Citation Reports® cites the 2020 impact factor (IF) for WJGS as 2.582; IF without journal self cites: 2.564; 5-year IF: 3.378; Journal Citation Indicator: 0.53; Ranking: 97 among 212 journals in surgery; Quartile category: Q2; Ranking: 73 among 92 journals in gastroenterology and hepatology; and Quartile category: Q4.

RESPONSIBLE EDITORS FOR THIS ISSUE

Production Editor: Rui-Rui Wu; Production Department Director: Xiang Li; Editorial Office Director: Ya-Juan Ma.

INSTRUCTIONS TO AUTHORS https://www.wjgnet.com/bpg/gerinfo/204
GUIDELINES FOR ETHICS DOCUMENTS
https://www.wjgnet.com/bpg/GerInfo/287
GUIDELINES FOR NON-NATIVE SPEAKERS OF ENGLISH
https://www.wjgnet.com/bpg/gerinfo/240
PUBLICATION ETHICS
https://www.wjgnet.com/bpg/GerInfo/288
PUBLICATION MISCONDUCT
https://www.wjgnet.com/bpg/gerinfo/208
ARTICLE PROCESSING CHARGE
https://www.wjgnet.com/bpg/gerinfo/242
STEPS FOR SUBMITTING MANUSCRIPTS
https://www.wjgnet.com/bpg/GerInfo/239
ONLINE SUBMISSION
https://www.f6publishing.com

© 2022 Baishideng Publishing Group Inc. All rights reserved. 7041 Koll Center Parkway, Suite 160, Pleasanton, CA 94566, USA E-mail: bpgoffice@wjgnet.com https://www.wjgnet.com



WÜ

World Journal of Gastrointestinal Surgery

Submit a Manuscript: https://www.f6publishing.com

World J Gastrointest Surg 2022 May 27; 14(5): 521-524

DOI: 10.4240/wjgs.v14.i5.521

ISSN 1948-9366 (online)

LETTER TO THE EDITOR

Applying refined pancreaticogastrostomy techniques in pancreatic trauma

Jake Krige, Marc Bernon, Eduard Jonas

Specialty type: Gastroenterology and hepatology

Provenance and peer review: Unsolicited article; Externally peer reviewed.

Peer-review model: Single blind

Peer-review report's scientific quality classification

Grade A (Excellent): 0 Grade B (Very good): B Grade C (Good): 0 Grade D (Fair): 0 Grade E (Poor): 0

P-Reviewer: Li JT, China

Received: July 31, 2021 Peer-review started: July 31, 2021 First decision: October 3, 2021 Revised: November 10, 2021 Accepted: April 29, 2022 Article in press: April 29, 2022 Published online: May 27, 2022



Jake Krige, Marc Bernon, Eduard Jonas, Department of Surgery, University of Cape Town Health Sciences Faculty, Cape Town 7925, South Africa

Corresponding author: Eduard Jonas, MBChB, PhD, Professor, Department of Surgery, University of Cape Town Health Sciences Faculty, Anzio Road, Cape Town 7925, South Africa. eduard.jonas@uct.ac.za

Abstract

We comment on a study titled "Feasibility and safety of "bridging" pancreaticogastrostomy for pancreatic trauma in Landrace pigs" in which ten pigs were randomized to either experimental "bridging" pancreaticogastrostomy (PG) or a control group with a routine mucosa-to-mucosa PG. At six months anastomoses had strictured and closed in both groups. The authors concluded that "bridging" PG is feasible and safe in damage control surgery during the early stage of pancreatic injury. In this letter we comment on the study design, specifically leaving a 2 cm gap between the pancreatic stump and the stomach and highlight the complexity of performing pancreatic anastomoses following trauma pancreaticoduodenectomy as to our experience in a high volume trauma centre. Our data emphasize that pancreatic anastomoses in trauma are complex procedures with significant postoperative morbidity and are best managed collaboratively by trauma and hepatopancreaticobiliary surgical teams with the required technical skills.

Key Words: Pancreatic trauma; Pancreatic anastomoses; Pancreaticogastrostomy; Complications

©The Author(s) 2022. Published by Baishideng Publishing Group Inc. All rights reserved.

Core Tip: In the elective setting a number of different pancreatic anastomotic methods have been proposed with variations in the site of implantation (stomach or jejunum), the anastomotic technique and the use of pancreatic duct stenting. These techniques need to be adapted to the prevailing operative circumstances. We recommend a pancreaticogastrostomy rather than a pancreaticojejunostomy in the presence of severe shock, prolonged resuscitation and associated major vascular injuries. We routinely use a 5 Fr silastic intraluminal pancreatic duct stent through the anastomoses.



Citation: Krige J, Bernon M, Jonas E. Applying refined pancreaticogastrostomy techniques in pancreatic trauma. World J Gastrointest Surg 2022; 14(5): 521-524 URL: https://www.wjgnet.com/1948-9366/full/v14/i5/521.htm **DOI:** https://dx.doi.org/10.4240/wjgs.v14.i5.521

TO THE EDITOR

We read with interest the research study by Feng et al[1] in the World Journal of Gastrointestinal Surgery entitled "Feasibility and safety of bridging pancreaticogastrostomy for pancreatic trauma in Landrace pigs" which was designed to simulate damage control surgery in pancreatic trauma[1]. In their study ten Landrace pigs were randomized into an experimental group in which a "bridging" pancreaticogastrostomy (PG) was performed while in a control group a routine mucosa-to-mucosa PG was constructed. Amylase levels in drainage fluid, fasting and two-hour postprandial blood glucose, insulin levels in peripheral blood, and insulin levels in portal vein blood were measured six months after the operation. Repeat surgery was undertaken one and six months to examine the condition of the abdominal cavity and pancreas and evaluate the patency of the PG.

After surgery, the authors found that the fasting and two-hour postprandial blood glucose levels were similar. There was also no difference in the fasting and two-hour insulin values of postprandial peripheral blood and portal vein blood six months after the operation between the two groups. One month after the operation, the tract in the bridging group and the conventional PG were patent. However, after six months both groups had strictured and closed with chronic pancreatitis present in both. The authors concluded that a "bridging" PG is a practical and secure method of damage control surgery during the initial management of a pancreatic injury.

The authors are to be congratulated on this innovative study evaluating a "bridging" PG in order to overcome the difficulties related to a PG after trauma. All pancreatic surgeons will concede that the pancreatic anastomosis is the Achilles' heel of pancreatic surgery, especially so when circumstances are unfavorable, as occurs in pancreatic trauma. The authors acknowledge that using this method the bridging tubes invariably became dislodged with time and that all the PG anastomoses eventually strictured with resultant chronic pancreatitis in both groups. We are however puzzled why the authors left a 2 cm gap between the pancreatic stump and the stomach bridged by the tube because this space will inevitably fibrose and stricture. Intuitively it makes more sense to create a sutured and stentsplinted apposition PG which provides a tight seal without a gap between the pancreas and stomach and would theoretically be less prone to fibrosis and stricturing. Two further observations which test the validity of their study are that the operations undertaken on the pigs were elective procedures which did not simulate a pancreatic trauma situation as occurs in reality, nor do the authors provide any evidence in their study that the bridging procedure is indeed quicker than a conventional anastomosis.

We, too, have grappled with the complexities of establishing a safe method for a pancreatic anastomosis in pancreatic trauma^[2]. Our clinical experience is based on one of the largest active databases of complex pancreatic injuries in the world. We have shown that when a trauma pancreaticoduodenectomy has been completed, several important assessments are necessary with regard to the timing and type of reconstruction. The crucial factor in the eventual result is the quality of the pancreatic anastomosis. As is relevant during elective resections, the pancreatic to bowel anastomosis after a pancreaticoduodenectomy for trauma is the Achilles' heel of the operation and a leak from the pancreatic anastomosis failure is the most important reason for the considerable incidence of complications which may occur after the operation. Even when the pancreatic anastomosis is performed during elective operations the fistula rate is significant and the incidence is greatest in patients who have a soft pancreatic parenchyma when combined with a small main pancreatic duct. These important risk factors which are relevant when the pancreas is injured are further aggravated by a pancreas that is may be hemorrhagic, as well as a jejunal wall thickened by edema, which makes the circumstances even more difficult and hazardous for a sound anastomosis.

During elective surgery several techniques have been suggested to minimize the possibility of pancreatic fistulas occurring after the operation. These include the location of implantation (stomach or jejunum), the technique used for the anastomosis and whether a stent is used to splint the pancreatic duct and bowel. These techniques may need to be modified according to the existing conditions. PG and pancreaticojejunostomy each have their own benefits and disadvantages but neither are consistently appropriate after a serious pancreatic injury where edema and substantial damage to tissues are critical influences deciding whether a particular type or method should be used in the anastomotic reconstruction. In our clinical studies we routinely used a PG when prolonged hypotension, extended fluid resuscitation and associated venous injuries resulted in an edematous small bowel which jeopardized the anastomosis. Under these unfavorable conditions there are several rational and technical reasons for doing a PG in preference to a pancreaticojejunostomy. The posterior gastric wall is conveniently contiguous to the pancreatic remnant and approximation is never a problem. The



WJGS | https://www.wjgnet.com

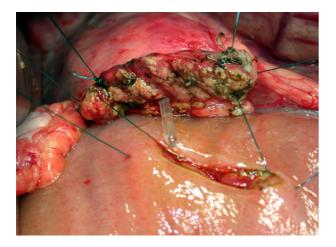

Figure 1 Construction of a single layer stented pancreaticogastrostomy. Citation: Feng J, Zhang HY, Yan L, Zhu ZM, Liang B, Wang PF, Zhao XQ, Chen YL. Feasibility and safety of "bridging" pancreaticogastrostomy for pancreatic trauma in Landrace pigs. World J Gastrointest Surg 2021; 13: 419-428. Copyright ©The Authors 2021. Published by Baishideng Publishing Group Inc.

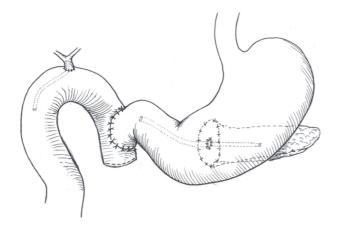

Figure 2 Stented pancreaticogastrostomy with an Imanaga configuration. Citation: Krige JE, Jonas E, Thomson SR, Kotze UK, Setshedi M, Navsaria PH, Nicol AJ. Resection of complex pancreatic injuries: Benchmarking postoperative complications using the Accordion classification. World J Gastrointest Surg 2017; 9: 82-91. Copyright ©The Authors 2021. Published by Baishideng Publishing Group Inc.

> gastrostomy can be created to the precise dimension required without any difference in size to allow a tension-free anastomosis. In addition, the gastric wall is thick, sutures hold well, has a generous blood supply and is less likely than the jejunum to develop ischemic complications. Gastric and pancreatic secretions are easily drained via a well-placed nasogastric tube after a PG and the pancreatic exocrine enzymes remain inactivated with a low pH in the absence of enterokinase. We prefer to use a modified single layer interrupted suture technique which includes the pancreatic capsule and parenchyma and we routinely place a 5 Fr silastic intraluminal stent rather than to attempt a more complicated duct to mucosa technique which escalates the level of complexity (Figure 1). If circumstances dictate we apply the Imanaga method of reconstruction which, with minor modifications, allows endoscopic access to the biliary system subsequently if required for retrieval of biliary stents and balloon-enhanced cholangiography through the duodenojejunal anastomosis (Figure 2).

> Our data emphasize that pancreatic anastomoses in trauma are technically complicated procedures which may have substantial sequelae postoperatively and are best treated collaboratively by trauma and hepatopancreaticobiliary surgical teams who have the requisite technical skills to recognize and deal with high-risk pancreatic anastomoses.

FOOTNOTES

Author contributions: Krige J, Bernon M and Jonas E have contributed equally to the writing of this letter to the editor and approved the final manuscript.

Conflict-of-interest statement: The authors have no conflict of interest to declare.



WJGS https://www.wjgnet.com

Open-Access: This article is an open-access article that was selected by an in-house editor and fully peer-reviewed by external reviewers. It is distributed in accordance with the Creative Commons Attribution NonCommercial (CC BY-NC 4.0) license, which permits others to distribute, remix, adapt, build upon this work non-commercially, and license their derivative works on different terms, provided the original work is properly cited and the use is noncommercial. See: https://creativecommons.org/Licenses/by-nc/4.0/

Country/Territory of origin: South Africa

ORCID number: Jake Krige 0000-0002-7057-9156; Marc Bernon 0000-0002-7967-8548; Eduard Jonas 0000-0003-0123-256X.

S-Editor: Fan JR L-Editor: A P-Editor: Fan JR

REFERENCES

- 1 Feng J, Zhang HY, Yan L, Zhu ZM, Liang B, Wang PF, Zhao XQ, Chen YL. Feasibility and safety of "bridging" pancreaticogastrostomy for pancreatic trauma in Landrace pigs. World J Gastrointest Surg 2021; 13: 419-428 [PMID: 34122732 DOI: 10.4240/wjgs.v13.i5.419]
- 2 Krige JE, Jonas E, Thomson SR, Kotze UK, Setshedi M, Navsaria PH, Nicol AJ. Resection of complex pancreatic injuries: Benchmarking postoperative complications using the Accordion classification. World J Gastrointest Surg 2017; 9: 82-91 [PMID: 28396721 DOI: 10.4240/wjgs.v9.i3.82]





Published by Baishideng Publishing Group Inc 7041 Koll Center Parkway, Suite 160, Pleasanton, CA 94566, USA Telephone: +1-925-3991568 E-mail: bpgoffice@wjgnet.com Help Desk: https://www.f6publishing.com/helpdesk https://www.wjgnet.com

