World Journal of Gastrointestinal Surgery

World J Gastrointest Surg 2023 May 27; 15(5): 745-1006





Published by Baishideng Publishing Group Inc

WJGS

World Journal of Gastrointestinal Surgery

Contents

Monthly Volume 15 Number 5 May 27, 2023

REVIEW

- 745 Impact of anastomotic leakage on long-term prognosis after colorectal cancer surgery Tonini V, Zanni M
- 757 Application of indocyanine green in surgery: A review of current evidence and implementation in trauma patients

Abdelrahman H, El-Menyar A, Peralta R, Al-Thani H

MINIREVIEWS

- 776 Global dissemination of minimally invasive living donor hepatectomy: What are the barriers? Kakos CD, Papanikolaou A, Ziogas IA, Tsoulfas G
- Post-COVID-19 cholangiopathy: Current understanding and management options 788 Veerankutty FH, Sengupta K, Vij M, Rammohan A, Jothimani D, Murali A, Rela M
- 799 Changing trends in the minimally invasive surgery for corrosive esophagogastric stricture Kalayarasan R, Durgesh S

ORIGINAL ARTICLE

Basic Study

812 Distribution of splenic artery lymph nodes and splenic hilar lymph nodes Umebayashi Y, Muro S, Tokunaga M, Saito T, Sato Y, Tanioka T, Kinugasa Y, Akita K

Case Control Study

825 Preservation of left colic artery in laparoscopic colorectal operation: The benefit challenge Liu FC, Song JN, Yang YC, Zhang ZT

Retrospective Cohort Study

- 834 Surgical management of high-grade pancreatic injuries: Insights from a high-volume pancreaticobiliary specialty unit Chui JN, Kotecha K, Gall TM, Mittal A, Samra JS
- 847 Surgical management of hydatid cyst disease of the liver: An improvement from our previous experience? Zaharie F, Valean D, Zaharie R, Popa C, Mois E, Schlanger D, Fetti A, Zdrehus C, Ciocan A, Al-Hajjar N

Retrospective Study

859 Influence of liver function after laparoscopy-assisted vs totally laparoscopic gastrectomy Xiao F, Qiu XF, You CW, Xie FP, Cai YY



	World Journal of Gastrointestinal Surgery
ontei	Monthly Volume 15 Number 5 May 27, 2023
871	Rikkunshito increases appetite by enhancing gastrointestinal and incretin hormone levels in patients who underwent pylorus-preserving pancreaticoduodenectomy: A retrospective study
	Kono H, Hosomura N, Amemiya H, Shoda K, Furuya S, Akaike H, Kawaguchi Y, Kawaida H, Ichikawa D
882	Diagnostic performance of texture analysis in the differential diagnosis of perianal fistulising Crohn's disease and glandular anal fistula
	Zhu X, Ye DD, Wang JH, Li J, Liu SW
892	Elderly patients over 80 years undergoing colorectal cancer resection: Development and validation of a predictive nomogram for survival
	Chok AY, Zhao Y, Chen HLR, Tan IEH, Chew DHW, Zhao Y, Au MKH, Tan EJKW
906	Retrospective efficacy analysis of olaparib combined with bevacizumab in the treatment of advanced colorectal cancer
	Jiang YL, Fu XY, Yin ZH
	Observational Study
917	CD4 ⁺ CD25 ⁺ regulatory T cells decreased future liver remnant after associating liver partition and porta vein ligation for staged hepatectomy
	Wang W, Ye CH, Deng ZF, Wang JL, Zhang L, Bao L, Xu BH, Zhu H, Guo Y, Wen Z
931	Diagnostic value of matrix metalloproteinases 2, 7 and 9 in urine for early detection of colorectal cancer
	Peng L, Zhang X, Zhang ML, Jiang T, Zhang PJ
	SYSTEMATIC REVIEWS
940	How far is the endoscopist to blame for a percutaneous endoscopic gastrostomy complication?
	Stavrou G, Gionga P, Chatziantoniou G, Tzikos G, Menni A, Panidis S, Shrewsbury A, Kotzampassi K
	META-ANALYSIS
953	Nutritional status efficacy of early nutritional support in gastrointestinal care: A systematic review and meta-analysis
	He LB, Liu MY, He Y, Guo AL
	CASE REPORT
965	Precise mapping of hilar cholangiocarcinoma with a skip lesion by SpyGlass cholangioscopy: A case report
	Chiang CH, Chen KC, Devereaux B, Chung CS, Kuo KC, Lin CC, Lin CK, Wang HP, Chen KH
972	Mallory-Weiss syndrome from giant gastric trichobezoar: A case report
	Lieto E, Auricchio A, Belfiore MP, Del Sorbo G, De Sena G, Napolitano V, Ruggiero A, Galizia G, Cardella F
978	Giant teratoma with isolated intestinal duplication in adult: A case report and review of literature
	Xiong PF, Yang L, Mou ZQ, Jiang Y, Li J, Ye MX

Computer-assisted rescue of the inferior mesenteric artery in a child with a giant ganglioneuroblastoma: A 984 case report

Xiu WL, Liu J, Zhang JL, Su N, Wang FJ, Hao XW, Wang FF, Dong Q



Contei	World Journal of Gastrointestinal Surgery ents Monthly Volume 15 Number 5 May 27, 2023	
992	Curative resection of leiomyosarcoma of the descending colon with metachronous liver metastasis: A case report	
	Lee SH, Bae SH, Lee SC, Ahn TS, Kim Z, Jung HI	
1000 Modified endoscopic submucosal tunnel dissection for large esophageal submucosal gland de A case report		
	Chen SY, Xie ZF, Jiang Y, Lin J, Shi H	



Contents

World Journal of Gastrointestinal Surgery

Monthly Volume 15 Number 5 May 27, 2023

ABOUT COVER

Editorial Board Member of World Journal of Gastrointestinal Surgery, Ashok Kumar, BSc, FACS, FASCRS, FICS, FRCS, FRCS (Ed), MBBS, MCh, Professor, Department of Surgical Gastroenterology, Sanjay Gandhi Post Graduate Institute of Medical Sciences, Lucknow 226014, Uttar Pradesh, India. doc.ashokgupta@gmail.com

AIMS AND SCOPE

The primary aim of World Journal of Gastrointestinal Surgery (WJGS, World J Gastrointest Surg) is to provide scholars and readers from various fields of gastrointestinal surgery with a platform to publish high-quality basic and clinical research articles and communicate their research findings online.

WJGS mainly publishes articles reporting research results and findings obtained in the field of gastrointestinal surgery and covering a wide range of topics including biliary tract surgical procedures, biliopancreatic diversion, colectomy, esophagectomy, esophagostomy, pancreas transplantation, and pancreatectomy, etc.

INDEXING/ABSTRACTING

The WJGS is now abstracted and indexed in Science Citation Index Expanded (SCIE, also known as SciSearch®), Current Contents/Clinical Medicine, Journal Citation Reports/Science Edition, PubMed, PubMed Central, Reference Citation Analysis, China National Knowledge Infrastructure, China Science and Technology Journal Database, and Superstar Journals Database. The 2022 Edition of Journal Citation Reports® cites the 2021 impact factor (IF) for WJGS as 2.505; IF without journal self cites: 2.473; 5-year IF: 3.099; Journal Citation Indicator: 0.49; Ranking: 104 among 211 journals in surgery; Quartile category: Q2; Ranking: 81 among 93 journals in gastroenterology and hepatology; and Quartile category: Q4.

RESPONSIBLE EDITORS FOR THIS ISSUE

Production Editor: Rui-Rui Wu; Production Department Director: Xiang Li; Editorial Office Director: Jia-Ru Fan.

NAME OF JOURNAL	INSTRUCTIONS TO AUTHORS
World Journal of Gastrointestinal Surgery	https://www.wjgnet.com/bpg/gerinfo/204
ISSN	GUIDELINES FOR ETHICS DOCUMENTS
ISSN 1948-9366 (online)	https://www.wjgnet.com/bpg/GerInfo/287
LAUNCH DATE	GUIDELINES FOR NON-NATIVE SPEAKERS OF ENGLISH
November 30, 2009	https://www.wjgnet.com/bpg/gerinfo/240
FREQUENCY	PUBLICATION ETHICS
Monthly	https://www.wjgnet.com/bpg/GerInfo/288
EDITORS-IN-CHIEF	PUBLICATION MISCONDUCT
Peter Schemmer	https://www.wjgnet.com/bpg/gerinfo/208
EDITORIAL BOARD MEMBERS	ARTICLE PROCESSING CHARGE
https://www.wjgnet.com/1948-9366/editorialboard.htm	https://www.wjgnet.com/bpg/gerinfo/242
PUBLICATION DATE	STEPS FOR SUBMITTING MANUSCRIPTS
May 27, 2023	https://www.wjgnet.com/bpg/GerInfo/239
COPYRIGHT	ONLINE SUBMISSION
© 2023 Baishideng Publishing Group Inc	https://www.f6publishing.com

© 2023 Baishideng Publishing Group Inc. All rights reserved. 7041 Koll Center Parkway, Suite 160, Pleasanton, CA 94566, USA E-mail: bpgoffice@wjgnet.com https://www.wjgnet.com



S WÜ

World Journal of Gastrointestinal Surgery

Submit a Manuscript: https://www.f6publishing.com

World J Gastrointest Surg 2023 May 27; 15(5): 992-999

DOI: 10.4240/wjgs.v15.i5.992

ISSN 1948-9366 (online)

CASE REPORT

Curative resection of leiomyosarcoma of the descending colon with metachronous liver metastasis: A case report

Soo-Hyeon Lee, Sang-Ho Bae, Sang-Cheol Lee, Tae-Sung Ahn, Zisun Kim, Hae-II Jung

Specialty type: Gastroenterology and hepatology

Provenance and peer review: Unsolicited article; Externally peer reviewed.

Peer-review model: Single blind

Peer-review report's scientific quality classification

Grade A (Excellent): 0 Grade B (Very good): B, B Grade C (Good): 0 Grade D (Fair): 0 Grade E (Poor): 0

P-Reviewer: Badheeb A, Saudi Arabia; Yu K, China

Received: December 28, 2022 Peer-review started: December 28, 2022 First decision: January 10, 2023 Revised: January 23, 2023

Accepted: April 7, 2023 Article in press: April 7, 2023 Published online: May 27, 2023



Soo-Hyeon Lee, Sang-Ho Bae, Tae-Sung Ahn, Hae-II Jung, Department of Surgery, Soonchunhyang University Cheonan Hospital, Cheonan 31151, Chungnam, South Korea

Sang-Cheol Lee, Department of Internal Medicine, Soonchunhyang University Cheonan Hospital, Cheonan 31151, Chungnam, South Korea

Zisun Kim, Department of Surgery, Soonchunhyang University Bucheon Hospital, Bucheon 14584, Gyeonggi, South Korea

Corresponding author: Hae-II Jung, MD, PhD, Associate Professor, Doctor, Professor, Surgeon, Department of Surgery, Soonchunhyang University Cheonan Hospital, No. 31 Soonchunhyang 6-gil, Dongnam-gu, Cheonan 31151, Chungnam, South Korea. gs2834@schmc.ac.kr

Abstract

BACKGROUND

Leiomyosarcoma (LMS) has a poor prognosis and rarely originates from the colon. If resection is possible, surgery is the first treatment most commonly considered. Unfortunately, no standard treatment exists for hepatic metastasis of LMS; although, several treatments, such as chemotherapy, radiotherapy, and surgery, have been used. Subsequently, the management of liver metastases remains controversial.

CASE SUMMARY

We present a rare case of metachronous liver metastasis in a patient with LMS originating from the descending colon. A 38-year-old man initially reported abdominal pain and diarrhea over the previous two months. Colonoscopy revealed a 4-cm diameter mass in the descending colon, 40 cm from the anal verge. Computed tomography revealed intussusception of the descending colon due to the 4-cm mass. The patient underwent a left hemicolectomy. Immunohistochemical analysis of the tumor revealed that it was positive for smooth muscle actin and desmin, and negative for cluster of differentiation 34 (CD34), CD117, and discovered on gastrointestinal stromal tumor (GIST)-1, which are characteristic of gastrointestinal LMS. A single liver metastasis developed 11 mo postoperatively; the patient subsequently underwent curative resection thereof. The patient remained disease-free after six cycles of adjuvant chemotherapy (doxorubicin and ifosfamide), and 40 and 52 mo after liver resection and primary surgery, respectively. Similar cases were obtained from a search of Embase, PubMed, MEDLINE, and Google Scholar.



WJGS https://www.wjgnet.com

CONCLUSION

Early diagnosis and surgical resection may be the only potential curative options for liver metastasis of gastrointestinal LMS.

Key Words: Leiomyosarcoma; Colon; Liver metastasis; Surgical resection; Treatment; Case report

©The Author(s) 2023. Published by Baishideng Publishing Group Inc. All rights reserved.

Core Tip: Leiomyosarcoma (LMS) rarely originates from the colon; hepatic metastasis of LMS lacks standard treatment. We present a case report of a 38-year-old man who was found to have intussusception in the descending colon due to a 4-cm LMS. The patient underwent a left hemicolectomy, however, a single liver metastasis developed 11 mo after the primary surgery. He underwent curative resection of the metastatic lesion and six cycles of adjuvant chemotherapy. The patient remained disease-free for 52 mo after the primary surgery. An early diagnosis and R0 resection may be the only potential curative approach to liver metastasis of gastrointestinal LMS.

Citation: Lee SH, Bae SH, Lee SC, Ahn TS, Kim Z, Jung HI. Curative resection of leiomyosarcoma of the descending colon with metachronous liver metastasis: A case report. World J Gastrointest Surg 2023; 15(5): 992-999

URL: https://www.wjgnet.com/1948-9366/full/v15/i5/992.htm DOI: https://dx.doi.org/10.4240/wjgs.v15.i5.992

INTRODUCTION

Leiomyosarcoma (LMS) is a rare cancer that accounts for approximately 14% of soft tissue sarcomas (STSs), with an incidence of < 1/100000/ year in Europe[1]. LMS is primarily observed in middle-aged patients; it is equally prevalent in men and women. Approximately 20% of LMSs are found in the gastrointestinal tract, of which the small intestine is the most common site. LMS within the colorectum is extremely rare, accounting for < 1% of all malignancies of the colon and rectum[2]; however, colonic LMSs appear to be highly aggressive tumors. In 62% of all visceral sarcomas, hepatic metastases occur frequently owing to hematogenous spread via the portal vein[3]. Unfortunately, there is currently no standard treatment for LMS with metachronous liver metastasis. Therefore, a database search of Embase, PubMed, MEDLINE, and Google Scholar was performed to identify similar case reports using the following terms: LMS, hepatic metastases, and treatment. Through a literature review and case presentation of metachronous liver metastasis in a patient with LMS originating from the descending colon, we discuss which potential treatment options may be used in such cases.

CASE PRESENTATION

Chief complaints

A 38-year-old man was admitted to our hospital with an initial presentation of abdominal pain and diarrhea over the preceding 2 mo.

History of present illness

The patient visited a local hospital with abdominal pain and diarrhea over the previous 2 mo. Colonoscopy performed at a local hospital revealed a 4-cm diameter mass in the descending colon, 40 cm from the anal verge.

History of past illness

The patient had no remarkable past medical history.

Personal and family history

There were no significant findings in the patient's personal and family history.

Physical examination

The patient complained of tenderness in the left lower abdomen upon palpation, but no rebound tenderness. The abdomen was otherwise soft, undistended, and revealed no palpable mass. There were



no evidence of a mass or hematochezia on digital rectal examination.

Laboratory examinations

White blood cell count was mildly increased to 13960 cells/µL; however, laboratory investigations, including markers of liver function and renal function, were normal. The patient's carcinoembryonic antigen (CEA; 3.04 ng/mL) and carbohydrate antigen 19-9 (CA 19-9; 7.44 U/mL) levels were normal.

Imaging examinations

Colonoscopy showed a 4-cm diameter mass in the descending colon, and a biopsy was performed (Figure 1). The colonoscopy biopsy specimen result showed an atypical spindle cell lesion, suggestive of a malignant mesenchymal tumor. Immunohistochemically, the tumor was positive for smooth muscle actin (SMA) and desmin, and negative for cluster of differentiation 34 (CD34), CD117, and discovered on gastrointestinal stromal tumor (GIST)-1 (DOG-1). Abdomino-pelvic computed tomography (CT) revealed intussusception in the descending colon due to a mass of approximately 4 cm with liquefaction, a small amount of ascites, and no distant metastasis in other solid organs (Figure 2). There was no abnormal finding on chest CT.

Further hospital course

Based on the results of the biopsy and CT, a diagnosis of LMS arising from descending colon was suspected. The patient underwent a left hemicolectomy; no intraoperative or postoperative complications were noted. The pathology report showed a 7.5 cm × 5.5 cm × 4.0 cm LMS without necrosis in the descending colon with a clear resection margin and no metastasis in all 27 lymph nodes (Figure 3). Mitotic counts were as high as 32/10 high-power field, and immunohistochemical analysis revealed SMA and focal desmin positivity, and CD34, CD117, DOG-1, and S-100 protein negativity. Without adjuvant treatment, the patient underwent a checkup every 3 mo using a routine blood test and CT. The patient was found to have a possibly newly developed liver metastasis in segment 8 on an abdominopelvic CT performed 11 mo after the primary surgery; however, there were no evidence of local recurrence at the anastomosis site (Figure 4A). In addition, magnetic resonance imaging of the liver identified a suspected 2.3-cm-sized liver metastasis in the same region (Figure 4B). The patient's CEA level had also increased to 10.23 ng/mL. The patient's Child-Pugh score was 5 points.

FINAL DIAGNOSIS

Metachronous liver metastasis in segment 8 originating from the LMS in the descending colon.

TREATMENT

Intraoperative ultrasonography revealed a single metastatic lesion of the liver. A segmentectomy of segment 8 was performed to resect the tumor.

OUTCOME AND FOLLOW-UP

The pathology report showed a metastatic LMS measuring 2.4 cm \times 2.2 cm \times 2.0 cm with no hepatic capsular invasion; the safety margin was 1.1 cm (Figure 5). After the second operation, the patient was administered six cycles of doxorubicin and ifosfamide combination chemotherapy (doxorubicin 60 mg/m^2 iv on Day 1 and ifosfamide 2500 mg/m^2 iv on Days 1-3). On the last day of each cycle, tripegfilgrastim 6 mg iv was administered 24 h after the end of administration of the last treatment. Allergic dermatitis and myalgia appeared as side effects of chemotherapy; however, chemotherapy dose reduction was not performed. After the end of adjuvant chemotherapy, we performed a blood test, CT, and bone scans for the patient's follow-up. Abdomino-pelvic CT, chest CT, and bone scans were performed every 3 mo; there was no tumor recurrence or distant metastasis. In addition, the levels of CEA and CA 19-9 were maintained within the normal range without significant changes. There was no evidence of recurrence or metastasis after 52 and 40 mo after the first and second surgeries, respectively.

DISCUSSION

GISTs have a good prognosis for targeted therapy with tyrosine kinase inhibitors and their treatment guidelines have been established. However, other STSs, including LMSs, lack effective standardized treatment and thus have a poor prognosis. Factors affecting the prognosis of STS include malignancy



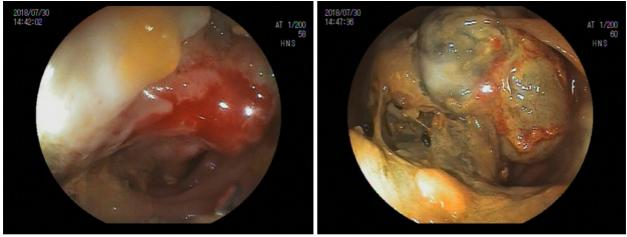

DOI: 10.4240/wjgs.v15.i5.992 Copyright ©The Author(s) 2023.

Figure 1 Endoscopic findings of large polypoidal mass in the descending colon.

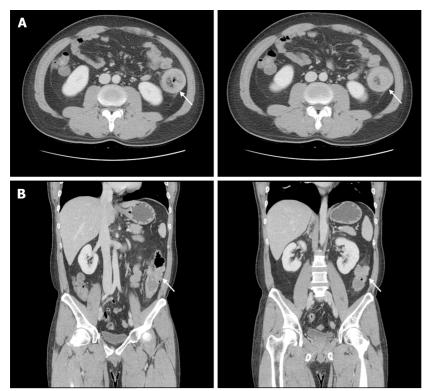

DOI: 10.4240/wjgs.v15.i5.992 Copyright ©The Author(s) 2023.

Figure 2 Contrast-enhanced abdominal computed tomography. Computed tomography shows the lead point (white arrow) of the intussusception in the descending colon due to an approximately 3-cm cystic mass. A: Axial view; B: Coronal view.

> grade, tumor size, primary tumor location, tumor resectability, surgical margin quality, and preoperative/intraoperative tumor rupture[4]. However, the most important prognosticator is the presence of metastases. For this reason, studies on the standard treatment for STSs (excluding GISTs), especially metastatic STSs, have been conducted. However, there are limitations, particularly the remarkably small number of patients that were included. Based on a search of the main online databases (Embase, PubMed, MEDLINE, and Google Scholar), 37 cases of colonic LMS have been published. Among them, liver metastases were found in eight patients, and two patients were referred for resection for liver metastases, all of which were synchronous metastases[5,6]. One patient was a 74-year-old woman who was diagnosed with a descending colon cancer with liver metastasis in segment 5/6 of the liver. Unfortunately, she died 10 mo after surgery due to multiple lung metastases[6]. In another case, a 66-year-old woman underwent surgery and received adjuvant chemotherapy for gastric cancer with liver metastases. She was subsequently diagnosed with LMS of the sigmoid colon with multiple liver metastases and underwent resection of four liver tumors. However, she died 7 mo later because of



WJGS | https://www.wjgnet.com

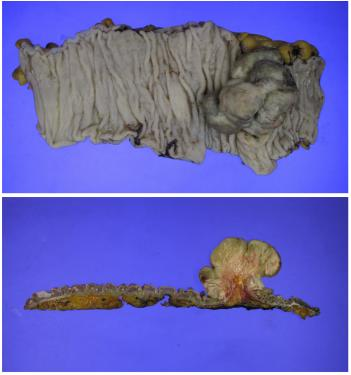

DOI: 10.4240/wjgs.v15.i5.992 Copyright ©The Author(s) 2023.

Figure 3 Gross pathological specimen after the left hemicolectomy. A 7.5 cm-sized leiomyosarcoma originating from the descending colon was identified.

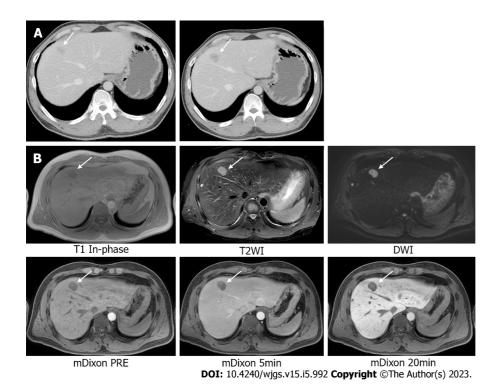

Figure 4 Abdominopelvic computed tomography and liver dynamic magnetic resonance imaging. A: Abdominopelvic computed tomography performed 11 mo after left hemicolectomy reveals a new low-density mass, with possible liver metastasis in segments 4 and 8. There is no evidence of local tumor recurrence at the anastomotic site; B: Liver dynamic magnetic resonance imaging reveals a 2.3-cm solid mass with peripheral enhancement and diffusion restriction in segments 4 and 8 of the liver.

Zaisbideng® WJGS | https://www.wjgnet.com

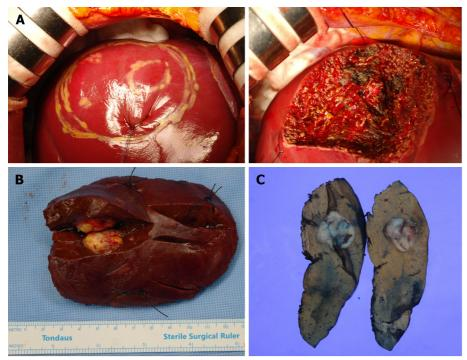

DOI: 10.4240/wjgs.v15.i5.992 Copyright ©The Author(s) 2023.

Figure 5 Intraoperative finding, gross finding, and pathological specimen. A: Intraoperative finding. After demarcating the tumor location and resection margin using intraoperative ultrasonography, liver segmentectomy of segment 8 was performed; B and C: Gross finding of the resected liver (B) and pathological specimen (C). The resected specimen exhibits a 2.4 cm × 2.2 cm × 2.0 cm white-yellowish solitary mass that is firm and relatively well-demarcated.

> multiple liver and lung metastases[7]. Thus, reports of colon LMS with liver metastasis are significantly rare, making it difficult to establish treatment guidelines.

> According to the clinical practice guidelines recently published by the European Society for Medical Oncology, surgery is considered the standard treatment for locoregional soft tissue and visceral sarcomas, and en bloc excision with R0 resection is required. Except for patients with a high risk of death from surgery, adjuvant and neoadjuvant chemotherapies are not standard treatments. Radiotherapy can be added to surgery as part of the standard treatment for high-grade (Grade 2-3) lesions; however, local control and overall survival (OS) are not influenced by the timing of radiotherapy. The standard treatment for advanced STS is surgery for metachronous and resectable lung metastases without extrapulmonary disease, and chemotherapy for synchronous lung metastases without extrapulmonary disease. Anthracycline-based chemotherapy is recommended for the treatment of unresectable STS[1]. However, even in these guidelines, the treatment of the liver metastases is insufficient, and most of the patients documented in the guideline had STSs arising from the extremities and trunk walls.

> Several reports have confirmed that LMS is relatively resistant to chemotherapy and radiotherapy; therefore, it is difficult to expect favorable effects through these treatment strategies [6,8]. Thus, a greater emphasis has been placed on the importance of surgical resection. The 5-year survival rate of patients with LMS who did not undergo surgical resection is only 4%, which is lower compared to that of patients undergoing resection (20%-30%)[9]. Liver resection for metastatic STS has a median OS of 46 mo and a median progression-free survival (PFS) after liver resection of 16 mo. Even after R2 resection, the median survival period is 20 mo, which is longer than that of patients treated with chemotherapy (10 mo), as mentioned in the European Organisation for Research and Treatment of Cancer trial[3]. In addition, when liver resection is performed for metachronous metastases, the median PFS is better than that for synchronous metastases[3,10]. However, in some studies, synchronous disease showed a lower median OS than metachronous disease, although the difference was not statistically significant. Therefore, it is difficult to consider it a prognostic factor of OS[11]. The most important point to improve OS mentioned in most reports is R0 resection; the number and size of liver metastases or the extent of liver resection does not affect survival^[10]. Lymph node metastases are remarkably rare and lymph node dissection is unnecessary^[12]. In our case, all 27 lymph nodes were nonmetastatic, although the primary LMS in the descending colon was > 7 cm in diameter and had a high mitotic rate.

> LMS may remain asymptomatic for a long time; therefore, there may be no operability at the time of discovery. In the case of liver-dominant metastatic LMS which cannot be surgically resected, chemotherapy is provided; unfortunately, the patients' response is poor. The median OS period is up to 21.9 mo, and the PFS period is 6.9 mo. In such cases, liver-directed treatment can be provided instead of chemotherapy. When comparing transarterial chemoembolization with doxorubicin-eluting beads,



WJGS | https://www.wjgnet.com

yttrium-90 radioembolization, and percutaneous microwave ablation, the median OS period was 27 mo from the development of liver metastases and the median liver PFS period increased by 9 mo, similar to patients who underwent surgical resection [13]. However, there is a disadvantage in that Grade 1 or 2 clinical toxicities due to liver-directed treatment appear in 96% of patients during the first 3 mo. In addition, the effect of extrahepatic metastases on liver resection in patients who have undergone liver metastasectomy is controversial. Extrahepatic metastases in patients undergoing liver resection are a negative prognostic factor[14]; however, the presence of resectable extrahepatic disease does not interfere with liver resection [11,15]. For this reason, there remains controversy about performing liver resection for liver metastases accompanied by extrahepatic metastases; therefore, additional studies are required.

CONCLUSION

Existing studies recommend surgery for resectable metastases in advanced STS arising from the extremities. Furthermore, in gastrointestinal LMS with liver metastases, if there is no other organ metastasis and resection is possible, regardless of the number of metastases, synchronous or metachronous, surgical resection is helpful for OS and PFS. Therefore, aggressive surgical interventions, rather than chemotherapy or radiotherapy, should be considered, including R0 resection.

FOOTNOTES

Author contributions: Jung HI contributed to the design of the case report; Lee SH wrote the draft of the manuscript; Ahn TS and Bae SH performed the operations that led to the pathological diagnosis; Lee SC and Kim Z managed the patient's condition; Jung HI supervised this study; all authors have read and approved the final manuscript and agree to be held accountable for all aspects of this report.

Informed consent statement: Informed written consent was obtained from the patient for publication of this report and any accompanying images.

Conflict-of-interest statement: All the authors report no relevant conflicts of interest for this article.

CARE Checklist (2016) statement: The authors have read the CARE Checklist (2016), and the manuscript was prepared and revised according to the CARE Checklist (2016).

Open-Access: This article is an open-access article that was selected by an in-house editor and fully peer-reviewed by external reviewers. It is distributed in accordance with the Creative Commons Attribution NonCommercial (CC BY-NC 4.0) license, which permits others to distribute, remix, adapt, build upon this work non-commercially, and license their derivative works on different terms, provided the original work is properly cited and the use is noncommercial. See: https://creativecommons.org/Licenses/by-nc/4.0/

Country/Territory of origin: South Korea

ORCID number: Soo-Hyeon Lee 0000-0002-6423-4434; Sang-Ho Bae 0000-0003-1138-0013; Sang-Cheol Lee 0000-0003-2117-4168; Tae-Sung Ahn 0000-0001-5617-0365; Zisun Kim 0000-0002-1413-2800; Hae-II Jung 0000-0003-2502-0086.

Corresponding Author's Membership in Professional Societies: The Korean Society of Surgical Oncology.

S-Editor: Hu YR L-Editor: A P-Editor: Cai YX

REFERENCES

Casali PG, Abecassis N, Aro HT, Bauer S, Biagini R, Bielack S, Bonvalot S, Boukovinas I, Bovee JVMG, Brodowicz T, Broto JM, Buonadonna A, De Álava E, Dei Tos AP, Del Muro XG, Dileo P, Eriksson M, Fedenko A, Ferraresi V, Ferrari A, Ferrari S, Frezza AM, Gasperoni S, Gelderblom H, Gil T, Grignani G, Gronchi A, Haas RL, Hassan B, Hohenberger P, Issels R, Joensuu H, Jones RL, Judson I, Jutte P, Kaal S, Kasper B, Kopeckova K, Krákorová DA, Le Cesne A, Lugowska I, Merimsky O, Montemurro M, Pantaleo MA, Piana R, Picci P, Piperno-Neumann S, Pousa AL, Reichardt P, Robinson MH, Rutkowski P, Safwat AA, Schöffski P, Sleijfer S, Stacchiotti S, Sundby Hall K, Unk M, Van Coevorden F, van der Graaf WTA, Whelan J, Wardelmann E, Zaikova O, Blay JY; ESMO Guidelines Committee and EURACAN. Soft tissue and visceral sarcomas: ESMO-EURACAN Clinical Practice Guidelines for diagnosis, treatment and follow-up. Ann Oncol 2018; 29: iv268-iv269 [PMID: 30285214 DOI: 10.1093/annonc/mdy321]



- Faraj W, El-Kehdy J, Nounou GE, Deeba S, Fakih H, Jabbour M, Haydar A, El Naaj AA, Abou-Alfa GK, O'Reilly EM, 2 Shamseddine A, Khalife M, Mukherji D. Liver resection for metastatic colorectal leiomyosarcoma: a single center experience. J Gastrointest Oncol 2015; 6: E70-E76 [PMID: 26487954 DOI: 10.3978/j.issn.2078-6891.2015.044]
- 3 Grimme FAB, Seesing MFJ, van Hillegersberg R, van Coevorden F, de Jong KP, Nagtegaal ID, Verhoef C, de Wilt JHW; On behalf of the Dutch Liver Surgery Working Group. Liver Resection for Hepatic Metastases from Soft Tissue Sarcoma: A Nationwide Study. Dig Surg 2019; 36: 479-486 [PMID: 30253419 DOI: 10.1159/000493389]
- Tanaka K, Ozaki T. New TNM classification (AJCC eighth edition) of bone and soft tissue sarcomas: JCOG Bone and 4 Soft Tissue Tumor Study Group. Jpn J Clin Oncol 2019; 49: 103-107 [PMID: 30423153 DOI: 10.1093/jjco/hyy157]
- Bananzadeh A, Mokhtari M, Sohooli M, Shekouhi R. Two cases of primary leiomyosarcoma of sigmoid colon treated 5 with laparoscopic surgery: A case report and a review of literature. Int J Surg Case Rep 2021; 87: 106420 [PMID: 34543950 DOI: 10.1016/j.ijscr.2021.106420]
- Massaras D, Kontis E, Stamatis K, Zampeli E, Myoteri D, Primetis E, Pantiora E, Fragulidis G. Primary leiomyosarcoma 6 of the colon with synchronous liver metastasis. Rare Tumors 2022; 14: 20363613221080549 [PMID: 35360880 DOI: 10.1177/20363613221080549]
- Hamai Y, Hihara J, Emi M, Aoki Y, Kushitani K, Tanabe K, Okada M. Leiomyosarcoma of the sigmoid colon with 7 multiple liver metastases and gastric cancer: a case report. BMC Gastroenterol 2012; 12: 98 [PMID: 22849696 DOI: 10.1186/1471-230X-12-98
- 8 Kim YW, Lee JH, Kim JE, Kang J. Surgical resection of liver metastasis of leiomyosarcoma. Korean J Clin Oncol 2017; 13: 143-146 [DOI: 10.14216/kjco.17022]
- Mizoshiri N, Shirai T, Terauchi R, Tsuchida S, Mori Y, Katsuyama Y, Hayashi D, Konishi E, Kubo T. Hepatic metastases from primary extremity leiomyosarcomas: Two case reports. Medicine (Baltimore) 2018; 97: e0598 [PMID: 29718861 DOI: 10.1097/MD.000000000010598]
- Delisle M, Alshamsan B, Nagaratnam K, Smith D, Wang Y, Srikanthan A. Metastasectomy in Leiomyosarcoma: A 10 Systematic Review and Pooled Survival Analysis. Cancers (Basel) 2022; 14 [PMID: 35804827 DOI: 10.3390/cancers14133055
- Lang H, Nussbaum KT, Kaudel P, Frühauf N, Flemming P, Raab R. Hepatic metastases from leiomyosarcoma: A single-11 center experience with 34 liver resections during a 15-year period. Ann Surg 2000; 231: 500-505 [PMID: 10749609 DOI: 10.1097/00000658-200004000-00007
- 12 Devriendt S, Leman G, Vanrykel F. Primary leiomyosarcoma of the colon: a case report and review of the literature. Acta Chir Belg 2020; 120: 353-356 [PMID: 30879400 DOI: 10.1080/00015458.2019.1589185]
- Krzyston H, Morse B, Deperalta D, Rishi A, Kayaleh R, El-Haddad G, Smith J, Druta M, Kis B. Liver-directed treatments 13 of liver-dominant metastatic leiomyosarcoma. Diagn Interv Radiol 2020; 26: 449-455 [PMID: 32673206 DOI: 10.5152/dir.2020.19405]
- Tirotta F, Hodson J, Parente A, Pasquali S, Sutcliffe R, Desai A, Muiesan P, Ford SJ, Fiore M, Gronchi A, Almond LM. Liver resection for sarcoma metastases: A systematic review and experience from two European centres. Eur J Surg Oncol 2020; 46: 1807-1813 [PMID: 32798014 DOI: 10.1016/j.ejso.2020.05.024]
- Marudanayagam R, Sandhu B, Perera MT, Bramhall SR, Mayer D, Buckels JA, Mirza DF. Liver resection for metastatic 15 soft tissue sarcoma: an analysis of prognostic factors. Eur J Surg Oncol 2011; 37: 87-92 [PMID: 21163386 DOI: 10.1016/j.ejso.2010.11.006]



WJGS | https://www.wjgnet.com



Published by Baishideng Publishing Group Inc 7041 Koll Center Parkway, Suite 160, Pleasanton, CA 94566, USA Telephone: +1-925-3991568 E-mail: bpgoffice@wjgnet.com Help Desk: https://www.f6publishing.com/helpdesk https://www.wjgnet.com

