World Journal of *Gastrointestinal Oncology*

World J Gastrointest Oncol 2022 November 15; 14(11): 2088-2301





Published by Baishideng Publishing Group Inc

WU

GO World Journal of Gastrointestinal

Contents

Monthly Volume 14 Number 11 November 15, 2022

MINIREVIEWS

Portal vein embolization failure: Current strategies and future perspectives to improve liver hypertrophy 2088 before major oncological liver resection

Cassese G, Han HS, Lee B, Cho JY, Lee HW, Guiu B, Panaro F, Troisi RI

ORIGINAL ARTICLE

Basic Study

- 2097 Proteomic signatures of infiltrative gastric cancer by proteomic and bioinformatic analysis Zhang LH, Zhuo HQ, Hou JJ, Zhou Y, Cheng J, Cai JC
- 2108 Potential role of long noncoding RNA RP5-881L22.5 as a novel biomarker and therapeutic target of colorectal cancer

Zong H, Zou JQ, Huang JP, Huang ST

2122 Synaptophysin-like 2 expression correlates with lymph node metastasis and poor prognosis in colorectal cancer patients

Zhao ZX, Liu QL, Yuan Y, Wang FS

2138 Comprehensive analysis of the potential role and prognostic value of sine oculis homeobox homolog family in colorectal cancer

Fang ZX, Li CL, Wu Z, Hou YY, Wu HT, Liu J

2157 KLF16 promotes pancreatic adenocarcinoma cell proliferation and migration by positively regulating SMAD6

Mi W, Zheng Z, Lu JD, Duan SQ, Zhang J, Zhang HQ, Ding YX, Yin J, Cao F, Zhang J, Li F

2170 MiR-30e-3p inhibits gastric cancer development by negatively regulating THO complex 2 and PI3K/AKT/mTOR signaling

Gu XJ, Li YJ, Wang F, Ye T

E3 ubiquitin ligase TRIM55 promotes metastasis of gastric cancer cells by mediating epithelial-2183 mesenchymal transition

Li WW, Yuan H, Kong S, Tian SB

Clinical and Translational Research

2195 Missed colorectal cancers in a fecal immunochemical test-based screening program: Molecular profiling of interval carcinomas

van der Vlugt M, Carvalho B, Fliers J, Montazeri N, Rausch C, Grobbee EJ, Engeland MV, Spaander MCW, Meijer GA, Dekker E



Contents

Monthly Volume 14 Number 11 November 15, 2022

Case Control Study

2208 Oxidative imbalance increases the risk for colonic polyp and colorectal cancer development

Tsounis D, Villiotou V, Melpidou A, Pantsiou C, Argyrou A, Giannopoulou C, Grigoratou A, Rontogianni D, Mantzaris GJ, Papatheodoridis G

Retrospective Study

2224 Predictive value of indirect bilirubin before neoadjuvant chemoradiotherapy in evaluating prognosis of local advanced rectal cancer patients

Li SF, Wei R, Yu GH, Jiang Z

Observational Study

2238 Features of gastric cancer by anatomic subsite in northern China: A multi-center Health Science Report database study

Qu RZ, Ma YP, Bao XY, Tao LY, Zhou X, Lu SY, Zhang Y, Wang BY, Li F, Tuo L, Zhang ZP, Fu W

CASE REPORT

2253 A rare synchrony of adenocarcinoma of the ampulla with an ileal gastrointestinal stromal tumor: A case report

Matli VVK, Zibari GB, Wellman G, Ramadas P, Pandit S, Morris J

2266 Silent advanced large cell neuroendocrine carcinoma with synchronous adenocarcinoma of the colon: A case report

Baek HS, Kim SW, Lee ST, Park HS, Seo SY

2273 Surgical management of monomorphic epitheliotropic intestinal T-cell lymphoma followed by chemotherapy and stem-cell transplant: A case report and review of the literature

Bissessur AS, Zhou JC, Xu L, Li ZQ, Ju SW, Jia YL, Wang LB

- 2288 Surgical treatment of liver inflammatory pseudotumor-like follicular dendritic cell sarcoma: A case report Fu LY, Jiang JL, Liu M, Li JJ, Liu KP, Zhu HT
- Rare squamous cell carcinoma of the jejunum causing perforated peritonitis: A case report 2295 Xiao L, Sun L, Zhang JX, Pan YS



Contents

Monthly Volume 14 Number 11 November 15, 2022

ABOUT COVER

Associate Editor of World Journal of Gastroenterology Oncology, Keun-Yeong Jeong, PhD, Research Assistant Professor, Chief Executive Officer, PearlsinMires, Seoul 03690, South Korea. alvirus@naver.com

AIMS AND SCOPE

The primary aim of World Journal of Gastrointestinal Oncology (WJGO, World J Gastrointest Oncol) is to provide scholars and readers from various fields of gastrointestinal oncology with a platform to publish high-quality basic and clinical research articles and communicate their research findings online.

WJGO mainly publishes articles reporting research results and findings obtained in the field of gastrointestinal oncology and covering a wide range of topics including liver cell adenoma, gastric neoplasms, appendiceal neoplasms, biliary tract neoplasms, hepatocellular carcinoma, pancreatic carcinoma, cecal neoplasms, colonic neoplasms, colorectal neoplasms, duodenal neoplasms, esophageal neoplasms, gallbladder neoplasms, etc.

INDEXING/ABSTRACTING

The WJGO is now abstracted and indexed in PubMed, PubMed Central, Science Citation Index Expanded (SCIE, also known as SciSearch®), Journal Citation Reports/Science Edition, Scopus, Reference Citation Analysis, China National Knowledge Infrastructure, China Science and Technology Journal Database, and Superstar Journals Database. The 2022 edition of Journal Citation Reports® cites the 2021 impact factor (IF) for WJGO as 3.404; IF without journal self cites: 3.357; 5-year IF: 3.250; Journal Citation Indicator: 0.53; Ranking: 162 among 245 journals in oncology; Quartile category: Q3; Ranking: 59 among 93 journals in gastroenterology and hepatology; and Quartile category: Q3. The WJGO's CiteScore for 2021 is 3.6 and Scopus CiteScore rank 2021: Gastroenterology is 72/149; Oncology is 203/360.

RESPONSIBLE EDITORS FOR THIS ISSUE

Production Editor: Xiang-Di Zhang, Production Department Director: Xiang Li, Editorial Office Director: Jia-Ru Fan.

NAME OF JOURNAL	INSTRUCTIONS TO AUTHORS
World Journal of Gastrointestinal Oncology	https://www.wjgnet.com/bpg/gerinfo/204
ISSN	GUIDELINES FOR ETHICS DOCUMENTS
ISSN 1948-5204 (online)	https://www.wjgnet.com/bpg/GerInfo/287
LAUNCH DATE	GUIDELINES FOR NON-NATIVE SPEAKERS OF ENGLISH
February 15, 2009	https://www.wjgnet.com/bpg/gerinfo/240
FREQUENCY	PUBLICATION ETHICS
Monthly	https://www.wjgnet.com/bpg/GerInfo/288
EDITORS-IN-CHIEF	PUBLICATION MISCONDUCT
Monjur Ahmed, Florin Burada	https://www.wjgnet.com/bpg/gerinfo/208
EDITORIAL BOARD MEMBERS	ARTICLE PROCESSING CHARGE
https://www.wjgnet.com/1948-5204/editorialboard.htm	https://www.wjgnet.com/bpg/gerinfo/242
PUBLICATION DATE	STEPS FOR SUBMITTING MANUSCRIPTS
November 15, 2022	https://www.wjgnet.com/bpg/GerInfo/239
COPYRIGHT	ONLINE SUBMISSION
© 2022 Baishideng Publishing Group Inc	https://www.f6publishing.com

© 2022 Baishideng Publishing Group Inc. All rights reserved. 7041 Koll Center Parkway, Suite 160, Pleasanton, CA 94566, USA E-mail: bpgoffice@wjgnet.com https://www.wjgnet.com



0 WJ

World Journal of **Gastrointestinal** Oncology

Submit a Manuscript: https://www.f6publishing.com

World J Gastrointest Oncol 2022 November 15; 14(11): 2253-2265

DOI: 10.4251/wjgo.v14.i11.2253

ISSN 1948-5204 (online)

CASE REPORT

A rare synchrony of adenocarcinoma of the ampulla with an ileal gastrointestinal stromal tumor: A case report

Venkata Vinod Kumar Matli, Gazi B Zibari, Gregory Wellman, Poornima Ramadas, Sudha Pandit, James Morris

Specialty type: Oncology

reviewed.

Provenance and peer review: Unsolicited article; Externally peer

Peer-review model: Single blind

Peer-review report's scientific quality classification

Grade A (Excellent): 0 Grade B (Very good): B Grade C (Good): C Grade D (Fair): 0 Grade E (Poor): E

P-Reviewer: Frosio F, Italy; Li W, China; Pan Y, China

Received: July 11, 2022 Peer-review started: July 11, 2022 First decision: August 19, 2022 Revised: September 15, 2022 Accepted: October 2, 2022 Article in press: October 2, 2022 Published online: November 15, 2022



Venkata Vinod Kumar Matli, Department of Internal Medicine, Christus Highland Medical Center, Shreveport, LA 71106, United States

Gazi B Zibari, Division of Hepatobiliary Surgery, Willis-Knighton Health System, Shreveport, LA 711103, United States

Gregory Wellman, Department of Gastrointestinal and Liver Pathology, Christus Highland Medical Center, Shreveport, LA 71105, United States

Poornima Ramadas, Division of Hematology and Oncology, Louisiana State University Health Sciences Center, Shreveport, LA 71103, United States

Sudha Pandit, James Morris, Division of Gastroenterology and Hepatology, Louisiana State University Health Sciences Center, Shreveport, LA 71103, United States

Corresponding author: Venkata Vinod Kumar Matli, MD, Attending Doctor, Department of Internal Medicine, Christus Highland Medical Center, 1455 E Bert Kouns Industrial Loop Christus Highland Medical Center, Shreveport, LA 71106, United States. vmatli@soundphysicians.com

Abstract

BACKGROUND

This is a unique case of a patient who was found to have two extremely rare primary malignancies synchronously, i.e., an ampullary adenocarcinoma arising from a high-grade dysplastic tubulovillous adenoma of the ampulla of Vater (TVAoA) with a high-grade ileal gastrointestinal stromal tumor (GIST). Based on a literature review and to the best of our knowledge, this is the first report of this synchronicity. Primary ampullary tumors are extremely rare, with an incidence of four cases *per* million population, which is approximately 0.0004%. Distal duodenal polyps are uncommon and have a preponderance of occurring around the ampulla of Vater. An adenoma of the ampulla (AoA) may occur sporadically or with a familial inheritance pattern, as in hereditary genetic polyposis syndrome such as familial adenomatous polyposis syndrome (FAPS). We report a case of a 77-year-old male who was admitted for painless obstructive jaundice with a 40pound weight loss over a two-month period and who was subsequently diagnosed with two extremely rare primary malignancies, i.e., an adenocarcinoma of the ampulla arising from a high-grade TVAoA and a high-grade ileal GIST found synch-ronously.



CASE SUMMARY

A 77-year-old male was admitted for generalized weakness with an associated weight loss of 40 pounds in the previous two months and was noted to have painless obstructive jaundice. The physical examination was benign except for bilateral scleral and palmar icterus. Lab results were significant for an obstructive pattern on liver enzymes. Serum lipase and carbohydrate antigen-19-9 levels were elevated. Computed tomography (CT) of the abdomen and pelvis and magnetic resonance cholangiopancreatography were consistent with a polypoid mass at the level of the common bile duct (CBD) and the ampulla of Vater with CBD dilatation. The same lesions were visualized with endoscopic retrograde cholangiopancreatography. Histopathology of endoscopic forceps biopsy showed TVAoA. Histopathology of the surgical specimen of the resected ampulla showed an adenocarcinoma arising from the TVAoA. Abdominal and pelvic CT also showed a coexisting heterogeneously enhancing, lobulated mass in the posterior pelvis originating from the ileum. The patient underwent ampullectomy and resection of the mass and ileo-ileal side-to-side anastomosis followed by chemoradiation. Histopathology of the resected mass confirmed it as a high-grade, spindle cell GIST. The patient is currently on imatinib, and a recent follow-up positron emission tomography (PET) scan showed a complete metabolic response.

CONCLUSION

This case is distinctive because the patient was diagnosed with two synchronous and extremely rare high-grade primary malignancies, *i.e.*, an ampullary adenocarcinoma arising from a highgrade dysplastic TVAoA with a high-grade ileal GIST. An AoA can occur sporadically and in a familial inheritance pattern in the setting of FAPS. We emphasize screening and surveillance colonoscopy when one encounters an AoA in upper endoscopy to check for FAPS. An AoA is a premalignant lesion, particularly in the setting of FAPS that carries a high risk of metamorphism to an ampullary adenocarcinoma. Final diagnosis should be based on a histopathologic study of the surgically resected ampullary specimen and not on endoscopic forceps biopsy. The diagnosis of AoA is usually incidental on upper endoscopy. However, patients can present with constitutional symptoms such as significant weight loss and obstructive symptoms such as painless jaundice, both of which occurred in our patient. Patient underwent ampullectomy with clear margins and ileal GIST resection. Patient is currently on imatinib adjuvant therapy and showed complete metabolic response on follow up PET scan.

Key Words: Tubulovillous adenoma of the ampulla of Vater; Ampullary adenocarcinoma; Gastrointestinal stromal tumor; Ampullary polyp; Small bowel mesenchymal tumor; Case report

©The Author(s) 2022. Published by Baishideng Publishing Group Inc. All rights reserved.

Core Tip: This case is distinctive because the patient was diagnosed with two synchronous and extremely rare high-grade primary malignancies, *i.e.*, an ampullary adenocarcinoma arising from a high-grade dysplastic tubulovillous adenoma of the ampulla of Vater (TVAoA) with a high-grade ileal gastrointestinal stromal tumor (GIST). Based on a literature review, this is the first report of an ampullary adenocarcinoma coexisting with an ileal GIST. AoA may occur sporadically or in a familial inheritance pattern, as in the setting of familial adeno-matous polyposis syndrome (FAPS). We emphasize the need for screening and surveillance colonoscopy when one encounters an AoA in upper endoscopy to check for FAPS. TVAoA is a premalignant lesion, particularly in the setting of FAPS, and carries a high risk for metamorphism to an ampullary adenocarcinoma.

Citation: Matli VVK, Zibari GB, Wellman G, Ramadas P, Pandit S, Morris J. A rare synchrony of adenocarcinoma of the ampulla with an ileal gastrointestinal stromal tumor: A case report. World J Gastrointest Oncol 2022; 14(11): 2253-2265

URL: https://www.wjgnet.com/1948-5204/full/v14/i11/2253.htm DOI: https://dx.doi.org/10.4251/wjgo.v14.i11.2253

INTRODUCTION

Solitary adenomas involving the ampulla of Vater (AoV) account for 5% of gastrointestinal tumors, and most are found incidentally on endoscopy[1]. Adenomas of the ampulla of Vater (AoAs) may be sporadic, as in our case, or follow a familial inheritance pattern, as in the setting of familial



adenomatous polyposis syndrome (FAPS). Although these lesions are rare, the study of AoA is essential, as they are premalignant, and the risk of progression to an adenocarcinoma is high[1].

We report the case of a 77-year-old male who presented with generalized weakness along with associated decreased appetite and a 40-pound weight loss for approximately two months and who was found to have a solitary high-grade tubulovillous adenoma of the ampulla of Vater (TVAoA); the initial diagnosis was a high-grade TVAoA. However, the diagnosis ultimately changed to an ampullary adenocarcinoma arising from a TVAoA. The patient also had a coexisting small bowel gastrointestinal stromal tumor (GIST). This case is unique because of the synchronicity of two extremely primary malignancies, i.e., an ampullary adenocarcinoma arising from a high-grade dysplastic TVAoA with a high-grade ileal GIST. There is a scarcity of literature on this topic, and we feel it is interesting to discuss the diagnosis, management, and follow-up associated with this case.

CASE PRESENTATION

Chief complaints

The patient was a 77-year-old Caucasian male who presented with generalized weakness and decreased appetite associated with a weight loss of approximately 40 pounds in the last 2 months.

History of present illness

This patient had a medical history significant for essential hypertension, type 2 diabetes mellitus, and hyperlipidemia, and he presented with generalized weakness with decreased appetite associated with a weight loss of approximately 40 pounds in the prior 2 mo. He denied any abdominal pain, nausea, vomiting, or diarrhea but noted that recently his urine had become dark and his skin had become yellowish in color.

History of past illness

The patient had a medical history significant for essential hypertension, type 2 diabetes mellitus, and hyperlipidemia.

Personal and family history

He denied smoking tobacco, alcohol use, or any kind of illicit drug abuse. Family history was insignificant.

Physical examination

The patient's vital signs were stable. The physical examination was significant for scleral and palmar icterus. No lymph nodes were palpable. The rest of the physical examination findings were benign.

Laboratory examinations

Complete blood counts were normal. A comprehensive metabolic panel revealed a serum sodium level of 128 mmol/L, creatinine level of 1.5 mg/dL, and lipase level of 1904 U/L, which decreased to 755 U/L on the day of discharge. The hepatitis panel was negative. Liver function tests are shown in Table 1, and tumor markers are shown in Table 2.

Imaging examinations

Contrast-enhanced computed tomography (CT) of the abdomen and pelvis showed a polypoid, soft tissue mass at the level of the distal common bile duct (DCBD)/AoV measuring approximately 9 mm with resultant intra- and extrahepatic biliary dilatation (Figure 1A and B). The CBD measured 15 mm in diameter, and cystic lesions measuring up to 1 cm were noted in the tail of the pancreas. There was a heterogeneously enhanced lobulated mass with punctate calcifications in the posterior pelvis likely originating from the serosal surface of the pelvic small bowel (Figure 1C and D). Magnetic resonance cholangiopancreatography (MRCP) (Figure 2) showed a polypoid mass again noted at the level of the DCBD/AoV. It measured approximately 2.3 cm × 2.0 cm × 1.7 cm with a slightly prominent pancreatic duct measuring 6 mm in diameter. Given his CT and MRCP findings, medical gastroenterology and general surgery experts were consulted. He underwent endoscopic retrograde cholangiopancreatography (ERCP), which showed abnormal papillae with polypoid masses (Figure 3). Sphincterotomy and deep cannulation procedures were performed and confirmed by fluoroscopy. It showed CBD dilatation, and there was an abrupt cutoff at the distal aspect. The general surgery consultant recommended biopsy of the pelvic mass for probable metastatic disease. The patient underwent positron emission tomography (PET), which showed an endo-biliary stent in the region of the papilla, a 1.7 cm ampullary mass with intense fluorodeoxyglucose (FDG) avidity (Figure 4A) and an oval-shaped, well-defined FDG-avid lesion measuring approximately 6 cm × 3 cm (Figure 4B), with a small punctate area of calcification present within the lesion located deep in the pelvis along the posterior margin of the small bowel loops. No FDG-avid lymph nodes were identified. No lytic or blastic FDG lesions were observed.



Matli VVK et al. Synchrony of metamorphosis of a tubulovillous adenoma

Table 1 Liver function tests				
Liver function tests	On admission	On discharge		
ALT	299	196		
AST	122	75		
ALP	848	754		
Total Bilirubin	5.9	2.6		
Direct Bilirubin	4.2	2.0		
Albumin	3.0	2.6		

AST: Aspartate aminotransferase, ALT: Alanine aminotransferase, ALP: Alkaline phosphatase. AST/ALT/ALP = U/Liter.

Table 2 Tumor markers			
Tumor marker	Result	Normal range	
CEA	0.99	0.01-4.00	
CA-19	454	0.00-37	

CEA: Carcinoembryonic antigen, ng/mL; CA-19: Carbohydrate antigen-19, U/mL.

Histopathology of the ampullary mass that was biopsied on endoscopy showed a tubulovillous adenoma with high-grade dysplasia (Figure 5).

MULTIDISCIPLINARY EXPERT CONSULTATION

Gazi B. Zibari, MD, FACS, Academic Chairman of the Dept of Surgery, Program Director of Surgery Residency, Director, John C. McDonald Regional Transplant & Hepato-Pancreato-Biliary Center, Willis Knighton Health System.

This case was discussed at the hepatobiliary multidisciplinary conference, and all images and paths were discussed. It was recommended for the patient to undergo resection of both the ampullary mass and small bowel lesions. The patient was an ideal candidate for the Whipple procedure, even robotically/laparoscopically. However, the patient only consented to ampullectomy, not to the Whipple procedure. The patient underwent duodenal exploration and was found to have a broad ampullary polypoid lesion that was not amenable to endoscopic resection. However, endoscopic ultrasound and intraoperative ultrasound did not reveal any evidence of pancreatic invasion. We advanced a Fogarty catheter via the cystic duct through the ampulla down to the duodenum. The ampullary mass was excised with a negative margin as well as negative peri-pancreatic/peri-duodenal nodes per frozen section (Figure 6A and B).

Subsequently, a pedunculated ileal GIST was found approximately 150 cm proximal to the ileocecal valve. This was resected en bloc with a loop of small bowel. There was no associated mesenteric adenopathy. Subsequently, side-to-side small bowel anastomoses were created (Figure 6C).

With an adenocarcinoma in the specimen and a close margin on permanent section, the patient did not undergo the Whipple procedure, and the patient also wished to undergo chemotherapy and was therefore scheduled to see medical and radiation oncology experts.

Surgical pathology

Histopathology of the sections of the ampullary mass (Figure 7A and B) demonstrated a 1.5 cm invasive adenocarcinoma arising from a high-grade dysplastic TVAoA. The tumor invaded the muscularis propria of the duodenum. The tumor invaded 1 mm of the pancreas but did not invade the pancreatic parenchyma. In the intact specimen, no tumor was present at the surgical margins of the resection. Given the likelihood that nonmarginal tissue may be exposed to thermal artifacts, the margins of resection were deemed to be free of tumors.

Histopathology of the sections of the small bowel mass (Figure 7C and D) demonstrated a high-grade, GIST spindle cell type, with 15 mitoses per 5 square millimeters. A series of special stains (Figure 7E) with working controls was performed. The tumor cells were positive for DOG-1 and CD 117, consistent with a GIST.



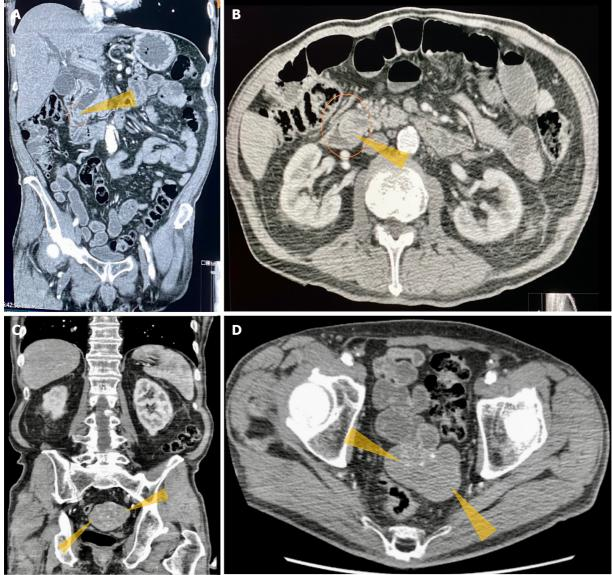

DOI: 10.4251/wjgo.v14.i11.2253 Copyright ©The Author(s) 2022.

Figure 1 Computerized tomography of the abdomen and pelvis with contrast images. A: Computerized tomography (CT) abdomen and pelvis with contrast. Coronal section shows obstructed distal common bile duct (CBD) due to a 9 mm polypoid intraluminal (pointed yellow arrows) lesion in the distal CBD; B: CT of the abdomen and pelvis with contrast. Axial section shows polypoid, soft tissue mass at the level of distal common bile duct (pointed yellow arrows); C: CT of the abdomen and pelvis with contrast. Heterogeneously enhanced lobulated mass with punctate calcifications (pointed yellow triangles) in the posterior pelvis originating from the serosal surface of the pelvic small bowel; D: CT of the abdomen and pelvis with contrast. Axial section shows a heterogeneously enhanced lobulated mass with punctate calcifications (pointed yellow triangle) in the posterior pelvis originating from the serosal surface of the pelvic small bowel; D: CT of the abdomen and pelvis with contrast. Axial section shows a heterogeneously enhanced lobulated mass with punctate calcifications (pointed yellow triangle) in the posterior pelvis originating from the serosal surface of the pelvic small bowel.

FINAL DIAGNOSIS

The final diagnosis was a T2N0M0 adenocarcinoma of the ampulla arising from a high-grade TVAoA coexisting with a T3N0M0 high-grade ileal GIST.

TREATMENT

As mentioned above in the multidisciplinary expert consultation, the patient underwent surgical ampullectomy, ileal GIST resection with ileo-ileal side to side anastomosis. The patient was scheduled for chemoradiation as recommended by medical oncologist.

Baishideng® WJGO https://www.wjgnet.com

Matli VVK et al. Synchrony of metamorphosis of a tubulovillous adenoma

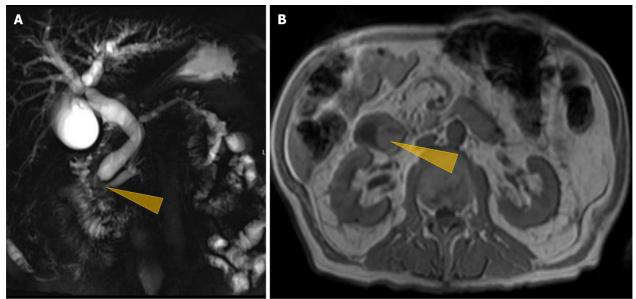

DOI: 10.4251/wjgo.v14.i11.2253 Copyright ©The Author(s) 2022.

Figure 2 Magnetic resonance cholangiopancreaticography imaging studies. A: Magnetic resonance cholangio pancreaticography image showing intra and extrahepatic biliary dilatation and a polypoid mass was noted at the level of the distal common bile duct (CBD)/ampulla of Vater (Pointed yellow triangle). It measured approximately 2.3 cm × 2.0 cm × 1.7 cm with a slightly prominent pancreatic duct measuring 6 mm in diameter. Common bile duct was measured 14 mm in diameter; B: Magnetic resonance imaging of the abdomen showing a polypoid mass (pointed yellow triangle) at the level of the CBD.

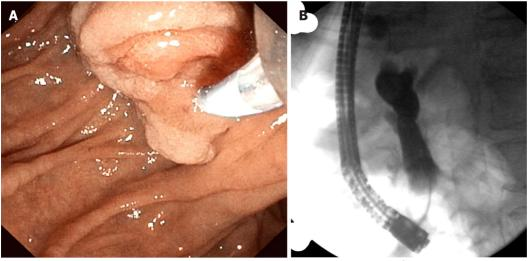

DOI: 10.4251/wjgo.v14.i11.2253 Copyright ©The Author(s) 2022.

Figure 3 Endoscopic retrograde pancreatography studies. A: The patient had abnormal papilla with a polypoid mass. Sphincterotomy and deep cannulation procedures were performed and confirmed by fluoroscopy. endoscopic retrograde cholangiopancreatography (ERCP) showed common bile duct (CBD) dilatation, and there was an abrupt cutoff at the distal aspect; B: ERCP fluoroscopy. Fluoroscopy showed CBD dilatation, and there was an abrupt cutoff at the distal aspect.

OUTCOME AND FOLLOW-UP

Surveillance CT of the chest, abdomen and pelvis w/contrast on three months after surgery showed no findings for metastatic disease (Figure 8).

After three weeks of recovery from ampullectomy, the patient underwent five and half weeks of external beam radiation therapy with concurrent chemotherapy with 5-fluorouracil. He is currently on an adjuvant therapy of imatinib (400 mg *per* oral daily) for the GIST. His repeat PET scan performed on August 2022 showed a complete metabolic response (16).

Baishidena® WJGO https://www.wjgnet.com

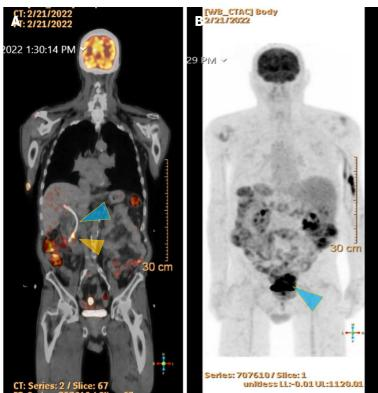

DOI: 10.4251/wjgo.v14.i11.2253 Copyright ©The Author(s) 2022.

Figure 4 18F-Flurodeoxyglucose positron emission tomography scan studies. A: Shows an end-obiliary stent in the region of the papilla (blue triangle) and a 1.7 cm ampullary mass with intense fluorodeoxyglucose (FDG) avidity(yellow triangle); B: Shows an oval-shaped, well-defined, FDG-avid lesion measuring approximately 6 cm × 3 cm with a small, punctate area of calcification was present in the lesion located deep in the pelvis along the posterior margin of small bowel loops (blue triangle) with intense FDG avidity.

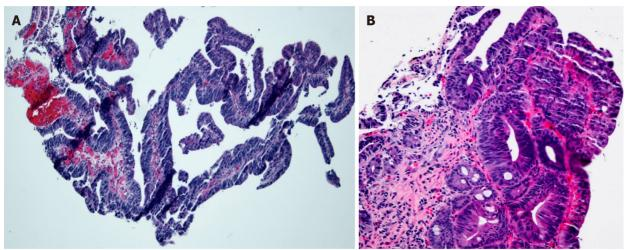

DOI: 10.4251/wjgo.v14.i11.2253 Copyright ©The Author(s) 2022.

Figure 5 Histopathology of endoscopic biopsy. A: Medium-power photomicrograph demonstrating dysplastic glandular epithelium with a tubulovillous architecture (hematoxylin and eosin stain, 100 × original magnification); B: High-power photomicrograph showing high-grade glandular dysplasia (hematoxylin and eosin stain, 200 × original magnification).

DISCUSSION

This is a unique case of a patient who was found to have two extremely primary malignancies synchronously, *i.e.*, an ampullary adenocarcinoma arising from a high-grade dysplastic TVAoA with a high-grade ileal GIST. Based on a literature review and to the best of our knowledge, this is the first report of this synchronicity. Primary ampullary tumors are extremely rare, with an incidence of four cases per million population, which is approximately 0.0004%. Distal duodenal polyps are uncommon and have a preponderance of occurring around the ampulla of Vater. Duodenal polyps are found in



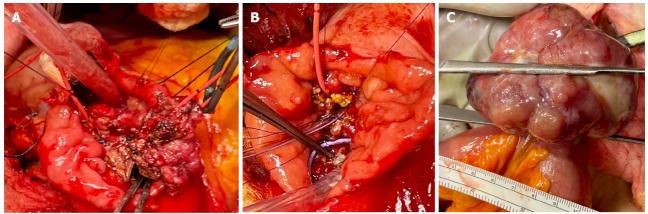

DOI: 10.4251/wjgo.v14.i11.2253 Copyright ©The Author(s) 2022.

Figure 6 Intraoperative images. A: A broad base ampullary mass with red Fogarty catheter was advanced from the cystic duct down through the ampulla to the duodenum; B: The ampullary mass was excised, and two internal stents were placed in the bile duct and pancreatic duct in addition to the red Fogarty catheter in the bile duct; C: Pedunculated gastrointestinal stromal tumor arising from the small bowel approximately 150 cm proximal to the ileocecal valve.

4.6% of patients referred for upper endoscopy[2]. Duodenal polyps occur more frequently in the ampulla than in the distal duodenum. Because of the widespread use of upper endoscopy, the incidence of ampullary tumors has been increasing.

Adenomas are the most common ampullary tumors. AoAs can occur as sporadic in a familial inheritance pattern, such as in the setting of FAPS. Two essential points prompted us to write this case report. Firstly, when an AoA is found on upper endoscopy, patients should be sent for screening and periodic surveillance colonoscopy for FAPS. Secondly, AoAs are premalignant lesions can progress to an ampullary adenocarcinoma, which should be identified early for appropriate management and improved outcome. An AoA in the setting of FAPS has a high risk for progression to an ampullary adenocarcinoma. Compared with non-FAPS patients, these patients have an approximately 124-fold increased risk of progression[3]. The diagnosis of an AoA is usually incidental. However, some patients present with obstructive symptoms, such as painless jaundice associated with weight loss, which occurred in our patient due to CBD obstruction[3]. This results in pancreatitis due to pancreatic duct obstruction[3]. When there are constitutional symptoms such as weight loss, an in-depth work-up is needed to evaluate the potential malignant transformation of an AoA. Endoscopic forceps biopsy is only diagnostic in 64% of cases. Diagnostic accuracy is greater when histopathological studies are performed on surgical specimens. Therefore, a final diagnosis should only be made when surgical pathology is available[3,4].

Ampullary carcinoma is the 2nd most common periampullary regional cancer and metastasizes locally in the abdomen and to the liver. Distant metastasis is less common, but there are case reports describing skeletal and brain metastases[1]. Carcinoma of the ampulla of Vater is a rare tumor accounting for approximately 0.2% of all gastrointestinal malignancies, with an estimated incidence of < 6 cases per million people *per* year[1]. AoAs and adenocarcinomas originate from the glandular epithelium of the AoV[5]. The cell of origin of these cancers is the epithelial covering of the distal parts of the CBD, pancreatic duct, and periampullary duodenum. Histological subtypes that are common are mucinous, signet ring cell, neuroendocrine, and undifferentiated carcinomas.

A study by Seifert *et al*^[6] revealed that 30% of ampullary adenomas progressed to ampullary adenocarcinomas, which were found during surgery or on follow-up. It also showed that 41.2% of surgically resected ampullary adenocarcinoma patients had residual well-differentiated adenomatous tissue^[6].

The next step after diagnosis is established is staging. The usual imaging modalities are CT of the chest, abdomen, and pelvis, MRCP, endoscopic ultrasound, and endoscopic intraductal ultrasound. If there is any biliary tree abnormality in the CT or MRCP, then ERCP plays an important role. ERCP can be diagnostic for determining the extent of the spread of the tumor followed by sphincterotomy and stent placement to facilitate pancreaticobiliary drainage[3].

Incidental and small adenomas may not need any treatment, but high-grade dysplastic tubulovillous adenomas require definitive treatment due to the potential risk of progression to an adenocarcinoma[5]. Management of an ampullary adenocarcinoma:

The patient had a broad-based adenoma in the ampulla, and ampullectomy could have been performed robotically, but it would have been performed for a longer time, and we were concerned about negative margins. On the other hand, a robotic Whipple procedure is possible, but the patient did not agree to that procedure.

In regards to the ileal GIST, minimally invasive surgical resection and robotic resection are available options, although rupture of the tumor may be a potential complication. We have done many of these



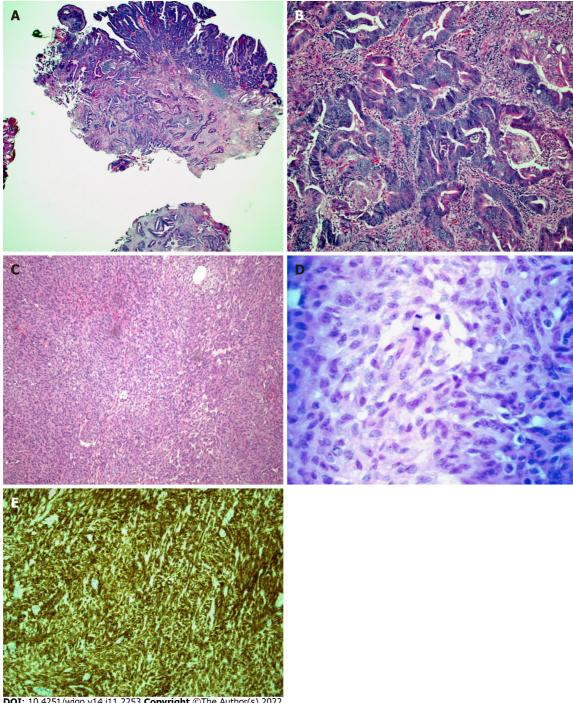

DOI: 10.4251/wjgo.v14.i11.2253 Copyright ©The Author(s) 2022.

Figure 7 Histopathology of the surgically resected ampullary mass and ileal mass. A: Low-power micrograph of invasive adenocarcinoma arising from a tubulovillous adenoma with high-grade dysplasia in the ampullary region (hematoxylin and eosin stain, original magnification 20 ×); B: High-power micrograph of ampullary mass showing malignant glands (hematoxylin and eosin stain, original magnification 100 ×); C: Low-power photomicrograph of ileal mass showing the spindle cell morphology of a gastrointestinal stromal tumor (GIST) (hematoxylin and eosin stain, 100 × original magnification); D: A high-power view of cellular mitosis within the ileal GIST (hematoxylin and eosin stain, 600 × original magnification) showed 15 mitoses per 5 square millimeters; E: Immunohistochemical staining for CD117 showing strong and diffuse cytoplasmic immunoreactivity confirming GIST (hematoxylin and eosin stain, 100 × original magnification).

> procedures and have never had a rupture at our facility; in fact, robotic articulation does help to maneuver the tumor without traumatizing it. Therefore, we can perform both ampullectomy, duodenal polyp excision and GIST with minimally invasive surgery either robotically or laparoscopically; some at our facility prefer robotic procedures because of the ease of anastomosis and articulation of the robot. With the Whipple procedure, we can obtain clear margins, but duodenal/ampullary lesions are more challenging because of the risk of positive margins.

> An overview of the management of ampullary adenomas and ampullary carcinomas is described in Table 3.

Baishideng® WJGO https://www.wjgnet.com

Matli VVK et al. Synchrony of metamorphosis of a tubulovillous adenoma

Table 3 Endoscopic					
Endoscopic			Surgical		
Curative	Palliative	Surveillance	Trans-duodenal ampullectomy	Radical or Whipple's resection	
Endoscopic snare polypectomy or piecemeal polypectomy	Invasive ampullary adenocarcinoma	FAPS	Benign ampullary adenomas that are difficult to operate on endoscopically[7]. The advantage of this is less morbidity and mortality and alternative access to ampullary tumor resection[7]	Ampullary adenocarcinoma. Radical resection if tumor burden in the duct is high	

FAPS: Familial adenomatous polyposis syndrome.

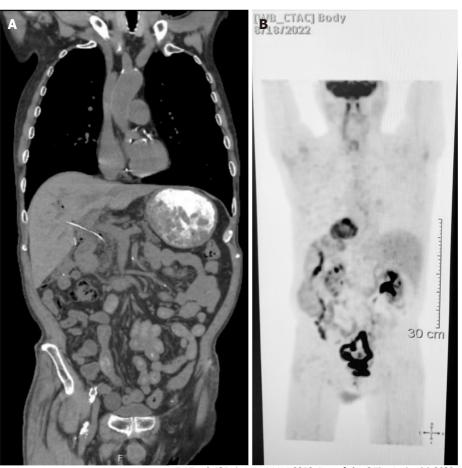

DOI: 10.4251/wjgo.v14.i11.2253 Copyright ©The Author(s) 2022.

Figure 8 Follow up computed tomography and positron emission tomography scan studies. A: Surveillance computed tomography of the chest, abdomen and pelvis w/contrast on three months after surgery showed no findings for metastatic disease; B: Follow-up positron emission tomography scan showing a complete metabolic response.

> GISTs are rare tumors comprising 3% of gastrointestinal tumors but are the most common mesenchymal tumors of the GI tract^[4]. The most common sites are the stomach (60%) and small bowel (30%)[2,3]. These are sporadic tumors, unlike ampullary adenomas. Some studies report that the incidence significantly varies from 0.4 to 2.0 cases per 100000 per year, with a slight male preponderance and a median age of 60-65 years [7-9].

> GISTs are malignant mesenchymal tumors whose cell of origin is the myenteric interstitial cells of Cajal; they are also known as pacemaker cells of the GI tract and are found in the proximal muscles surrounding the intermuscular plexus of the GI tract. They are soft tissue sarcomas of the GI tract, but they differ in genetics, pathogenesis, clinical presentation, and management[4].

> Most GISTs have universal expression of c-KIT/CD117. DOG-1 is another novel marker and can be seen in c-kit-negative cases. The mitotic rate can predict the risk of recurrence.

> In 1998, a breakthrough was achieved when the tyrosine kinase receptor mutation c-kit was identified [10]. The most common mutations in GISTs are located in c-KIT exon 11 in approximately 65% of cases and exon 9 in approximately 10%. GISTs with exon 11 mutations are more sensitive to the tyrosine kinase inhibitor imatinib than those with exon 9 mutations.



Reishidene® WJGO | https://www.wjgnet.com

Platelet-derived growth factor alpha (PDGFRA) mutations account for approximately 5%-10% of cases. Mutations are located on exons 12, 14, and 18. It is important to identify the D842 V2V mutation in exon 18, as this mutation confers resistance to imatinib. Avapritinib is the preferred treatment for GISTs with this mutation[4].

Other rare GIST mutations are BRAF and NTRK gene rearrangements, which carry therapeutic implications. Histopathological diagnosis depends upon morphological and immunochemical analysis of the tumor. Immunochemistry is usually positive for CD117(KIT) and/or DOG-1 in 95% of patients. Five percent of GISTs are negative for CD117 and/or DOG-1[8].

Mutational analysis of GISTs is important, as it has good predictive value for sensitivity to targeted therapy, as noted previously, and prognosis. The European Society for Medical Oncology practice guidelines recommend testing for mutations as a part of the diagnostic workup for all high-risk GISTs. GISTs negative for KIT/PDGFRA require subsequent immunochemical testing for succinate dehydrogenase complex subunit-B.

Management of GISTs includes multidisciplinary consultation with pathologists, radiologists, surgeons, medical oncologists, and gastroenterologists, *etc.*, to achieve better outcomes.

Standard management of a localized GIST is complete surgical resection or excision without dissection of clinically negative lymph nodes. The goal is to excise the tumor with negative margins. Tumors greater than 2 cm in size should be biopsied and surgically resected. If less than 2 cm in size, surveillance *via* endoscopic ultrasound can be performed. However, if lesions are suspicious, then they should be surgically resected. Small GISTs located in the upper and lower GI tract can be resected endoscopically by a surgeon who has endoscopic expertise.

Systemic therapy is performed as a neoadjuvant or adjuvant based on tumor size and other characteristics and is the main strategy for the management of advanced/metastatic disease (Tables 4 and 5).

The first-line treatment for KIT exon-9-mutated GISTs is imatinib (800 mg daily), whereas avapritinib (300 mg daily) is the first-line treatment for GISTs with PDGFRA exon 18 D842 V2V mutation[8]. The imatinib dose can be escalated from 400 mg to 800 mg when there is disease progression. Second-line therapy with sunitinib (50 mg daily) is recommended when there is intolerance to imatinib or progressive disease. Regorafenib (160 mg daily) is generally the third-line therapy for patients unresponsive to imatinib and sunitinib. Ripretinib (150 mg daily) is approved in patients who have received prior treatment with three or more kinase inhibitors, including imatinib.

National Comprehensive Cancer Network guidelines recommend follow-up with history and physical and imaging studies every 3 to 6 mo for the first 5 years and then annually after complete resection of GISTs. Relapse to the liver and peritoneum can occur, but distant metastasis to bone and other sites is rare.

The coexistence of the malignancies described in this case is extremely rare, and to our knowledge, this is the first reported case in the literature. Mazur and Clark[10] first published the term GIST in 1983; initially, we considered GISTs as neoplasms of smooth muscle cells and called them gastrointestinal smooth muscle tumors[10]. There have been case reports in the literature reporting GISTs occurring with other histologically diverse parallel primary malignancies. There have been reported occurrences of GISTs of the gastric antrum with colorectal adenocarcinomas[11] and duodenal GISTs with rectal adenocarcinomas[12]. There has been increasing evidence of coexistent, contemporaneous GISTs with other neoplasms of the breast, digestive tract, liver and urogenital system[7,13,14].

CONCLUSION

This case is distinctive because the patient was diagnosed with two synchronous and extremely rare high-grade primary malignancies, *i.e.*, an ampullary adenocarcinoma arising from a high-grade dysplastic TVAoA with a high-grade ileal GIST. An AoA can occur sporadically and in a familial inheritance pattern in the setting of FAPS. We emphasize screening and surveillance colonoscopy when one encounters an AoA in upper endoscopy to check for FAPS. An AoA is a premalignant lesion, particularly in the setting of FAPS that carries a high risk of metamorphism to an ampullary adenocarcinoma. Final diagnosis should be based on a histopathologic study of the surgically resected ampullary specimen and not on endoscopic forceps biopsy. The diagnosis of AoA is usually incidental on upper endoscopy. However, patients can present with constitutional symptoms such as significant weight loss and obstructive symptoms such as painless jaundice, both of which occurred in our patient. Patient underwent ampullectomy with clear margins and ileal GIST resection. Patient is currently on imatinib adjuvant therapy and showed complete metabolic response on follow up PET scan.

Zaishidenq® WJGO | https://www.wjgnet.com

Table 4 Management of Localized gastrointestinal stromal tumors					
Imatinib-sensitive m	utation				Imatinib- insensitive mutation
Uncomplicated (No ma expected with surgery)	jor complications	Complicated (Major complications expected with surgery)			See Table 5
Surgery (Resection of tumor with negative margins)		Preoperative imatinib for 6 mo			
Low/Intermediaterisk	High risk	Tumor negative or microscopically positive margins feasible		Tumor negative or microscopically positive margins not feasible	
Follow-up	Adjuvant treatment with imatinib for 36 mo	Low/Intermediaterisk Follow-up	High risk Adjuvant imatinib for 36 mo	Manage as advanced GIST or metastatic GIST	

GIST: Gastrointestinal stromal tumors.

Imatinib-sensitive mutations		Imatinib-insensitive mutations					
KIT mutations (except exon-9 variety)	Exon-9 KIT muta	itions	PDGFRA842 V2V mutation	BRAF mutation	NTRK translocation	SDHB	All other mutations
Imatinib 400 mg daily	Imatinib 800 mg daily		Avapritinib	BRAF inhibitor	NTRK inhibitorentrectiniblaro- trectinib	Customized management	Sunitinib
Imatinib responsive	Imatinib unrespo	onsive					
Surgery of the residual disease and continue imatinib for life	Excision and ablation of progressing lesion	Add and continue sunitinib if responsive					

ACKNOWLEDGEMENTS

The authors express their deepest appreciation to Manish Dhawan MD, Department of Hematology and Oncology and Dustin Hadley, Physician assistant, Department of Gastroenterology, Christus Highland Medical Center, who provided insightful comments about this research.

FOOTNOTES

Author contributions: Matli VVK obtained all the required data and drafted the article after literature review; Wellman G was a gastrointestinal and liver pathologist, reviewed the slides and revised the article; Ramadas P, medical oncologist, revised the article; Pandit S, gastroenterologist, reviewed the literature and revised the article; Zibari GB, hepatobiliary surgeon and Morris J, gastroenterologist and hepatologist, critically revised the article and approved the final version of the article.

Informed consent statement: Written informed consent was obtained from the patient for the publication of this article and any accompanying images.

Conflict-of-interest statement: All the authors report no relevant conflicts of interest for this article.

CARE Checklist (2016) statement: The authors have read the care checklist (2016), and the manuscript was prepared and revised according to the care checklist (2016).

Open-Access: This article is an open-access article that was selected by an in-house editor and fully peer-reviewed by external reviewers. It is distributed in accordance with the Creative Commons Attribution NonCommercial (CC BY-NC 4.0) license, which permits others to distribute, remix, adapt, build upon this work non-commercially, and license their derivative works on different terms, provided the original work is properly cited and the use is noncommercial. See: https://creativecommons.org/Licenses/by-nc/4.0/

Country/Territory of origin: United States



ORCID number: Venkata Vinod Kumar Matli 0000-0002-9678-4537; Gazi B Zibari 0000-0001-7689-4299; Gregory Wellman 0000-0001-6891-8211; Poornima Ramadas 0000-0002-7547-2315; Sudha Pandit 0000-0002-5220-0755; James Morris 0000-0002-9989-3966.

S-Editor: Fan JR L-Editor: A P-Editor: Zhang XD

REFERENCES

- 1 Voutsadakis IA, Doumas S, Tsapakidis K, Papagianni M, Papandreou CN, Bone and brain metastases from ampullary adenocarcinoma. World J Gastroenterol 2009; 15: 2665-2668 [PMID: 19496199 DOI: 10.3748/wjg.15.2665]
- Joensuu H, Hohenberger P, Corless CL. Gastrointestinal stromal tumour. Lancet 2013; 382: 973-983 [PMID: 23623056 2 DOI: 10.1016/S0140-6736(13)60106-3]
- 3 Kadado KJ, Abernathy OL, Salyers WJ, Kallail KJ. Gastrointestinal Stromal Tumor and Ki-67 as a Prognostic Indicator. Cureus 2022; 14: e20868 [PMID: 35145775 DOI: 10.7759/cureus.20868]
- Sugiyama Y, Sasaki M, Kouyama M, Tazaki T, Takahashi S, Nakamitsu A. Current treatment strategies and future perspectives for gastrointestinal stromal tumors. World J Gastrointest Pathophysiol 2022; 13: 15-33 [PMID: 35116177 DOI: 10.4291/wjgp.v13.i1.15]
- Sun JH, Chao M, Zhang SZ, Zhang GQ, Li B, Wu JJ. Coexistence of small cell neuroendocrine carcinoma and villous adenoma in the ampulla of Vater. World J Gastroenterol 2008; 14: 4709-4712 [PMID: 18698690 DOI: 10.3748/wjg.14.4709
- 6 Seifert E, Schulte F, Stolte M. Adenoma and carcinoma of the duodenum and papilla of Vater: a clinicopathologic study. Am J Gastroenterol 1992; 87: 37-42 [PMID: 1728122]
- Nilsson B, Bümming P, Meis-Kindblom JM, Odén A, Dortok A, Gustavsson B, Sablinska K, Kindblom LG. 7 Gastrointestinal stromal tumors: the incidence, prevalence, clinical course, and prognostication in the preimatinib mesylate era--a population-based study in western Sweden. Cancer 2005; 103: 821-829 [PMID: 15648083 DOI: 10.1002/cncr.20862]
- Casali PG, Blay JY, Abecassis N, Bajpai J, Bauer S, Biagini R, Bielack S, Bonvalot S, Boukovinas I, Bovee JVMG, Boye K, Brodowicz T, Buonadonna A, De Álava E, Dei Tos AP, Del Muro XG, Dufresne A, Eriksson M, Fedenko A, Ferraresi V, Ferrari A, Frezza AM, Gasperoni S, Gelderblom H, Gouin F, Grignani G, Haas R, Hassan AB, Hindi N, Hohenberger P, Joensuu H, Jones RL, Jungels C, Jutte P, Kasper B, Kawai A, Kopeckova K, Krákorová DA, Le Cesne A, Le Grange F, Legius E, Leithner A, Lopez-Pousa A, Martin-Broto J, Merimsky O, Messiou C, Miah AB, Mir O, Montemurro M, Morosi C, Palmerini E, Pantaleo MA, Piana R, Piperno-Neumann S, Reichardt P, Rutkowski P, Safwat AA, Sangalli C, Sbaraglia M, Scheipl S, Schöffski P, Sleijfer S, Strauss D, Strauss SJ, Hall KS, Trama A, Unk M, van de Sande MAJ, van der Graaf WTA, van Houdt WJ, Frebourg T, Gronchi A, Stacchiotti S; ESMO Guidelines Committee, EURACAN and GENTURIS. Gastrointestinal stromal tumours: ESMO-EURACAN-GENTURIS Clinical Practice Guidelines for diagnosis, treatment and follow-up. Ann Oncol 2022; 33: 20-33 [PMID: 34560242 DOI: 10.1016/j.annonc.2021.09.005]
- Søreide K, Sandvik OM, Søreide JA, Giljaca V, Jureckova A, Bulusu VR. Global epidemiology of gastrointestinal stromal tumours (GIST): A systematic review of population-based cohort studies. Cancer Epidemiol 2016; 40: 39-46 [PMID: 26618334 DOI: 10.1016/j.canep.2015.10.031]
- 10 Mazur MT, Clark HB. Gastric stromal tumors. Reappraisal of histogenesis. Am J Surg Pathol 1983; 7: 507-519 [PMID: 6625048 DOI: 10.1097/00000478-198309000-00001]
- Hussein MR, Alqahtani AS, Mohamed AM, Assiri YI, Alqahtani NI, Alqahtani SA, Ali HM, Elyas AAA, Al-Shraim MM, 11 Hussain SS, Abu-Dief EE. A Unique Coexistence of Rectal Adenocarcinoma and Gastric Antral Gastrointestinal Stromal Tumor: A Case Report and Minireview. Gastroenterology Res 2021; 14: 340-347 [PMID: 35059068 DOI: 10.14740/gr1482
- 12 Hakozaki Y, Sameshima S, Tatsuoka T, Okuyama T, Yamagata Y, Noie T, Oya M, Fujii A, Ueda Y, Shimura C, Katagiri K. Rectal carcinoma and multiple gastrointestinal stromal tumors (GIST) of the small intestine in a patient with neurofibromatosis type 1: a case report. World J Surg Oncol 2017; 15: 160 [PMID: 28835241 DOI: 10.1186/s12957-017-1231-31
- 13 Vassos N, Agaimy A, Hohenberger W, Croner RS. Coexistence of gastrointestinal stromal tumours (GIST) and malignant neoplasms of different origin: prognostic implications. Int J Surg 2014; 12: 371-377 [PMID: 24632413 DOI: 10.1016/j.ijsu.2014.03.004
- 14 Waidhauser J, Bornemann A, Trepel M, Märkl B. Frequency, localization, and types of gastrointestinal stromal tumorassociated neoplasia. World J Gastroenterol 2019; 25: 4261-4277 [PMID: 31435178 DOI: 10.3748/wjg.v25.i30.4261]





Published by Baishideng Publishing Group Inc 7041 Koll Center Parkway, Suite 160, Pleasanton, CA 94566, USA Telephone: +1-925-3991568 E-mail: bpgoffice@wjgnet.com Help Desk: https://www.f6publishing.com/helpdesk https://www.wjgnet.com

