

# World Journal of *Gastrointestinal Endoscopy*

*World J Gastrointest Endosc* 2023 October 16; 15(10): 584-633



## ORIGINAL ARTICLE

## Basic Study

- 584 Magnetic anchor technique assisted endoscopic submucosal dissection for early esophageal cancer  
*Pan M, Zhang MM, Xu SQ, Lyu Y, Yan XP*

## Retrospective Cohort Study

- 593 Direct cost variance analysis of peroral endoscopic myotomy *vs* heller myotomy for management of achalasia: A tertiary referral center experience  
*Haider SA, Bills GS, Gyawali CP, Laoveeravat P, Miller J, Softic S, Wagh MS, Gabr M*
- 602 Transoral outlet reduction: Outcomes of endoscopic Roux-en-Y gastric bypass revision in 284 patients at a community practice  
*Maselli DB, Chittajallu V, Wooley C, Waseem A, Lee D, Secic M, Donnangelo LL, Coan B, McGowan CE*

## Retrospective Study

- 614 Efficacy and safety of endoscopic retrograde cholangiopancreatography in recurrent pancreatitis of pediatric asparaginase-associated pancreatitis  
*Yang KH, Zeng JQ, Ding S, Zhang TA, Wang WY, Zhang JY, Wang L, Xiao J, Gong B, Deng ZH*

## CASE REPORT

- 623 Polyposis found on index colonoscopy in a 56-year-old female - *BMPR1A* variant in juvenile polyposis syndrome: A case report  
*Wu MY, Toon C, Field M, Wong M*
- 629 Gallbladder plication as a rare complication of endoscopic sleeve gastropasty: A case report  
*Quiroz Guadarrama CD, Saenz Romero LA, Saucedo Moreno EM, Rojano Rodríguez ME*

**ABOUT COVER**

Editorial Board Member of *World Journal of Gastrointestinal Endoscopy*, Mesut Akarsu, MD, Full Professor, Division of Gastroenterology, Department of Internal Medicine, Faculty of Medicine, Dokuz Eylul University, Izmir 35320, Turkey. mesut.akarsu@deu.edu.tr

**AIMS AND SCOPE**

The primary aim of *World Journal of Gastrointestinal Endoscopy* (WJGE, *World J Gastrointest Endosc*) is to provide scholars and readers from various fields of gastrointestinal endoscopy with a platform to publish high-quality basic and clinical research articles and communicate their research findings online.

WJGE mainly publishes articles reporting research results and findings obtained in the field of gastrointestinal endoscopy and covering a wide range of topics including capsule endoscopy, colonoscopy, double-balloon enteroscopy, duodenoscopy, endoscopic retrograde cholangiopancreatography, endosonography, esophagoscopy, gastrointestinal endoscopy, gastroscopy, laparoscopy, natural orifice endoscopic surgery, proctoscopy, and sigmoidoscopy.

**INDEXING/ABSTRACTING**

The WJGE is now abstracted and indexed in Emerging Sources Citation Index (Web of Science), PubMed, PubMed Central, Reference Citation Analysis, China National Knowledge Infrastructure, China Science and Technology Journal Database, and Superstar Journals Database. The 2023 Edition of Journal Citation Reports® cites the 2022 impact factor (IF) for WJGE as 2.0; IF without journal self cites: 1.9; 5-year IF: 3.3; Journal Citation Indicator: 0.28.

**RESPONSIBLE EDITORS FOR THIS ISSUE**

Production Editor: Yi-Xuan Cai; Production Department Director: Xu Guo; Editorial Office Director: Jia-Ping Yan.

**NAME OF JOURNAL**

*World Journal of Gastrointestinal Endoscopy*

**ISSN**

ISSN 1948-5190 (online)

**LAUNCH DATE**

October 15, 2009

**FREQUENCY**

Monthly

**EDITORS-IN-CHIEF**

Anastasios Koulaouzidis, Bing Hu, Sang Chul Lee, Joo Young Cho

**EDITORIAL BOARD MEMBERS**

<https://www.wjgnet.com/1948-5190/editorialboard.htm>

**PUBLICATION DATE**

October 16, 2023

**COPYRIGHT**

© 2023 Baishideng Publishing Group Inc

**INSTRUCTIONS TO AUTHORS**

<https://www.wjgnet.com/bpg/gerinfo/204>

**GUIDELINES FOR ETHICS DOCUMENTS**

<https://www.wjgnet.com/bpg/GerInfo/287>

**GUIDELINES FOR NON-NATIVE SPEAKERS OF ENGLISH**

<https://www.wjgnet.com/bpg/gerinfo/240>

**PUBLICATION ETHICS**

<https://www.wjgnet.com/bpg/GerInfo/288>

**PUBLICATION MISCONDUCT**

<https://www.wjgnet.com/bpg/gerinfo/208>

**ARTICLE PROCESSING CHARGE**

<https://www.wjgnet.com/bpg/gerinfo/242>

**STEPS FOR SUBMITTING MANUSCRIPTS**

<https://www.wjgnet.com/bpg/GerInfo/239>

**ONLINE SUBMISSION**

<https://www.f6publishing.com>





## Gallbladder plication as a rare complication of endoscopic sleeve gastroplasty: A case report

Cesar D Quiroz Guadarrama, Luis Andres Saenz Romero, Eric Misael Saucedo Moreno, Martín E Rojano Rodríguez

**Specialty type:** Gastroenterology and hepatology

**Provenance and peer review:**

Unsolicited article; Externally peer reviewed.

**Peer-review model:** Single blind

**Peer-review report's scientific quality classification**

Grade A (Excellent): 0  
Grade B (Very good): B  
Grade C (Good): C  
Grade D (Fair): 0  
Grade E (Poor): 0

**P-Reviewer:** Cesaretti M, Italy;  
Correia de Sa T, Portugal

**Received:** July 4, 2023

**Peer-review started:** July 4, 2023

**First decision:** August 16, 2023

**Revised:** August 30, 2023

**Accepted:** September 7, 2023

**Article in press:** September 7, 2023

**Published online:** October 16, 2023



**Cesar D Quiroz Guadarrama, Luis Andres Saenz Romero, Eric Misael Saucedo Moreno, Martín E Rojano Rodríguez,** Obesity Clinic and Bariatric Surgery, Dr. Manuel Gea González General Hospital, México 14080, Mexico

**Corresponding author:** Eric Misael Saucedo Moreno, MCh, MMed, Associate Specialist, Obesity Clinic and Bariatric Surgery, Dr. Manuel Gea González General Hospital, Tlalpan 14080, Mexico, Mexico. [eric.saucedo.m@gmail.com](mailto:eric.saucedo.m@gmail.com)

### Abstract

#### BACKGROUND

Endoscopic sleeve gastroplasty (ESG) is a minimally invasive procedure used in the treatment of obesity, with a complication rate of less than 2% of cases. There have been only two reported cases worldwide of gallbladder injuries as a major complication of ESG.

#### CASE SUMMARY

We present the case of a 34-year-old patient who developed a complication after ESG. The patient experienced epigastric and right hypochondrium pain 12 h after the procedure, and a positive Murphy's sign was identified on physical examination. Laboratory results showed a leukocyte count of  $17 \times 10^3/\mu\text{L}$ , and computed tomography indicated the presence of free fluid in the pelvic cavity and perihepatic recesses as well as a possible suture in the wall of the Hartmann's pouch toward the anterior surface of the stomach. A diagnostic laparoscopy was performed, revealing plication of the Hartmann's pouch wall to the anterior stomach wall. Laparoscopic cholecystectomy and lavage were carried out. The patient had a stable recovery and was discharged 72 h after surgery, tolerating oral intake.

#### CONCLUSION

Gallbladder plication should be suspected if signs and symptoms consistent with acute cholecystitis occur after ESG.

**Key Words:** Gastroplasty; Bariatric surgery; Complication; Endoscopy; Case report

©The Author(s) 2023. Published by Baishideng Publishing Group Inc. All rights reserved.

**Core Tip:** Only two cases have been reported worldwide of gallbladder plication as a major complication of endoscopic sleeve gastrectomy. We present the case of a 34-year-old patient who experienced right hypochondrium pain after endoscopic sleeve gastrectomy with a positive Murphy's sign. Laboratory and imaging studies revealed acute cholecystitis findings and a possible gallbladder plication. Diagnostic laparoscopy confirmed plication of the Hartmann's pouch wall to the stomach. A cholecystectomy was performed with a favorable outcome.

**Citation:** Quiroz Guadarrama CD, Saenz Romero LA, Saucedo Moreno EM, Rojano Rodríguez ME. Gallbladder plication as a rare complication of endoscopic sleeve gastrectomy: A case report. *World J Gastrointest Endosc* 2023; 15(10): 629-633

**URL:** <https://www.wjgnet.com/1948-5190/full/v15/i10/629.htm>

**DOI:** <https://dx.doi.org/10.4253/wjge.v15.i10.629>

## INTRODUCTION

Endoscopic sleeve gastrectomy (ESG) is performed using a suturing device placed at the tip of the endoscope, allowing for full-thickness suturing of the anterior, greater curvature, and posterior walls of the stomach[1-3]. While ESG is generally considered a safe procedure, some minor adverse effects have been observed, such as nausea, vomiting, and mild-to-moderate abdominal pain[4,5]. Only two cases have been reported worldwide of gallbladder plication as a major complication of ESG[6,7]. Due to its extreme rarity, there is no appropriate diagnostic and therapeutic protocol. Therefore, the relevance of this case report lies in identifying relevant clinical data in its presentation to develop a diagnostic strategy and potential treatments.

## CASE PRESENTATION

### Chief complaints

A 34-year-old female patient with a diagnosis of class I obesity (body mass index 30 kg/m<sup>2</sup>) was admitted for scheduled ESG as primary treatment for obesity. ESG was performed under balanced general anesthesia, with the patient in the left lateral decubitus position. A suturing device (Apollo EndoSurgery, Austin, TX, United States) was used attached to a dual-channel therapeutic endoscope (Olympus 190; Olympus, Tokyo, Japan). The gastric cavity was insufflated with carbon dioxide, and continuous "U" sutures were placed from the gastric body-antrum junction to the fundus. Four sutures were used, each consisting of eight stitches, creating the anterior, greater curvature, and posterior walls of the stomach. Immediately after the procedure, the patient experienced two episodes of hematemesis and drowsiness.

### History of present illness

The patient had a surgical history of two previous cesarean sections and a hysterectomy more than 5 years ago. She also had trauma to both pelvic limbs due to an accident, which required multiple reconstructive surgeries on her left foot. There had no history of bariatric surgery or previous placement of an intragastric balloon.

### History of past illness

The patient denied any personal history of illness.

### Personal and family history

The patient denied any family history of illness.

### Physical examination

Immediately after the endoscopic procedure, the abdominal examination revealed a depressible abdomen without signs of peritoneal irritation, with present bowel sounds. Six hours after the procedure, the patient experienced epigastric pain and right hypochondrium pain with an intensity of 4/10 on the visual analog scale (VAS). She was able to tolerate a liquid diet, and her vital signs were stable with a blood pressure of 120/80 mmHg, heart rate of 89 beats per minute, and respiratory rate of 18 breaths per minute. However, 12 h after the procedure, the pain increased to an intensity of 8/10 on the VAS. During the physical examination, the abdomen was soft, and there was deep tenderness on palpation in the epigastrium and right hypochondrium, with a positive Murphy's sign.

### Laboratory examinations

A complete blood count was requested, which showed white blood cell (WBC) count of  $17.8 \times 10^3/\mu\text{L}$  (normal range:  $4.5\text{--}10.5 \times 10^3/\mu\text{L}$ ), with 91.9% (normal range: 40.0%–63.6%) segmented neutrophils.

### Imaging examinations

An abdominal computed tomography scan was performed, revealing the presence of free fluid in the pelvic cavity at the

level of the posterior sac and perihepatic recesses on the right anterior segments. Postsurgical changes in the stomach were also observed, and an image suggestive of a possible suture in the gallbladder wall was noted (Figure 1).

## FINAL DIAGNOSIS

Gallbladder plication following ESG.

## TREATMENT

After evaluating the results, a diagnostic laparoscopy with intraoperative panendoscopy was performed. During the procedure, omental adhesions were identified in the gallbladder, a limited amount of free bile fluid was present, and a suture was found folding the gastric wall with the Hartmann's pouch of the gallbladder (Figure 2). Abdominal cavity lavage was performed with 2 L of 0.9% saline solution, followed by a routine cholecystectomy with a critical view of safety according to Strasberg's criteria without removing the suture. Intraoperative endoscopy was performed to confirm the absence of leaks into the abdominal cavity. Finally, a closed drainage was placed, and the surgical procedure was concluded.

## OUTCOME AND FOLLOW-UP

Prophylactic intravenous ceftriaxone (1 g) was administered. During the first 12 postoperative hours, nonsteroidal anti-inflammatory drugs (intravenous parecoxib 40 mg every 12 h) and intravenous paracetamol (1 g every 8 h) were administered, and the patient continued fasting. At 24 h after surgery, the patient had stable vital signs, abdominal pain with an intensity of 3/10 on the VAS, and no nausea or vomiting with present peristalsis. The drainage output was less than 5 mL of serohematic fluid. Clear liquids were initiated orally 24 h after the surgical procedure, and a follow-up complete blood count was requested, which showed a decrease in WBC count to  $13.0 \times 10^3/\mu\text{L}$  (normal range:  $4.5\text{--}10.5 \times 10^3/\mu\text{L}$ ). At 72 postoperative hours, the patient advanced to a soft diet with good tolerance, the drainage was removed, and she was discharged to home. During the follow-up visit at 7 d, the patient's recovery was satisfactory, without pain, tolerating a regular diet, and continuing with post-ESG nutritional management. At 30 d after surgery, the patient had a weight loss of 12 kg without complications.

## DISCUSSION

Obese patients with a high surgical risk or contraindication for abdominal surgery can benefit from minimally invasive endoscopic procedures[1-3,8]. The potential side effects during or after percutaneous endoscopic gastrostomy can be classified as minor or major. According to Alqahtani *et al*[4], minor symptoms affect 92.2% of patients and may include nausea, vomiting, and mild abdominal pain. Hedjoudje *et al*[9] conducted a meta-analysis of eight articles and concluded that major adverse events accounted for 2.2% of cases and were primarily related to transmural punctures that can occur during endoscopic suturing. These complications included unresponsive pain or nausea (1.08%), upper gastrointestinal bleeding (0.56%), leakage or perigastric collections (0.48%), pulmonary embolism (0.06%), and pneumoperitoneum (0.06%).

In the published medical literature, there are two cases of biliary tract plication following an ESG[6,7]. In our case, we were able to detect atypical symptoms in the patient's progression by considering the clinical suspicion and previous knowledge of this complication. Patients who experience epigastric pain radiating to the right hypochondrium and a positive Murphy's sign after an ESG should be considered as alarm signs.

After a detailed review of this case, several factors that could have contributed to this adverse event were identified. The patient's position during the procedure was left lateral decubitus, which could have caused the gallbladder to come into contact with the gastric antrum. It is suspected that the suture was initiated closer to the antrum than the gastric body, resulting in the plication of the gallbladder.

It is important to note that there is currently no standardized diagnostic protocol to detect complications following an ESG. However, in cases like the one described in this report where atypical symptoms and elevated leukocyte levels are present, a suggestive computed tomography scan showing biliary tract suture and a high clinical suspicion may be sufficient for a timely diagnosis.

Similarly, there is no standardized therapeutic approach defined for this complication. A surgical approach was chosen for our case upon consideration of the findings from computed tomography (which although inconclusive suggested the presence of free fluid in the abdominal cavity) as well as the possibility of suture in the biliary tract and the patient's elevated levels of leukocytes. Ultimately, this decision was based on the recommendations of the diagnostic laparoscopy guideline, which indicates its primary application following an initial diagnostic evaluation in patients with unexplained acute abdominal pain (of less than 7 d) or as an alternative to observation in cases of nonspecific abdominal pain[10].



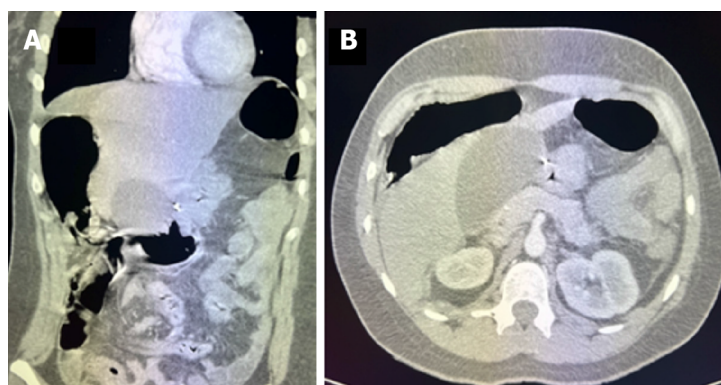

DOI: 10.4253/wjge.v15.i10.629 Copyright ©The Author(s) 2023.

**Figure 1** Computed tomography revealed a possible suture in the wall of the gallbladder fundus. A: Sagittal view; B: Axial view.



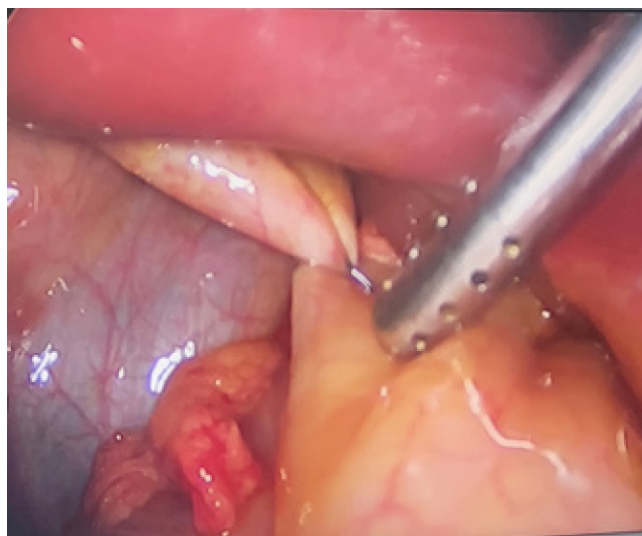

DOI: 10.4253/wjge.v15.i10.629 Copyright ©The Author(s) 2023.

**Figure 2** Suture folding the gastric wall with the Hartmann's pouch of the gallbladder in laparoscopic cholecystectomy.

It is important to note that this intervention has been shown to be safe in appropriately selected patients[10]. In this context, we believe that the best treatment option is to perform a diagnostic laparoscopy, which provides diagnostic accuracy and consequently results in earlier diagnoses, shorter hospital stays, and a reduction in morbidity.

## CONCLUSION

In summary, although there are no standardized diagnostic protocols or treatments for biliary tract plication following ESG, we recommend a multidisciplinary approach to diagnosis. Its presence should be suspected based on signs and symptoms consistent with acute cholecystitis, suggestive findings on computed tomography indicating plication or inflammation of the gallbladder, and laboratory results showing leukocytosis. Based on our experience, we recommend that the appropriate treatment includes a diagnostic laparoscopy followed by conventional cholecystectomy.

## FOOTNOTES

**Author contributions:** Quiroz Guadarrama CD and Rojano Rodríguez ME conceived and designed the case report and performed the endoscopic and surgical procedures; Saenz-Romero LS collected all the data and recorded the imaging results related to the case; Saucedo Moreno EM performed analysis and interpretation of the data, drafted the report and reviewed the important concepts presented therein; All authors have read and approved the final manuscript.

**Informed consent statement:** We obtained the patient's written informed consent to disclose this case. In the form, the patient has given her consent for her images and other clinical information to be reported in the journal. The patient understands that her name will not be

published and due efforts will be made to conceal her identity.

**Conflict-of-interest statement:** All the authors declare having no conflicts of interest.

**CARE Checklist (2016) statement:** The authors have read the CARE Checklist (2016), and the manuscript was prepared and revised according to the CARE Checklist (2016).

**Open-Access:** This article is an open-access article that was selected by an in-house editor and fully peer-reviewed by external reviewers. It is distributed in accordance with the Creative Commons Attribution NonCommercial (CC BY-NC 4.0) license, which permits others to distribute, remix, adapt, build upon this work non-commercially, and license their derivative works on different terms, provided the original work is properly cited and the use is non-commercial. See: <https://creativecommons.org/licenses/by-nc/4.0/>

**Country/Territory of origin:** Mexico

**ORCID number:** Cesar D Quiroz Guadarrama 0009-0000-4036-5141; Luis Andres Saenz Romero 0009-0002-8444-2086; Eric Misael Saucedo Moreno 0000-0002-1427-098X; Martín E Rojano Rodríguez 0000-0002-2218-3907.

**S-Editor:** Liu JH

**L-Editor:** A

**P-Editor:** Liu JH

## REFERENCES

- 1 Alqahtani AR, Elahmedi M, Aldarwish A, Abdurabu HY, Alqahtani S. Endoscopic gastroplasty vs laparoscopic sleeve gastrectomy: a noninferiority propensity score-matched comparative study. *Gastrointest Endosc* 2022; **96**: 44-50 [PMID: 35248571 DOI: 10.1016/j.gie.2022.02.050]
- 2 Nduma BN, Mofor KA, Tatang JT, Ekhatior C, Ambe S, Fonkem E. Endoscopic Gastric Sleeve: A Review of Literature. *Cureus* 2023; **15**: e36353 [PMID: 37082499 DOI: 10.7759/cureus.36353]
- 3 Singh S, Hourneaux de Moura DT, Khan A, Bilal M, Ryan MB, Thompson CC. Safety and efficacy of endoscopic sleeve gastroplasty worldwide for treatment of obesity: a systematic review and meta-analysis. *Surg Obes Relat Dis* 2020; **16**: 340-351 [PMID: 31932205 DOI: 10.1016/j.soard.2019.11.012]
- 4 Alqahtani A, Al-Darwish A, Mahmoud AE, Alqahtani YA, Elahmedi M. Short-term outcomes of endoscopic sleeve gastroplasty in 1000 consecutive patients. *Gastrointest Endosc* 2019; **89**: 1132-1138 [PMID: 30578757 DOI: 10.1016/j.gie.2018.12.012]
- 5 Matteo MV, Bove V, Pontecorvi V, De Siena M, Ciasca G, Papi M, Giannetti G, Carlino G, Raffaelli M, Costamagna G, Boškoski I. Outcomes of Endoscopic Sleeve Gastroplasty in the Elder Population. *Obes Surg* 2022; **32**: 3390-3397 [PMID: 35918595 DOI: 10.1007/s11695-022-06232-4]
- 6 Lopez-Nava G, Asokkumar R, Ielpo B, Bautista I, Vicente E. Biliary peritonitis after endoscopic sutured gastroplasty for morbid obesity (with video). *Gastrointest Endosc* 2019; **90**: 686-688 [PMID: 31375266 DOI: 10.1016/j.gie.2019.06.002]
- 7 de Siqueira Neto J, de Moura DTH, Ribeiro IB, Barrichello SA, Harthorn KE, Thompson CC. Gallbladder perforation due to endoscopic sleeve gastroplasty: A case report and review of literature. *World J Gastrointest Endosc* 2020; **12**: 111-118 [PMID: 32218890 DOI: 10.4253/wjge.v12.i3.111]
- 8 Lopez-Nava G, Asokkumar R, Bautista-Castaño I, Laster J, Negi A, Fook-Chong S, Nebreda Duran J, Espinett Coll E, Gebelli JP, Garcia Ruiz de Gordejuela A. Endoscopic sleeve gastroplasty, laparoscopic sleeve gastrectomy, and laparoscopic greater curve plication: do they differ at 2 years? *Endoscopy* 2021; **53**: 235-243 [PMID: 32698234 DOI: 10.1055/a-1224-7231]
- 9 Hedjoudje A, Abu Dayyeh BK, Cheskin LJ, Adam A, Neto MG, Badurdeen D, Morales JG, Sartoretto A, Nava GL, Vargas E, Sui Z, Fayad L, Farha J, Khashab MA, Kalloo AN, Alqahtani AR, Thompson CC, Kumbhari V. Efficacy and Safety of Endoscopic Sleeve Gastroplasty: A Systematic Review and Meta-Analysis. *Clin Gastroenterol Hepatol* 2020; **18**: 1043-1053.e4 [PMID: 31442601 DOI: 10.1016/j.cgh.2019.08.022]
- 10 Hori Y; SAGES Guidelines Committee. Diagnostic laparoscopy guidelines: This guideline was prepared by the SAGES Guidelines Committee and reviewed and approved by the Board of Governors of the Society of American Gastrointestinal and Endoscopic Surgeons (SAGES), November 2007. *Surg Endosc* 2008; **22**: 1353-1383 [PMID: 18389320 DOI: 10.1007/s00464-008-9759-5]





Published by **Baishideng Publishing Group Inc**  
7041 Koll Center Parkway, Suite 160, Pleasanton, CA 94566, USA

**Telephone:** +1-925-3991568

**E-mail:** [bpgoffice@wjgnet.com](mailto:bpgoffice@wjgnet.com)

**Help Desk:** <https://www.f6publishing.com/helpdesk>

<https://www.wjgnet.com>

