

World Journal of *Hepatology*

World J Hepatol 2019 June 27; 11(6): 489-561



**REVIEW**

- 489** Dietary approach and gut microbiota modulation for chronic hepatic encephalopathy in cirrhosis
Campion D, Giovo I, Ponzo P, Saracco GM, Balzola F, Alessandria C
- 513** Outcomes of staged hepatectomies for liver malignancy
Albati NA, Korairi AA, Al Hasan I, Almodhaiberi HK, Algarni AA

ORIGINAL ARTICLE**Basic Study**

- 522** Proton pump inhibitors increase the severity of hepatic encephalopathy in cirrhotic patients
Fasullo M, Rau P, Liu DQ, Holzwanger E, Mathew JP, Guilarte-Walker Y, Szabo G

Retrospective Cohort Study

- 531** Efficacy of long-term rifaximin treatment for hepatic encephalopathy in the Japanese
Nishida S, Hamada K, Nishino N, Fukushima D, Koyanagi R, Horikawa Y, Shiwa Y, Saitoh S

Retrospective Study

- 542** Validation of modified albumin-bilirubin-TNM score as a prognostic model to evaluate patients with hepatocellular carcinoma
Elshaarawy O, Alkhatib A, Elhelbawy M, Goma A, Allam N, Alsebaey A, Rewisha E, Waked I
- 553** Risk factors for ribavirin treatment failure in Asian organ transplant recipients with chronic hepatitis E infection
Low EXS, Tripon E, Lim K, Tan PS, Low HC, Dan YY, Lee YM, Muthiah M, Loo WM, Koh CJ, Phyo WW, Pang J, Lim SG, Lee GH

ABOUT COVER

Associate Editor of *World Journal of Hepatology*, Calvin Pan, FACC, MD, Professor, New York University School of Medicine, Los Angeles, NY 10016, United States

AIMS AND SCOPE

The primary aim of *World Journal of Hepatology* (WJH, *World J Hepatol*) is to provide scholars and readers from various fields of hepatology with a platform to publish high-quality basic and clinical research articles and communicate their research findings online.

WJH mainly publishes articles reporting research results and findings obtained in the field of hepatology and covering a wide range of topics including chronic cholestatic liver diseases, cirrhosis and its complications, clinical alcoholic liver disease, drug induced liver disease autoimmune, fatty liver disease, genetic and pediatric liver diseases, hepatocellular carcinoma, hepatic stellate cells and fibrosis, liver immunology, liver regeneration, hepatic surgery, liver transplantation, biliary tract pathophysiology, non-invasive markers of liver fibrosis, viral hepatitis.

INDEXING/ABSTRACTING

The WJH is now abstracted and indexed in PubMed, PubMed Central, Emerging Sources Citation Index (Web of Science), Scopus, China National Knowledge Infrastructure (CNKI), China Science and Technology Journal Database (CSTJ), and Superstar Journals Database.

RESPONSIBLE EDITORS FOR THIS ISSUE

Responsible Electronic Editor: *Yan-Liang Zhang*

Proofing Production Department Director: *Yun-Xiaojuan Wu*

Responsible Editorial Office Director: *Ya-Juan Ma*

NAME OF JOURNAL

World Journal of Hepatology

ISSN

ISSN 1948-5182 (online)

LAUNCH DATE

October 31, 2009

FREQUENCY

Monthly

EDITORS-IN-CHIEF

Ke-Qin Hu, Koo Jeong Kang, Nikolaos Pyrsopoulos

EDITORIAL BOARD MEMBERS

<https://www.wjgnet.com/1948-5182/editorialboard.htm>

PUBLICATION DATE

June 27, 2019

COPYRIGHT

© 2020 Baishideng Publishing Group Inc

INSTRUCTIONS TO AUTHORS

<https://www.wjgnet.com/bpg/gerinfo/204>

GUIDELINES FOR ETHICS DOCUMENTS

<https://www.wjgnet.com/bpg/GerInfo/287>

GUIDELINES FOR NON-NATIVE SPEAKERS OF ENGLISH

<https://www.wjgnet.com/bpg/gerinfo/240>

PUBLICATION ETHICS

<https://www.wjgnet.com/bpg/GerInfo/288>

PUBLICATION MISCONDUCT

<https://www.wjgnet.com/bpg/gerinfo/208>

ARTICLE PROCESSING CHARGE

<https://www.wjgnet.com/bpg/gerinfo/242>

STEPS FOR SUBMITTING MANUSCRIPTS

<https://www.wjgnet.com/bpg/GerInfo/239>

ONLINE SUBMISSION

<https://www.f6publishing.com>



Retrospective Cohort Study

Efficacy of long-term rifaximin treatment for hepatic encephalopathy in the Japanese

Shinya Nishida, Koichi Hamada, Noriyuki Nishino, Daizo Fukushima, Ryota Koyanagi, Yoshinori Horikawa, Yoshiki Shiwa, Satoshi Saitoh

ORCID number: Shinya Nishida (0000-0001-6651-2066); Koichi Hamada (0000-0002-4669-5501); Noriyuki Nishino (0000-0001-6934-8580); Daizo Fukushima (0000-0001-7056-4686); Ryota Koyanagi (0000-0002-9880-1716); Yoshinori Horikawa (0000-0002-6361-4654); Yoshiki Shiwa (0000-0003-0819-0163); Satoshi Saitoh (0000-0003-0897-9439).

Author contributions: Nishida S, Hamada K and Saitoh S designed the research; Nishida S, Hamada K, Fukushima D, Koyanagi R, Horikawa Y and Shiwa Y performed the research and collected the data; Nishida S, Hamada K and Saitoh S analyzed the data; Nishida S wrote the paper; Hamada K, Nishino N and Saitoh S revised the manuscript for important intellectual content.

Institutional review board

statement: This study was approved by the Ethics Committee of the Southern-Tohoku General Hospital.

Informed consent statement: This study was retrospective in nature, thus this study received ethical approval for the use of an opt-out methodology.

Conflict-of-interest statement: The authors declare that they have no conflicts of interest.

STROBE statement: The authors have read the STROBE statement, and the manuscript was prepared according to the STROBE

Shinya Nishida, Department of Gastroenterology, Shin-Yurigaoka General Hospital, Kawasaki 215-0026, Japan

Koichi Hamada, Noriyuki Nishino, Daizo Fukushima, Ryota Koyanagi, Yoshinori Horikawa, Yoshiki Shiwa, Satoshi Saitoh, Department of Gastroenterology, Southern-Tohoku General Hospital, Koriyama 963-8563, Japan

Koichi Hamada, Ryota Koyanagi, Department of Minimally Invasive Surgical and Medical Oncology, Fukushima Medical University, Fukushima 960-1295, Japan

Satoshi Saitoh, Department of Hepatology, Toranomon Hospital, Tokyo 105-8470, Japan

Corresponding author: Koichi Hamada, MD, Doctor, Department of Gastroenterology, Southern-Tohoku General Hospital, 7-115 Yatsuyamada, Koriyama 963-8563, Japan.

koichi.hamada@mt.strins.or.jp

Telephone: +81-24-9345322

Fax: +81-24-9345328

Abstract

BACKGROUND

Hepatic encephalopathy (HE) is a complication of liver cirrhosis and can result in neuropsychological and neuromuscular dysfunctions in patients. Rifaximin, an antibiotic, has been reported to decrease the occurrence of overt HE and also improve cognitive function in studies from Europe and the United States of America. There is not enough evidence of the relationship between the long-term use of rifaximin and its clinical effects in the Japanese.

AIM

To determine the clinical effects of long-term rifaximin therapy in decompensated liver cirrhosis patients, with overt HE or hyperammonemia.

METHODS

In this single-center retrospective observational cohort study, we reviewed the data of 38 patients who had taken rifaximin at the dose of 1200 mg/d for more than 24 wk. The primary outcome measured was the efficacy of long-term rifaximin use, and secondary outcome measured was the safety of its long-term use as determined by its influence on portosystemic shunts as well as *Escherichia coli*-related infections. Moreover, we compared the prognosis between the rifaximin group and control cases, matched for hepatic elasticity assessed by magnetic resonance elastography, age, and Child-Pugh classification.

statement checklist of items.

Open-Access: This article is an open-access article which was selected by an in-house editor and fully peer-reviewed by external reviewers. It is distributed in accordance with the Creative Commons Attribution Non Commercial (CC BY-NC 4.0) license, which permits others to distribute, remix, adapt, build upon this work non-commercially, and license their derivative works on different terms, provided the original work is properly cited and the use is non-commercial. See: <http://creativecommons.org/licenses/by-nc/4.0/>

Manuscript source: Unsolicited manuscript

Received: May 8, 2019

Peer-review started: May 10, 2019

First decision: June 3, 2019

Revised: June 9, 2019

Accepted: June 17, 2019

Article in press: June 17, 2019

Published online: June 27, 2019

P-Reviewer: Tarantino G, Tzamaloukas AH

S-Editor: Cui LJ

L-Editor: A

E-Editor: Zhang YL



RESULTS

Of the 38 patients included in the study, 12 (31.6%) had overt HE, 27 (71.1%) had complications of esophageal varices, and 9 (23.7%) had hepatocellular carcinoma (HCC). The control group was matched for age, Child-Pugh classification, liver stiffness, and presence of HCC. The median of serum ammonia level before treatment was 104 µg/dL (59-297), and 2 wk after treatment, it significantly decreased to 85 µg/dL (34-153) ($P = 0.002$). A significantly low value of 80.5 µg/dL (44-150) was maintained 24 wk after treatment. The long-term use of rifaximin did not cause a decline in liver function. Diarrhea occurred in 2 patients, who improved with the administration of probiotics, and there were no cases of aborted rifaximin therapy owing to adverse events. In patients with Child C, the survival was short, but there was no significant difference compared with that of the control group.

CONCLUSION

Rifaximin therapy improves overt HE. The long-term use of rifaximin in the Japanese is effective and safe.

Key words: Hepatic encephalopathy; Rifaximin; Hepatic cirrhosis; Spontaneous portosystemic shunt; Magnetic resonance elastography; Child-Pugh classification

©The Author(s) 2019. Published by Baishideng Publishing Group Inc. All rights reserved.

Core tip: This study evaluated the efficacy and safety of long-term rifaximin therapy for hepatic encephalopathy in the Japanese population. Serum ammonia level was maintained at a significantly low median value of 80.5 µg/dL (range, 44-150 µg/dL) at 24 wk after treatment, and the long-term use of rifaximin did not worsen liver function.

Citation: Nishida S, Hamada K, Nishino N, Fukushima D, Koyanagi R, Horikawa Y, Shiwa Y, Saitoh S. Efficacy of long-term rifaximin treatment for hepatic encephalopathy in the Japanese. *World J Hepatol* 2019; 11(6): 531-541

URL: <https://www.wjnet.com/1948-5182/full/v11/i6/531.htm>

DOI: <https://dx.doi.org/10.4254/wjh.v11.i6.531>

INTRODUCTION

Hepatic encephalopathy (HE) is a complication seen in liver cirrhosis patients, which causes neuropsychological and neuromuscular dysfunction in varying degrees^[1].

HE is classified into two types: minimal HE that presents as a slight abnormality and cannot be proved except by a neuromuscular examination, and overt HE that causes obvious disorders of consciousness and motor activity^[1,2].

It has been reported that once overt HE occurs, the prognosis is so poor that the mortality rate within 1 year is 64% and that within 5 years is 85%. Overt HE as well as minimal HE, which are present in 80% of liver cirrhosis patients, can impair the prognosis and increase the risk of hospitalization^[3].

Conventionally in Japan, the first-choice treatment for HE is synthesized disaccharides or branched-chain amino acids, and poorly absorbed antibiotics have not been approved by the health insurance. Rifaximin has been available for treatment since November 2016. Rifaximin is an oral antibiotic which decreases the ammonia-producing enteric bacteria^[4,5].

Studies in Europe and the United States of America have reported on the clinical effects of rifaximin. It prevents the occurrence and recurrence of overt HE and decreases the rate of hospitalization because of HE as a long-term effect^[6,7]. Also, a study on minimal HE reported that the use of rifaximin 550 mg for 8 wk improved cognitive function test performance as well as white matter integrity, as found on functional magnetic resonance imaging^[8]. A meta-analysis that compared rifaximin with synthesized disaccharides reported that both were effective to the same extent in improving HE^[9]. A randomized, double-blind controlled trial that compared the results of treatment with rifaximin plus lactulose therapy with lactulose therapy alone showed that significantly more cases experienced a complete recovery from HE in the rifaximin plus lactulose group than that in the lactulose only group. Moreover,

rifaximin plus lactulose decreased the mortality rate and death from sepsis, and shortened hospitalization^[10]. Various factors influence the development of HE^[11], and spontaneous portosystemic shunts are also related to its occurrence. Moreover, it has been noted that larger the size of the shunt, the higher the possibility for HE to recur^[12].

The efficacy of rifaximin therapy for 10 wk has been proved in the Japanese population^[13]. However, there are no reports on the relationship between the long-term use of rifaximin and its clinical effects and the size of the shunts. In this retrospective cohort study, we clarified the efficacy and safety of long-term use of rifaximin, and investigated the influence of shunts, *Escherichia coli* (*E. coli*)-related infection, and the prognosis in the rifaximin group compared with that in the control group comprising cases of liver cirrhosis matched for magnetic resonance elastography (MRE), age, Child-Pugh classification, and the presence of hepatocellular carcinoma (HCC). We evaluated the risk factors due to which the serum ammonia levels remained above 80 µg/dL at 24 wk after initiating rifaximin treatment.

MATERIALS AND METHODS

Patients

This was a single-center retrospective observational cohort study. The subjects were 38 consecutive patients with liver cirrhosis who were administered rifaximin continuously for more than 24 wk at our institute between April 2017 and July 2018. The primary outcome evaluated was the efficacy of long-term rifaximin use, and the secondary outcomes were the influences of spontaneous portosystemic shunts and *E. coli*-related infection. It was reported that liver stiffness measured by MRE was related to the recurrence of HCC, liver decompensation, and overall survival, and we compared the clinical prognosis between the rifaximin and control groups, pair-matched from 451 patients with chronic hepatic disease who were not given rifaximin, and measured the MRE from September 2016 to April 2018 using the covariates for liver stiffness based on MRE, age, Child-Pugh classification, and the presence of HCC.

The mortality rate as well as the incidence of complications of liver cirrhosis is influenced by whether the maximum size of the portosystemic shunt is over 8 mm or under 8 mm^[14].

Moreover, the smallest size of a symptomatic portosystemic shunt reported in the literature is 8 mm^[15]. Based on these reports, we classified the portosystemic shunts over 8 mm into the large group, and those under 8 mm into the small group. There was no set standard for initiating treatment with rifaximin.

This study was approved by the Ethics Committee of the Southern-Tohoku General Hospital and was conducted according to the guidelines of the 1975 Declaration of Helsinki, as revised in 2008. Informed consent was obtained from all patients for being included in the study.

Assessment of MRE

3.0-T imagers (GE Healthcare, Milwaukee, WI) were used for all MRE examinations, and the condition was set as the report^[16-18]. We fused the T2 image and the elastogram and measured the stiffness in 3 regions where the wave image was good and the region of interest (ROI) was set as broad as possible avoiding the liver surface, vessels, tumor, cross-hatching, hot spots, and dark spots.

MRE was measured at the beginning of the rifaximin treatment.

Assessment of portosystemic shunts

Contrast-enhanced CT images taken during the follow-up of HCC were assessed. The instrument used was the 64-detector MDCT Light Speed VCT (GE Healthcare, UK Ltd.) and the medium was Iomeprol 350 1.8 mL/kg (630 mg I/kg); the time taken for injecting the medium was 30 s, and the range was from the supradiaphragmatic to the subpubic region with 0.5-mm slices in the portal phase. The measurement was assessed with 5-mm slices in the axial dimension, and coronal reconstructed images in 40-mm partial maximum intensity projection (MIP). When a case had a plural system of shunts, the maximum diameter of the largest shunt was measured.

Statistical analysis

Fisher's exact test or the Kruskal-Wallis exact test was used to compare categorical variables, and the Mann-Whitney *U*-test was used to compare median values of continuous variables. Wilcoxon signed-rank test was used to compare paired continuous variables. To evaluate the overall survival in the rifaximin group, the control group was chosen using MRE as the measure of comparison. As the outcome

parameters may be influenced by patient selection in the rifaximin group and/or the control group, we performed propensity score matching. A multivariable logistic regression model was used to develop the propensity score, which included the following parameters: MRE, age, Child-Pugh classification, and the presence of HCC. Death was calculated using the Kaplan-Meier method and compared using the log-rank test. Survival duration was measured from the time of index date until either death or the date of the last follow-up visit for patients who remained alive. Statistical comparisons were performed using the IBM SPSS software program (IBM Corp., Armonk, NY, United States) and *P*-values of < 0.05 by a two-tailed test were considered statistically significant.

RESULTS

Patient characteristics

The background of the patients is summarized in [Table 1](#). Rifaximin treatment was given to 38 patients with decompensated liver cirrhosis. Of these, 12 patients (31.6%) had a history of overt HE, 27 patients (71.1%) had complications associated with esophageal varices, and 9 patients (23.7%) had HCC. In 27 cases (71.1%), rifaximin was added to lactulose, and in 24 cases, branched-chain amino acid supplementation was used in combination. We compared the control group matched for age, Child-Pugh classification, liver stiffness measured by MRE, and the presence of HCC with the rifaximin group.

Outcomes

Serum ammonia levels were significantly decreased 2 wk after the beginning of rifaximin compared to the pretreatment levels ($P = 0.002$), and it remained significantly lower for up to 60 wk. Decrease was noted at all the points after the start of the treatment when compared with the ones before it.

There were 3 recurrence cases of overt encephalopathy: 2 occurred during drainage of the hepatic hydrothorax and 1 followed the self-interruption of rifaximin therapy.

There were no cases of spontaneous bacterial peritonitis (SBP) during the process ([Figure 1](#)).

Safety of long-term use of rifaximin

There were no significant differences in the blood albumin level, total bilirubin, prothrombin time, and platelet count 24 wk after the treatment. Rifaximin did not worsen the functionality of the liver. Adverse events included 2 cases of diarrhea (5.3%), which improved following the intake of probiotics. There were no cases of treatment interruption due to adverse events.

Portosystemic shunts

There were 2 cases without any shunts (5.3%), 8 cases with one systemic shunt (21.1%), 15 cases (39.5%) with two, 12 cases (31.6%) with three, and 1 case (2.6%) with four systemic shunts.

Effect of rifaximin based on shunt diameter

There were 17 (44.7%) cases with shunts over 8 mm who had a median serum ammonia value of 112 (93-297) $\mu\text{g/dL}$ before rifaximin treatment, which decreased to 86 (54-150) $\mu\text{g/dL}$ after 24 wk, with a significant difference ($P = 0.002$). On the other hand, there were 19 cases (50%) with shunts below 8 mm whose median serum ammonia value was 99 (59-184) $\mu\text{g/dL}$ before the treatment and 67 (44-148) $\mu\text{g/dL}$ after the treatment, with a significant difference ($P = 0.037$).

Effect of rifaximin based on number of systemic shunts

There were 28 cases (73.7%) with multiple shunts with a median serum ammonia value of 104 (69-297) $\mu\text{g/dL}$ before treatment, which decreased to 80.5 (44-150) $\mu\text{g/dL}$ after 24 wk, with a significant difference ($P < 0.001$).

There were 10 cases (26.3%) with no or only one shunt with a median serum ammonia value of 111.5 (59-184) $\mu\text{g/dL}$ before treatment, which decreased to 81 (45-148) $\mu\text{g/dL}$ after 24 wk ($P = 0.375$).

Risk factors for insufficient improvement of serum ammonia levels after rifaximin treatment

Univariate analyses revealed that the insufficient improvement of serum ammonia level (below 80 $\mu\text{g/dL}$ at 24 wk) was associated with two variables: maximum shunt diameter and the albumin-bilirubin (ALBI) score. These factors were evaluated in the multivariate analyses, which revealed that the insufficient improvement in the serum

Table 1 Patient baseline characteristics

	Rifaximin (n = 38)	Control (n = 38)	P value
Age (yr)	69 (40-85)	69.5 (42-90)	0.934
Sex (female/male)	17 (44.7%)/21 (55.3%)	11 (28.9%)/27 (71.1%)	0.234
BMI (kg/m ²)	24.78(18.67-35.88)	23.1 (15.5-30.1)	0.035
Etiology (HBV/HCV/Alcohol/NASH)	7 (18.4%)/5 (13.2%)/13 (34.2%)/5 (13.2%)	4 (10.5%)/14 (36.8%)/9 (23.7%)/3 (7.9%)	0.107
Child-Pugh A/B/C	15 (39.5%)/15 (39.5%)/8 (21.1%)	20 (52.6%)/ 17 (44.7%)/1 (2.6%)	0.051
ALBI Grade	1(2.6%) / 27 (71.1%) / 10 (26.3%)	22 (57.9%)/15 (39.5%)/1(2.6%)	< 0.001
MELD Score ¹	6 (2-17)	9 (0-22)	0.205
ALT (IU/L) ¹	24.5 (8.0-105.0)	31.5 (8.0-1490)	0.109
AST (IU/L) ¹	39.5 (20.0-136.0)	45 (15-1041)	0.426
GGTP (IU/L) ¹	35.5 (11.0-558.0)	64 (14-506)	0.055
Serum ammonia	104 (59-297)	52 (23-89)	< 0.001
Albumin (g/dL) ¹	3.0 (2.1-4.4)	4.05 (2.4-5.0)	< 0.001
Total bilirubin (mg/dL) ¹	1.65 (0.4-4.7)	1.0 (0.4-8.6)	0.002
Platelet count (×10 ³ /μL) ¹	8.7 (4.8-27.9)	12.3 (2.3-30.2)	0.023
Prothrombin activity (%)	60 (38-133)	69 (14-108)	0.066
AFP (ng/mL) ¹	4.3 (1.0-3375)	6.25 (1.3-385.5)	0.065
DCP (mAU/mL) ¹	37 (15-3178)	25 (11-11688)	0.383
Fibrosis 4 index ¹	5.61 (1.71-15.1)	4.25 (1.2-33.4)	0.117
MRE (kPa) ¹	5.04 (3.00-11.11)	4.86 (3.36-12.50)	0.748
SWE (kPa) ¹	23.1 (8.3-56)	16.8 (7.0-36.8)	< 0.001
History of overt hepatic encephalopathy	12 (31.6%)	0 (0%)	< 0.001
HCC	9 (23.7%)	12 (31.6%)	0.442
Ascites	11 (29.0%)	10 (26.3%)	0.834
Esophageal varices	27 (71.1%)	23 (60.5%)	0.469
Max diameter of portosystemic shunts (mm)	7.6 (1.7-18.5)	4.2 (1.6-10.9)	< 0.001
Number of portosystemic shunts (0,1/2-)	8 (22.2%)/28 (77.8%)	24 (63.2%)/14 (36.8%)	0.001
Lactulose	29 (76.3%)	6 (15.8%)	< 0.001
BCAA	24 (63.2%)	14 (36.8%)	0.038
Sarcopenia	17 (44.7%)	17 (44.7%)	1
Follow up period (wk) ¹	61 (24-91)	91 (5-120)	< 0.001

¹Values are expressed as median (range). BMI: Body mass index; HBV: Hepatitis B virus; HCV: Hepatitis C virus; NASH: Non-alcoholic steatohepatitis; ALBI score: Albumin bilirubin score; MELD score: Model for End-Stage Liver Disease score; ALT: Alanine aminotransferase; AST: Aspartate aminotransferase; GGTP: Gamma-glutamyl transpeptidase; AFP: Alpha fetoprotein; DCP: Des-gamma carboxyprothrombin; MRE: Magnetic resonance elastography; SWE: Shear wave elastography; HCC: Hepatocellular carcinoma; BCAA: Branched-chain amino acid.

ammonia level was independently associated with the maximum shunt diameter of ≥ 8.0 mm (risk ratio = 5.52, $P = 0.040$) (Table 2).

The cutoff values for predicting the insufficient improvement in ammonia levels after rifaximin treatment were determined by receiver operator characteristics analysis.

Survival

The median follow-up period was 62 wk for the Rifaximin group and 91 wk for the control group.

There were 4 deaths in the observation period: 2 cases of liver failure caused by pleurodesis for pleural effusion and 2 cases of liver failure brought about by worsened cirrhosis. When classifying according to Child-Pugh, the survival time span of Child C was significantly shortened. (Figure 2A)

There were 5 deaths in the control group. Hepatic insufficiency due to worsening of the HCC was the cause of death in 2 patients. Disseminated intravascular coagulation due to thoracic empyema by intestinal bacteria was the cause of death in 1 patient and cardiovascular disease was the cause of death in 2 patients.

Altogether, there were no significant differences when we compared the rifaximin group with the control group ($P = 0.897$) (Figure 2B).

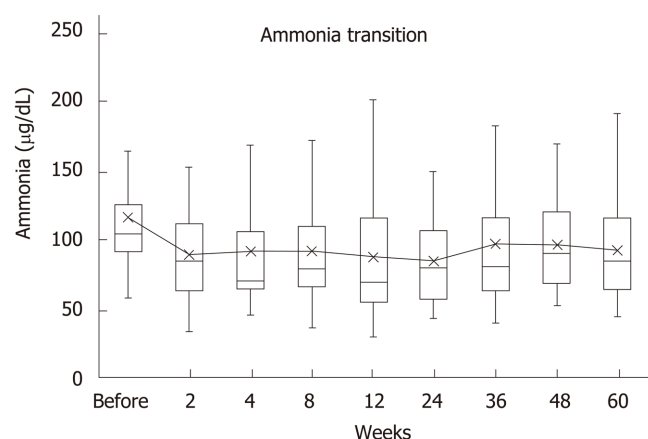

Figure 1 Serum ammonia levels. Before rifaximin treatment, median of blood ammonia level was 104 $\mu\text{g/dL}$ (range, 59-297 $\mu\text{g/dL}$), whereas two weeks after the treatment it decreased to 85 $\mu\text{g/dL}$ (34-153), showing a significant difference ($P = 0.002$). The median values were 71 $\mu\text{g/dL}$ (47-341) after 4 wk, 79.5 $\mu\text{g/dL}$ (37-215) after 8 wk, 70 $\mu\text{g/dL}$ (31-221) after 12 wk, 80.5 $\mu\text{g/dL}$ (44-150) after 24 wk, 81 $\mu\text{g/dL}$ (20-298) after 36 wk, 91 $\mu\text{g/dL}$ (53-169) after 48 wk, and eventually 85 $\mu\text{g/dL}$ (45-192) after 60 wk. Decrease was noted at all the points after the start of the treatment when compared with the ones before it.

DISCUSSION

HE is one of the major complications of liver cirrhosis, and in Japan, rifaximin has been available for treating HE since November 2016. This study assessed the efficacy and safety of long-term rifaximin use in the Japanese population. In addition, we also investigated the differences in the kind of portosystemic shunts and the infections related to *E. coli*. The serum ammonia level significantly decreased 2 wk after initiating treatment compared to the pretreatment level, and the decrease was maintained for as long as 60 wk. Moreover, there was recurrence of overt HE in cases of drainage of hepatic pleural effusion and self-cessation of rifaximin therapy, but not in other cases. This suggests that the long-term use of rifaximin has good efficacy and rifaximin can be used continuously for a long time without discontinuation.

As to adverse events, 2 cases (5.3%) had diarrhea which improved with probiotics, and there were no cases of cessation of rifaximin therapy due to side effects. The efficacy and safety of long-term use of rifaximin has been proved in the West, but there has been no reported evidence in Japan thus far. Therefore, the result of this study, that the long-term use of rifaximin is effective and safe, is important.

HE is said to be precipitated by events such as infections and enteric bleeding. In this study, there was recurrence of overt HE in 3 cases, 2 of which occurred on draining the hepatic pleural effusion; it was considered that the recurrences occurred due to dehydration and poor general health conditions, including infections and intestinal bleeding. West Haven criteria is used to assess HE^[19]. However the West Haven test is not sufficient to identify subclinical encephalopathy and the Trail Making Test was more useful to detect minimal encephalopathy^[20]. In this retrospective study, we could not evaluate the Trail Making Test.

It was reported that the prevalence of large portosystemic shunts was 70% among patients suffering from chronic HE and 14% among the control group. In other words, there is a strong association between HE and the development of portosystemic shunts. One previous study reported that the grade of portosystemic collateral veins was concordant with ammonia levels^[21]. This finding was consistent with our results. There have been no studies to date investigating the relationship between portosystemic shunts and rifaximin therapy. This study revealed that rifaximin could improve the elevated serum ammonia levels and HE of patients who had large portosystemic shunts as well as that of those who had not developed shunts. It is expected that rifaximin can be a useful treatment for HE. In this study, some patients did not show a decrease in their serum ammonia levels to below 80 $\mu\text{g/dL}$ and multivariate analyses revealed that this was independently associated with a maximum shunt diameter of ≥ 8.0 mm. This result suggests that although rifaximin improved overt HE, minimal HE may remain in cases with large shunts and that the grade of portosystemic shunts affected the serum level of ammonia as stated in the previous report^[21]. Interventional radiology or surgical treatment should be considered for those patients who do not show adequate improvement of HE on

Table 2 Risk factors for insufficient improvement of serum ammonia after rifaximin treatment

Category	HR (95%CI)	P value
Univariate analysis		
Age (yr at MRE)		
< 70	1	
≥ 70	2.2 (0.56-8.7)	0.26
Sex		
female	1	
male	0.491 (0.128-1.88)	0.30
BMI (kg/m ²)		
< 28	1	
≥ 28	0.42 (0.094-1.85)	0.25
AST (IU/L)		
< 36	1	
≥ 36	0.372 (0.094-1.47)	0.16
ALT (IU/L)		
< 30	1	
≥ 30	0.43 (0.11-1.7)	0.23
GGTP (IU/L) ^a		
< 42	1	
≥ 42	0.71 (0.18-2.87)	0.64
Albumin (g/dL)		
≥ 3.0	1	
< 3.0	3.3 (0.83-13)	0.091
Total bilirubin (mg/dL)		
< 1.4	1	
≥ 1.4	3.0 (0.76-12)	0.12
Platelet count (×10 ³ /μL)		
≥ 6.8	1	
< 6.8	4.1 (0.67-25)	0.13
Prothrombin activity (%)		
< 58	1	0.13
≥ 58	3.0 (0.72-13)	
AFP (ng/mL)		
< 6.5	1	
≥ 6.5	3.25 (0.55-19)	0.20
DCP (mAU/mL)		
< 18	1	
≥ 18	3.6 (0.57-23)	0.17
Ascites		
Absent	1	0.16
Present	2.5 (0.70-8.8)	
Esophageal varices		
Absent	1	0.42
Present	1.8 (0.43-7.5)	
History of hepatic encephalopathy		
Absent	1	0.11
Present	3.6 (0.77-16)	
HCC ¹		
Absent	1	0.72
Present	0.75 (0.16-3.6)	
Sarcopenia		
Absent	1	0.49
Present	1.64 (0.41-6.6)	

Child-Pugh Score		0.061
< 7	1	
≥ 7	3.9 (0.94-16)	
ALBI Score		
< -1.6	1	
≥ -1.6	5.3 (1.1-25)	0.033
MELD Score		
< 12	1	0.13
≥ 12	3.0 (0.72-13)	
Fibrosis 4 index		
< 8.3	1	
≥ 8.3	0.42 (0.094-1.9)	0.25
MRE (kPa)		
< 5.0	1	0.43
≥ 5.0	1.63 (0.40-8.3)	
SWE (kPa)		
< 17.7	1	
≥ 17.7	3.0 (0.65-14)	0.16
Max diameter of portosystemic shunt		
< 8.0	1	
≥ 8.0	6.8 (1.4-33)	0.017
Number of portosystemic shunt systems		
0,1	1	0.68
2-4	1.36 (0.32-5.9)	
Multivariate analysis		
Max diameter of portosystemic shunt		
< 8.0	1	
≥ 8.0	5.5 (1.1-28)	0.039
ALBI Score		0.16
< -1.6	1	
≥ -1.6	3.3 (0.62-18)	

BMI: Body mass index; ALT: Alanine aminotransferase; AST: Aspartate aminotransferase; GGTP: Gamma-glutamyl transpeptidase; AFP: Alpha fetoprotein; DCP: Des-gamma carboxyprothrombin; HCC: Hepatocellular carcinoma; MELD Score: Model for End-Stage Liver Disease score; ALBI Score: Albumin-bilirubin score; MRE: Magnetic resonance elastography; SWE: Shear wave elastography.

rifaximin therapy.

It has been suggested that in liver cirrhosis patients, the function of the gut microbiome is altered, and advanced liver disease has a significantly decreased the cirrhosis dysbiosis ratio (CDR); altered gut microbiota was observed in patients with severe liver cirrhosis. It was reported that the mortality was highest in these patients^[22].

There were no SBP cases reported in both rifaximin and control groups in this study, but one patient died of thoracic empyema caused by intestinal bacteria.

This suggests that rifaximin suppressed *E. coli*-related infections as previously reported^[23].

Also, no significant difference was recognized between the rifaximin group and the control group in the survival rates. Among the rifaximin group, the survival rate was significantly different based on the Child-Pugh classification, and especially cases of Child-Pugh C group had the shortest survival. We can therefore infer that rifaximin cannot treat liver cirrhosis itself, and that is the limitation of this treatment. Previous report indicated that spleno-renal shunts are burdened by an increased incidence of HCC^[24]. We also need to be aware of the existence of HCC.

One of the limitations of this study was that we did not examine each test to diagnose minimal HE, and the improvement of minimal HE cannot be proved. Also, there was no set standard for initiating rifaximin treatment; it was started based on the judgement of the attending physicians. This was a retrospective study of a few cases in a single institution, and it is necessary to evaluate a larger number of cases in a multiple-center study to assess survival. It is also necessary to consider HCC,

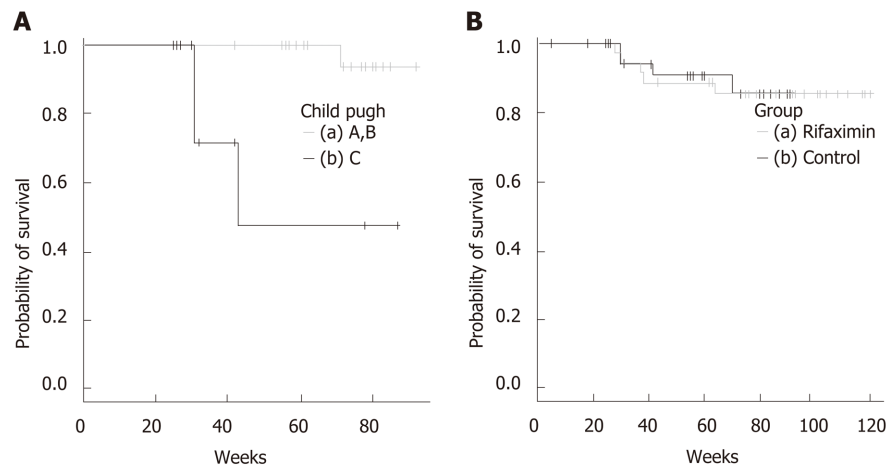

Figure 2 Kaplan-Meier survival curves. A: Results from log-rank test showed significant differences in Child-Pugh A and B vs Child-Pugh C. a: Survival data of patients with Child-Pugh A and B ($n = 30$), b: Survival data of patients with Child-Pugh C ($n = 8$). Median survival time was 43 wk; B: Results from log-rank test showed no significant differences of rifaximin group vs control group. a: Survival data of rifaximin group ($n = 38$), b: Survival data of control group ($n = 34$).

infections, malnutrition, and cardiovascular disease, *etc.* as causes of death in patients with liver cirrhosis.

In conclusion, the long-term use of rifaximin was found to be safe and effective in the Japanese population.

ARTICLE HIGHLIGHTS

Research background

Hepatic encephalopathy (HE) is a complication of liver cirrhosis. Rifaximin, an antibiotic, has been reported to decrease the occurrence of overt HE and improve cognitive function in studies from Europe and the United States of America. There is not enough evidence of the relationship between the long-term use of rifaximin and its clinical effects in the Japanese.

Research objectives

To determine the clinical effects of long-term rifaximin therapy in decompensated liver cirrhosis patients, with overt HE or hyperammonemia. We evaluated the relationship between the long-term use of rifaximin and its clinical effects and the size of the shunts.

Research methods

In this single-center retrospective observational cohort study, we reviewed the data of 38 patients who had taken rifaximin at the dose of 1200 mg/d for more than 24 wk. The primary outcome measured was the efficacy of long-term rifaximin use, and the secondary outcome measured was the safety of its long-term use as determined by its influence on portosystemic shunts.

Research results

Rifaximin did not worsen the functionality of the liver 24 wk after the treatment. Adverse events included 2 cases of diarrhea (5.3%), which improved following the intake of probiotics. There were no cases of treatment interruption due to adverse events. Serum ammonia levels were significantly decreased 2 wk after the beginning of rifaximin compared to the pretreatment levels ($P = 0.002$), and it remained significantly lower for up to 60 wk. Multivariate analyses revealed that the insufficient improvement in the serum ammonia level was independently associated with the maximum shunt diameter of ≥ 8.0 mm (risk ratio = 5.52, $P = 0.040$).

Research conclusions

The long-term use of rifaximin was found to be safe and effective in the Japanese population.

Research perspectives

In this retrospective study, we did not examine each test to diagnose minimal HE, and the improvement of minimal HE cannot be proved. Tests as the Trail Making Test should be evaluated to minimal HE in the future investigation.

REFERENCES

- 1 **Vilstrup H**, Amodio P, Bajaj J, Cordoba J, Ferenci P, Mullen KD, Weissenborn K, Wong P. Hepatic encephalopathy in chronic liver disease: 2014 Practice Guideline by the American Association for the Study of Liver Diseases and the European Association for the Study of the Liver. *Hepatology* 2014; **60**: 715-735 [PMID: [25042402](#) DOI: [10.1002/hep.27210](#)]
- 2 **Hadjihami A**, Arias N, Sheikh M, Jalan R. Hepatic encephalopathy: a critical current review. *Hepatol Int* 2018; **12**: 135-147 [PMID: [28770516](#) DOI: [10.1007/s12072-017-9812-3](#)]
- 3 **Patidar KR**, Thacker LR, Wade JB, Sterling RK, Sanyal AJ, Siddiqui MS, Matherly SC, Stravitz RT, Puri P, Luketic VA, Fuchs M, White MB, Noble NA, Unser AB, Gilles H, Heuman DM, Bajaj JS. Covert hepatic encephalopathy is independently associated with poor survival and increased risk of hospitalization. *Am J Gastroenterol* 2014; **109**: 1757-1763 [PMID: [25178701](#) DOI: [10.1038/ajg.2014.264](#)]
- 4 **Scarpignato C**, Pelosini I. Rifaximin, a poorly absorbed antibiotic: pharmacology and clinical potential. *Chemotherapy* 2005; **51** Suppl 1: 36-66 [PMID: [15855748](#) DOI: [10.1159/000081990](#)]
- 5 **Phongsamran PV**, Kim JW, Cupo Abbott J, Rosenblatt A. Pharmacotherapy for hepatic encephalopathy. *Drugs* 2010; **70**: 1131-1148 [PMID: [20518580](#) DOI: [10.2165/10898630-000000000-00000](#)]
- 6 **Mullen KD**, Sanyal AJ, Bass NM, Poordad FF, Sheikh MY, Frederick RT, Bortey E, Forbes WP. Rifaximin is safe and well tolerated for long-term maintenance of remission from overt hepatic encephalopathy. *Clin Gastroenterol Hepatol* 2014; **12**: 1390-1397.e2 [PMID: [24365449](#) DOI: [10.1016/j.cgh.2013.12.021](#)]
- 7 **Bass NM**, Mullen KD, Sanyal A, Poordad F, Neff G, Leevy CB, Sigal S, Sheikh MY, Beavers K, Frederick T, Teperman L, Hillebrand D, Huang S, Merchant K, Shaw A, Bortey E, Forbes WP. Rifaximin treatment in hepatic encephalopathy. *N Engl J Med* 2010; **362**: 1071-1081 [PMID: [20335583](#) DOI: [10.1056/NEJMoa0907893](#)]
- 8 **Ahluwalia V**, Wade JB, Heuman DM, Hammeke TA, Sanyal AJ, Sterling RK, Stravitz RT, Luketic V, Siddiqui MS, Puri P, Fuchs M, Lennon MJ, Kraft KA, Gilles H, White MB, Noble NA, Bajaj JS. Enhancement of functional connectivity, working memory and inhibitory control on multi-modal brain MR imaging with Rifaximin in Cirrhosis: implications for the gut-liver-brain axis. *Metab Brain Dis* 2014; **29**: 1017-1025 [PMID: [24590688](#) DOI: [10.1007/s11011-014-9507-6](#)]
- 9 **Jiang Q**, Jiang XH, Zheng MH, Jiang LM, Chen YP, Wang L. Rifaximin versus nonabsorbable disaccharides in the management of hepatic encephalopathy: a meta-analysis. *Eur J Gastroenterol Hepatol* 2008; **20**: 1064-1070 [PMID: [19047837](#) DOI: [10.1097/MEG.0b013e328302f470](#)]
- 10 **Sharma BC**, Sharma P, Lunia MK, Srivastava S, Goyal R, Sarin SK. A randomized, double-blind, controlled trial comparing rifaximin plus lactulose with lactulose alone in treatment of overt hepatic encephalopathy. *Am J Gastroenterol* 2013; **108**: 1458-1463 [PMID: [23877348](#) DOI: [10.1038/ajg.2013.219](#)]
- 11 **Bhanji RA**, Moctezuma-Velazquez C, Duarte-Rojas A, Ebadi M, Ghosh S, Rose C, Montano-Loza AJ. Myosteatosis and sarcopenia are associated with hepatic encephalopathy in patients with cirrhosis. *Hepatol Int* 2018; **12**: 377-386 [PMID: [29881992](#) DOI: [10.1007/s12072-018-9875-9](#)]
- 12 **Riggio O**, Efrati C, Catalano C, Pediconi F, Mecarelli O, Accornero N, Nicolao F, Angeloni S, Masini A, Ridola L, Attili AF, Merli M. High prevalence of spontaneous portal-systemic shunts in persistent hepatic encephalopathy: a case-control study. *Hepatology* 2005; **42**: 1158-1165 [PMID: [16250033](#) DOI: [10.1002/hep.20905](#)]
- 13 **Suzuki K**, Endo R, Takikawa Y, Moriyasu F, Aoyagi Y, Moriwaki H, Terai S, Sakaida I, Sakai Y, Nishiguchi S, Ishikawa T, Takagi H, Naganuma A, Genda T, Ichida T, Takaguchi K, Miyazawa K, Okita K. Efficacy and safety of rifaximin in Japanese patients with hepatic encephalopathy: A phase II/III, multicenter, randomized, evaluator-blinded, active-controlled trial and a phase III, multicenter, open trial. *Hepatol Res* 2018; **48**: 411-423 [PMID: [29235218](#) DOI: [10.1111/hepr.13045](#)]
- 14 **Simón-Talero M**, Roccarina D, Martínez J, Lampichler K, Baiges A, Low G, Llop E, Praktiknjo M, Maurer MH, Zipprich A, Triolo M, Vangrinsven G, Garcia-Martinez R, Dam A, Majumdar A, Picón C, Toth D, Darnell A, Abalde JG, Lopez M, Kukuk G, Krag A, Bañares R, Laleman W, La Mura V, Ripoll C, Berzigotti A, Trebicka J, Calleja JL, Tandon P, Hernandez-Gea V, Reiberger T, Albillos A, Tsochatzis EA, Augustin S, Genesca J; Baveno VI-SPSS group from the Baveno Cooperation. Association Between Portosystemic Shunts and Increased Complications and Mortality in Patients With Cirrhosis. *Gastroenterology* 2018; **154**: 1694-1705.e4 [PMID: [29360462](#) DOI: [10.1053/j.gastro.2018.01.028](#)]
- 15 **Sakurabayashi S**, Sezai S, Yamamoto Y, Hirano M, Oka H. Embolization of portal-systemic shunts in cirrhotic patients with chronic recurrent hepatic encephalopathy. *Cardiovasc Intervent Radiol* 1997; **20**: 120-124 [PMID: [9030502](#)]
- 16 **Loomba R**, Wolfson T, Ang B, Hooker J, Behling C, Peterson M, Valasek M, Lin G, Brenner D, Gamst A, Ehman R, Sirlin C. Magnetic resonance elastography predicts advanced fibrosis in patients with nonalcoholic fatty liver disease: a prospective study. *Hepatology* 2014; **60**: 1920-1928 [PMID: [25103310](#) DOI: [10.1002/hep.27362](#)]
- 17 **Kim D**, Kim WR, Talwalkar JA, Kim HJ, Ehman RL. Advanced fibrosis in nonalcoholic fatty liver disease: noninvasive assessment with MR elastography. *Radiology* 2013; **268**: 411-419 [PMID: [23564711](#) DOI: [10.1148/radiol.13121193](#)]
- 18 **Venkatesh SK**, Yin M, Ehman RL. Magnetic resonance elastography of liver: technique, analysis, and clinical applications. *J Magn Reson Imaging* 2013; **37**: 544-555 [PMID: [23423795](#) DOI: [10.1002/jmri.23731](#)]
- 19 **Conn HO**, Liberthal MM. The hepatic coma syndromes and lactulose. *Williams and Wilkins* 1979; 1-121 [DOI: [10.1016/0016-5085\(79\)90191-4](#)]
- 20 **Citro V**, Milan G, Tripodi FS, Gennari A, Sorrentino P, Gallotta G, Postiglione A, Tarantino G. Mental status impairment in patients with West Haven grade zero hepatic encephalopathy: the role of HCV infection. *J Gastroenterol* 2007; **42**: 79-82 [PMID: [17322997](#) DOI: [10.1007/s00535-006-1978-8](#)]
- 21 **Tarantino G**, Citro V, Esposito P, Giaquinto S, de Leone A, Milan G, Tripodi FS, Cirillo M, Lobello R. Blood ammonia levels in liver cirrhosis: a clue for the presence of portosystemic collateral veins. *BMC Gastroenterol* 2009; **9**: 21 [PMID: [19292923](#) DOI: [10.1186/1471-230X-9-21](#)]
- 22 **Bajaj JS**, Heuman DM, Hylemon PB, Sanyal AJ, White MB, Monteith P, Noble NA, Unser AB, Daita K, Fisher AR, Sikaroodi M, Gillevet PM. Altered profile of human gut microbiome is associated with cirrhosis and its complications. *J Hepatol* 2014; **60**: 940-947 [PMID: [24374295](#) DOI: [10.1016/j.jhep.2013.12.019](#)]
- 23 **Goel A**, Rahim U, Nguyen LH, Stave C, Nguyen MH. Systematic review with meta-analysis: rifaximin for the prophylaxis of spontaneous bacterial peritonitis. *Aliment Pharmacol Ther* 2017; **46**: 1029-1036 [PMID: [28994123](#) DOI: [10.1111/apt.14361](#)]

- 24 **Tarantino G**, Citro V, Conca P, Riccio A, Tarantino M, Capone D, Cirillo M, Lobello R, Iaccarino V. What are the implications of the spontaneous spleno-renal shunts in liver cirrhosis? *BMC Gastroenterol* 2009; 9: 89 [PMID: [19930687](#) DOI: [10.1186/1471-230X-9-89](#)]



Published By Baishideng Publishing Group Inc
7041 Koll Center Parkway, Suite 160, Pleasanton, CA 94566, USA
Telephone: +1-925-3991568
E-mail: bpgoffice@wjgnet.com
Help Desk: <https://www.f6publishing.com/helpdesk>
<https://www.wjgnet.com>

