Submit a Manuscript: http://www.wjgnet.com/esps/ Help Desk: http://www.wjgnet.com/esps/helpdesk.aspx DOI: 10.4254/wjh.v8.i6.340 World J Hepatol 2016 February 28; 8(6): 340-344 ISSN 1948-5182 (online) © 2016 Baishideng Publishing Group Inc. All rights reserved.

CASE REPORT

Primary hepatic amyloidosis: A case report and review of literature

Nikhil Sonthalia, Samit Jain, Sunil Pawar, Vinay Zanwar, Ravindra Surude, Praveen M Rathi

Nikhil Sonthalia, Samit Jain, Sunil Pawar, Vinay Zanwar, Ravindra Surude, Praveen M Rathi, Department of Gastroenterology, Topiwala National Medical College and BYL Ch Hospital, Mumbai 400008, Maharashtra, India

Author contributions: All authors contributed equally to the manuscript.

Institutional review board statement: The case report was exempt from the institutional review board standards at the BYL Nair Ch. Hospital and Topiwala National Medical College.

Informed consent statement: The patient involved in the study gave her written informed consent authorizing use and disclosure of her protected health information.

Conflict-of-interest statement: Authors have no conflict of interest to be declared.

Open-Access: This article is an open-access article which was selected by an in-house editor and fully peer-reviewed by external reviewers. It is distributed in accordance with the Creative Commons Attribution Non Commercial (CC BY-NC 4.0) license, which permits others to distribute, remix, adapt, build upon this work non-commercially, and license their derivative works on different terms, provided the original work is properly cited and the use is non-commercial. See: http://creativecommons.org/licenses/by-nc/4.0/

Correspondence to: Dr. Nikhil Sonthalia, Senior Resident, Department of Gastroenterology, Topiwala National Medical College and BYL Ch Hospital, Dr. A.L Nair Road, Mumbai 400008, Maharashtra, India. nikhil_zenith@yahoo.co.in

Telephone: +91-900-4203165 Fax: +91-022-23016139

Received: October 1, 2015

Peer-review started: October 9, 2015 First decision: November 4, 2015 Revised: December 14, 2015 Accepted: January 27, 2016 Article in press: January 29, 2016 Published online: February 28, 2016

Abstract

We describe a case of 42-year-old female presenting with abdominal pain associated with loss of weight and fever for 8 mo. On evaluation she had gross hepatomegaly with raised alkaline phosphatase and raised GGT levels with normal transaminases and bilirubin. On imaging she had diffuse enlargement of liver with heterogeneous contrast uptake in liver. Her viral marker and autoimmune markers were negative. Liver biopsy depicted massive deposition of amyloid in peri-sinusoidal spaces which revealed apple green birefringence on polarizing microscopy after Congo red staining. Cardiac and renal evaluation was unremarkable. Abdominal fat pad and rectum biopsy was negative for amyloid deposit. There was no evidence of primary amyloidosis as bone marrow examination was normal. Serum and urine immunofixation electrophoresis were normal. Immunoperoxidase staining for serum amyloid associated protein for secondary amyloidosis was negative from liver biopsy. We present this rare case of primary hepatic amyloidosis and review the literature regarding varied presentations of hepatic involvement in amyloidosis.

Key words: Amyloidosis; Congo red staining; Isolated hepatic amyloidosis; Amyloid associated protein; Immunofixation electrophoresis

© **The Author(s) 2016.** Published by Baishideng Publishing Group Inc. All rights reserved.

Core tip: Amyloidosis is a pathological process that encompasses a spectrum of disease resulting from the extracellular deposition of fibrillar amyloid protein. It can involve any organ isolated or in conjunction with other organs and can do so in the form of a focal, tumour-like lesion, or an infiltrative process. Amyloidosis localized to the liver has been rarely described. This case represents a rare instance of primary hepatic amyloidosis without



evidence of primary or secondary cause of amyloid deposit posing considerable diagnostic and therapeutic challenge for the clinicians.

Sonthalia N, Jain S, Pawar S, Zanwar V, Surude R, Rathi PM. Primary hepatic amyloidosis: A case report and review of literature. *World J Hepatol* 2016; 8(6): 340-344 Available from: URL: http://www.wjgnet.com/1948-5182/full/v8/i6/340.htm DOI: http://dx.doi.org/10.4254/wjh.v8.i6.340

INTRODUCTION

Amyloidosis is a pathological process that encompasses a spectrum of disease resulting from the extracellular deposition of fibrillar amyloid protein, which can involve any organ in isolation or in conjunction with other organs and can do so in the form of a focal, tumour-like lesion, or an infiltrative process. Amyloidosis localized to the liver has been rarely described, although it is possible that these patients have yet to exhibit evidence of systemic disease. Hepatic involvement in both primary (AL) and secondary (AA) forms of systemic amyloidosis is common; however, clinically dominant hepatic amyloidosis is unusual^[1]. Accumulation of amyloids in the liver produces hepatomegaly in 33%-92% of patients, as well as moderate jaundice and moderate to severe cholestasis^[2,3]. Our patient presented with constitutional symptoms of fever, weight loss, and hepatomegaly without jaundice with evidence of amyloid deposit in perisinusoidal spaces without any systemic evidence of primary or secondary amyloidosis. Isolated hepatic amyloidosis has rarely been described in literature which poses great diagnostic and therapeutic challenge.

CASE REPORT

A 42-year-old female, presented with complaints of right hypochondriac and epigastric pain, which was dull aching, occurring intermittently, associated with weight loss of 15 kg over 8 mo. There was no history of jaundice, hematemesis, melena, and abdominal distension, alteration in bowel habit or bleeding from any site. There was no history of joint pain, rash, oral ulceration, cough, skin tightness, peripheral tingling, and weakness in limbs or breathlessness. She had an episode of acute febrile illness due to uncomplicated plasmodium vivax malaria in the recent past. There was history of acute viral hepatitis two times in remote past. She was hypothyroid on supplementation since 2 years. There was no history of tuberculosis in past.

On General examination patient was afebrile with pulse rate 80/min, blood pressure 16.2/10 kPa and had pallor. Systemic examination revealed liver enlarged for 2.4 inch below right costal margin which was firm, with sharp margin, smooth surface, non-tender, without hepatic rub with liver span of 8.8 inch. Spleen was also enlarged.

On evaluation investigations revealed normocytic normochromic anemia, aspartate aminotransferase level of 0.52 μkat/L (upper normal limit 0.6 μkat/L) and alanine aminotransferase level of 0.47 µkat/L (upper normal limit 0.51 µkat/L), alkaline phosphatase value of 7.46 ukat/L (upper normal limit 2 ukat/L) raised to 3.5 times the upper limit of normal, gamma glutamyl transferase value of 9.29 µkat/L (upper normal limit 0.51 μkat/L). Prothrombin time was 14 s with INR of 1, serum urea was 3.57 mmol/L (normal up to 8.2 mmol/L) and creatinine was 70.72 μmol/L (normal upto 106 μmol/L). Her thyroid stimulating hormone was 3.1 μ IU/mL (normal upto 5 µIU/mL), FT4 was 14.16 pmol/L (normal 12 to 30 pmol/L), and FT3 was 4.62 pmol/L (normal 2 to 7 pmol/L). Erythrocyte sedimentation rate was 55 mm at end of 1st h by Westergreen method, C-reactive proteins was 47.62 nmol/L (normal up to 28.5 nmol/L). Her serum calcium was 2.23 mmol/L, fasting blood sugar was 5 mmol/L, triglycerides were 1.02 mmol/L and cholesterol was 3.37 mmol/L. Vitamin D3 was 239.2 nmol/L (normal > 150 nmol/L); intact-parathyroid hormone was 13 pg/mL (normal 10-65 ng/mL). Human immunodeficiency virus antibodies, HBsAg, anti-hepatitis C virus antibody were negative. Autoimmune markers including anti-nuclear antibodies, anti-Liver Kidney Microsome type 1 antibody (anti-LKM 1), anti-smooth muscle antibodies, anti-mitochondrial antibodies were negative.

Ultrasonography abdomen revealed hepatomegaly (7 inch) with coarse echo texture with compressed intrahepatic inferior vene cava and splenomegaly. Oesophagus-DuodenoScopy revealed mild antral gastritis. Pre-contrast computed tomography (CT) abdomen revealed gross hepatomegaly with tiny foci of calcification (Figure 1A). There was heterogeneous post contrast enhancement with diffuse low density areas in liver on venous phase (Figure 1). On further evaluation for infiltrative liver disorders, liver biopsy was done which revealed diffuse eosinophilic homogenous material throughout sinusoids with compressed hepatocytes (Figure 2). These areas were Congo red stain positive with apple green birefringence on polarizing microscopy suggestive of Amyloid deposits (Figure 3). Ultrasonography and fine needle aspiration cytology from the thyroid gland was done which was suggestive of colloid goiter without any evidence of any evidence of amyloid deposit.

The patient had normal serum and urine protein immunofixation electrophoresis, with normal serum free light chain assay. There was no albuminuria or no bence-jones proteinuria. Her electrocardiogram and echocardiogram was normal. Bone marrow biopsy did not reveal any plasma cell dyscrasia or amyloid deposit. Contrast enhanced CT of thorax and nuclear medicine whole body bone scan was normal with no evidence of extra osseous uptake. Skeletal survey showed no gross abnormalities. Abdominal fat pad biopsy and rectum biopsy was negative for amyloid deposit. Her serum Rheumatoid factor, pAnti-neutrophilic cytoplasmic antibodies (ANCA), cANCA, anti-rho, anti-

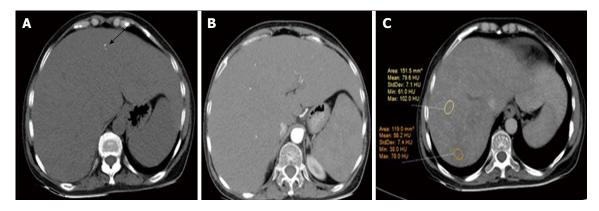

Figure 1 Pre-contrast computed tomography image of abdomen. A: Gross hepatomegaly with tiny foci of calcification in segment IV of liver (black arrow); arterial phase; B: Diffuse low contrast attenuation; C: Venous show heterogeneous contrast enhancement with diffuse low density areas scattered throughout liver parenchyma (yellow and orange spherical).

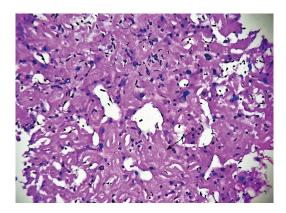

Figure 2 Haemotoxylin and eosin stain of the liver biopsy specimen shows diffuse extracellular amyloid deposit in peri-sinusoidal spaces with compression of hepatocytes (black arrow).

la antibody, tuberculin test, and tumour markers were negative. Immunohistochemistry using anti serum amyloid associated (SAA) protein immunoperoxidase staining for secondary amyloidosis was done from the liver biopsy specimen which was also negative. Immunohistochemistry of liver biopsy using anti-kappa and anti-lambda antibody was not done as the serum free light chain assay and serum protein immunofixation electrophoresis was normal. She was managed symptomatically with colchicine and other supportive therapies including intravenous fluids. The patient was followed up for 6 mo. Subsequently she was lost to follow up. Her constitutional symptoms improved marginally on colchicine. But hepatomegaly and altered biochemical parameters did not show any improvement.

DISCUSSION

Though amyloidosis is considered as a systemic disease, 10%-20% cases can be localised^[4]. To our knowledge primarily isolated hepatic involvement of liver in amyloidosis has rarely been described in the literature. Though it is possible that the patient has yet exhibited the evidence of systemic disease, hepatic involvement can occur in both primary and secondary

types of amyloidosis (AL/AA). In primary type the characteristic fibrillar protein is a fragment of the variable immunoglobulin light (and/or rarely heavy) chain and in secondary type the protein is the amino acid terminus of the acute phase protein SAA. Secondary amyloidosis with hepatic involvement can be seen in chronic inflammatory disorders and infections including multiple myeloma, tuberculosis, rheumatoid arthritis, familial Mediterranean fever, Crohn's disease, Reiter's syndrome, ankylosing spondylitis, Sjögren's syndrome, dermatomyositis, vasculitis, chronic osteomyelitis, bronchiectasis, cystic fibrosis, systemic lupus erythematosus (SLE)[4], etc. Currently the AA/AL ratio has been 1:17 to 1:38 due to fewer chronic infections and an increasing recognition of AL amyloidosis. Other types of amyloidosis that are rarely seen include dialysis-related amyloidosis with the deposition of β2-microglobulins, and autosomal dominant systemic amyloidosis, such as familial amyloidotic polyneuropathy with the deposition of genetically variant transthyretin^[5].

Hepatic amyloidosis is usually characterised by amyloid deposits in the liver parenchyma along the sinusoids within the spaces of disse or within the blood vessel walls. As a result of extensive compression of hepatocytes by the amyloid deposits there may be atrophy of hepatocyte. More massive infiltration results in enlarged liver with rubber elastic consistency. This results in "lardaceous liver" appearance on cutsurface^[6].

The clinical spectrum of hepatic amyloidosis can range from hepatomegaly and borderline abnormal liver function test to more severe form resulting in portal hypertension, hepatic failure and rarely spontaneous rupture^[7]. Around 70%-80% of the cases have associated nephrotic syndrome, congestive cardiac failure, orthostatic hypotension or peripheral neuropathy. In another series, other frequent findings in cases of hepatic amyloidosis included proteinuria (88%), elevated serum alkaline phospatase (86%), abnormal serum protein electrophoresis (monoclonal protein or hypogammaglobulinemia, 64%), hyposplenism on the peripheral blood smear (62%), defined by the presence

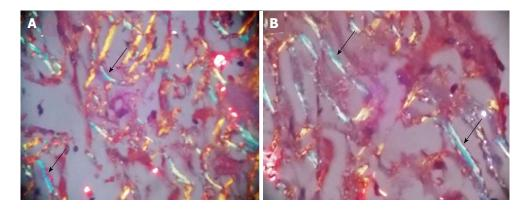

Figure 3 Apple green birefringence demonstrated by amyloid fibrils on polarizing light microscopy (black arrows in A and B) is in liver biopsy specimen.

of Howell-Jolly bodies; and hepatomegaly (81%) disproportional to the liver enzyme abnormalities^[8]. The median survival rate in these patients is 9 mo^[7,8]. Our patient had gross hepatomegaly with constitutional symptoms together with raised alkaline phosphatase but no other associated feature.

Radiological findings of hepatic involvement are non-specific. Pre-contrast and contrast enhanced CT reveals enlarged liver with heterogeneous decrease attenuation with delayed enhancement. There may be focal area of hypo attenuation owing to impaired blood flow due to extensive infiltration by amyloid deposit. Our patient had gross hepatomegaly with tiny foci of parenchymal calcification on pre-contrast CT which is rarely seen^[9]. Her arterial phase CT shows lack of parenchymal enhancement in liver. Venous phase shows heterogeneous enhancement with diffuse low density areas in liver. Rarely typical hepatic contour characterised by asymmetric and triangular appearance of liver with apex towards falciform ligament may occur owing to selective atrophy of the lateral margins of both the $lobes^{[10]}$.

Immunohistochemistry using anti-kappa and antilambda antibodies are useful in immunohistochemical classification and diagnosis of AL type amyloidosis. However it has its own limitations owing to cross reactivity between anti-kappa and anti-lambda antibodies. A study using antibodies against three different regions of immunoglobulin lambda light chain for the immunohistochemical analysis of liver biopsy samples from the cases of immunoglobulin lambda light chain amyloidosis showed that the amyloid deposits may not be homogeneous in the liver and that molecular heterogeneity of amyloid fibril protein or a difference in the mode of deposition results in the histopathological heterogeneity of AL amyloid deposits^[11].

Our case represents a diagnostic challenge where specific type of amyloid deposit in liver was difficult to determine. Normal bone marrow examination with normal serum and urine immunofixation electrophoresis ruled out primary amyloidosis. Anti-SAA immunoperoxide staining from liver biopsy was also negative. Hereditary forms of amyloidosis including lysosome form were considered. There was no facility for mass spectroscopic

analysis for varied type of amyloid protein at our centre. There was no evidence of hepatocellular failure or spontaneous rupture. There was no cardiac, renal or nervous system involvement. There was no evidence of tuberculosis, rheumatoid arthritis, SLE, crohns disease, or evidence of other common inflammatory diseases. This case represents need for high level of suspicion to diagnose a case of isolated hepatomegaly due to amyloidosis. There have been case reports of hepatic involvement in amyloidosis including one where the presentation was a liver SOL in the setting of plasma cell dyscrasias, but isolated hepatic involvement is a rare entity^[12]. In absence of systemic evidence of amyloidosis liver transplant was considered for the patient but she did not have requisite Model for End Stage Liver Disease points to make her eligible candidate. She was managed symptomatically with colchicine and other supportive therapies.

This case represents diagnostic and therapeutic difficulty in managing a case of primary hepatic amyloidosis of undetermined aetiology.

COMMENTS

Case characteristics

A middle aged female presented with long-standing abdominal pain with loss of weight without jaundice.

Clinical diagnosis

On examination her vitals were stable and she had gross hepatomegaly.

Differential diagnosis

Infiltrative liver disorders (amyloidosis, lymphoma, sarcoidosis), metabolic liver disease (hemochromatosis), autoimmune liver disease.

Laboratory diagnosis

She had normal alanine and aspartate aminotransferase levels, markedly raised alkaline phosphatase level of 447 U/L (upper normal limit 310 U/L) raised to 1.5 times the upper limit of normal, gamma Glutamyl transferase value of 566 U/L (upper normal limit 45 U/L) raised to 12 times the upper limit of normal and other parameters within normal limit.

Imaging diagnosis

Computed tomography whole abdomen showed gross hepatomegaly with heterogeneous post contrast enhancement with diffuse low-density areas on



venous phase.

Pathological diagnosis

Liver biopsy was suggestive of diffuse eosinophilic homogenous material throughout sinusoids with compressed hepatocytes which were Congo red stain positive showing apple green birefringence on polarizing microscopy suggestive of amyloid deposits.

Treatment

She was managed symptomatically with colchicine and other supportive therapies as there was no definite cause of hepatic amyloidosis that could be found out.

Related reports

There have been case reports of hepatic involvement in amyloidosis including being presented as a mass in setting of plasma cell dyscrasias, but isolated hepatic involvement is a rare entity published series have described varied presentation of liver involment in amyloidosis which can range from asymptomatic hepatomegaly to fulminant hepatic failure.

Term explanations

Amyloidosis is a pathological process that encompasses a spectrum of disease resulting from the extracellular deposition of fibrillar amyloid protein which can involve any organ isolated or in conjunction with other organs and can do so in the form of a focal, tumour-like lesion, or an infiltrative process.

Experiences and lessons

This case represents diagnostic and therapeutic difficulty in managing a case of isolated hepatic amyloidosis of undetermined aetiology.

Peer-review

The paper is well written.

REFERENCES

- 1 Lachmann HJ, Goodman HJ, Gilbertson JA, Gallimore JR, Sabin CA, Gillmore JD, Hawkins PN. Natural history and outcome in systemic AA amyloidosis. *N Engl J Med* 2007; **356**: 2361-2371 [PMID: 17554117 DOI: 10.1056/NEJMoa070265]
- 2 Bujanda L, Beguiristain A, Alberdi F, Cosme A, Ruíz de la Hermosa J, Gutiérrez-Stampa JI. Spontaneous rupture of the liver

- in amyloidosis. *Am J Gastroenterol* 1997; **92**: 1385-1386 [PMID: 9260817]
- 3 Tam M, Seldin DC, Forbes BM, Connors LH, Skinner M, Oran B, Quillen K, Sanchorawala V. Spontaneous rupture of the liver in a patient with systemic AL amyloidosis undergoing treatment with high-dose melphalan and autologous stem cell transplantation: a case report with literature review. *Amyloid* 2009; 16: 103-107 [PMID: 20536404 DOI: 10.1080/13506120902879574]
- 4 Urban BA, Fishman EK, Goldman SM, Scott WW, Jones B, Humphrey RL, Hruban RH. CT evaluation of amyloidosis: spectrum of disease. *Radiographics* 1993; 13: 1295-1308 [PMID: 8290725 DOI: 10.1148/radiographics.13.6.8290725]
- 5 Sattianayagam PT, Hawkins PN, Gillmore JD. Systemic amyloidosis and the gastrointestinal tract. *Nat Rev Gastroenterol Hepatol* 2009; 6: 608-617 [PMID: 19724253 DOI: 10.1038/nrgastro.2009.1 47]
- 6 Monzawa S, Tsukamoto T, Omata K, Hosoda K, Araki T, Sugimura K. A case with primary amyloidosis of the liver and spleen: radiologic findings. Eur J Radiol 2002; 41: 237-241 [PMID: 11861098 DOI: 10.1016/S0720-048X(01)00407-7]
- Park MA, Mueller PS, Kyle RA, Larson DR, Plevak MF, Gertz MA. Primary (AL) hepatic amyloidosis: clinical features and natural history in 98 patients. *Medicine* (Baltimore) 2003; 82: 291-298 [PMID: 14530778 DOI: 10.1097/01.md.0000091183.93122.c7]
- 8 Gertz MA, Kyle RA. Hepatic amyloidosis (primary [AL], immunoglobulin light chain): the natural history in 80 patients. Am J Med 1988; 85: 73-80 [PMID: 3389383 DOI: 10.1016/0002-9343 (88)90505-0]
- Mainenti PP, D'Agostino L, Soscia E, Romano M, Salvatore M. Hepatic and splenic amyloidosis: dual-phase spiral CT findings. Abdom Imaging 2003; 28: 688-690 [PMID: 14628877]
- 10 Kim SH, Han JK, Lee KH, Won HJ, Kim KW, Kim JS, Park CH, Choi BI. Abdominal amyloidosis: spectrum of radiological findings. *Clin Radiol* 2003; 58: 610-620 [PMID: 12887954 DOI: 10.1016/s0009-9260(03)00142-9]
- Kiyama M, Hoshii Y, Cui D, Kawano H, Kanda T, Ishihara T. Immunohistochemical and immunochemical study of amyloid in liver affected by systemic Alambda amyloidosis with antibodies against three different regions of immunoglobulin lambda light chain. *Pathol Int* 2007; 57: 343-350 [PMID: 17539965 DOI: 10.1111/j.1440-1827.2007.02106.x]
- Son RC, Chang JC, Choi JH. Primary hepatic amyloidosis: report of an unusual case presenting as a mass. *Korean J Radiol* 2011; 12: 382-385 [PMID: 21603298 DOI: 10.3348/kjr.2011.12.3.382]

P- Reviewer: Betrosian AP, Celikbilek M, Morales-Gonzalez J, Siahanidou T, Sonzogni A, Tanaka T







Published by Baishideng Publishing Group Inc

8226 Regency Drive, Pleasanton, CA 94588, USA

Telephone: +1-925-223-8242

Fax: +1-925-223-8243

E-mail: bpgoffice@wjgnet.com
Help Desk: http://www.wjgnet.com/esps/helpdesk.aspx
http://www.wjgnet.com

