

World Journal of *Orthopedics*

World J Orthop 2023 November 18; 14(11): 784-842



ORIGINAL ARTICLE**Retrospective Study**

- 784 Safety and outcomes of hip and knee replacement surgery in liver transplant recipients

Ahmed M, Abumoawad A, Jaber F, Elsafy H, Alsakarneh S, Al Momani L, Likhitsup A, Helzberg JH

- 791 Time of surgery and surgeon level in supracondylar humerus fractures in pediatric patients: A retrospective study

Albrahim IA, AlOmran AK, Bubshait DA, Tawfeeq Y, Alumran A, Alsayigh J, Abusultan A, Altalib A, Alzaid ZA, Alsubaie SS, Alzahrani MM

Basic Study

- 800 Automated decision support for Hallux Valgus treatment options using anteroposterior foot radiographs

Kwolek K, Gądek A, Kwolek K, Kolecki R, Liszka H

META-ANALYSIS

- 813 Long head of biceps tendon transposition for massive and irreparable rotator cuff tears: A systematic review and meta-analysis

Wan RW, Luo ZW, Yang YM, Zhang HL, Chen JN, Chen SY, Shang XL

CASE REPORT

- 827 Surgical treatment of atlantoaxial dysplasia and scoliosis in spondyloepiphyseal dysplasia congenita: A case report

Jiao Y, Zhao JD, Huang XA, Cai HY, Shen JX

- 836 Recurrent cyclops lesion after primary anterior cruciate ligament reconstruction using bone tendon bone allograft: A case report

Kelmer G, Johnson AH, Turcotte JJ, Redziniak DE

ABOUT COVER

Executive Associate Editor-in-Chief of *World Journal of Orthopedics*, Xin Gu, MD, Associate Professor, Department of Orthopedics, Shanghai Jiao Tong University School of Medicine, Shanghai 200335, China. sykguxin@126.com

AIMS AND SCOPE

The primary aim of *World Journal of Orthopedics* (*WJO*, *World J Orthop*) is to provide scholars and readers from various fields of orthopedics with a platform to publish high-quality basic and clinical research articles and communicate their research findings online.

WJO mainly publishes articles reporting research results and findings obtained in the field of orthopedics and covering a wide range of topics including arthroscopy, bone trauma, bone tumors, hand and foot surgery, joint surgery, orthopedic trauma, osteoarthritis, osteoporosis, pediatric orthopedics, spinal diseases, spine surgery, and sports medicine.

INDEXING/ABSTRACTING

WJO is now abstracted and indexed in PubMed, PubMed Central, Emerging Sources Citation Index (Web of Science), Scopus, Reference Citation Analysis, China Science and Technology Journal Database, and Superstar Journals Database. The 2023 Edition of Journal Citation Reports® cites the 2022 impact factor (IF) for *WJO* as 1.9. The *WJO*'s CiteScore for 2022 is 2.6.

RESPONSIBLE EDITORS FOR THIS ISSUE

Production Editor: Zi-Hang Xu, Production Department Director: Xiang Li, Editorial Office Director: Jin-Li Wang.

NAME OF JOURNAL

World Journal of Orthopedics

ISSN

ISSN 2218-5836 (online)

LAUNCH DATE

November 18, 2010

FREQUENCY

Monthly

EDITORS-IN-CHIEF

Massimiliano Leigheb, Xiao-Jian Ye

EXECUTIVE ASSOCIATE EDITORS-IN-CHIEF

Xin Gu

EDITORIAL BOARD MEMBERS

<http://www.wjgnet.com/2218-5836/editorialboard.htm>

PUBLICATION DATE

November 18, 2023

COPYRIGHT

© 2023 Baishideng Publishing Group Inc

PUBLISHING PARTNER

The Minimally Invasive Spine Surgery Research Center Of Shanghai Jiaotong University

INSTRUCTIONS TO AUTHORS

<https://www.wjgnet.com/bpg/gerinfo/204>

GUIDELINES FOR ETHICS DOCUMENTS

<https://www.wjgnet.com/bpg/GerInfo/287>

GUIDELINES FOR NON-NATIVE SPEAKERS OF ENGLISH

<https://www.wjgnet.com/bpg/gerinfo/240>

PUBLICATION ETHICS

<https://www.wjgnet.com/bpg/GerInfo/288>

PUBLICATION MISCONDUCT

<https://www.wjgnet.com/bpg/gerinfo/208>

POLICY OF CO-AUTHORS

<https://www.wjgnet.com/bpg/GerInfo/310>

ARTICLE PROCESSING CHARGE

<https://www.wjgnet.com/bpg/gerinfo/242>

STEPS FOR SUBMITTING MANUSCRIPTS

<https://www.wjgnet.com/bpg/GerInfo/239>

ONLINE SUBMISSION

<https://www.f6publishing.com>

PUBLISHING PARTNER'S OFFICIAL WEBSITE

https://www.shtrhospital.com/zkjs/info_29.aspx?itemid=647



Surgical treatment of atlantoaxial dysplasia and scoliosis in spondyloepiphyseal dysplasia congenita: A case report

Yang Jiao, Jun-Duo Zhao, Xu-An Huang, Hao-Yu Cai, Jian-Xiong Shen

Specialty type: Orthopedics

Provenance and peer review:

Unsolicited article; Externally peer reviewed.

Peer-review model: Single blind

Peer-review report's scientific quality classification

Grade A (Excellent): 0

Grade B (Very good): 0

Grade C (Good): C

Grade D (Fair): 0

Grade E (Poor): 0

P-Reviewer: Chhabra HS, India

Received: August 14, 2023

Peer-review started: August 14, 2023

First decision: September 28, 2023

Revised: October 9, 2023

Accepted: October 23, 2023

Article in press: October 23, 2023

Published online: November 18, 2023



Yang Jiao, Jun-Duo Zhao, Xu-An Huang, Hao-Yu Cai, Jian-Xiong Shen, Department of Orthopaedic Surgery, Peking Union Medical College Hospital, Peking Union Medical College, Chinese Academy of Medical Sciences, Beijing 100730, China

Corresponding author: Jian-Xiong Shen, MD, Director, Professor, Department of Orthopaedic Surgery, Peking Union Medical College Hospital, Peking Union Medical College, Chinese Academy of Medical Sciences, No. 1 Shuaifuyuan, Beijing 100730, China. sjxpumch@163.com

Abstract

BACKGROUND

Spondyloepiphyseal dysplasia congenita (SEDC) is a rare autosomal dominant hereditary disease caused by COL2A1 mutations. SEDC primarily involves the skeletal system, with typical clinical manifestations, including short stature, hip dysplasia, and spinal deformity. Due to the low incidence of SEDC, there are only a few case reports regarding the surgical treatment of SEDC complicated with spinal deformities.

CASE SUMMARY

We report a case of a 16-year-old male patient with SEDC. He presented with typical short stature, atlantoaxial dysplasia, scoliosis, and hip dysplasia. Cervical magnetic resonance imaging showed spinal canal stenosis at the atlas level and cervical spinal cord compression with myelopathy. The scoliosis was a right thoracic curve with a Cobb angle of 65°. He underwent atlantoaxial reduction, decompression, and internal fixation from C1-C2 to relieve cervical myelopathy. Three months after cervical surgery, posterior correction surgery for scoliosis was performed from T3 to L4. Scoliosis was corrected from 66° to 8° and remained stable at 2-year follow-up.

CONCLUSION

This is the first case report of a patient with SEDC who successfully underwent surgery for atlantoaxial dysplasia and scoliosis. The study provides an important reference for the surgical treatment of SEDC complicated with spinal deformities.

Key Words: Spondyloepiphyseal dysplasia congenita; Surgical treatment; Atlantoaxial dysplasia; Scoliosis; Hip dysplasia; Case report

©The Author(s) 2023. Published by Baishideng Publishing Group Inc. All rights reserved.

Core Tip: This study describes the case of a 16-year-old male patient diagnosed with spondyloepiphyseal dysplasia congenita (SEDC) and treated with surgeries for multiple spinal deformities. SEDC is a rare genetic disorder, which mainly affects skeletal development, with an incidence of approximately 3/1000000. Due to the low incidence, there are very few reports on surgical treatment of skeletal deformities in patients with SEDC. We believe that our study makes a significant contribution to the literature because this is the first case report of a patient with SEDC who successfully underwent surgeries for atlantoaxial dysplasia and scoliosis.

Citation: Jiao Y, Zhao JD, Huang XA, Cai HY, Shen JX. Surgical treatment of atlantoaxial dysplasia and scoliosis in spondyloepiphyseal dysplasia congenita: A case report. *World J Orthop* 2023; 14(11): 827-835

URL: <https://www.wjgnet.com/2218-5836/full/v14/i11/827.htm>

DOI: <https://dx.doi.org/10.5312/wjo.v14.i11.827>

INTRODUCTION

Spondyloepiphyseal dysplasia congenita (SEDC) is a rare autosomal dominant genetic disorder with an incidence of approximately 3/1000000[1]. SEDC affects bone development, particularly of the spine and the long bones of the limbs [2]. SEDC is caused by mutations in the COL2A1 gene, which regulates the synthesis of type II collagen, a major component of cartilage and other types of connective tissues[3]. Mutations in COL2A1 disrupt the normal production and assembly of type II collagen, which lead to abnormal bone growth and development[3,4]. The symptoms of SEDC vary widely, including short stature, atlantoaxial dysplasia, abnormal curvature of the spine (scoliosis or kyphosis), hip dysplasia, joint pain, early onset arthritis, and vision disorders[5]. Some individuals with SEDC may also have cleft palate or other craniofacial abnormalities[5]. There is currently no cure for SEDC, but surgical treatment for skeletal deformities can help manage symptoms and improve quality of life[6]. Although a few cases of atlantoaxial and hip dysplasia have been reported, surgical treatment of SEDC with scoliosis is very rare[7-10]. Herein, we report the case of a patient with SEDC who successfully underwent surgery for atlantoaxial dysplasia and scoliosis.

CASE PRESENTATION

Chief complaints

A 16-year-old male patient presented with a 5-year history of progressive scoliosis.

History of present illness

At the age of 11, the patient was diagnosed with scoliosis and was treated with a brace for more than 12 h daily and had regular check-ups. However, his scoliosis continued to deteriorate.

History of past illness

The patient experienced difficulty walking and had challenges with physical activities since the age of 1 year. His growth and development were delayed compared to those of his peers. Radiography of the hip joints revealed bilateral hip dysplasia.

Personal and family history

The patient denied any family history of similar diseases or malignant tumors.

Physical examination

Physical examination revealed that the patient was 128 cm in height, weighed 46 kg, and was unable to ambulate steadily. There was a right-sided thoracic spine curvature, resulting in a "razorback" deformity. The patient exhibited decreased proximal muscle strength in both lower limbs (grade IV), and bilateral Hoffman signs and Babinski signs were positive.

Laboratory examinations

Ventilation function, electrocardiogram, echocardiogram, and other preoperative examination results were normal. Blood calcium, phosphorus, vitamin D, and alkaline phosphatase levels were normal for bone metabolism.

Imaging examinations

During the initial outpatient examination, the spine X-ray indicated a leftward proximal thoracic curve of 32° and a rightward main thoracic curve of 65° (Figure 1A). Three months following atlantoaxial decompression and fixation surgery, and prior to scoliosis correction, the spine X-rays revealed the proximal thoracic curve was 36°, the main thoracic curve was 65°, the thoracic kyphosis was 7°, and the sagittal vertical axis (SVA) was 12.5 cm (Figure 1B and C). On the bending X-rays, the Cobb angle of the proximal thoracic curve was 33° and the main thoracic curve was 46° (Figure 1D



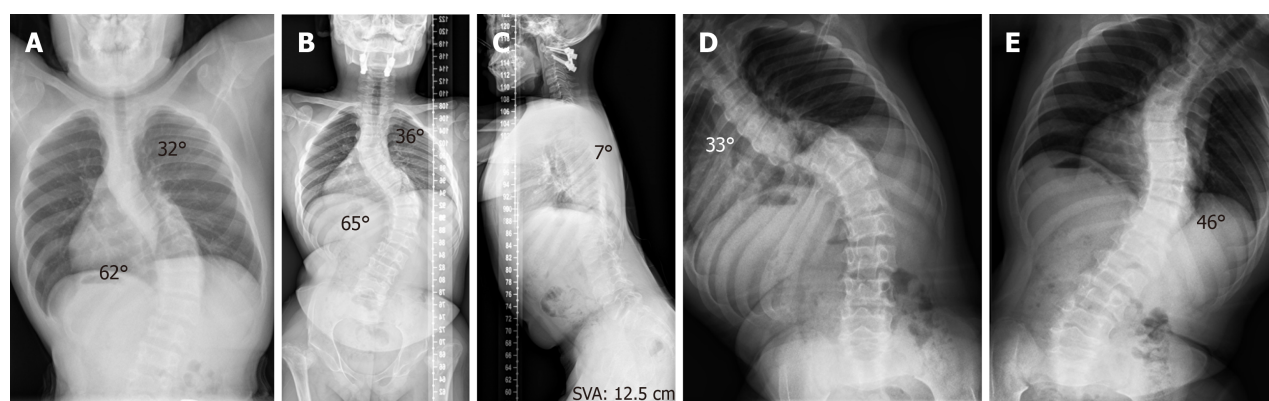

DOI: 10.5312/wjo.v14.i11.827 Copyright ©The Author(s) 2023.

Figure 1 Preoperative X-ray data of the spine. A: The spine X-ray taken during the first outpatient clinic indicates a leftward proximal thoracic curve (PTC) of 32° and a rightward main thoracic curve (MTC) of 65°; B: Before scoliosis correction, the standing spine X-ray reveals the PTC is 36° and the MTC is 65°; C: The thoracic kyphosis is 7° and the sagittal vertical axis is 12.5 cm; D and E: On the bending X-rays, the Cobb angle of the PTC is 33° and the MTC is 46°.

and E). Computed tomography (CT) three-dimensional (3D) reconstruction of the spine showed flattening of the vertebral body and widespread narrowing of the intervertebral space (Figure 2A-C). 3D CT of the cervical spine showed dysplasia of the odontoid process of the axis and the anterior and posterior arches of the atlas (Figure 3A and B). Spinal CT showed shorter pedicle screw lengths in the thoracic and lumbar vertebrae (2.94–5.17 cm), but the cancellous bone of the pedicles was well developed. A hip X-ray revealed dysplasia of bilateral hip joints and severe damage to the femoral heads. No obvious abnormality was found on the X-ray of bilateral knee joints and the full-length of both lower limbs (Figure 3C-E). Magnetic resonance imaging (MRI) of the spine indicated stenosis of the cervical spinal canal in the atlantoaxial region and myelopathy of the cervical spine (Figure 4C). The spinal MRI did not reveal other intraspinal abnormalities. The appearance of the patient before scoliosis surgery is shown in Figure 2D and E.

FINAL DIAGNOSIS

Combined with the patient's medical history and gene detection results (Figure 5), a diagnosis of SEDC was made.

TREATMENT

To avoid irreversible damage caused by cervical myelopathy, the patient was recommended to have atlantoaxial decompression and fixation surgery. Skull traction was implemented under anesthesia during the surgical procedure, and the atlantoaxial reduction was observed to be satisfactory. Consequently, one-stage posterior atlantoaxial reduction and fixation procedure was employed. During the procedure, lateral mass screws were placed on both sides of the atlas and pedicle screws were placed on both sides of the axis and fixed with connecting plates, and autogenous iliac cancellous bone were used for bone graft fusion. Three months after the operation, the patient underwent posterior spinal fusion, internal fixation, and bone graft fusion from T3 to L4 to treat his deteriorating scoliosis. During the surgery, Smith-Petersen osteotomies were performed within the fusion range to fully release the spine, and pedicle screws were inserted between T3 and L4. Autogenous combined with allogeneic bone particles were used for Moe bone grafting. Intraoperative blood loss was 450 mL, and the duration of surgery was 3.6 h. No abnormality was identified during intraoperative spinal cord monitoring.

OUTCOME AND FOLLOW-UP

The patient was successfully extubated and recovered smoothly after both surgeries. After the atlantoaxial decompression and fixation surgery, the compression of the cervical spinal cord was significantly relieved, and the instability of the atlantoaxial joint was improved (Figure 4). Before the corrective surgery of scoliosis, the patient's muscle strength of bilateral proximal lower limbs was significantly improved to grade V. The Hoffman signs and Babinski signs were negative. One week after corrective surgery for scoliosis, the spinal X-ray revealed significant correction of scoliosis with the main thoracic curve corrected from 65° to 10°, thoracic kyphosis corrected from 7° to 26°, SVA corrected from 12.5 cm to 3.2 cm, and considerable improvement in the back's unevenness (Figure 6A-D). At the postoperative 2-year follow-up, the patient reported no symptoms of discomfort, such as back pain and weakness of the lower extremities, the atlantoaxial joint reduction remained effective and spinal correction retained its stability (Figure 6E-H).



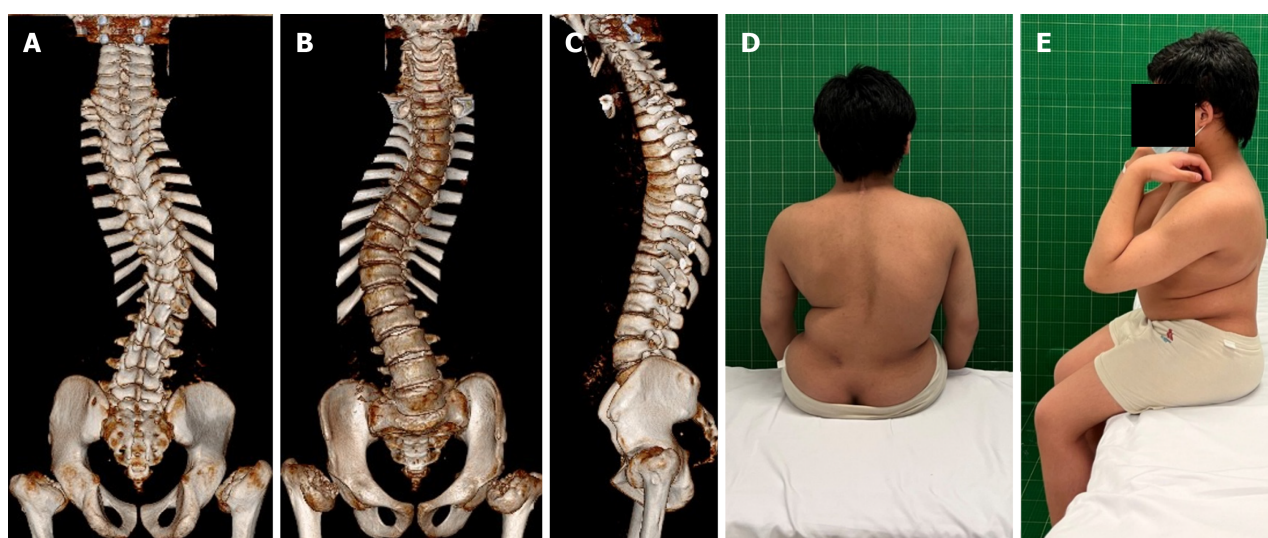

DOI: 10.5312/wjo.v14.i11.827 Copyright ©The Author(s) 2023.

Figure 2 Preoperative computed tomography three-dimensional reconstruction of the spine and preoperative appearance. A-C: Computed tomography three-dimensional of the spine shows postoperative changes of atlantoaxial vertebrae, scoliosis, flattening of the vertebral bodies, and dysplasia of the femoral head; D: Views from the back show unevenness of the back and right deviation of the trunk; E: Lateral views before the operation.

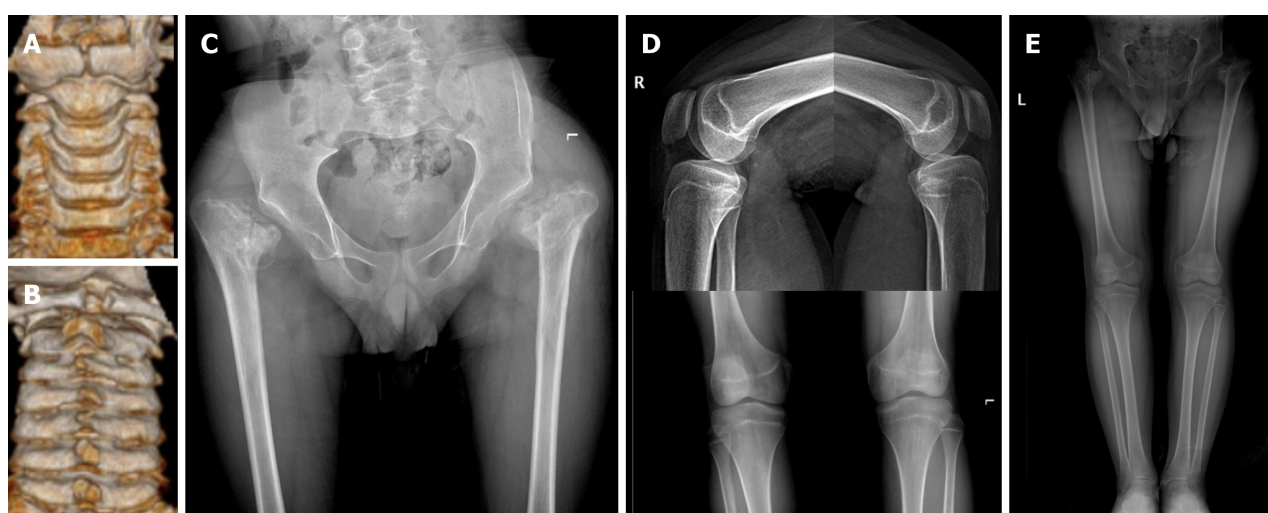

DOI: 10.5312/wjo.v14.i11.827 Copyright ©The Author(s) 2023.

Figure 3 Computed tomography three-dimensional reconstruction of the cervical spine and X-ray of the hip. A: The view from the front shows dysplasia of the anterior arch of the atlas and the odontoid process of axis; B: The view from the back shows dysplasia of the posterior arch of the atlas; C: A slight right inclination of the pelvis, dysplasia of bilateral hip joints, and severe damage to femoral heads are observed; D: No obvious abnormality is found in the X-ray of bilateral knee joints; E: X-ray of both lower limbs indicate that both lower limbs are equal in length.

DISCUSSION

SEDC is a rare genetic disorder that affects skeletal growth and development. Diagnosis of SEDC involves a combination of clinical examinations, radiographic imaging, and genetic testing[1,11]. The radiographic findings typically include flattened vertebrae, shortened long bones, and hip dysplasia. Due to the low incidence of SEDC and its main clinical feature of short stature, it can be easily confused with relatively common skeletal dysplasia that also cause short stature, such as osteogenesis imperfecta, multiple epiphyseal dysplasia, and achondroplasia[12-14]. In addition, mutations in COL2A1 can cause various skeletal dysplasia, such as Kniest and Stickler dysplasia, which can also be easily confused with SEDC[15]. Therefore, it is sometimes difficult to distinguish SEDC from these diseases based only on clinical examination and imaging findings. However, genetic testing can confirm the diagnosis and identify the specific genetic mutation responsible for the disorder. Consequently, genetic testing has become an important tool for the diagnosis of SEDC. Barat-Houari *et al*[15] analyzed the phenotypes and genetic diagnoses of over 700 patients with type II collagenopathy and identified 415 different COL2A1 mutations. Our patient presented with skeletal dysplasia in infancy; however, owing to the lack of genetic testing at that time, the diagnosis was not confirmed until the patient was 16 years of age. His genetic testing revealed a COL2A1 heterozygous mutation c.2965C>T(p.Arg989Cys), which is the most



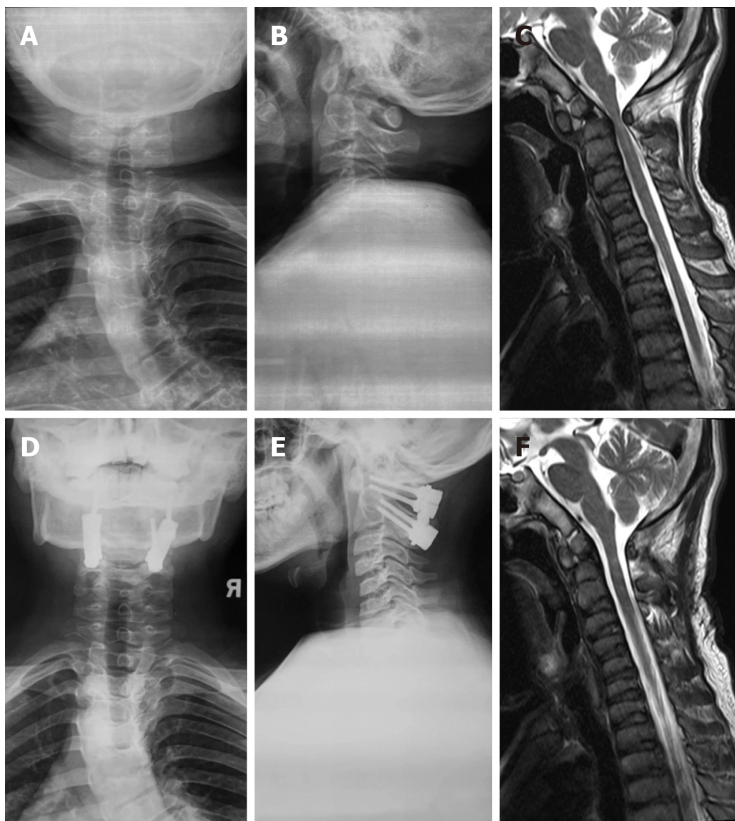

DOI: 10.5312/wjo.v14.i11.827 Copyright ©The Author(s) 2023.

Figure 4 Imaging data of atlantoaxial dysplasia before and after surgical treatment. A and B: Preoperative X-ray shows the widening of space between the anterior arch and odontoid process and dysplasia of the odontoid process; C: Preoperative MRI shows atlas-level spinal canal stenosis, spinal cord compression, and mild degeneration; D and E: Postoperative X-ray shows atlantoaxial fixation and fusion; F: The compression of the atlantoaxial spinal cord is relieved after the operation.

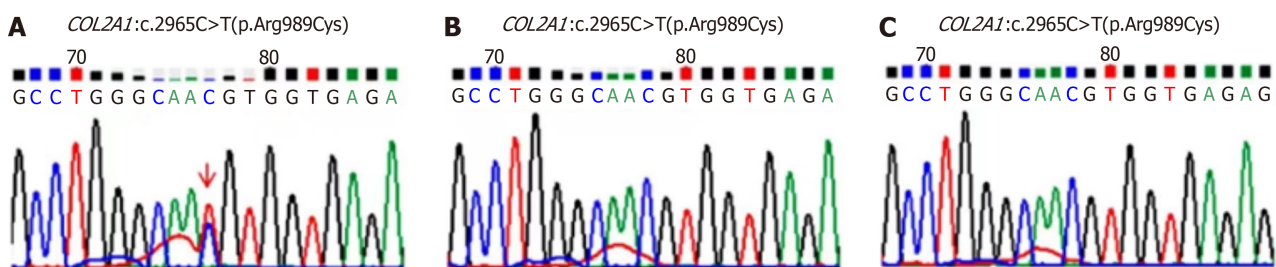

DOI: 10.5312/wjo.v14.i11.827 Copyright ©The Author(s) 2023.

Figure 5 Gene detection and Sanger sequencing in patients' pedigrees. A: The COL2A1 heterozygous mutation c.2965C>T (p.Arg989Cys) was found in the proband; B and C: The same pathogenic mutation was not found in the parents of the proband.

common mutation associated with SEDC[15]. The spectrum of gene mutations in SEDC will be further expanded and may guide the treatment of SEDC[16]. Genetic testing should be recommended for patients with clinical and radiological evidence suggestive of SEDC. Early diagnosis is crucial for providing appropriate follow-up treatment recommendations and genetic counselling for families affected by SEDC.

Currently, there are no specific therapeutic interventions for COL2A1 mutations, and treatments primarily focus on managing skeletal deformities. Surgical treatment for SEDC aims to correct deformities and prevent complications, such as joint pain, stiffness, and spinal cord compression. Treating hip dysplasia in SEDC can be challenging owing to the severe deformity and small volume of femoral heads, and often concomitant knee and spinal deformities. However, developmental dysplasia of the hip is an important factor that affects the walking ability of patients with SEDC. Shetty *et al*[17] performed bilateral valgus-extension osteotomy with hybrid external fixation in eight adolescent patients with SEDC who were followed up for 2 years and found significant improvements in the Harris hip score and postoperative mobility. Bayhan *et al*[10] reported that in children with SEDC, correcting the hip dysplasia by valgus hip osteotomy can maintain satisfactory walking function during 5 years of follow-up and improve hip mobility. Bisht *et al*[18] used CT to reconstruct the 3D structure of the hip joint and visualize the anatomical structure of the femoral head and neck, which was helpful for selecting implant sizes. Scheduled hip surgery can improve walking ability and delay the progression of



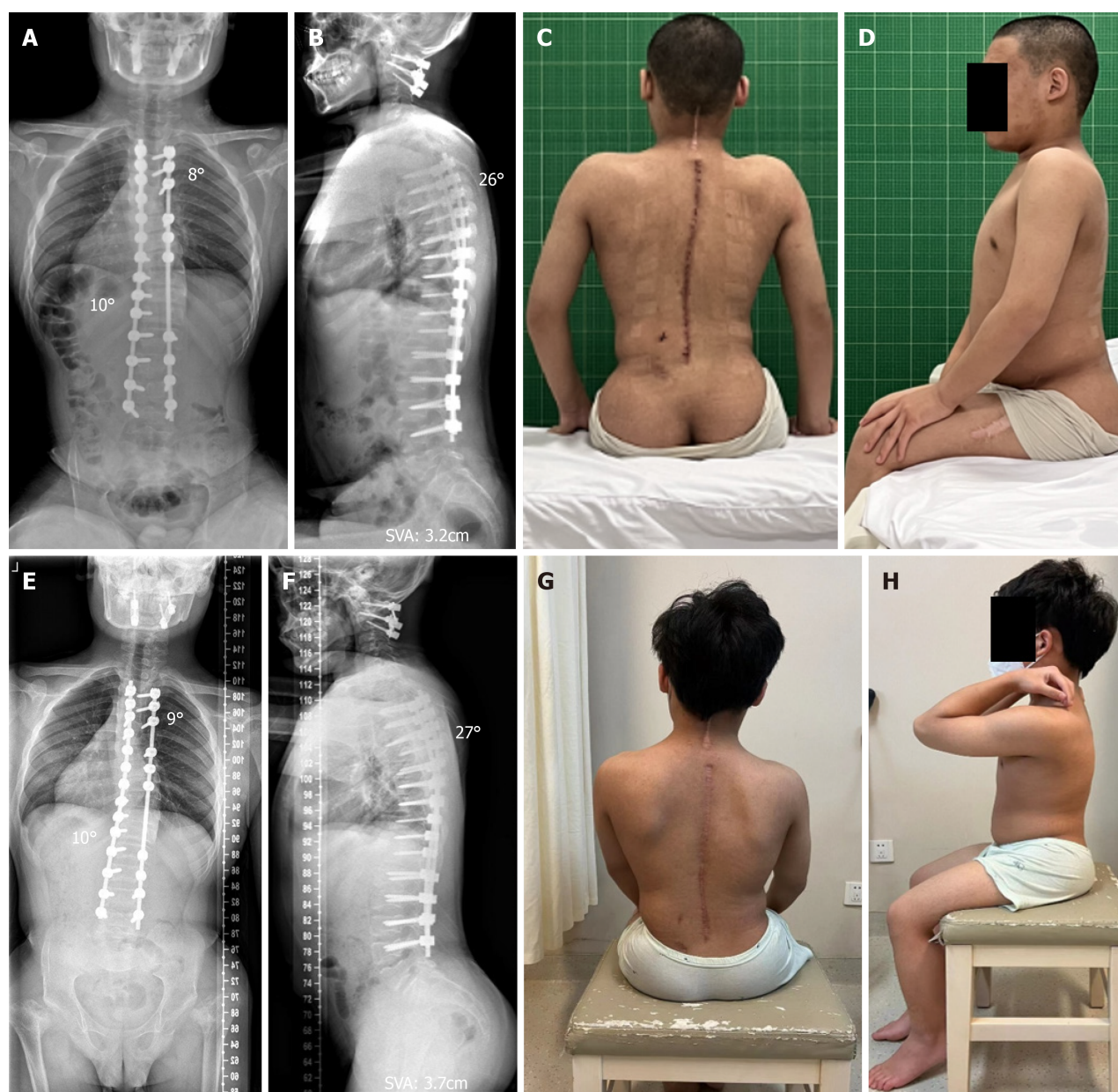

DOI: 10.5312/wjo.v14.i11.827 Copyright ©The Author(s) 2023.

Figure 6 Images and appearance at one week and two years after the operation. A: Spinal X-ray one week after operation showed that the Cobb angles of the proximal thoracic curve and main thoracic curve were 8° and 10°, respectively; B: The thoracic kyphosis was 26°, and the sagittal vertical axis (SVA) was 3.2 cm; C: Postoperative appearance from the back showed improvements in the unevenness of the back and balance of the trunk; D: Postoperative lateral appearance; E: Spinal X-ray two years after operation showed that the correction of scoliosis remained stable, with the Cobb angles of the proximal and main thoracic curves of 9° and 10°, respectively; F: The sagittal plane remained balanced with a SVA of 3.7 cm, and the thoracic kyphosis was 27°; G and H: The appearance of the back remained good.

hip joint osteoarthritis. However, our patient missed the opportunity for timely hip osteotomy surgery due to a lack of early diagnosis of SEDC. Even though the patient had severe bilateral hip joint damage, the presence of neurological damage due to atlantoaxial dysplasia makes it crucial to prioritize saving neurological function. Additionally, it was observed that the Cobb angle of scoliosis was still increasing three months after atlantoaxial decompression and fixation surgery. To avoid the potential need for more extensive surgery if scoliosis worsens, the decision was made to undergo scoliosis correction surgery before hip replacement surgery.

Among the various skeletal abnormalities associated with SEDC, atlantoaxial dysplasia is common and poses a serious threat to the patient's health. Liu *et al*[19] reported a case of SEDC complicated with atlantoaxial instability, spinal cord compression at the cranio-cervical junction, and quadriplegia. The patient underwent decompression of the cranio-cervical region and occipital-C4 fusion surgery, which improved neurological function after the operation. Serhan *et al*[20] performed upper cervical spine fusion with autogenous iliac crest bone grafting in 20 children clinically diagnosed with SEDC who were followed up for 8 years and reported that the instability of the upper cervical spine was significantly improved, and the bone graft fusion remained stable without any non-union. Miyoshi *et al*[9] analyzed seven patients with SEDC complicated with atlantoaxial subluxation who underwent reduction and fusion surgery and found that when

the diameter of the atlantoaxial spinal canal was less than 10 mm, atlantoaxial plate removal and occipital-cervical fusion were recommended. Al Kaissi *et al*[21] retrospectively analyzed 10 patients with SEDC and found that orthopedic treatment should begin with cervical spine evaluation to avoid severe neurological dysfunction or death. Multiple skeletal abnormalities were detected during the initial examination of our patient. However, atlantoaxial dysplasia exerted the greatest impact on the patient's quality of life. Therefore, atlantoaxial decompression and fixation surgery were recommended, resulting in improved muscle strength and the prevention of further spinal cord damage. From our perspective, surgery for atlantoaxial deformity should be performed promptly if atlantoaxial instability or cervical spinal cord compression is found.

Reports of successful scoliosis correction surgery in patients with SEDC are rare. Beighton *et al*[22] reported two cases of SEDC combined with scoliosis, both of which underwent posterior spinal fusion with Harrington instrumentation; however, the surgeries were unsuccessful. Winter *et al*[23] performed posterior spinal fusion with Harrington instrumentation in two patients with SEDC; during the follow-up period, one patient maintained good correction for 7 years, while the other experienced internal fixation failure due to pseudoarthrosis. Morita *et al*[7] used Luque rods to treat severe thoracolumbar kyphoscoliosis in a patient with SEDC. Although the correction was stable for 6 years postoperatively, scoliosis and kyphosis correction rates were only 10.5% and 25.9%, respectively. With the advancement of pedicle screws, posterior spinal fusion is believed to achieve a good corrective effect[24]. In this study, a high scoliosis correction rate of 84.6% was achieved through one-stage posterior spinal fusion, and there was no internal fixation failure or loss of correction during the 2-year follow-up. The high correction rate may be due to the use of a pedicle screw. In addition, the appropriate timing of treatment is also an important factor, as our patient's preoperative curve angle was 65°, which was smaller than in the five previously reported cases[7,22,23]. Furthermore, the preoperative spinal CT revealed that although the vertebral body in SEDC patients is small and flat, the cancellous bone of the pedicles developed well, suggesting that pedicle screw technology is suitable for scoliosis correction in SEDC. The selection of the upper and lower instrumented vertebrae (UIV and LIV) was also a crucial aspect of the pre-operative planning. Before surgery, the patient had balanced shoulders. The bending X-ray revealed that the proximal thoracic curve exceeded 25°, indicating the necessity for fusion[25]. Consequently, T3 was chosen as the UIV. As for the LIV, the center sacral vertical line (CSVL) passed between the pedicles of L4 in the bending X-ray. However, CSVL did not touch the pedicle of L3, so we opted to select L4 as the LIV. Our case suggests that a reasonable surgical plan, in combination with early treatment of scoliosis can achieve good results.

CONCLUSION

This is the first case report of a patient with SEDC who successfully underwent surgeries for atlantoaxial dysplasia and scoliosis. Early diagnosis of SEDC is important for providing appropriate treatment recommendations, and genetic testing is useful in confirming the diagnosis. Orthopedic evaluation of SEDC should begin with the cervical spine, as atlantoaxial dysplasia can be particularly detrimental. Early surgical intervention for hip dysplasia and scoliosis can result in favorable treatment outcomes. The use of pedicle screws may enhance the efficacy of scoliosis correction in patients with SEDC.

ACKNOWLEDGEMENTS

Thank the patient and his guardian for their participation.

FOOTNOTES

Author contributions: Cai HY collected data from medical records; Zhao JD reviewed the radiographs; Jiao Y wrote the manuscript; Huang XA provided intellectual support; Shen JX finalised the manuscript and was responsible for this; All authors reviewed the manuscript; Final approval of the manuscript has been obtained from all authors.

Supported by National Natural Science Foundation of China, No. 81974354 and No. 82230083.

Informed consent statement: Informed written consent was obtained from the patient for publication of this report and any accompanying images.

Conflict-of-interest statement: All the authors declare that the research was conducted in the absence of any commercial or financial relationships that could be construed as a potential conflict of interest.

CARE Checklist (2016) statement: The authors have read the CARE Checklist (2016), and the manuscript was prepared and revised according to the CARE Checklist (2016).

Open-Access: This article is an open-access article that was selected by an in-house editor and fully peer-reviewed by external reviewers. It is distributed in accordance with the Creative Commons Attribution NonCommercial (CC BY-NC 4.0) license, which permits others to distribute, remix, adapt, build upon this work non-commercially, and license their derivative works on different terms, provided the

original work is properly cited and the use is non-commercial. See: <https://creativecommons.org/licenses/by-nc/4.0/>

Country/Territory of origin: China

ORCID number: Yang Jiao 0000-0001-9582-1650; Jian-Xiong Shen 0000-0002-1606-4370.

S-Editor: Liu JH

L-Editor: A

P-Editor: Xu ZH

REFERENCES

- Anderson IJ, Goldberg RB, Marion RW, Upholt WB, Tsipouras P. Spondyloepiphyseal dysplasia congenita: genetic linkage to type II collagen (COL2A1). *Am J Hum Genet* 1990; **46**: 896-901 [PMID: 1971141]
- Oranges CM, Tremp M, Kaempfen A, Schaefer DJ. Spondyloepiphyseal Dysplasia Congenita in a painting of Vicente López y Portaña (1825). *J Endocrinol Invest* 2016; **39**: 717 [PMID: 26670922 DOI: 10.1007/s40618-015-0417-1]
- Nenna R, Turchetti A, Mastrogiorgio G, Midulla F. COL2A1 Gene Mutations: Mechanisms of Spondyloepiphyseal Dysplasia Congenita. *Appl Clin Genet* 2019; **12**: 235-238 [PMID: 31824186 DOI: 10.2147/TACG.S197205]
- Zhou T, Yang X, Chen Z, Zhou Y, Cao X, Zhao C, Zhao J. A novel COL2A1 mutation causing spondyloepiphyseal dysplasia congenita in a Chinese family. *J Clin Lab Anal* 2021; **35**: e23728 [PMID: 33590889 DOI: 10.1002/jcla.23728]
- Terhal PA, Nivelsstein RJ, Verver EJ, Topsakal V, van Dommelen P, Hoornaert K, Le Merrer M, Zankl A, Simon ME, Smithson SF, Marcelis C, Kerr B, Clayton-Smith J, Kinning E, Mansour S, Elmslie F, Goodwin L, van der Hout AH, Veenstra-Knol HE, Herkert JC, Lund AM, Hennekam RC, Mégarbané A, Lees MM, Wilson LC, Male A, Hurst J, Alanay Y, Annerén G, Betz RC, Bongers EM, Cormier-Daire V, Dieux A, David A, Elting MW, van den Ende J, Green A, van Hagen JM, Hertel NT, Holder-Espinasse M, den Hollander N, Homfray T, Hove HD, Price S, Raas-Rothschild A, Rohrbach M, Schroeter B, Suri M, Thompson EM, Tobias ES, Toutain A, Vreeburg M, Wakeling E, Knoers NV, Coucke P, Mortier GR. A study of the clinical and radiological features in a cohort of 93 patients with a COL2A1 mutation causing spondyloepiphyseal dysplasia congenita or a related phenotype. *Am J Med Genet A* 2015; **167A**: 461-475 [PMID: 25604898 DOI: 10.1002/ajmg.a.36922]
- Turner LM, Steffensen TS, Leroy J, Gilbert-Barnes E. Spondyloepiphyseal dysplasia congenita. *Fetal Pediatr Pathol* 2010; **29**: 57-62 [PMID: 20055564 DOI: 10.3109/15513810903266310]
- Morita M, Miyamoto K, Nishimoto H, Hosoe H, Shimizu K. Thoracolumbar kyphosing scoliosis associated with spondyloepiphyseal dysplasia congenita: a case report. *Spine J* 2005; **5**: 217-220 [PMID: 15795968 DOI: 10.1016/j.spinee.2004.08.002]
- LeDoux MS, Naftalis RC, Aronin PA. Stabilization of the cervical spine in spondyloepiphyseal dysplasia congenita. *Neurosurgery* 1991; **28**: 580-583 [PMID: 2034354 DOI: 10.1097/00006123-199104000-00016]
- Miyoshi K, Nakamura K, Haga N, Mikami Y. Surgical treatment for atlantoaxial subluxation with myelopathy in spondyloepiphyseal dysplasia congenita. *Spine (Phila Pa 1976)* 2004; **29**: E488-E491 [PMID: 15507788 DOI: 10.1097/01.brs.0000143621.37688.f3]
- Bayhan IA, Abousamra O, Rogers KJ, Bober MB, Miller F, Mackenzie WG. Valgus Hip Osteotomy in Children With Spondyloepiphyseal Dysplasia Congenita: Midterm Results. *J Pediatr Orthop* 2019; **39**: 282-288 [PMID: 31169747 DOI: 10.1097/BPO.0000000000000945]
- Spranger JW, Langer LO Jr. Spondyloepiphyseal dysplasia congenita. *Radiology* 1970; **94**: 313-322 [PMID: 5412797 DOI: 10.1148/94.2.313]
- Rauch F, Glorieux FH. Osteogenesis imperfecta. *Lancet* 2004; **363**: 1377-1385 [DOI: 10.1016/S0140-6736(04)16051-0]
- Markova T, Kenis V, Melchenko E, Alieva A, Nagornova T, Orlova A, Ogorodova N, Shchagina O, Polyakov A, Dadali E, Kutsev S. Clinical and Genetic Characteristics of Multiple Epiphyseal Dysplasia Type 4. *Genes (Basel)* 2022; **13** [PMID: 36140680 DOI: 10.3390/genes13091512]
- Pauli RM. Achondroplasia: a comprehensive clinical review. *Orphanet J Rare Dis* 2019; **14**: 1 [PMID: 30606190 DOI: 10.1186/s13023-018-0972-6]
- Barat-Houari M, Sarabay G, Gatinois V, Fabre A, Dumont B, Genevieve D, Toutou I. Mutation Update for COL2A1 Gene Variants Associated with Type II Collagenopathies. *Hum Mutat* 2016; **37**: 7-15 [PMID: 26443184 DOI: 10.1002/humu.22915]
- Silveira KC, Bonadia LC, Superti-Furga A, Bertola DR, Jorge AA, Cavalcanti DP. Six additional cases of SEDC due to the same and recurrent R989C mutation in the COL2A1 gene--the clinical and radiological follow-up. *Am J Med Genet A* 2015; **167A**: 894-901 [PMID: 25735649 DOI: 10.1002/ajmg.a.36954]
- Shetty GM, Song HR, Lee SH, Kim TY. Bilateral valgus-extension osteotomy of hip using hybrid external fixator in spondyloepiphyseal dysplasia: early results of a salvage procedure. *J Pediatr Orthop B* 2008; **17**: 21-25 [PMID: 18043373 DOI: 10.1097/BPB.0b013e3282f1035c]
- Bisht RU, Van Tassel DC, Belthor MV. Spondyloepiphyseal dysplasia congenita: Use of complementary 3D reconstruction imaging for preoperative planning. *Clin Imaging* 2022; **86**: 94-97 [PMID: 35397299 DOI: 10.1016/j.clinimag.2022.03.019]
- Liu L, Pang Q, Jiang Y, Li M, Wang O, Xia W. Novel COL2A1 mutations causing spondyloepiphyseal dysplasia congenita in three unrelated Chinese families. *Eur Spine J* 2016; **25**: 2967-2974 [PMID: 27059630 DOI: 10.1007/s00586-016-4559-4]
- Serhan Er M, Abousamra O, Rogers K, Akyol Y, Palocaren T, Takemitsu M, Campbell JW, Mackenzie WG. Upper Cervical Fusion in Children With Spondyloepiphyseal Dysplasia Congenita. *J Pediatr Orthop* 2017; **37**: 466-472 [PMID: 26683502 DOI: 10.1097/BPO.0000000000000702]
- Al Kaissi A, Ryabykh S, Pavlova OM, Ochirova P, Kenis V, Chehida FB, Ganger R, Grill F, Kircher SG. The Management of cervical spine abnormalities in children with spondyloepiphyseal dysplasia congenita: Observational study. *Medicine (Baltimore)* 2019; **98**: e13780 [PMID: 30608389 DOI: 10.1097/MD.00000000000013780]
- Beighton P, Kozlowski K. Spondylo-epi-metaphyseal dysplasia with joint laxity and severe, progressive kyphoscoliosis. *Skeletal Radiol* 1980; **5**: 205-212 [PMID: 7209574 DOI: 10.1007/BF00580591]
- Winter RB, Bloom BA. Spine deformity in spondyloepimetaphyseal dysplasia. *J Pediatr Orthop* 1990; **10**: 535-539 [PMID: 2358495 DOI: 10.1007/s00131-001-0001-0]

10.1097/01241398-199011000-00020]

- 24 **Buell TJ**, Chen CJ, Nguyen JH, Christiansen PA, Murthy SG, Buchholz AL, Yen CP, Shaffrey ME, Shaffrey CI, Smith JS. Surgical correction of severe adult lumbar scoliosis (major curves $\geq 75^\circ$): retrospective analysis with minimum 2-year follow-up. *J Neurosurg Spine* 2019; 1-14 [PMID: 31226681 DOI: 10.3171/2019.3.SPINE1966]
- 25 **Lenke LG**, Betz RR, Harms J, Bridwell KH, Clements DH, Lowe TG, Blanke K. Adolescent idiopathic scoliosis: a new classification to determine extent of spinal arthrodesis. *J Bone Joint Surg Am* 2001; **83**: 1169-1181 [PMID: 11507125 DOI: 10.2106/00004623-200108000-00006]



Published by **Baishideng Publishing Group Inc**
7041 Koll Center Parkway, Suite 160, Pleasanton, CA 94566, USA

Telephone: +1-925-3991568

E-mail: bpgoffice@wjgnet.com

Help Desk: <https://www.f6publishing.com/helpdesk>

<https://www.wjgnet.com>

