

World Journal of *Transplantation*

World J Transplant 2020 November 28; 10(11): 291-371



EDITORIAL

- 291 Torque teno virus in liver diseases and after liver transplantation
Mrzljak A, Vilibic-Cavlek T

OPINION REVIEW

- 297 Lenvatinib as first-line therapy for recurrent hepatocellular carcinoma after liver transplantation: Is the current evidence applicable to these patients?
Piñero F, Thompson M, Marín JJ, Silva M

REVIEW

- 307 Donor-specific cell-free DNA as a biomarker in liver transplantation: A review
McClure T, Goh SK, Cox D, Muralidharan V, Dobrovic A, Testro AG

MINIREVIEWS

- 320 Obstetrical and gynecologic challenges in the liver transplant patient
Ziogas IA, Hayat MH, Tsoulfas G
- 330 Extracellular vesicles as mediators of alloimmunity and their therapeutic potential in liver transplantation
Masteridis S, Martinez-Llordella M, Sanchez-Fueyo A

ORIGINAL ARTICLE**Case Control Study**

- 345 Intraoperative thromboelastography as a tool to predict postoperative thrombosis during liver transplantation
De Pietri L, Montalti R, Bolondi G, Serra V, Di Benedetto F

Retrospective Cohort Study

- 356 Exploring the safety and efficacy of adding ketoconazole to tacrolimus in pediatric renal transplant immunosuppression
Méndez S, Ramay BM, Aguilar-González A, Lou-Meda R

CASE REPORT

- 365 COVID-19 infection in a kidney transplant recipient – special emphasis on pharmacokinetic interactions: A case report
Oguz EG, Atilgan KG, Cimen SG, Sahin H, Selen T, Ebinc FA, Cimen S, Ayli MD

ABOUT COVER

Editorial board member of *World Journal of Transplantation*, Dr. Volkan Ince is a Distinguished Associate Professor of General Surgery at the Liver Transplantation Institute of Inonu University (Malatya, Turkey). Having received his Bachelor's degree from Gazi University in 2005, Dr. Ince completed his training in general surgery at Inonu University in 2012. Since 2013, he has practiced in the Department of General Surgery, Liver Transplantation Institute of Inonu University, where over 250 liver transplantations are performed per year, mostly from live donors and totaling nearly 3000 liver transplantations to date. He is a Board Certified Surgeon in General Surgery and Transplant Surgery. His clinical and scientific career pursuits have helped to advance the fields of living donation, liver transplantation, hepatocellular carcinoma, secondary liver tumors, acute liver failure, artificial liver support devices, and intensive care. (L-Editor: Filipodia)

AIMS AND SCOPE

The primary aim of *World Journal of Transplantation* (WJT, *World J Transplant*) is to provide scholars and readers from various fields of transplantation with a platform to publish high-quality basic and clinical research articles and communicate their research findings online.

WJT mainly publishes articles reporting research results obtained in the field of transplantation and covering a wide range of topics including bone transplantation, brain tissue transplantation, corneal transplantation, descemet stripping endothelial keratoplasty, fetal tissue transplantation, heart transplantation, kidney transplantation, liver transplantation, lung transplantation, pancreas transplantation, skin transplantation, etc..

INDEXING/ABSTRACTING

The WJT is now abstracted and indexed in PubMed, PubMed Central, China National Knowledge Infrastructure (CNKI), and Superstar Journals Database.

RESPONSIBLE EDITORS FOR THIS ISSUE

Production Editor: Li-Li Wang; Production Department Director: Yun-Xiaojian Wu; Editorial Office Director: Jia-Ping Yan.

NAME OF JOURNAL

World Journal of Transplantation

ISSN

ISSN 2220-3230 (online)

LAUNCH DATE

December 24, 2011

FREQUENCY

Monthly

EDITORS-IN-CHIEF

Maurizio Salvadori, Sami Akbulut, Vassilios Papalois

EDITORIAL BOARD MEMBERS

<https://www.wjgnet.com/2220-3230/editorialboard.htm>

PUBLICATION DATE

November 28, 2020

COPYRIGHT

© 2020 Baishideng Publishing Group Inc

INSTRUCTIONS TO AUTHORS

<https://www.wjgnet.com/bpg/gerinfo/204>

GUIDELINES FOR ETHICS DOCUMENTS

<https://www.wjgnet.com/bpg/GerInfo/287>

GUIDELINES FOR NON-NATIVE SPEAKERS OF ENGLISH

<https://www.wjgnet.com/bpg/gerinfo/240>

PUBLICATION ETHICS

<https://www.wjgnet.com/bpg/GerInfo/288>

PUBLICATION MISCONDUCT

<https://www.wjgnet.com/bpg/gerinfo/208>

ARTICLE PROCESSING CHARGE

<https://www.wjgnet.com/bpg/gerinfo/242>

STEPS FOR SUBMITTING MANUSCRIPTS

<https://www.wjgnet.com/bpg/GerInfo/239>

ONLINE SUBMISSION

<https://www.f6publishing.com>



Lenvatinib as first-line therapy for recurrent hepatocellular carcinoma after liver transplantation: Is the current evidence applicable to these patients?

Federico Piñero, Marcos Thompson, Juan Ignacio Marín, Marcelo Silva

ORCID number: Federico Piñero 0000-0002-9528-2279; Marcos Thompson 0000-0002-3815-4967; Juan Ignacio Marín 0000-0001-6954-8910; Marcelo Silva 0000-0002-2287-7351.

Author contributions: All authors contributed equally to this paper in conception and design of the study, literature review, drafting, critical revision and editing. All authors have approved the final version.

Conflict-of-interest statement:

Piñero F has received Advisory Board and speaker honoraria and he is a consultant for RAFFO, BAYER Cono Sur and BAYER Andina; research grants from the Argentinean National Institute of Cancer (INC ID-190), Argentinean National Ministry of Science and Technology Development (PICT 2017, FONCYT) and from the Latin American Liver Research Educational and Awareness Network (LALREAN). Marín J has received Advisory Board and speaker honoraria from BAYER and GILEAD. Silva M has received speaker honoraria and is a consultant for Abvie, Gador, Bristol-Myers Squibb, Merck, BAYER and has received research grants from the Argentinean

Federico Piñero, Hepatology and Liver Transplant Unit, Hospital Universitario Austral, Buenos Aires B1629HJ, Argentina

Federico Piñero, Marcos Thompson, Marcelo Silva, Hospital Universitario Austral, Facultad de Ciencias Biomédicas, Universidad Austral, Buenos Aires B1629HJ, Argentina

Federico Piñero, Marcelo Silva, Latin American Liver Research Educational and Awareness Network (LALREAN), Buenos Aires B1629HJ, Argentina

Juan Ignacio Marín, Hepatology and Liver Transplantation Unit, Hospital Pablo Tobón Uribe, Medellín 240, Colombia

Corresponding author: Federico Piñero, MD, MSc, Academic Research, Doctor, Hepatology and Liver Transplant Unit, Hospital Universitario Austral, Av. Presidente Perón 1500, Pilar, Buenos Aires B1629HJ, Argentina. fpinero@cas.austral.edu.ar

Abstract

Liver transplantation (LT) is one of the leading curative therapies for hepatocellular carcinoma (HCC). Despite recent optimization of transplant selection criteria, including alpha-feto protein, HCC recurrence after LT is still the leading cause of death in these patients. During the last decades, effective systemic treatments for HCC, including tyrosine kinase inhibitors and immunotherapy, have been approved. We describe the clinical scenario of a patient with recurrence of HCC five years after LT, who received lenvatinib as first-line systemic therapy to introduce systemic treatment options in this clinical setting. In this opinion review, we detail first and second-line systemic treatment options, focusing on those feasible for patients with recurrent HCC after LT. Several trials have evaluated new drugs to treat HCC patients in first and second-line therapy, but patients with recurrent HCC after LT have been excluded from these trials. Consequently, most of the evidence comes from observational retrospective studies. Whether tyrosine kinase inhibitors will remain the primary therapeutic approach in these patients, due to a relative contraindication for immunotherapy, may be clarified in the near future.

Key Words: Liver transplantation; Recurrence; Systemic therapies; Hepatocellular carcinoma

National Institute of Cancer (INCA ID-190), and the Argentinean National Ministry of Science and Technology Development (PICT 2017, FONCYT).

Open-Access: This article is an open-access article that was selected by an in-house editor and fully peer-reviewed by external reviewers. It is distributed in accordance with the Creative Commons Attribution NonCommercial (CC BY-NC 4.0) license, which permits others to distribute, remix, adapt, build upon this work non-commercially, and license their derivative works on different terms, provided the original work is properly cited and the use is non-commercial. See: <http://creativecommons.org/licenses/by-nc/4.0/>

Manuscript source: Invited manuscript

Specialty type: Transplantation

Country/Territory of origin: Argentina

Peer-review report's scientific quality classification

Grade A (Excellent): 0
Grade B (Very good): 0
Grade C (Good): C, C
Grade D (Fair): 0
Grade E (Poor): 0

Received: May 18, 2020

Peer-review started: May 18, 2020

First decision: June 3, 2020

Revised: June 9, 2020

Accepted: September 22, 2020

Article in press: September 22, 2020

Published online: November 28, 2020

P-Reviewer: Jiménez Pérez M, Sun HC

S-Editor: Zhang L

L-Editor: Webster JR

P-Editor: Wang LL



©The Author(s) 2020. Published by Baishideng Publishing Group Inc. All rights reserved.

Core Tip: Post-transplant hepatocellular carcinoma (HCC) recurrence is a significant negative predictor of survival. There is no consensus on the treatment of recurrence. If possible, resection should be attempted. The use of systemic chemotherapy after transplant is limited to small retrospective cohort studies. Immunotherapy with checkpoint inhibitors in the post-transplant setting is challenging due to the potentially increased risk of allograft rejection. This opinion review illustrates a late post-transplant HCC recurrence treated with lenvatinib, with good tolerance and overall survival after lung and adrenal metastasis resections in a patient previously intolerant to sorafenib.

Citation: Piñero F, Thompson M, Marín JJ, Silva M. Lenvatinib as first-line therapy for recurrent hepatocellular carcinoma after liver transplantation: Is the current evidence applicable to these patients? *World J Transplant* 2020; 10(11): 297-306

URL: <https://www.wjgnet.com/2220-3230/full/v10/i11/297.htm>

DOI: <https://dx.doi.org/10.5500/wjt.v10.i11.297>

INTRODUCTION

Hepatocellular carcinoma (HCC) recurrence is a dramatic event with a dismal prognosis after liver transplantation (LT)^[1]. Despite recent optimization of LT selection criteria, HCC recurrence still develops in approximately 8%-20% of these patients^[1,2], being the most frequent cause of death among LT HCC patients^[3-6].

Although transplant consensus recommends surveillance for recurrent HCC after LT^[7,8], its prompt diagnosis after LT has not been associated with improved survival or reduced cancer-related mortality. This scenario is probably related to the lack of curative treatments in these patients.

Moreover, recurrence occurring during the first 2 years after transplant has been associated with even worse post-recurrence survival (PRS)^[6,9-11]. Early recurrences may represent an aggressive HCC with worse biological behavior after transplantation.

The cost-effectiveness of surveillance for recurrent HCC remains uncertain. Several groups have proposed risk-based surveillance. The RETREAT score incorporates three variables in its model: Explant tumor burden, microvascular invasion, and α -fetoprotein levels determine whether HCC surveillance after LT is warranted and identifies patients who may benefit from future adjuvant therapies^[12,13].

To date, it is unknown whether early recurrences are associated with a continuum of metastatic disease, not adequately assessed or unknown before LT, or with aggressive biological behavior. Indeed, early recurrences have not been linked to any known associated pre-LT or explant-based risk variable^[14,15] and may have completely different oncogenic mutations or activated pathways than the original location^[16].

On the other hand, there is no efficient or specific treatment for HCC recurrence. Indeed, heterogeneous data have been published, including locoregional therapies, liver resection, endovascular and systemic therapies^[17]. The efficacy of each therapy for post-LT recurrence is not well defined, and most of the evidence comes from retrospective uncontrolled published data. Despite the fact that some authors have proposed locoregional approaches, even in the setting of extrahepatic metastasis^[11], whether these therapies or in combination with systemic treatment are effective is still uncertain^[18]. Indeed, most of these patients have been excluded from randomized controlled trials (RCTs) assessing the efficacy of systemic therapies. However, recurrent HCC is an excellent opportunity to address and evaluate *precision oncology* as tumor pathology is available at explant analysis and with metastatic tumor recurrence. Consequently, targeted therapies may be the future in these patients^[19,20].

CASE PRESENTATION

We describe the clinical scenario of a real-world patient with recurrence of HCC five years after LT, who received lenvatinib as first-line systemic therapy to introduce

systemic treatment options in this clinical setting. A non-cirrhotic male patient with chronic hepatitis C infection with sustained viral response after treatment with Peg-Interferon and ribavirin, developed a large HCC of 8 cm in diameter during 2011. He underwent a right lobe hepatectomy and was enrolled in a double-blind RCT evaluating the effect of adjuvant therapy with sorafenib over placebo^[21]. He developed intolerance to adjuvant therapy (unknown arm). Eighteen months later, a multinodular recurrent HCC was diagnosed with two liver nodules smaller than 2 cm, both treated with radiofrequency ablation. Ten months later, another single intrahepatic HCC recurrence was observed, and a second ablation therapy was performed, achieving a complete response. However, a year later, he presented with two new intrahepatic recurrences smaller than 2 cm; thus, liver transplantation was proposed after excluding vascular or extrahepatic disease, and without any tumor progression during a waitlist observation period of 6 mo. Liver transplantation was performed in September 2013 (at the age of 66). There were two nodules at explant pathology, one nodule with complete necrosis and the other was a well-differentiated HCC nodule 6 mm in diameter without microvascular invasion.

The patient was followed with biannual computed tomography scans and serum alpha-feto protein (AFP) evaluation and received immunosuppressive treatment with tacrolimus. Five years after LT, a single pulmonary nodule was observed, and video-assisted thoracoscopic surgery was performed. A lung HCC metastasis was histologically confirmed with complete resection. He was offered sorafenib, but he refused due to prior intolerance. No other metastatic sites were observed, and a strict follow-up was proposed. Immunosuppression continued with tacrolimus monotherapy with blood trough levels between 3-4 ng/mL. Ten months after pulmonary resection, a small tumor was observed near the left suprarenal gland (Figure 1), which was resected and HCC was confirmed by pathology examination. He started lenvatinib 12 mg/day on May 20th 2019, as tumor bleeding was observed during adrenal gland resection. The patient showed adequate tolerance without any significant adverse events, and there was no need for tacrolimus dose adjustments. Only high blood pressure was observed, which was well controlled with amlodipine 5 mg/day. The patient is still receiving lenvatinib (September 14, 2020).

SYSTEMIC TREATMENT FOR RECURRENT HEPATOCELLULAR CARCINOMA: WHEN, HOW AND TO WHOM?

During the last decade, enormous improvement in the treatment of advanced HCC has been achieved, with unthinkable survival rates years ago (Figure 2)^[22]. Sorafenib, a tyrosine multikinase inhibitor was the first drug to show a survival benefit over placebo (SHARP and Asia-Pacific trials)^[23,24]. High serum AFP values (> 200 ng/mL), macroscopic vascular invasion, and a low neutrophil/leukocyte ratio are baseline variables associated with poor prognosis in these patients, but even in these subgroups, sorafenib showed a survival benefit *vs* placebo^[25].

In several retrospective cohort studies, sorafenib has shown a heterogeneous effect on PRS^[18]. In some series, treatment effects were assessed without a control group or adjustment for prognostic baseline variables. Whether the same prognostic factors in the non-transplant setting apply to the post-LT setting, such as hepatitis C, no-extrahepatic disease or a low neutrophil to lymphocyte ratio^[25], is unknown. Nevertheless, these patients lead with other prognostic issues that may confound or modify each treatment effect.

Firstly, performance status may be better or even worse after LT than in the non-transplant setting. This depends on LT complications, over-immunosuppression, and opportunistic infections. In this regard, retrospective cohort studies reporting sorafenib after LT have not entirely addressed liver function and performance status at HCC recurrence as prognostic variables^[6,9-11]. Nevertheless, poor nutritional status has been suggested to be a surrogate marker of shorter PRS^[26].

Secondly, time to recurrence (TTR) is thought to be an independent prognostic factor that may modify the treatment effect. Indeed, in several retrospective cohort studies, early recurrences (during the first year after LT) have been associated with poorer PRS^[6,9-11]. The problem with TTP in the context of LT is that it has been reported with different information and selection bias, as there is no standardized surveillance policy for HCC recurrence. Besides, the diagnosis of HCC recurrence either with imaging alone or with tumor biopsy confirmation has not been homogeneously reported. Despite these methodological issues, it seems that in the post-LT setting, TTR correlates with PRS^[6,9-11].

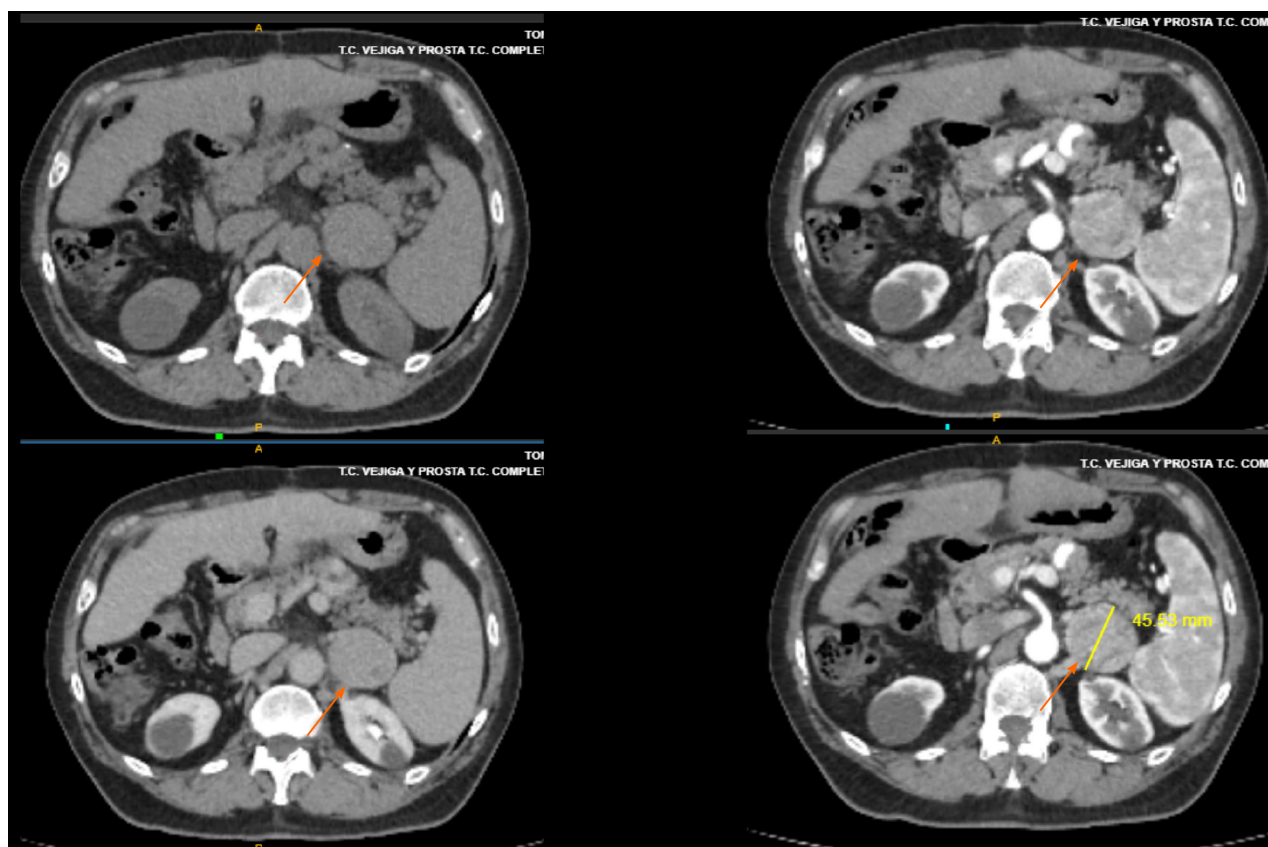

Figure 1 Metastatic site of hepatocellular recurrence after liver transplantation in a patient who received lenvatinib.

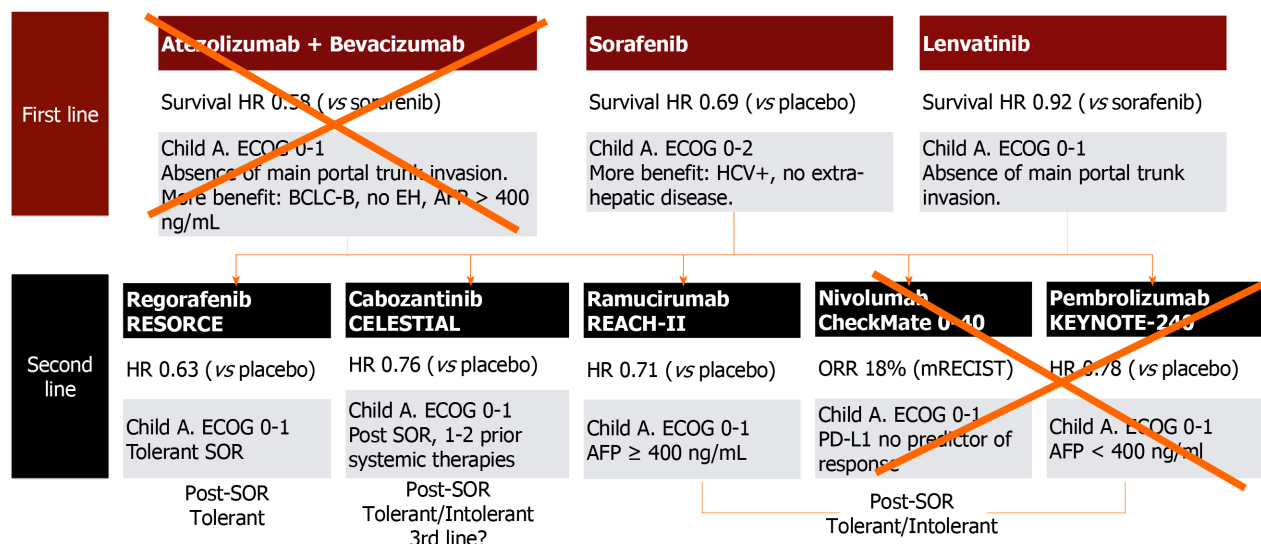

Figure 2 First- and second-line therapies for advanced hepatocellular carcinoma that may be applicable in the post-liver transplantation setting.

Other prognostic variables have been reported at the time of HCC recurrence following LT. Tumor location and serum AFP value at recurrence have been associated with PRS^[9-11,27,28]. Multi-organ sites at recurrence or bone metastasis have been associated with poorer PRS in some studies^[9,10,27], but not in others^[6]. Serum AFP values at HCC recurrence diagnosis were also reported to be associated with PRS. Although Harimoto *et al*^[28] did not report the adjusted effect in a multivariable model^[28], Sapisochin *et al*^[11] reported that AFP values higher than 100 ng/mL were independently associated with higher rate of death after recurrence^[11].

Finally, these prognostic factors should adjust the treatment effect associated with

reported therapies for post-transplant HCC recurrence. Adjusted effects were reported in some studies, but not in all, particularly considering TTR as the most critical confounder factor or effect modifier^[9-11,27,28]. Moreover, in most available observational studies, the treatment was not allocated randomly, and baseline prognostic factors should have adjusted the effect on PRS. None of these studies have addressed this issue, not even with propensity score matching analysis^[29].

Table 1 describes studies reporting the effect of sorafenib in recurrent HCC after LT. Long PRS has been reported, with significant confounding effects regarding TTR^[30]. Indeed, early recurrent HCC may not have the expected PRS as those with longer TTR. Whether this represents a selection bias or better tumor behavior is uncertain.

Hepatitis C, absence of extrahepatic disease, and low neutrophil/lymphocyte ratio (< 3) have been linked to predictive factors of better outcomes with sorafenib^[25]. Although dermatological events during the first 60 d of treatment were associated with better overall survival (OS) in the non-LT setting, this must be confirmed in post-LT patients^[31]. Better PRS predictive factors after treatment with sorafenib are also lacking in the post-LT setting.

The REFLECT phase III, open-label RCT, showed non-inferior survival of lenvatinib (8 mg/day if < 60 kg or 12 mg/day if > 60 kg) *vs* sorafenib^[32]. This tyrosine kinase inhibitor blocks VEGF as well as FGF and PDGF pathways. In this trial, eligibility criteria excluded patients with main portal trunk tumor invasion and those with $> 50\%$ of total liver volume involvement^[32,33]. Median survival was 13.6 mo with lenvatinib *vs* 12.3 mo with sorafenib [HR: 0.92 (CI: 0.79-1.06)]^[32]. TTP, as well as higher rates of partial response and objective response rates were observed with lenvatinib. Higher rates of severe adverse events were observed in the lenvatinib arm (57% *vs* 49%), mainly hypertension, hypothyroidism, and proteinuria.

The REFLECT trial modified the future therapeutic options in patients with advanced HCC. It remains unclear which subgroup of patients will obtain benefits by being treated with lenvatinib or sorafenib. Indeed, similar prognostic and predictive variables for lenvatinib have recently been published^[34,35].

Unfortunately, there are no reported data regarding lenvatinib in the post-LT setting. To date, this is the first reported case treated with lenvatinib, at least in the non-Asian population. Our patient reported similar adverse events to those originally reported in the REFLECT trial, with initial hypertension during the first weeks of therapy and hypothyroidism presenting at week 4 of treatment and 13-mo therapy. There were no severe events, tolerance was appropriate and we did not observe liver function test abnormalities. In addition, blood tacrolimus levels were stable during the entire follow-up period. Although in this particular case, the real benefit on post-recurrence survival of lenvatinib *vs* surgical resection is still uncertain, and prognosis might have been associated with a more extended TTR presentation.

Three potential scenarios can develop during first-line systemic treatment, which determines the subsequent patient's management: (1) Tolerance or intolerance; (2) Radiological progression; and (3) Symptomatic progression^[22]. In HCC recurrence after LT, higher discontinuation rates and lower tolerance were reported with sorafenib (**Table 1**). However, this figure was not reported in a recently published study of sequential systemic therapy with sorafenib-regorafenib in the post-LT setting^[36]. Whether adverse events are higher in the post-LT setting with lenvatinib is unknown.

More recently, immunotherapy has evolved as a potential first-line systemic option. Nivolumab was tested against sorafenib in the first-line setting (Check-Mate 459 study; NCT02576509) and failed in both co-primary endpoints. Another phase III, open-label, randomized trial evaluating atezolizumab, another immune-checkpoint inhibitor, with bevacizumab, an anti-VEGF monoclonal antibody, was superior to sorafenib in both co-primary endpoints of OS and progression free survival (PFS)^[37]. Nevertheless, this therapy may not be applicable for post-LT patients as a higher risk of graft rejection has been reported^[38,39] (**Figure 2**).

Currently, regorafenib^[40], cabozantinib (CELESTIAL phase III RCT)^[41] and ramucirumab (REACH I and REACH II phase III RCTs)^[42] have demonstrated second-line efficacy. Neither pembrolizumab nor nivolumab, immune-checkpoint inhibitors, are recommended in the post-LT setting as previously mentioned^[43,44]. The RESORCE phase III RCT included patients with advanced HCC who were tolerant and progressed under sorafenib^[40]. The median OS was 10.6 mo (CI: 9.1-12.1) for regorafenib and 7.8 mo (CI: 6.3-8.8) for placebo, with a HR of 0.62 (95% CI: 0.50-0.79)^[40]. Likewise, regorafenib was beneficial for TTP^[40]. Overall, 93% of the patients receiving regorafenib developed AEs (*i.e.*, high blood pressure, fatigue, diarrhea and hand-foot skin reaction), 46% grade III, and 4% grade IV, with drug discontinuation due to intolerance in 10% of the patients^[40].

There is no reported data regarding the safety and efficacy of these second line

Table 1 Studies reporting the effect and safety of sorafenib after liver transplantation for recurrent hepatocellular carcinoma

Ref.	Design	Population	SOR/BSC	mTOR	SOR duration(mo)	Adverse events with SOR	PRS with SOR (mo)
Bhoori <i>et al</i> ^[16]	Case report	Single patient with HCC recurrence	1 (1/-)	1/1	4	HFS	8
Yoon <i>et al</i> ^[47]	Retrospective cohort	HCC-R with SOR median TTR (12.3 mo)	13 (13/-)	1/13	2.4	HFS	5.4
Kim <i>et al</i> ^[48]	Retrospective cohort	HCC-R with SOR	9 (9/-)	7/9	2.8	-	-
Staufer <i>et al</i> ^[49]	Retrospective cohort	HCC-R with SOR	20 (13/7)	9/18	5.5	Grade 3-4 92%. Diarrhea 77% Discontinuation	19
Gomez-Martin <i>et al</i> ^[50]	Retrospective cohort	HCC-R with SOR + mTOR median TTR (22.6 mo)	31 (31/-)	31/31	-	Diarrhea	19
Weinmann <i>et al</i> ^[51]	Retrospective cohort	HCC-R with SOR median TTR (37.5 mo)	11 (11/-)	9/11	8.9	Diarrhea	20
Vitale <i>et al</i> ^[52]	Retrospective cohort	HCC-R with SOR median TTR (7 mo)	27 (10/-)	10/27	10	Diarrhea 30%, Discontinuation	18
Zavaglia <i>et al</i> ^[53]	Retrospective cohort	HCC-R with SOR	11 (11/-)	7/11	2.2	Fatigue	5
Waghray <i>et al</i> ^[54]	Retrospective cohort	HCC-R	34 (17/17)	10/34	10.2	Diarrhea	7
Sposito <i>et al</i> ^[30]	Retrospective cohort	HCC-R with SOR	39 (15/24)	7/39	6.9	HFS	10.6 <i>vs</i> 2.2 median TTR 20.6 <i>vs</i> 15.5 mo
Alsina <i>et al</i> ^[55]	Retrospective cohort	HCC-R with/without SOR	22 (9/13)		10.2	Rash	42 <i>vs</i> 16 since LT

PRS: Post-recurrence survival; HCC: Hepatocellular carcinoma; TTR: Time to recurrence; LT: Liver transplantation; HFS: Hemifacial spasm.

therapies in patients with recurrent HCC after LT except for regorafenib^[36]. Iavarone *et al*^[36] reported the safety and outcomes of 28 patients treated with sequential systemic sorafenib-regorafenib after LT. Almost all patients developed adverse events, with 43% being severe events and 68% needing dose reductions^[36]. The most common grade 3/4 adverse events were fatigue and hand-foot skin reaction. Interaction between CYP3A4 metabolism was reported with higher plasma levels of immunosuppressive drugs. The median regorafenib duration of treatment was 6.5 mo, with a median survival after regorafenib therapy of 12.9 mo and was 38.4 mo after sorafenib-regorafenib sequential treatment. This latter outcome is longer than previously reported in a retrospective analysis from the RESORCE trial^[45]. However, it should be noted that these post-LT outcomes were assessed in a population with a better prognosis compared to patients with early recurrence. Indeed, the median TTR in that study was 26.4 mo^[36].

Finally, neither neo-adjuvant nor adjuvant therapies have decreased the incidence of HCC recurrence following LT^[46]. Whether sorafenib or other systemic therapy may be effective as adjuvant post-LT therapy is uncertain^[47-55]. In the non-transplant setting, the STORM trial has not shown the benefit of sorafenib in decreasing the risk of HCC recurrence^[21]; other trials evaluating immunotherapy in this setting are ongoing.

CONCLUSION

Recurrent HCC after LT has been associated with a dismal prognosis. Particularly in patients with recurrences during the first year after LT. Attempts have been made with radical therapies, some of them associated with better PRS. However, evidence supporting such radical therapies is low to very low quality. This is similar to the reported outcomes with systemic therapies.

Moreover, there are no appropriate adjustment treatment effects with other prognostic variables, such as TTR. Whether more efficient therapies are yet to be identified and applied to these patients remains unknown. In this scenario, surveillance for HCC recurrence is still controversial due to a lack of reduction in

mortality rates. However, after LT, surveillance for recurrence is demanded from a social point of view, triggering areas of improvement in the LT selection processes.

REFERENCES

- 1 **Toso C**, Mentha G, Majno P. Liver transplantation for hepatocellular carcinoma: five steps to prevent recurrence. *Am J Transplant* 2011; **11**: 2031-2035 [PMID: [21831154](#) DOI: [10.1111/j.1600-6143.2011.03689.x](#)]
- 2 **Piñero F**, Carrihlo FJ, Silva MO. Predictive models for recurrence risk of hepatocellular carcinoma after liver transplantation: Still an unmet need. *Liver Int* 2017; **37**: 648-650 [PMID: [28453922](#) DOI: [10.1111/Liv.13417](#)]
- 3 **Piñero F**, Tisi Baña M, de Ataide EC, Hoyos Duque S, Marciano S, Varón A, Anders M, Zerega A, Menéndez J, Zapata R, Muñoz L, Padilla Machaca M, Soza A, McCormack L, Poniachik J, Podestá LG, Gadano A, Boin IS, Duvoux C, Silva M; Latin American Liver Research; Education and Awareness Network (LALREAN). Liver transplantation for hepatocellular carcinoma: evaluation of the alpha-fetoprotein model in a multicenter cohort from Latin America. *Liver Int* 2016; **36**: 1657-1667 [PMID: [27169841](#) DOI: [10.1111/Liv.13159](#)]
- 4 **Duvoux C**, Roudot-Thoraval F, Decaens T, Pessione F, Badran H, Piardi T, Francoz C, Compagnon P, Vanlemmens C, Dumortier J, Dharancy S, Gugenheim J, Bernard PH, Adam R, Radenne S, Muscari F, Conti F, Hardwigen J, Pageaux GP, Chazouillères O, Salame E, Hilleret MN, Lebray P, Aberger A, Debette-Gratien M, Kluger MD, Mallat A, Azoulay D, Cherqui D; Liver Transplantation French Study Group. Liver transplantation for hepatocellular carcinoma: a model including α -fetoprotein improves the performance of Milan criteria. *Gastroenterology* 2012; **143**: 986-994. quiz e14-15 [PMID: [22750200](#) DOI: [10.1053/j.gastro.2012.05.052](#)]
- 5 **Mazzaferro V**, Sposito C, Zhou J, Pinna AD, De Carlis L, Fan J, Cescon M, Di Sandro S, Yi-Feng H, Lauterio A, Bongini M, Cucchetti A. Metroticket 2.0 Model for Analysis of Competing Risks of Death After Liver Transplantation for Hepatocellular Carcinoma. *Gastroenterology* 2018; **154**: 128-139 [PMID: [28989060](#) DOI: [10.1053/j.gastro.2017.09.025](#)]
- 6 **Toso C**, Cader S, Mentha-Dugerdil A, Meeberg G, Majno P, Morard I, Giostra E, Berney T, Morel P, Mentha G, Kneteman NM. Factors predicting survival after post-transplant hepatocellular carcinoma recurrence. *J Hepatobiliary Pancreat Sci* 2013; **20**: 342-347 [PMID: [22710887](#) DOI: [10.1007/s00534-012-0528-4](#)]
- 7 **Kneteman N**, Livraghi T, Madoff D, de Santibañez E, Kew M. Tools for monitoring patients with hepatocellular carcinoma on the waiting list and after liver transplantation. *Liver Transpl* 2011; **17** Suppl 2: S117-S127 [PMID: [21584926](#) DOI: [10.1002/Lt.22334](#)]
- 8 **Geissler EK**, Schnitzbauer AA, Zülke C, Lamby PE, Proneth A, Duvoux C, Burra P, Jauch KW, Rentsch M, Ganten TM, Schmidt J, Settmacher U, Heise M, Rossi G, Cillo U, Kneteman N, Adam R, van Hoek B, Bachellier P, Wolf P, Rostaing L, Bechstein WO, Rizell M, Powell J, Hidalgo E, Gugenheim J, Wolters H, Brockmann J, Roy A, Mutzbauer I, Schlitt A, Beckebaum S, Graeb C, Nadalin S, Valente U, Turrión VS, Jamieson N, Scholz T, Colledan M, Fändrich F, Becker T, Söderdahl G, Chazouillères O, Mäkitalo H, Pageaux GP, Steininger R, Soliman T, de Jong KP, Pirenne J, Margreiter R, Pratschke J, Pinna AD, Hauss J, Schreiber S, Strasser S, Klempnauer J, Troisi RI, Bhoori S, Lerut J, Bilbao I, Klein CG, Königsrainer A, Mirza DF, Otto G, Mazzaferro V, Neuhaus P, Schlitt HJ. Sirolimus Use in Liver Transplant Recipients With Hepatocellular Carcinoma: A Randomized, Multicenter, Open-Label Phase 3 Trial. *Transplantation* 2016; **100**: 116-125 [PMID: [26555945](#) DOI: [10.1097/TP.0000000000000965](#)]
- 9 **Roayaie S**, Schwartz JD, Sung MW, Emre SH, Miller CM, Gondolesi GE, Krieger NR, Schwartz ME. Recurrence of hepatocellular carcinoma after liver transplant: patterns and prognosis. *Liver Transpl* 2004; **10**: 534-540 [PMID: [15048797](#) DOI: [10.1002/Lt.20128](#)]
- 10 **Roh Y-N**, David Kwon CH, Song S, Shin M, Man Kim J, Kim S, Joh J-W, Lee S-K. The prognosis and treatment outcomes of patients with recurrent hepatocellular carcinoma after liver transplantation. *Clin Transplant* 2013; **28**: 141-7 [PMID: [24372624](#) DOI: [10.1111/ctr.12286](#)]
- 11 **Sapisochin G**, Goldaracena N, Astete S, Laurence JM, Davidson D, Rafael E, Castells L, Sandroussi C, Bilbao I, Dopazo C, Grant DR, Lázaro JL, Caralt M, Ghanekar A, McGilvray ID, Lilly L, Catral MS, Selzner M, Charco R, Greig PD. Benefit of Treating Hepatocellular Carcinoma Recurrence after Liver Transplantation and Analysis of Prognostic Factors for Survival in a Large Euro-American Series. *Ann Surg Oncol* 2015; **22**: 2286-2294 [PMID: [25472651](#) DOI: [10.1245/s10434-014-4273-6](#)]
- 12 **Mehra N**, Heimbach J, Harnois DM, Sapisochin G, Dodge JL, Lee D, Burns JM, Sanchez W, Greig PD, Grant DR, Roberts JP, Yao FY. Validation of a Risk Estimation of Tumor Recurrence After Transplant (RETREAT) Score for Hepatocellular Carcinoma Recurrence After Liver Transplant. *JAMA Oncol* 2017; **3**: 493-500 [PMID: [27838698](#) DOI: [10.1001/jamaoncol.2016.5116](#)]
- 13 **Mehra N**, Dodge JL, Roberts JP, Yao FY. Validation of the prognostic power of the RETREAT score for hepatocellular carcinoma recurrence using the UNOS database. *Am J Transplant* 2018; **18**: 1206-1213 [PMID: [29068145](#) DOI: [10.1111/ajt.14549](#)]
- 14 **Decaens T**, Roudot-Thoraval F, Badran H, Wolf P, Durand F, Adam R, Boillot O, Vanlemmens C, Gugenheim J, Dharancy S, Bernard PH, Boudjema K, Calmus Y, Hardwigen J, Ducerf C, Pageaux GP, Hilleret MN, Chazouillères O, Cherqui D, Mallat A, Duvoux C. Impact of tumour differentiation to select patients before liver transplantation for hepatocellular carcinoma. *Liver Int* 2011; **31**: 792-801 [PMID: [21645209](#) DOI: [10.1111/j.1478-3231.2010.02425.x](#)]
- 15 **Costentin CE**, Amaddeo G, Decaens T, Boudjema K, Bachellier P, Muscari F, Salame E, Bernard PH, Francoz C, Dharancy S, Vanlemmens C, Radenne S, Dumortier J, Hilleret MN, Chazouillères O, Pageaux GP, Calderaro J, Laurent A, Roudot-Thoraval F, Group CDLFTFS. Prediction of hepatocellular carcinoma

- recurrence after liver transplantation: comparison of 4 explant-based prognostic models. *Liver Int* 2017; **37**: 717-726 [PMID: [28199760](#) DOI: [10.1111/liv.13388](#)]
- 16 **Bhoori S**, Toffanin S, Sposito C, Germini A, Pellegrinelli A, Lampis A, Mazzaferro V. Personalized molecular targeted therapy in advanced, recurrent hepatocellular carcinoma after liver transplantation: a proof of principle. *J Hepatol* 2010; **52**: 771-775 [PMID: [20347502](#) DOI: [10.1016/j.jhep.2010.01.025](#)]
 - 17 **de'Angelis N**, Landi F, Carra MC, Azoulay D. Managements of recurrent hepatocellular carcinoma after liver transplantation: A systematic review. *World J Gastroenterol* 2015; **21**: 11185-11198 [PMID: [26494973](#) DOI: [10.3748/wjg.v21.i39.11185](#)]
 - 18 **Mancuso A**, Mazzola A, Cabibbo G, Perricone G, Enea M, Galvano A, Zavaglia C, Belli L, Cammà C. Survival of patients treated with sorafenib for hepatocellular carcinoma recurrence after liver transplantation: a systematic review and meta-analysis. *Dig Liver Dis* 2015; **47**: 324-330 [PMID: [25641331](#) DOI: [10.1016/j.dld.2015.01.001](#)]
 - 19 **Kudo M**. Targeted and immune therapies for hepatocellular carcinoma: Predictions for 2019 and beyond. *World J Gastroenterol* 2019; **25**: 789-807 [PMID: [30809080](#) DOI: [10.3748/wjg.v25.i7.789](#)]
 - 20 **De Mattia E**, Cecchin E, Guardascione M, Foltran L, Di Raimo T, Angelini F, D'Andrea M, Toffoli G. Pharmacogenetics of the systemic treatment in advanced hepatocellular carcinoma. *World J Gastroenterol* 2019; **25**: 3870-3896 [PMID: [31413525](#) DOI: [10.3748/wjg.v25.i29.3870](#)]
 - 21 **Bruix J**, Takayama T, Mazzaferro V, Chau G-Y, Yang J, Kudo M, Cai J, Poon RT, Han K-H, Tak WY, Lee HC, Song T, Roayaie S, Bolondi L, Lee KS, Makuuchi M, Souza F, Le Berre Marie-Aude, Meinhardt G, Llovet JM, investigators S. Articles Adjuvant sorafenib for hepatocellular carcinoma after resection or ablation (STORM): a phase 3, randomised, double-blind, placebo-controlled trial. *Lancet Oncol* 2015; **16**: 1344-1354 [PMID: [26361969](#) DOI: [10.1016/S1470-2045\(15\)00198-9](#)]
 - 22 **Piñero F**, Silva M, Iavarone M. Sequencing of systemic treatment for hepatocellular carcinoma: Second line competitors. *World J Gastroenterol* 2020; **26**: 1888-1900 [PMID: [32390700](#) DOI: [10.3748/wjg.v26.i16.1888](#)]
 - 23 **Llovet JM**, Ricci S, Mazzaferro V, Hilgard P, Gane E, Blanc JF, de Oliveira AC, Santoro A, Raoul JL, Forner A, Schwartz M, Porta C, Zeuzem S, Bolondi L, Greten TF, Galle PR, Seitz JF, Borbath I, Häussinger D, Giannaris T, Shan M, Moscovici M, Voliotis D, Bruix J; SHARP Investigators Study Group. Sorafenib in advanced hepatocellular carcinoma. *N Engl J Med* 2008; **359**: 378-390 [PMID: [18650514](#) DOI: [10.1056/NEJMoa0708857](#)]
 - 24 **Cheng AL**, Kang YK, Chen Z, Tsao CJ, Qin S, Kim JS, Luo R, Feng J, Ye S, Yang TS, Xu J, Sun Y, Liang H, Liu J, Wang J, Tak WY, Pan H, Burock K, Zou J, Voliotis D, Guan Z. Efficacy and safety of sorafenib in patients in the Asia-Pacific region with advanced hepatocellular carcinoma: a phase III randomised, double-blind, placebo-controlled trial. *Lancet Oncol* 2009; **10**: 25-34 [PMID: [19095497](#) DOI: [10.1016/S1470-2045\(08\)70285-7](#)]
 - 25 **Bruix J**, Cheng AL, Meinhardt G, Nakajima K, De Sanctis Y, Llovet J. Prognostic factors and predictors of sorafenib benefit in patients with hepatocellular carcinoma: Analysis of two phase III studies. *J Hepatol* 2017; **67**: 999-1008 [PMID: [28687477](#) DOI: [10.1016/j.jhep.2017.06.026](#)]
 - 26 **Nagai S**, Mangus RS, Kubal CA, Ekser B, Fridell JA, Klingler KR, Maluccio MA, Tector AJ. Prognosis after recurrence of hepatocellular carcinoma in liver transplantation: predictors for successful treatment and survival. *Clin Transplant* 2015; **29**: 1156-1163 [PMID: [26458066](#) DOI: [10.1111/ctr.12644](#)]
 - 27 **Shin WY**, Suh KS, Lee HW, Kim J, Kim T, Yi NJ, Uk Lee K. Prognostic factors affecting survival after recurrence in adult living donor liver transplantation for hepatocellular carcinoma. *Liver Transpl* 2010; **16**: 678-684 [PMID: [20440777](#) DOI: [10.1002/lt.22047](#)]
 - 28 **Harimoto N**, Shirabe K, Nakagawara H, Toshima T, Yamashita Y, Ikegami T, Yoshizumi T, Soejima Y, Ikeda T, Maehara Y. Prognostic factors affecting survival at recurrence of hepatocellular carcinoma after living-donor liver transplantation: with special reference to neutrophil/Lymphocyte ratio. *Transplantation* 2013; **96**: 1008-1012 [PMID: [24113512](#) DOI: [10.1097/TP.0b013e3182a53f2b](#)]
 - 29 **Austin PC**, Fine JP. Propensity-score matching with competing risks in survival analysis. *Stat Med* 2019; **38**: 751-777 [PMID: [30347461](#) DOI: [10.1002/sim.8008](#)]
 - 30 **Sposito C**, Mariani L, Germini A, Flores Reyes M, Bongini M, Grossi G, Bhoori S, Mazzaferro V. Comparative efficacy of sorafenib vs best supportive care in recurrent hepatocellular carcinoma after liver transplantation: a case-control study. *J Hepatol* 2013; **59**: 59-66 [PMID: [23500153](#) DOI: [10.1016/j.jhep.2013.02.026](#)]
 - 31 **Díaz-González Á**, Sanduzzi-Zamparelli M, Sapena V, Torres F, LLarch N, Iserte G, Forner A, da Fonseca L, Ríos J, Bruix J, Reig M. Systematic review with meta-analysis: the critical role of dermatological events in patients with hepatocellular carcinoma treated with sorafenib. *Aliment Pharmacol Ther* 2019; **49**: 482-491 [PMID: [30695819](#) DOI: [10.1111/apt.15088](#)]
 - 32 **Kudo M**, Finn RS, Qin S, Han KH, Ikeda K, Piscaglia F, Baron A, Park JW, Han G, Jassem J, Blanc JF, Vogel A, Komov D, Evans TRJ, Lopez C, Dutcus C, Guo M, Saito K, Kraljevic S, Tamai T, Ren M, Cheng AL. Lenvatinib vs sorafenib in first-line treatment of patients with unresectable hepatocellular carcinoma: a randomised phase 3 non-inferiority trial. *Lancet* 2018; **391**: 1163-1173 [PMID: [29433850](#) DOI: [10.1016/S0140-6736\(18\)30207-1](#)]
 - 33 **Ikeda K**, Kudo M, Kawazoe S, Osaki Y, Ikeda M, Okusaka T, Tamai T, Suzuki T, Hisai T, Hayato S, Okita K, Kumada H. Phase 2 study of lenvatinib in patients with advanced hepatocellular carcinoma. *J Gastroenterol* 2017; **52**: 512-519 [PMID: [27704266](#) DOI: [10.1007/s00535-016-1263-4](#)]
 - 34 **Tada T**, Kumada T, Hiraoka A, Michitaka K, Atsukawa M, Hirooka M, Tsuji K, Ishikawa T, Takaguchi K, Kariyama K, Itobayashi E, Tajiri K, Shimada N, Shibata H, Ochi H, Yasuda S, Toyoda H, Fukunishi S, Ohama H, Kawata K, Nakamura S, Nouse K, Tsutsui A, Nagano T, Itokawa N, Hayama K, Arai T, Imai M, Joko K, Koizumi Y, Hiasa Y. Neutrophil-to-lymphocyte ratio is associated with survival in patients with unresectable hepatocellular carcinoma treated with lenvatinib. *Liver Int* 2020; **40**: 968-976 [PMID: [32064740](#) DOI: [10.1111/Liv.14405](#)]
 - 35 **Tada T**, Kumada T, Hiraoka A, Michitaka K, Atsukawa M, Hirooka M, Tsuji K, Ishikawa T, Takaguchi K, Kariyama K, Itobayashi E, Tajiri K, Shimada N, Shibata H, Ochi H, Toyoda H, Nouse K, Tsutsui A, Nagano

- T, Itokawa N, Hayama K, Imai M, Joko K, Koizumi Y, Hiasa Y. Safety and efficacy of lenvatinib in elderly patients with unresectable hepatocellular carcinoma: A multicenter analysis with propensity score matching. *Hepatol Res* 2020; **50**: 75-83 [PMID: 31660700 DOI: 10.1111/hepr.13427]
- 36 **Iavarone M**, Invernizzi F, Czauderna C, Sanduzzi-Zamparelli M, Bhoori S, Amadeo G, Manini MA, López MF, Anders M, Pinter M, Rodríguez MJB, Cristóbal MR, Soteras GA, Piñero F, Villadsen GE, Weinmann A, Crespo G, Mazzaferro V, Regnault H, Giorgio M, González-Diéguez ML, Donato MF, Varela M, Wörns MA, Bruix J, Lampertico P, Reig M. Preliminary experience on safety of regorafenib after sorafenib failure in recurrent hepatocellular carcinoma after liver transplantation. *Am J Transplant* 2019; **19**: 3176-3184 [PMID: 31365177 DOI: 10.1111/ajt.15551]
- 37 **Finn RS**, Qin S, Ikeda M, Galle PR, Ducreux M, Kim TY, Kudo M, Breder V, Merle P, Kaseb AO, Li D, Verret W, Xu DZ, Hernandez S, Liu J, Huang C, Mulla S, Wang Y, Lim HY, Zhu AX, Cheng AL; IMBrave150 Investigators. Atezolizumab plus Bevacizumab in Unresectable Hepatocellular Carcinoma. *N Engl J Med* 2020; **382**: 1894-1905 [PMID: 32402160 DOI: 10.1056/NEJMoa1915745]
- 38 **Gassmann D**, Weiler S, Mertens JC, Reiner CS, Vrugt B, Nägeli M, Mangana J, Müllhaupt B, Jenni F, Misselwitz B. Liver Allograft Failure After Nivolumab Treatment-A Case Report With Systematic Literature Research. *Transplant Direct* 2018; **4**: e376 [PMID: 30255136 DOI: 10.1097/TXD.0000000000000814]
- 39 **Aguirre LE**, Guzman ME, Lopes G, Hurley J. Immune Checkpoint Inhibitors and the Risk of Allograft Rejection: A Comprehensive Analysis on an Emerging Issue. *Oncologist* 2019; **24**: 394-401 [PMID: 30413665 DOI: 10.1634/theoncologist.2018-0195]
- 40 **Bruix J**, Qin S, Merle P, Granito A, Huang YH, Bodoky G, Pracht M, Yokosuka O, Rosmorduc O, Breder V, Gerolami R, Masi G, Ross PJ, Song T, Bronowicki JP, Ollivier-Hourmand I, Kudo M, Cheng AL, Llovet JM, Finn RS, LeBerre MA, Baumhauer A, Meinhardt G, Han G; RESORCE Investigators. Regorafenib for patients with hepatocellular carcinoma who progressed on sorafenib treatment (RESORCE): a randomised, double-blind, placebo-controlled, phase 3 trial. *Lancet* 2017; **389**: 56-66 [PMID: 27932229 DOI: 10.1016/S0140-6736(16)32453-9]
- 41 **Abou-Alfa GK**, Meyer T, Cheng AL, El-Khoueiry AB, Rimassa L, Ryoo BY, Cicin I, Merle P, Chen Y, Park JW, Blanc JF, Bolondi L, Klumpen HJ, Chan SL, Zagonel V, Pressiani T, Ryu MH, Venook AP, Hessel C, Borgman-Hagey AE, Schwab G, Kelley RK. Cabozantinib in Patients with Advanced and Progressing Hepatocellular Carcinoma. *N Engl J Med* 2018; **379**: 54-63 [PMID: 29972759 DOI: 10.1056/NEJMoa1717002]
- 42 **Zhu AX**, Kang YK, Yen CJ, Finn RS, Galle PR, Llovet JM, Assenat E, Brandi G, Pracht M, Lim HY, Rau KM, Motomura K, Ohno I, Merle P, Daniele B, Shin DB, Gerken G, Borg C, Hiriart JB, Okusaka T, Morimoto M, Hsu Y, Abada PB, Kudo M; REACH-2 study investigators. Ramucirumab after sorafenib in patients with advanced hepatocellular carcinoma and increased α -fetoprotein concentrations (REACH-2): a randomised, double-blind, placebo-controlled, phase 3 trial. *Lancet Oncol* 2019; **20**: 282-296 [PMID: 30665869 DOI: 10.1016/S1470-2045(18)30937-9]
- 43 **El-Khoueiry AB**, Sangro B, Yau T, Crocenzi TS, Kudo M, Hsu C, Kim TY, Choo SP, Trojan J, Welling TH, Rd, Meyer T, Kang YK, Yeo W, Chopra A, Anderson J, Dela Cruz C, Lang L, Neely J, Tang H, Dastani HB, Melero I. Nivolumab in patients with advanced hepatocellular carcinoma (CheckMate 040): an open-label, non-comparative, phase 1/2 dose escalation and expansion trial. *Lancet* 2017; **389**: 2492-2502 [PMID: 28434648 DOI: 10.1016/S0140-6736(17)31046-2]
- 44 **Zhu AX**, Finn RS, Edeline J, Cattani S, Ogasawara S, Palmer D, Verslype C, Zagonel V, Fartoux L, Vogel A, Sarker D, Verset G, Chan SL, Knox J, Daniele B, Webber AL, Ebbinghaus SW, Ma J, Siegel AB, Cheng AL, Kudo M; KEYNOTE-224 investigators. Pembrolizumab in patients with advanced hepatocellular carcinoma previously treated with sorafenib (KEYNOTE-224): a non-randomised, open-label phase 2 trial. *Lancet Oncol* 2018; **19**: 940-952 [PMID: 29875066 DOI: 10.1016/S1470-2045(18)30351-6]
- 45 **Finn RS**, Merle P, Granito A, Huang YH, Bodoky G, Pracht M, Yokosuka O, Rosmorduc O, Gerolami R, Caparello C, Cabrera R, Chang C, Sun W, LeBerre MA, Baumhauer A, Meinhardt G, Bruix J. Outcomes of sequential treatment with sorafenib followed by regorafenib for HCC: Additional analyses from the phase III RESORCE trial. *J Hepatol* 2018; **69**: 353-358 [PMID: 29704513 DOI: 10.1016/j.jhep.2018.04.010]
- 46 **Lin HS**, Wan RH, Gao LH, Li JF, Shan RF, Shi J. Adjuvant chemotherapy after liver transplantation for hepatocellular carcinoma: a systematic review and a meta-analysis. *Hepatobiliary Pancreat Dis Int* 2015; **14**: 236-245 [PMID: 26063023 DOI: 10.1016/s1499-3872(15)60373-3]
- 47 **Yoon DH**, Ryoo BY, Ryu MH, Lee SG, Hwang S, Suh DJ, Lee HC, Kim TW, Ahn CS, Kim KH, Moon DB, Kang YK. Sorafenib for recurrent hepatocellular carcinoma after liver transplantation. *Jpn J Clin Oncol* 2010; **40**: 768-773 [PMID: 20494947 DOI: 10.1093/jjco/hyq055]
- 48 **Kim R**, Aucejo F. Radiologic complete response with sorafenib and sorafenib in a hepatocellular carcinoma patient who relapsed after orthotopic liver transplantation. *J Gastrointest Cancer* 2011; **42**: 50-53 [PMID: 20714941 DOI: 10.1007/s12029-010-9196-2]
- 49 **Stauffer K**, Fischer L, Seegers B, Vettorazzi E, Nashan B, Sterneck M. High toxicity of sorafenib for recurrent hepatocellular carcinoma after liver transplantation. *Transpl Int* 2012; **25**: 1158-1164 [PMID: 22882364 DOI: 10.1111/j.1432-2277.2012.01540.x]
- 50 **Gomez-Martín C**, Bustamante J, Castroagudín JF, Salcedo M, Garralda E, Testillano M, Herrero I, Matilla A, Sangro B. Efficacy and safety of sorafenib in combination with mammalian target of rapamycin inhibitors for recurrent hepatocellular carcinoma after liver transplantation. *Liver Transpl* 2012; **18**: 45-52 [PMID: 21932373 DOI: 10.1002/Lt.22434]
- 51 **Weinmann A**, Niederle IM, Koch S, Hoppe-Lotichius M, Heise M, Düber C, Schuchmann M, Otto G, Galle PR, Wörns MA. Sorafenib for recurrence of hepatocellular carcinoma after liver transplantation. *Dig Liver Dis* 2012; **44**: 432-437 [PMID: 22265328 DOI: 10.1016/j.dld.2011.12.009]
- 52 **Vitale A**, Boccagni P, Kertusha X, Zanus G, D'Amico F, Lodo E, Pastorelli D, Ramirez Morales R, Lombardi G, Senzolo M, Burra P, Cillo U. Sorafenib for the treatment of recurrent hepatocellular carcinoma after liver transplantation? *Transplant Proc* 2012; **44**: 1989-1991 [PMID: 22974889 DOI: 10.1016/j.transproceed.2012.06.046]

- 53 **Zavaglia C**, Airolidi A, Mancuso A, Vangeli M, Viganò R, Cordone G, Gentiluomo M, Belli LS. Adverse events affect sorafenib efficacy in patients with recurrent hepatocellular carcinoma after liver transplantation: experience at a single center and review of the literature. *Eur J Gastroenterol Hepatol* 2013; **25**: 180-186 [PMID: [23044808](#) DOI: [10.1097/MEG.0b013e328359e550](#)]
- 54 **Waghray A**, Balci B, El-Gazzaz G, Kim R, Pelley R, Narayanan Menon KV, Estfan B, Romero-Marrero C, Aucejo F. Safety and efficacy of sorafenib for the treatment of recurrent hepatocellular carcinoma after liver transplantation. *Clin Transplant* 2013; **27**: 555-561 [PMID: [23758296](#) DOI: [10.1111/ctr.12150](#)]
- 55 **Alsina AE**, Makris A, Nenos V, Sucre E, Arrobas J, Franco E, Kemmer N. Can sorafenib increase survival for recurrent hepatocellular carcinoma after liver transplantation? *Am Surg* 2014; **80**: 680-684 [PMID: [24987900](#) DOI: [10.1177/000313481408000723](#)]



Published by **Baishideng Publishing Group Inc**
7041 Koll Center Parkway, Suite 160, Pleasanton, CA 94566, USA

Telephone: +1-925-3991568

E-mail: bpgoffice@wjgnet.com

Help Desk: <https://www.f6publishing.com/helpdesk>

<https://www.wjgnet.com>

