

[全部](#)[图片](#)[新闻](#)[视频](#)[购物](#)[更多](#)[设置](#)[工具](#)

找到约 34,600 条结果 (用时 0.57 秒)

Bronchopulmonary Infection of Lophomonas blattarum: A Case and ...

<https://www.ncbi.nlm.nih.gov/pmc/articles/PMC4210735/> ▾ [翻译此页](#)

作者: J Xue - 2014 - [被引用次数: 9](#) - [相关文章](#)

2014年10月22日 - ²Department of Inspection, University-Town Hospital of Chongqing Medical ...

Keywords: **Lophomonas blattarum**, bronchopulmonary, **case report**, literature review ... In China, since the first case of **pulmonary L. blattarum infection** was of **respiratory infection** with **Lophomonas blattarum** in 24 patients.

缺少字词: authenticity

[Bronchopulmonary Lophomonas blattarum infection: two cases report ...

<https://www.ncbi.nlm.nih.gov/pubmed/19080293> ▾ [翻译此页](#)

作者: GZ Yao - 2008 - [被引用次数: 10](#) - [相关文章](#)

[Bronchopulmonary **Lophomonas blattarum infection**: two **cases report** and literature ...

(1)Department of **Respiratory** Medicine, Shanghai Hospital of Chinese ... the recognition and diagnosis of **pulmonary Lophomonas blattarum infection**. ... Fifty percent of the **patients** showed increased eosinophils in peripheral blood.

缺少字词: authenticity

Lophomonas blattarum infection presented as acute exacerbation of ...

<https://www.ncbi.nlm.nih.gov/pmc/articles/PMC4073364/> ▾ [翻译此页](#)

作者: H Zeng - 2014 - [被引用次数: 8](#) - [相关文章](#)

¹Department of **Respiratory** Medicine, The Second Xiangya Hospital, ... Keywords: **Lophomonas blattarum infection**, chronic obstructive **pulmonary** disease (COPD) Though it needs further **study**, it seems that **L. blattarum infection** is an organ ... Reflecting in this **case**, it happened that the **patient**



Name of Journal: *World Journal of Clinical Cases*

Manuscript NO: 42031

Manuscript Type: Case Report

Authenticity of pulmonary *Lophomonas blattarum* infection: A case report

Shuang-Shuang Meng, Zhi-Feng Dai, Yu-Xia Li, Da-Dan Wei, Rui-Lin Yang,
Xu-Hong Lin

Abstract

Pulmonary protozoal infections are rare. A 28-year-old woman was admitted to hospital with chief complains of cough, sputum and dyspnea. The clinical laboratory tests for blood revealed with an increased eosinophils percentage

Match Overview



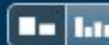

There are no matching sources for this report.



[全部](#)[图片](#)[新闻](#)[视频](#)[地图](#)[更多](#)[设置](#)[工具](#)

找到约 1,200 条结果 (用时 0.43 秒)

小提示：仅限搜索简体中文结果。您可以在设置中指定搜索语言

Google 学术：Authenticity of pulmonary Lophomonas blattarum infection: A case report

... of ciliated epithelial cells from Lophomonas blattarum ... - Mu - 被引用次数：10

The kinetonucleus of flagellates and the binuclear ... - Swezy - 被引用次数：17

Lophomonas blattarum Infection or Just the Movement of Ciliated ...

<https://www.ncbi.nlm.nih.gov/pmc/articles/PMC4804422/> - 翻译此页

作者：R Li - 2016 - 被引用次数：4 - 相关文章

2015年12月23日 - Liver transplantation complicated with pulmonary Lophomonas blattarum infection: A case report (In Chinese) Chin J Organ Transplant. 2010 ...

缺少字词：authenticity

[A study on the differential diagnosis of ciliated epithelial cells from ...

<https://www.ncbi.nlm.nih.gov/pubmed/24423816> - 翻译此页

Abstract. OBJECTIVE: To validate the authenticity of the cases diagnosed as pulmonary Lophomonas blattarum infection in literatures and Lophomonas ...

[PDF]

Bronchopulmonary infection by Lophomonas blattarum in a pediatric ...

jtd.amegroups.com/article/viewFile/15954/pdf - 翻译此页

Introduction. Lophomonas blattarum is a multiflagellated parasite which ... The first case of pulmonary infection by L. blattarum was described in ... Case Report.