

## Unilateral congenital scrotal agenesis with ipsilateral cryptorchidism: A case report



All

Images

Videos

关闭取词

25,600 Results

Any time ▾

**[PDF] Case Report A Case of Cryptorchidism with Ipsilateral ...**[downloads.hindawi.com/journals/criu/2016/2379793.pdf](https://downloads.hindawi.com/journals/criu/2016/2379793.pdf)

Case Report A Case of Cryptorchidism with Ipsilateral **Congenital** Unilateral Absence of the Vas Deferens and Contralateral Renal Agenesis YoungDongYuandYoungKwonHong Department of Urology, CHA Bundang Medical Center, CHA University, Seongnam, Republic of Korea Correspondence should be addressed to Young Kwon Hong; urohong@cha.ac.kr

Author: Young Dong Yu, Young Kwon Hong Publish Year: 2016

**Congenital agenesis of pubis and bilateral cryptorchidism ...**<https://www.sciencedirect.com/science/article/pii/S2210261214001801>

PRESENTATION OF CASE. Here, we report a rare longer follow-up case of the **congenital unilateral agenesis** of the superior ramus of pubic bone with bilateral undescended testes, osteoporosis, cranial malformations, acetabular dysplasia, **unilateral** shortening of ...

Author: Yavuz Saglam, Murat Dursun, Goksel ... Publish Year: 2014

**Congenital agenesis of pubis and bilateral cryptorchidism ...**<https://www.ncbi.nlm.nih.gov/pmc/articles/PMC4189070>

PRESENTATION OF CASE. Here, we report a rare longer follow-up case of the **congenital unilateral agenesis** of the superior ramus of pubic bone with bilateral undescended testes, osteoporosis, cranial malformations, acetabular dysplasia, **unilateral** shortening of ...

Author: Yavuz Saglam, Murat Dursun, Goksel ... Publish Year: 2014

**[PDF] Right Undescended Testis with Ipsilateral Renal Agenesis**[www.ijss-sn.com/uploads/2/0/1/5/20153321/ijss\\_oct\\_cr12.pdf](http://www.ijss-sn.com/uploads/2/0/1/5/20153321/ijss_oct_cr12.pdf)

Right Undescended Testis with Ipsilateral Renal Agenesis Prashin C Unadkat1 ... Right Undescended Testis with Ipsilateral Renal Agenesis 241 International Journal of ... Naik P, Gaikwad K, Sayed Z, Vaja C. Right Undescended Testis with Ipsilateral Renal Agenesis - A Case Report. Int J Sci Stud 2014;2(7):240-241. Source of Support ...

**Congenital Seminal Vesicle Cyst Associated with ...**<https://www.urotoday.com/volume-5-2012/vol-5-issue-6/54581-congenital-seminal-vesicle...> ▾

Congenital Seminal Vesicle Cyst Associated with Ipsilateral Renal Agenesis and Cryptorchidism

## Match Overview



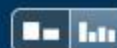

**Unilateral congenital scrotal agenesis with ipsilateral cryptorchidism: A case report**

Yong Fang, Juan Lin, Wen-Wei Wang, Jun Qiu, Yi Xie, Li-Ping Sang, Jia-Cong Mo, Jun-Hang Luo, Jin-Huan Wei

There are no matching sources for this report.