

[全部](#)[图片](#)[视频](#)[购物](#)[新闻](#)[更多](#)[设置](#)[工具](#)

找到约 4,350 条结果 (用时 0.72 秒)

Navigated odontoid screw placement using the O-arm: technical note ...

<https://thejns.org/spine/view/journals/j-neurosurg-spine/.../article-p10.xml> - 翻译此页

作者: JM Pisapia - 2017 - 被引用次数: 3 - 相关文章

2016年8月12日 - A standardized protocol for navigated odontoid screw placement was generated ...

There was no difference in blood loss or operative time with or without navigation. ... that O-arm-assisted odontoid screw fixation is a viable approach. ... anterior-posterior; EBL = estimated blood loss; PEG = percutaneous ...

Percutaneous Pedicle Screw Fixation of a Hangman's Fracture Using ...

<https://www.ncbi.nlm.nih.gov/pmc/articles/PMC3429610/> - 翻译此页

作者: G Yoshida - 2012 - 被引用次数: 17 - 相关文章

2012年8月21日 - In this case report, a type II hangman's fracture was treated by ... Moreover, pedicle screw fixation of the upper cervical spine remains ... Radiographs revealed a pedicular fracture of the axis with subluxation of the C2 VB on C3 (Fig. 1A). ... Intraoperative images showing successful percutaneous posterior ...

Anterior single odontoid screw placement for type II odontoid fractures ...

<https://www.ncbi.nlm.nih.gov/pmc/articles/PMC5133680/> - 翻译此页

作者: S Munakomi - 2016 - 被引用次数: 6 - 相关文章

Objective: Anterior odontoid screw fixation for type II odontoid fracture is the ideal ... We achieved 100% correct trajectory and screw placement in our study. ... to its armamentarium with tools like Neuro-navigation and O arm, odontoid screws ... Associated Jefferson's fracture (overhang of lateral masses of C1 on C2 >7mm).

Minimally invasive anterior transarticular screw fixation and ...

<https://www.ncbi.nlm.nih.gov/pmc/articles/PMC3535255/> - 翻译此页

作者: J Wang - 2012 - 被引用次数: 26 - 相关文章



Name of Journal: *World Journal of Clinical Cases*

Manuscript NO: 45061

Manuscript Type: CASE REPORT

A min-invasive surgical treatment for multiple axis fractures: A case report

Zhu XC *et al.* Min-invasive treatment for multiple axis fractures

Xuan-Chen Zhu, Yi-Jie Liu, Xue-Feng Li, Han Yan, Ge Zhang, Wei-Min

Jiang, Hou-Yi Sun, Hui-Lin Yang

Abstract

Match Overview



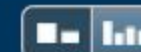

1	Crossref 20 words David M. Pryputniewicz. "Axis Fractures :", Neurosurgery, 03/2010	1%
2	Internet 17 words crawled on 19-Sep-2006 www.aospine.org	1%
3	Crossref 12 words Longo, U.G.. "Upper cervical spine injuries: Indications and ... mits of the conservative management in Halo vest. A systema	1%
4	Crossref 10 words Yoshida, Go, Tokumi Kanemura, and Yoshimoto Ishikawa. "P ercutaneous Pedicle Screw Fixation of a Hangman's Fracture	1%

[全部](#)[图片](#)[新闻](#)[视频](#)[购物](#)[更多](#)[设置](#)[工具](#)

找到约 952,000 条结果（用时 0.61 秒）

Management of Isolated Fractures of the Axis in Adults | Neurosurgery ...

https://academic.oup.com/neurosurgery/article/72/suppl_3/132/2557369 - 翻译此页

作者: TC Ryken - 2013 - 被引用次数: 55 - 相关文章

2013年3月1日 - **Surgical** fixation and fusion were recommended for those **cases** with a dens ... Their **report** included 18 patients with type II odontoid **fractures** and 3 patients ... **Two** groups were identified: group 1 with dens displacement ≤ 5 mm and **Minimally invasive treatment** of C2 odontoid traumatic **fracture** with ...

Management of combination fractures of the atlas and axis: a report of ...

<https://www.ncbi.nlm.nih.gov/pmc/articles/PMC4161549/> ▼ 翻译此页

作者: C Liu - 2014 - 被引用次数: 9 - 相关文章

2014年8月15日 - Keywords: Cervical spine **fracture**, atlas, **axis**, plaster immobilization, cervical spine **surgery** ... isolated atlas and **axis fractures**, today it seems that **surgical treatment** is ... The purpose of this retrospective **study** on a series of four **cases** is to ... right temporal parietal bone and **multiple fractures** of the anterior ...

Combined Type II Odontoid Fracture With Axis Anterior Arch Fracture ...

<https://www.ncbi.nlm.nih.gov/pmc/articles/PMC4318804/> ▼ 翻译此页

作者: F Malagelada - 2015 - 被引用次数: 1 - 相关文章

A **Case Report** in an Elderly Patient ... The patient had a past medical history of osteoporosis, hypertension with **secondary** myocardial pathology, cerebrovascular accident with ad However, **surgical treatment** of type II odontoid **fractures** in these often Dean Q, Jiefu S, Jie W, Yunxing S. **Minimally invasive** technique of triple ...

Minimally invasive technique of triple anterior screw fixation for an ...

https://www.researchgate.net/.../26764530_Minimally_invasive_technique_o... - 翻译此页