

国内版

国际版

Oral myiasis after cerebral infarction in an elderly male patient from



ALL

IMAGES

VIDEOS

73,100 Results

Any time ▼

## Human *Chrysomya bezziana* myiasis: A systematic review

<https://journals.plos.org/plosntds/article?id=10.1371/journal.pntd.0007391> ▼

Oct 16, 2019 · A **case report** of human *C. bezziana* **myiasis** in the **elderly** individual. An 84-year-old female from Lufeng County, Guangdong Province, China was diagnosed with wound **myiasis** due to *C. bezziana* at our laboratory (Guangzhou). The **patient** was referred to Nanfang Hospital in Guangzhou due to the lack of experience in the rural clinic.

**Cited by:** 2

**Author:** Xianyi Zhou, Dzinkambani Moffat Kambal...

**Publish Year:** 2019

## (PDF) Tracheostomal Myiasis: A Case Report and Review of ...

<https://www.researchgate.net/publication/230770094...>

We **report** a **case** of tracheostomal **myiasis** in an **elderly male**. The species which had infested the stoma was identified as *Chrysomya* ...

## A case of oral myiasis due to *Chrysomya bezziana*

[https://www.researchgate.net/publication/8971548\\_A...](https://www.researchgate.net/publication/8971548_A...)

It is found in cases of extreme neglect of **oral** hygiene. Here is a **case report** of a 24-year-old female **patient** with history of **cerebral** palsy since childhood, affected with **oral myiasis** ...

## Nasal Myiasis in an Intensive Care Unit Linked to Hospital ...

<https://www.researchgate.net/publication/11452194...>

**Myiasis** was most frequent in the legs in adults, **male patients**, **elderly** people, and people of reproductive age. ... but few reports of infestation inside the **oral** cavity. We **report** a **case** of human ...

## (PDF) Human Myiasis - ResearchGate



Oral myiasis after cerebral infarction in an elderly male patient from



ALL

IMAGES

VIDEOS

72,900 Results

Any time ▾

## [\(PDF\) Oral Myiasis is a Potential Risk in Patients with ...](#)

<https://www.researchgate.net/publication/221679873...>

Case Presentation: The aim of the study was to **report** an uncommon case of insect infestation in human tissues, called **myiasis**. The **patient** was a 62-year-old woman, with the larval presence in the ...

## [Human Chrysomya bezziana myiasis: A systematic review](#)

<https://journals.plos.org/plosntds/article?id=10.1371/journal.pntd.0007391> ▾

Oct 16, 2019 · A **case report** of human *C. bezziana* **myiasis** in the **elderly** individual. An 84-year-old female from Lufeng County, Guangdong Province, **China** was diagnosed with wound **myiasis** due to *C. bezziana* at our laboratory (Guangzhou). The **patient** was referred to Nanfang Hospital in Guangzhou due to the lack of experience in the rural clinic.

Cited by: 2

Author: Xianyi Zhou, Dzinkambani Moffat Kambala...

Publish Year: 2019

## [Oral myiasis: Does an indication for surgical treatment ...](#)

<https://www.researchgate.net/publication/230618126...>

The authors **report** a case of surgical debridement as a safe alternative for the treatment of cavitary **myiasis** in the face. **CASE DESCRIPTION:** The **patient**, a 58-year-old **male**, was admitted with a ...

## [A case of oral myiasis due to Chrysomya bezziana](#)

[https://www.researchgate.net/publication/8971548\\_A...](https://www.researchgate.net/publication/8971548_A...)

It is found in cases of extreme neglect of **oral** hygiene. Here is a **case report** of a 24-year-old female **patient** with history of **cerebral palsy** since childhood, affected with **oral myiasis** ...

## [Myiasis in different types of carcinoma cases in southern ...](#)

[https://www.researchgate.net/publication/5406425\\_Myiasis\\_in\\_different\\_types\\_of...](https://www.researchgate.net/publication/5406425_Myiasis_in_different_types_of...)

The aim of this study was to carry out a review of reported cases of **oral** and maxillofacial **myiasis** in **older** adults and to show a **case report** of **oral myiasis** in a 95-year-old frail man with severe ...

## [High index of suspicion for brucellosis in a highly ...](#)

<https://bmcinfectdis.biomedcentral.com/articles/10.1186/s12879-019-4748-y> ▾

Jan 08, 2020 · A total of 13 cases of brucellosis were identified in the above 58-month study period. The clinical details of the **patients** were summarized in Table 1. Out of the 13 **patients**, 7 (53.8%) of the **patients** were **male**, 6 (46.2%) were female, with age ranging from 29 to 73 years old (median age: 51 years). 5 **patients** (38.5%) came from Guangdong province, and 8 **patients** (61.5%) came from other ...

## [High index of suspicion for brucellosis in a highly ...](#)



**Name of Journal:** *World Journal of Clinical Cases*

**Manuscript NO:** 59538

**Manuscript Type:** CASE REPORT

**Oral myiasis after cerebral infarction in an elderly male patient from southern China:**

**A case report**

Tie-Zhu Zhang, Ying Jiang, Xin-Tong Luo, Rui Ling, Jing-Wen Wang

## Abstract

### BACKGROUND

Myiasis is a rare but risky pathology caused by a parasitic infestation of humans and animals by the dipterous larva. Oral myiasis occurs when soft tissues of the oral cavity are invaded by the larvae of flies. It is not a common disease for the reason that the oral cavity is not easily reachable for the fly to lay eggs. But it can cause pain, infection,

## Match Overview



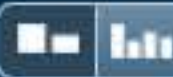

There are no matching sources for this report.

Oral myiasis after cerebral infarction in an elderly male patient from



ALL

IMAGES

VIDEOS

18,400 Results

Any time ▾

### [\(PDF\) Oral Myiasis is a Potential Risk in Patients with ...](#)

<https://www.researchgate.net/publication/221679873...>

Case Presentation: The aim of the study was to report an uncommon case of insect infestation in human tissues, called **myiasis**. The patient was a 62-year-old woman, with the larval presence in the ...

### [Human Chrysomya bezziana myiasis: A systematic review](#)

<https://journals.plos.org/plosntds/article?id=10.1371/journal.pntd.0007391> ▾

Oct 16, 2019 - A case report of human *C. bezziana* myiasis in the elderly individual. An 84-year-old female from Lufeng County, Guangdong Province, China was diagnosed with wound myiasis due to *C. bezziana* at our laboratory (Guangzhou). The patient was referred to Nanfang Hospital in Guangzhou due to the lack of experience in the rural clinic.

Cited by: 2

Author: Xianyi Zhou, Dzinkambani Moffat Kambal...

Publish Year: 2019

### [Myiasis in different types of carcinoma cases in southern ...](#)

[https://www.researchgate.net/publication/5406425\\_Myiasis\\_in\\_different\\_types\\_of...](https://www.researchgate.net/publication/5406425_Myiasis_in_different_types_of...)

The aim of this study was to carry out a review of reported cases of oral and maxillofacial myiasis in older adults and to show a case report of oral myiasis in a 95-year-old frail man with severe ...

### [Oral myiasis: Does an indication for surgical treatment ...](#)

<https://www.researchgate.net/publication/230618126...>

The authors report a case of surgical debridement as a safe alternative for the treatment of cavity myiasis in the face. CASE DESCRIPTION: The patient, a 58-year-old male, was admitted with a ...

### [\(PDF\) Nosocomial nasal myiasis in an intubated patient](#)

<https://www.researchgate.net/publication/51600859...>

We report a case of nasal myiasis caused by *Sarcophaga* spp., noted during hospitalization. A 74-year-old man was admitted with non-ST-elevation myocardial infarction.

### [The prevalence of lacunar infarct decreases with aging in ...](#)

<https://www.ncbi.nlm.nih.gov/pmc/articles/PMC4887063>

The prevalence of lacunar infarct decreases with aging in the elderly: a case-controlled analysis Zhiyou Cai , 1 Wenbo He , 1 Chuan-yong Peng , 2 Jin Zhou , 2 Qi-lan Xu , 2 and Zong-shan Wu 2 1 Department