

[Cureus | A Case of Oncocytic Adrenocortical Neoplasm of ...](#)<https://www.cureus.com/articles/3710-a-case-of-...> ▾

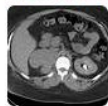

This article reports a case of an oncocytic adrenocortical tumor of borderline or uncertain malignant potential (BMP) with subsequently identified papillary thyroid carcinoma (PTC). Of interest, PTC frequently shows an increase in mitochondrial conte...

[\[PDF\] Malignant Potential Neoplasm of Borderline \(Uncertain\) ...](#)<https://www.researchgate.net/publication/303954161...>

Shenouda M, Brown L G, Denning K L, et al. (June 13, 2016) A Case of Oncocytic Adrenocortical Neoplasm of Borderline (Uncertain) Malignant Potential. Cureus 8(6): e638.

## PEOPLE ALSO ASK

What are oncocytic neoplasms? ▾

Is there such a thing as a benign adrenal oncocytoma? ▾

What is cortex oncocytic carcinoma? ▾

[Feedback](#)[Adrenocortical oncocytic neoplasm presenting with Cushing ...](#)<https://link.springer.com/article/10.1186/1752-1947-2-228> ▾

Jul 13, 2008 · Oncocytic neoplasms occur in several organs and are most commonly found in the thyroid, kidneys and salivary glands. Oncocytic neoplasms of the adrenal cortex are extremely rare and are usually non-functioning. We report the case of an adrenocortical oncocytic neoplasm with uncertain malignant potential in a 31-year-old man with Cushing's syndrome.

Cited by: 17

Author: Ozlem Yersal Kabayegit, Dilek Soysal, G...

Publish Year: 2008

[Frontiers | Oncocytic Adrenocortical Neoplasm with ...](#)<https://www.frontiersin.org/articles/10.3389/fendo.2017.00384> ▾

Jan 22, 2018 · Adrenal oncocytoma (AO) is an extremely rare adrenocortical neoplasm and little is

## Cureus | A Case of Oncocytic Adrenocortical Neoplasm of ...

<https://www.cureus.com/articles/3710-a-case-of-...>

This article reports a case of an oncocytic adrenocortical tumor of borderline or uncertain malignant potential (BMP) with subsequently identified papillary thyroid carcinoma (PTC). Of interest, PTC frequently shows an increase in mitochondrial ...

## [PDF] Malignant Potential Neoplasm of Borderline (Uncertain) ...

<https://www.researchgate.net/publication/303954161...>

Oncocytic adrenocortical neoplasm (OAN) is a very unusual variant of adrenocortical tumors. Their description in the literature is limited to single case reports and small series; to date,

## PEOPLE ALSO ASK

What are oncocytic neoplasms? ▾

Is there such a thing as a benign adrenal oncocytoma? ▾

What is cortex oncocytic carcinoma? ▾

## Search Tools

Turn off Hover Translation (关闭翻译)

激活 Windows  
转到“设置”以激活 Windows。



65294\_Auto\_Edited.docx

Quotes Excluded  
Bibliography Excluded

12%

**Name of Journal:** *World Journal of Clinical Cases*

Manuscript NO: 65294

Manuscript Type: CASE REPORT

Oncocytic adrenocortical tumor with uncertain malignant potential in pediatric population: A case report and review of literature

### Oncocytic Adrenocortical Tumor

Xiao-Chun Chen, Yun-Man Tang, Yu Mao, Dao-Rui Qin

### Match Overview

1	<b>Crossref</b> 73 words John J. Kanika, John C. Hardaway, Tahereh Soleimani, Tracy J. Kovelier, Michael K. McLeod, Srinivas Kavuturu ...	4%
2	<b>Internet</b> 36 words crawled on 22-Dec-2020 <a href="http://www.wjgnet.com">www.wjgnet.com</a>	2%
3	<b>Crossref</b> 30 words Yazhao Hong, Yuanjuan Hao, Jinghui Hu, Bo Xu, Hong ... Shan, Xiaosong Wang. "Adrenocortical oncocytoma, mixed	1%
4	<b>Crossref</b> 23 words Kasugama, Abuko, Yasuharu Nakamura, Yuzo Adachi, Yui ... of Takahashi, Fumepopsi Fujishima, Yufuka Chiba, Shige	1%
5	<b>Crossref</b> 18 words Jean-François Henry, Frédéric Sebag, Maurizio Iacoboni ... e. Eric Millalle. "Results of Laparoscopic Adrenalectomy ...	1%
6	<b>Internet</b> 14 words crawled on 26-Aug-2020 <a href="http://Republishing.blib.com/windows.net/">Republishing.blib.com/windows.net/</a>	1%
7	<b>Crossref</b> 13 words 新到 設置に成功 Windows、	

国内版 国际版

Oncocytic adrenocortical tumor with uncertain malignant potential i



ALL

IMAGES

VIDEOS

12,200 Results

Any time ▾

## Cureus | A Case of Oncocytic Adrenocortical Neoplasm of ...

<https://www.cureus.com/articles/3710-a-case-of...> ▾

Jun 13, 2016 · This article reports a case of an **oncocytic adrenocortical tumor of borderline or uncertain malignant potential (BMP)** with subsequently identified **papillary thyroid carcinoma (PTC)**. Of interest, PTC frequently shows an increase in mitochondrial content, which is characteristic of oncocytic tumors.

## [PDF] Malignant Potential Neoplasm of Borderline (Uncertain) ...

<https://www.researchgate.net/publication/303954161...>

Oncocytic adrenocortical neoplasm (OAN) is a very unusual variant of **adrenocortical tumors**. Their description in the literature is limited to single case reports and small series; to date,

### PEOPLE ALSO ASK

Is there such a thing as a benign adrenal oncocytoma? ▾

What are oncocytic neoplasms? ▾

What is cortex oncocytic carcinoma? ▾

Feedback

## Large Adrenal Oncocytoma with Uncertain Malignant ...

<https://www.researchgate.net/publication/40899029...>

Here, we report a 20 cm adrenal mass associated with necrosis that was identified as an **oncocytic adrenocortical tumor with uncertain malignant potential** through histopathological evaluation after ...

## Adrenocortical oncocytic carcinoma with recurrent ...

<https://wjso.biomedcentral.com/articles/10.1186/1477-7819-6-134> ▾

Dec 17, 2008 · Adrenocortical oncocytic neoplasms (AONs) represent unusual lesions and three histological categories are included: **oncocytoma (AO)**, **oncocytic neoplasm of uncertain malignant potential (AONUMP)** and **oncocytic carcinoma (AOC)**. In our study, we add to the 22 cases found in the literature a new AOC with peculiar clinical presentation [16–29].

Cited by: 12

Author: Pinaloni Amorim, Charalambos Zicis, Na