

## 学术搜索

找到约 370 条结果 (用时0.09秒)

## 文章

我的图书馆

## 时间不限

2015以来

2014以来

2011以来

自定义范围...

## 按相关性排序

按日期排序

搜索所有网页

中文网页

英语网页

☒ 包括专利☒ 包含引用☐ 创建快讯[Comparison of endoscopic ultrasound-guided fine needle aspiration for focal pancreatic lesions in patients with normal parenchyma and chronic pancreatitis](#)

A Fritscher-Ravens, L Brand, WT Knöfel... - The American journal of ..., 2002 - nature.com

... Endoscopic ultrasonography, fine-needle aspiration biopsy guided by endoscopic ultrasonography, and computed tomography in the ... Endoscopy 1996;28:487-491. ... Endoscopic ultrasound guided fine needle aspiration in the diagnosis and staging of pancreatic tumors, ...

被引用次数: 201 相关文章 所有 10 个版本 引用 保存

[Value of repeat endoscopic ultrasound - guided fine needle aspiration for suspected pancreatic cancer](#)

MA Eloubeidi, S Varadarajulu, S Desai,... - Journal of ..., 2008 - Wiley Online Library

... study of diagnostic value of cytologic sampling by endoscopic ultrasonography-guided fine-needle aspiration and that by ... Comparison of endoscopic ultrasound-guided fine needle aspiration for focal pancreatic lesions in patients with normal ... Endoscopy 2003; 35: 1015-19. ...

被引用次数: 76 相关文章 所有 5 个版本 引用 保存

[Endoscopic ultrasound-guided fine-needle aspiration biopsy and trucut biopsy in gastroenterology—An overview](#)

C Jenssen, CF Dietrich - Best Practice &amp; Research Clinical ..., 2009 - Elsevier

... Planning the procedure. Prior to performing EUS-guided biopsy all available endoscopic and imaging studies (abdominal ultrasound, computed tomography and magnetic resonance tomography) should ... The endoscopy suite and team should be prepared adequately. ...

被引用次数: 88 相关文章 所有 5 个版本 引用 保存

[Diagnosis of abdominal malignancy by radiologic fine-needle aspiration biopsy](#)

JT Ferrucci Jr, J Wittenberg... - American Journal of ..., 1980 - Am Roentgen Ray Soc

... Several radiologic guidance methods were used including computed body tomography in 41 %, ultrasonography in 45%, and fluoroscopy with or without ... or transhepatic biliary drainage catheter [ 0]. Endoscopic retro- ... now been largely supplemented by ultrasound and CT. ...

被引用次数: 253 相关文章 所有 3 个版本 引用 保存

[EUS-guided FNA for diagnosis of solid pancreatic neoplasms: a meta-analysis](#)

MJ Hewitt, MJW McPhail, L Possamai, A Dhar... - ... endoscopy, 2012 - Elsevier

... Gastrointestinal Endoscopy. ... A comprehensive literature search was performed by using MEDLINE with search terms endoscopic ultrasound or EUS and fine ... Pentax Medical Company, Montvale, NJ) Curvilinear Echoendoscope with a 22-gauge or 25-gauge needle for the EUS ...

被引用次数: 143 相关文章 所有 6 个版本 引用 保存

nature.com 中的 [HTML]

bpgastro.com 中的 [HTML]

giejournal.org 中的 [HTML]

## Match Overview



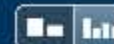

Name of Journal: World Journal of Gastroenterology

ESPS Manuscript NO: 19981

Manuscript Type: TOPIC HIGHLIGHTS

**Endoscopic ultrasonography guided-fine needle aspiration for the diagnosis of solid  
pancreaticobiliary lesions: Clinical aspects to improve the diagnosis**

Hiroyuki Matsubayashi, Toru Matsui, Yohei Yabuuchi, Kenichiro Imai, Masaki Tanaka,

Naomi Kakushima, Keiko Sasaki, Hiroyuki Ono

There are no matching sources for this report.





Endoscopic ultrasonography guided-fine needle aspiration for the diagnosis of sc

网页 图片 视频 新闻 购物 地图 图书

找到约 12,900 条结果

时间不限

过去 1 小时内  
过去 24 小时内  
过去 1 周内  
过去 1 个月内  
过去 1 年内

所有结果

精确匹配

[Endoscopic Ultrasound-Guided Fine Needle Aspiration: From the ...](#)

[www.ncbi.nlm.nih.gov/pmc/articles/PMC4062239/](http://www.ncbi.nlm.nih.gov/pmc/articles/PMC4062239/)

FNA improved the sensitivity and specificity compared to EUS imaging alone in ... by EUS-FNA could be a promising approach for the diagnosis of solid pancreatic masses. ... The first EUS-FNA for cytologic diagnosis of a pancreatic lesion was ... Endoscopic ultrasound (EUS)-guided fine needle aspiration consisting of a ...

[\(endoscopic ultrasound\)-guided fine-needle aspiration \(FNA\)](#)

[www.ncbi.nlm.nih.gov/pmc/articles/PMC4477028/](http://www.ncbi.nlm.nih.gov/pmc/articles/PMC4477028/)

5 Dec 2014 ... Specialized clinical cytology may improve the results of EUS (endoscopic ... aspects to improve the sensitivity of EUS-FNAC in our department. ... all patients undergoing EUS-FNA at our department for diagnostic workup of solid or ... In the latter case, lesions were considered malignant either if a carcinoma ...

[\[PDF\] Onsite cytopathology for endoscopic ultrasoundguided fineneedle ...](#)

[onlinelibrary.wiley.com/doi/10.1002/cncy.21341/pdf](http://onlinelibrary.wiley.com/doi/10.1002/cncy.21341/pdf)

Guided Fine-Needle Aspiration of Solid Pancreatic Masses: Is it Time to ... his clinical practice focuses on pancreatobiliary and interventional endoscopy. Endoscopic ... expanding use of EUS in patients with solid pancreatic lesions. The greatest ... demonstrate that ROSE can increase the diagnostic yield of EUS-FNA.

[Does On-Site Adequacy Assessment by Cytotechnologists Improve ...](#)

[www.serena.unina.it/index.php/jop/article/view/1277](http://www.serena.unina.it/index.php/jop/article/view/1277)

... assessment is stated to improve the diagnostic performance of EUS-FNA. ... the diagnostic accuracy of EUS guided FNA of solid pancreaticobiliary lesions. .... on diagnosis and treatment of pancreatic lesions in current clinical practice.

[\[PDF\] Does On-Site Adequacy Assessment by Cytotechnologists Improve ...](#)

[www.omicsonline.com/.../does-onsite-adequacy-assessment-by-cytotechnologists-](http://www.omicsonline.com/.../does-onsite-adequacy-assessment-by-cytotechnologists-)



Endoscopic ultrasonography guided-fine needle aspiration for the diagnosis of s



网页

图片

新闻

视频

购物

更多 ▾

搜索工具

找到约 12,600 条结果 (用时 0.83 秒)

### Endoscopic Ultrasound-Guided Fine Needle Aspiration ...

[www.ncbi.nlm.nih.gov](http://www.ncbi.nlm.nih.gov) > ... > PubMed Central (PMC) ▾ [翻译此页](#)

作者：MI Costache - 2013 - 被引用次数：19 - 相关文章

FNA improved the sensitivity and specificity compared to EUS imaging alone in ... by EUS-FNA could be a promising approach for the diagnosis of solid pancreatic masses. ... The first EUS-FNA for cytologic diagnosis of a pancreatic lesion was ... Endoscopic ultrasound (EUS)-guided fine needle aspiration consisting of a ...

### (endoscopic ultrasound)-guided fine-needle aspiration (FNA)

[www.ncbi.nlm.nih.gov](http://www.ncbi.nlm.nih.gov) > ... > Literature > PubMed Central (PMC) - [翻译此页](#)

作者：AR Schneider - 2015 - 相关文章

2014年12月5日 - Specialized clinical cytology may improve the results of EUS (endoscopic ... aspects to improve the sensitivity of EUS-FNAC in our department. ... all patients undergoing EUS-FNA at our department for diagnostic workup of solid or ... In the latter case, lesions were considered malignant either if a carcinoma ...

### Basic techniques in endoscopic ultrasound-guided fine ...

[www.ncbi.nlm.nih.gov](http://www.ncbi.nlm.nih.gov) > ... > PubMed Central (PMC) ▾ [翻译此页](#)

作者：S Wani - 2014 - 被引用次数：4 - 相关文章

Keywords: Endoscopic ultrasound, fine-needle aspiration, stylet, suction ... for EUS and EUS-FNA include diagnosis and staging of pancreaticobiliary, ... the objectives of this review are to discuss two key aspects of EUS-FNA: (a) Use of a ... Summary of studies evaluating the role of a stylet during EUS-FNA of solid lesions.

### Onsite cytopathology for endoscopic ultrasoundguided ...

[onlinelibrary.wiley.com/doi/10.1002/cncy.21341/pdf](http://onlinelibrary.wiley.com/doi/10.1002/cncy.21341/pdf) ▾ [翻译此页](#)

作者：DG Forcione - 2013 - 被引用次数：2 - 相关文章

Guided Fine-Needle Aspiration of Solid Pancreatic Masses: Is it Time to ... his clinical