

- Article types
- Clinical Trial
- Review
- Customize ...

No items found.



- Text availability
- Abstract
- Free full text
- Full text

- PubMed Commons
- Reader comments
- Trending articles

- Publication dates
- 5 years
- 10 years
- Custom range...

- Species
- Humans
- Other Animals

Clear all

Show additional filters

Search details

```

("laparoscopy" [MeSH Terms] OR
"laparoscopy" [All Fields] OR
"laparoscopic" [All Fields]) AND
resection[All Fields] AND ("adult"
[MeSH Terms] OR "adult" [All Fields])

```

Search

See more...

Recent Activity

Turn Off Clear

- Laparoscopic resection of adult colon duplication causing intussu... (0) PubMed
- Metabolic profiling of hepatitis B virus-related hepatocellular c... (0) PubMed
- Almagate enema : a novel effective and rapid method for chronic r... (0) PubMed
- Small intestinal bleeding from jejunal angiodysplasia confirmed b... (0) PubMed
- Percutaneous endoscopic gastrostomy under steady pressure automat... (0) PubMed

See more...

GETTING STARTED

- NCBI Education
- NCBI Help Manual

RESOURCES

- Chemicals & Bioassays
- Data & Software

POPULAR

- PubMed
- Bookshelf

FEATURED

- Genetic Testing Registry
- PubMed Health

NCBI INFORMATION

- About NCBI
- Research at NCBI

Name of Journal: *World Journal of Gastroenterology*

ESPS Manuscript NO: 22638

Manuscript Type: CASE REPORT

Laparoscopic resection of adult colon duplication causing intussusception

Kyo K *et al.* Adult colon duplication

Kennoki Kyo, Masaki Azuma, Kazuya Okamoto, Motohiro Nishiyama, Takahiro Shimamura, Atsushi Maema, Motoaki Shirakawa, Toshio Nakamura, Kenji Koda, Hidetaro Yokoyama

Kennoki Kyo, Masaki Azuma, Kazuya Okamoto, Motohiro Nishiyama, Takahiro Shimamura, Atsushi Maema, Motoaki Shirakawa, Toshio Nakamura, Hidetaro Yokoyama, Department of Surgery, Fujieda Municipal General Hospital, Fujieda, Shizuoka 426-8677, Japan

Match Overview

1	Internet 120 words crawled on 17-Aug-2015 www.wjgnet.com	4%
2	CrossCheck 78 words Banchini, Filippo. "Duplication of the transverse colon in a ... adult: Case report and review", <i>World Journal of Gastroente</i>	3%
3	CrossCheck 40 words Chaiyasate, K.. "Colonic duplication associated with ante ... r spinal bar and left-sided inferior vena cava", <i>Surgery</i> , 200	1%



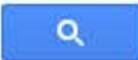

学术搜索

找到约 799 条结果 (用时0.04秒)

文章

我的图书馆

时间不限

2015以来

2014以来

2011以来

自定义范围...

按相关性排序

按日期排序

搜索所有网页

中文网页

简体中文网页

包括专利

包含引用

创建快讯

小提示: 只搜索中文(简体)结果, 可在 学术搜索设置 指定搜索语言

Colorectal duplication in adults: report of seven cases and review of the literature

N Mourra, N Chafai, B Bessoud, V Reveri... - Journal of clinical ..., 2010 - jcp.bmj.com
 ... duplication should be included in the differential diagnosis of all abdominal cystic masses, even in adult patients. Surgical excision is the treatment of choice to avoid any complication ...
 Laparoscopic resection of Y-shaped tubular duplication of the sigmoid colon: report of a case. ...
 被引用次数: 20 相关文章 所有 6 个版本 引用 保存

Laparoscopic resection of appendiceal mucinous cystadenoma

CC Chiu, PL Wei, MT Huang, W Wang... - Journal of ..., 2005 - online.liebertpub.com
 ... 2. Laparoscopy shows the dilated appendix with a wide base and adhesion to ... Laparoscopic resection provides the advantages of good surgical exposure and informa- tion about the ... the fear of tumor rupture and cystic fluid spillage during laparoscopic manipulation, especially ...
 被引用次数: 40 相关文章 所有 5 个版本 引用 保存

Adult Intussusception Detected at CT or MR Imaging: Clinical-Imaging Correlation 1

DM Warshauer, JKT Lee - Radiology, 1999 - pubs.rsna.org
 ... Immunoblastic lymphoma was diagnosed at resection in one patient (Fig 2). Four of the seven ... suggested (Figs 5, 6). One patient in this group underwent exploratory pelvic laparoscopy with lysis ... causes were implicated in the remaining patients, with almost half of adult cases in ...
 被引用次数: 243 相关文章 所有 4 个版本 引用 保存

rsna.org 中的 [HTML]

Enteric duplications presenting as antenatally detected abdominal cysts: is delayed resection appropriate?

PT Foley, N Sithasanan, R McEwing, J Lipsett... - Journal of pediatric ..., 2003 - Elsevier
 ... At 9 months of age, a laparoscopically assisted resection was planned. At preliminary diagnostic laparoscopy, however, the true diagnosis became apparent. ... Giant jejunoileal duplication: Prenatal diagnosis and complete excision without intestinal resection.
 被引用次数: 68 相关文章 所有 7 个版本 引用 保存

Approach to management of intussusception in adults: a new paradigm in the computed tomography era

JD Rea, ME Lockhart, DE Yarbrough... - The American ..., 2007 - ingentaconnect.com
 ... Of note, patients who were explored laparoscopically did not develop incisional hern

[全部](#) [图片](#) [视频](#) [新闻](#) [购物](#) [更多](#) [搜索工具](#)

找到约 27,500 条结果 (用时 0.51 秒)

Google 学术 : Laparoscopic resection of adult colon duplication causing intussusception

Colorectal duplication in adults: report of seven cases ... - Mourra - 被引用次数 : 20

Laparoscopic resection of appendiceal mucinous ... - Chiu - 被引用次数 : 40

Adult Intussusception Detected at CT or MR Imaging: ... - Warshauer - 被引用次数 : 244

Laparoscopic Excision of an Ascending Colon Duplication ...

www.sciencedirect.com/science/article/pii/S2213576615300415 - 翻译此页

作者 : HR Nolan - 2015

2015年11月23日 - We present the case of a large, ascending colon duplication in a ... abdominal distension, gastrointestinal hemorrhage, intussusception ... Colon duplications causing rectal bleeding were reported by Fotiadias et al in two adult ...

PubMed Result

www.ncbi.nlm.nih.gov/pubmed?cmd=Link...pubmed... - 翻译此页

Pedunculated lipoma causing colo-colonic intussusception: a rare case report. bowel obstruction following laparoscopic low anterior resection in an adult.

Duplication cysts: Diagnosis, management, and the role of ...

www.ncbi.nlm.nih.gov > ... > PubMed Central (PMC) ▼ 翻译此页

作者 : R Liu - 2014 - 被引用次数 : 5 - 相关文章

They consist of foregut duplication cysts, small bowel duplication cysts, and [39,48] Jejunal duplication cyst can cause abdominal bloating, constipation, intussusception, ..., Laparoscopic resection of esophageal duplication cyst in an adult.