

全部

图片

购物

视频

新闻

更多

设置

工具

找到约 1,080,000 条结果 (用时 0.94 秒)

Sonographic appearance of the anal ...的图片搜索结果

Formation of hemorrhoids



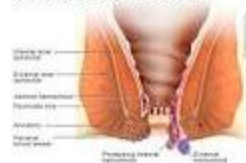

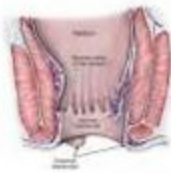

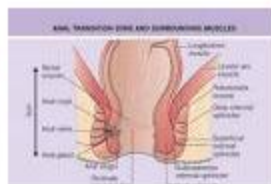

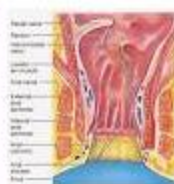

Anatomy


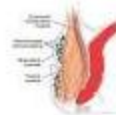

[→ 有关"Sonographic appearance of the anal cushions of hemorrhoid"的更多图片](#)
[举报图片](#)
Transperineal ultrasound in the assessment of haemorrhoids and ...
<https://www.ncbi.nlm.nih.gov/pubmed/20390316> - 翻译此页

作者: AP Zbar - 2010 - 被引用次数: 7 - 相关文章

CONCLUSION: Static transperineal **sonography** measuring the **anal cushion** area is ...Canal/pathology*; Anal Canal/**ultrasonography***; **Hemorrhoids**/pathology* ...**THD Doppler procedure for hemorrhoids: the surgical technique - NCBI**
<https://www.ncbi.nlm.nih.gov> > NCBI > Literature > PubMed Central (PMC) - 翻译此页

作者: C Ratto - 2014 - 被引用次数: 25 - 相关文章

2013年9月12日 - It is mandatory that the prolapsing hemorrhoidal **piles** and **rectal** mucosa ... crystal, which allows a more precise focusing of the **ultrasound** waves and Volume and **appearance** of hemorrhoidal **cushions** are that of patients ...

Hemorrhoids: Background Anatomy, Etiology and Pathophysiology
[view](#) - 翻译此页



33319-Review-check.doc

 Quotes Excluded
 Bibliography Excluded

 11%
 SIMILAR

Name of Journal: *World Journal of Gastroenterology*
ESPS Manuscript NO: 33319

Manuscript Type: ORIGINAL ARTICLE

Basic Study

Sonographic appearance of the anal cushions of hemorrhoids

 A Ba Bai Ke Re MMTJ *et al.* Sonographic appearance of hemorrhoids

 Adilijiang Aimaiti, Ma Mu Ti Jiang A Ba Bai Ke Re, Irshat Ibrahim, Chen Hui,
 Maimaituerxun Tuerdi, Mayinuer

Abstract

AIM

To evaluate the diagnostic value of sonographic scans of the hemorrhoid cushion through different sonographic methods to obtain an early analysis and early intervention.

Match Overview

| | | |
|---|---|-----|
| 1 | Crossref 245 words Richelle JF Felt-Bersma. "Endoanal ultrasound in benign anorectal disorders: clinical relevance and possibilities..." | 4% |
| 2 | Crossref 81 words Miyamoto, H., M. Asanoma, H. Miyamoto, C. Takasu, K. Masamune, and M. Shimada. "Visualization and hypervascularization of internal hemorrhoids by color Doppler ultrasonography..." | 1% |
| 3 | Crossref 60 words A. Reginelli. "Three-dimensional anal endosonography in depicting anal-canal anatomy", <i>La radiologia medica</i> , 2007. | 1% |
| 4 | Crossref 42 words Section Editor: Giuseppe Dodi. "Pelvic floor digest", <i>Techniques in Coloproctology</i> , 12/2006 | 1% |
| 5 | Crossref 39 words Fecal Incontinence, 2007. | 1% |
| 6 | Internet 27 words crawled on 03-Jun-2016 www.wjgnet.com | <1% |
| 7 | Internet 25 words crawled on 13-Mar-2017 www.wjgnet.com | <1% |

[全部](#)[图片](#)[视频](#)[购物](#)[新闻](#)[更多](#)[设置](#)[工具](#)

找到约 3,770,000 条结果 (用时 0.74 秒)

Transperineal ultrasound in the assessment of haemorrhoids and ...

<https://www.ncbi.nlm.nih.gov/pubmed/20390316> - 翻译此页

作者: AP Zbar - 2010 - 被引用次数: 7 - 相关文章

CONCLUSION: Static transperineal **sonography** measuring the **anal cushion** area is ...Canal/pathology*; Anal Canal/**ultrasonography***; Hemorrhoids/pathology* ...

Sonographic appearance of the anal ... 的图片搜索结果

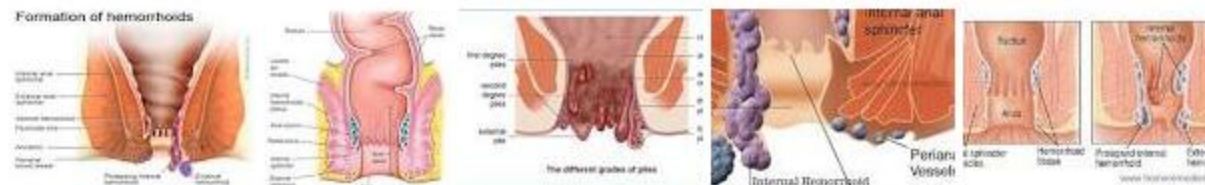

[→ 有关"Sonographic appearance of the anal cushions of hemorrhoids"的更多图片](#)[举报图片](#)

Minimally Invasive Treatment of Advanced Hemorrhoids and ...

<https://www.rroij.com/.../minimally-invasive-treatment-of-advanced-hemorr...> ▼ 翻译此页**Hemorrhoid**, Minimally invasive treatment, **Ultrasound** imaging. ... First-degree haemorrhoids (grade I):The **anal cushions** bleed but do not ... of the anal canal in a 3D-power Doppler angiography **image** by trans-anal ultra-**sonography** [10].

Hemorrhoid - Wikipedia

<https://en.wikipedia.org/wiki/Hemorrhoid> ▼ 翻译此页

找到约 3,310,000 条结果 (用时 0.60 秒)

Transperineal ultrasound in the assessment of haemorrhoids and ...

<https://www.ncbi.nlm.nih.gov/pubmed/20390316> - 翻译此页

作者: AP Zbar - 2010 - 被引用次数: 7 - 相关文章

CONCLUSION: Static transperineal **sonography** measuring the **anal cushion** area is ...

Canal/pathology*; Anal Canal/**ultrasonography***; **Hemorrhoids**/pathology* ...

Sonographic appearance of the anal ... 的图片搜索结果



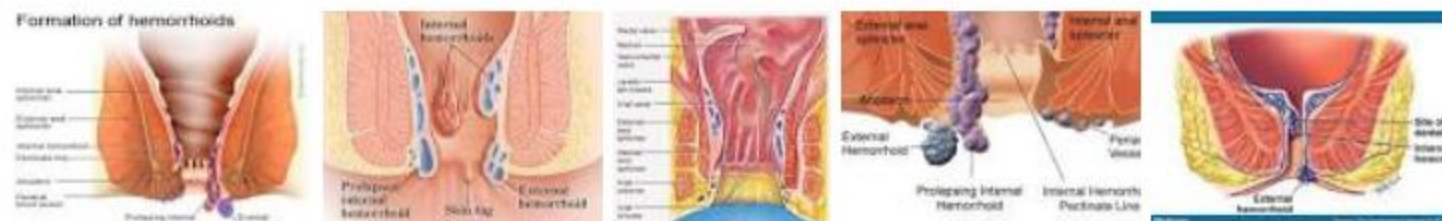

→ 有关“Sonographic appearance of the anal cushions of hemorrhoids”的更多图片

举报图片

Minimally Invasive Treatment of Advanced Hemorrhoids and ...

<https://www.rroij.com/.../minimally-invasive-treatment-of-advanced-hemorr...> ▼ 翻译此页

Hemorrhoid, Minimally invasive treatment, **Ultrasound** imaging. ... First-degree haemorrhoids (grade I): The **anal cushions** bleed but do not prolapse; ... terminal branches of the artery were correlated with the **appearance** of **hemorrhoids** [16].

Hemorrhoids: Background, Anatomy, Etiology and Pathophysiology

emedicine.medscape.com/article/775407-overview ▼ 翻译此页