

11

Name of Journal: *World Journal of Gastroenterology***Manuscript NO:** 42813**Manuscript Type:** ORIGINAL ARTICLE*Retrospective Study***Computed tomography scan imaging in diagnosing acute uncomplicated pancreatitis:
Usefulness *vs* cost**Kothari S *et al.* CT imaging utility in uncomplicated pancreatitis

Shana Kothari, Michael Kalinowski, Matthew Kobeszko, Tarek Almouradi

Abstract**BACKGROUND**

Literature has suggested that imaging is over-utilized in the diagnosis of pancreatitis. If the diagnosis of acute pancreatitis (AP) is established with abdominal pain and increased serum amylase or lipase activity without systemic signs of severe disease,

Match Overview

1	Internet 59 words crawled on 15-Dec-2018 eventscribe.com	2%
2	Crossref 44 words Shinagare, Atul B., Ivan K. Ip, Ali S. Raja, V. Anik Sahni, Peter Banks, and Ramin Khorasani. "Use of CT and MF ...	1%
3	Crossref 26 words Harkirat Singh, Amir Gougol, Rawad Mounzer, Dhiraj Yadav et al. "Which Patients with Mild Acute Pancreatitis F ...	1%
4	Crossref 25 words Gao, Wei, Hong-Xia Yang, and Cheng-En Ma. "The Value of BISAP Score for Predicting Mortality and Severity i ...	1%
5	Crossref 22 words Kyeongman Jeon, Jae-Uk Song, Chi Ryang Chung, Jeong Hoon Yang, Gee Young Suh. "Incidence of hypotensi	1%
6	Internet 16 words crawled on 25-Jul-2017 gi.org	<1%
7	Crossref 15 words "Clinical Vignettes/Case Reports — Obesity", The American Journal of Gastroenterology, 2018	<1%
8	Internet 14 words crawled on 05-Sep-2018 www.annalsgastro.gr	<1%
9	Internet 14 words crawled on 24-May-2016 www.bollettinofilosofico.unina.it	<1%

[全部](#)[图片](#)[视频](#)[购物](#)[新闻](#)[更多](#)[设置](#)[工具](#)

找到约 525,000 条结果 (用时 0.65 秒)

Contrast-enhanced **computed tomography** (CECT) is the standard **imaging** modality for the evaluation of **acute pancreatitis** and its complications. Using non-contrast-enhanced **CT**, clinicians can establish the **diagnosis** and demonstrate fluid collections but cannot evaluate for **pancreatic** necrosis or vascular complications. 2017年2月23日

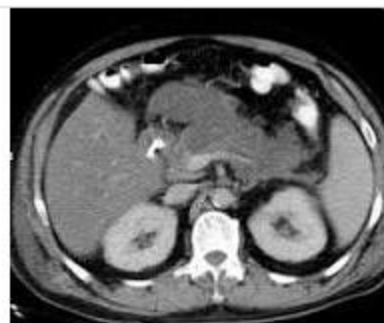

[Acute Pancreatitis Imaging: Overview, Radiography, Computed ...](#)<https://emedicine.medscape.com/article/371613-overview>[? 关于这条结果的详细信息](#)[反馈](#)[Computed tomography and magnetic resonance imaging in the ...](#)[https://www.gastrojournal.org/article/S0016-5085\(03\)02019-5/fulltext](https://www.gastrojournal.org/article/S0016-5085(03)02019-5/fulltext) - 翻译此页

作者: M Arvanitakis - 2004 - 被引用次数: 344 - 相关文章

Patients with AP were investigated by contrast-enhanced **CT** and **MRI** on ... value for the **prognosis** of the disease, **and** has fewer contraindications than **CT**. ... which rules out its **use** in patients with **acute** renal failure **and** may trigger allergic ... **useful** in that **pancreatic** duct disruption is observed in up to 30% of patients with ...

[Acute Pancreatitis Imaging: Overview, Radiography, Computed ...](#)<https://emedicine.medscape.com/article/371613-overview> ▼ 翻译此页

2017年2月23日 - Contrast-enhanced **computed tomography** (CECT) is the standard **imaging** modality for the evaluation of **acute pancreatitis** and its complications. Using non-contrast-enhanced **CT**, clinicians can establish the **diagnosis** and demonstrate fluid collections but cannot evaluate for **pancreatic** necrosis or vascular complications.

[\[PDF\]](#)

全部

图片

视频

新闻

购物

更多

设置

工具

找到约 690,000 条结果 (用时 0.59 秒)

Vscan Extend™ with Dual Probe | Affordable Handheld Ultrasound

www.gehealthcare.co.uk/ultrasound ▼

That enables you to make smart decisions. Simple, Fast, Precise. Learn More! Patient Care. Affordable. Cost Effective. Pocket Size. Types: General Practitioners, Point of Care, Emergency, Home Visits.

[Explore Apps](#) - [Benefits of Ultrasound](#) - [Activate your Vscan](#) - [Contact Us](#)

Google 学术 : CT Scan Imaging in Diagnosing Acute Uncomplicated Pancreatitis: Usefulness vs Cost

Classification of acute pancreatitis—2012: revision of ... - Banks - 被引用次数 : 2545

... guideline: management of acute pancreatitis - Tenner - 被引用次数 : 1149

Acute pancreatitis: interobserver agreement and ... - Lecesne - 被引用次数 : 172

Acute Pancreatitis Imaging: Overview, Radiography, Computed ...

<https://emedicine.medscape.com/article/371613-overview> ▼ [翻译此页](#)

2017年2月23日 - Acute pancreatitis is classified further into mild and severe forms. ... Contrast-enhanced computed tomography (CECT) is the standard imaging ... US is especially useful in the diagnosis of gallstones and follow-up observation of pseudocysts. ... although MRI examination is more time consuming and costly.

[全部](#)[图片](#)[新闻](#)[地图](#)[更多](#)[设置](#)[工具](#)

找到约 537,000 条结果 (用时 0.69 秒)

Google 学术: Computed tomography scan imaging in diagnosing acute uncomplicated pancreatitis: Usefulness vs cost

Classification of acute pancreatitis—2012: revision of ... - Banks - 被引用次数: 2660

... imaging in the assessment of acute pancreatitis - Arvanitakis - 被引用次数: 345

Acute pancreatitis: interobserver agreement and ... - Lecesne - 被引用次数: 174

Acute Pancreatitis Imaging: Overview, Radiography, Computed ...

<https://emedicine.medscape.com/article/371613-overview> ▼ 翻译此页

2017年2月23日 - Contrast-enhanced computed tomography (CECT) is the standard imaging modality for the evaluation of acute pancreatitis and its complications. Using non-contrast-enhanced CT, clinicians can establish the diagnosis and demonstrate fluid collections but cannot evaluate for pancreatic necrosis or vascular complications.

Computed tomography and magnetic resonance imaging in the ...

[https://www.gastrojournal.org/article/S0016-5085\(03\)02019-5/fulltext](https://www.gastrojournal.org/article/S0016-5085(03)02019-5/fulltext) - 翻译此页

作者: M Arvanitakis - 2004 - 被引用次数: 345 - 相关文章

Patients with AP were investigated by contrast-enhanced CT and MRI on ... value for the prognosis of the disease, and has fewer contraindications than CT. ... which rules out its use in patients with acute renal failure and may trigger allergic ... useful in that pancreatic duct disruption is observed in up to 30% of patients with ...

The utility of early cross-sectional imaging to evaluate suspected acute ...

https://www.researchgate.net/.../326376039_The_utility_of_early_cross-secti... - 翻译此页

2018年9月8日 - Exclusion criteria were an etiology of pancreatitis following ... Of the examined CTs, 27 (26.0%) showed no abnormality and 55 (52.9%) revealed uncomplicated pancreatitis. ... Early imaging may lead to unnecessary resource use and patient ... imaging (CT or MRI) in patients with suspected acute mild ...

CT Evaluation of Acute Pancreatitis and its Prognostic Correlation with ...

<https://www.ncbi.nlm.nih.gov/pmc/articles/PMC4963736/> ▼ 翻译此页