



18189-Review

 Quotes Excluded  
 Bibliography Excluded

 14%  
 SIMILAR

## Match Overview



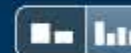

1	<b>CrossCheck</b> 143 words Watari, Jiro, Toshihiko Tomita, Fumihiko Toyoshima, Jun Sakurai, Takashi Kondo, Haruki Asano, Takahisa Yamasaki,	4%
2	<b>Internet</b> 36 words crawled on 09-Jul-2015 <a href="http://www.ddw.org">www.ddw.org</a>	1%
3	<b>CrossCheck</b> 35 words Cheng-Gang Jiang. "Clinicopathologic characteristics and prognosis of signet ring cell carcinoma of the stomach: R...	1%
4	<b>CrossCheck</b> 34 words Matsuo, Taiji, Masanori Ito, Shunsuke Takata, Shinji Tanaka, Masaharu Yoshihara, and Kazuaki Chayama. "Low Prev	1%
5	<b>Internet</b> 31 words crawled on 08-Jun-2015 <a href="http://www.wjgnet.com">www.wjgnet.com</a>	1%
6	<b>CrossCheck</b> 28 words Jiro Watari. "Biomarkers predicting development of metachronous gastric cancer after endoscopic resection: an an...	1%

Watari J, et al. 1

5

Name of journal: World Journal of Gastrointestinal Endoscopy

ESPS Manuscript NO: 18189

Columns: Original Article

Retrospective study

2

 Diagnosis of small intramucosal signet ring cell carcinoma of the stomach by  
 non-magnifying narrow-band imaging: A pilot study

2

 Jiro Watari, Toshihiko Tomita, Hisatomo Ikehara, Masato Taki, Tomohiro  
 Ogawa, Takahisa Yamasaki, Takashi Kondo, Fumihiko Toyoshima, Jun Sakurai,  
 Tomoaki Kono, Katsuyuki Tozawa, Yoshio Ohda, Tadayuki Oshima, Hirokazu  
 Fukui, Seiichi Hirota, Hiroto Miwa

Abstract

10

 AIM: Intramucosal signet ring cell carcinoma (SRC)  $\leq 2$  cm in diameter, for  
 which endoscopic submucosal dissection (ESD) is indicated, is very difficult to

[网页](#)[图片](#)[新闻](#)[视频](#)[更多 ▾](#)[搜索工具](#)

找到约 728 条结果 (用时 0.91 秒)

### Definition and Staging of Early Esophageal, Gastric and ...

[www.ghrnet.org/index.php/JT/article/view/775/889](http://www.ghrnet.org/index.php/JT/article/view/775/889) ▾ [翻译此页](#)

作者: N Eleftheriadis - 2014 - [相关文章](#)

2014年7月18日 - Accurate **diagnosis** of gastrointestinal (GI) cancer in early stages, endoscopically ... with high-resolution, **magnification** endoscopy and **narrow band imaging** (NBI) .... In **stomach**, no risk of lymph node metastases was found for **gastric** m3, sm1 ... **Signet ring cell carcinoma** and poorly differentiated carcinoma ...

### References in Advanced endoscopic imaging for gastric ...

[www.bpgastro.com/article/S1521-6918\(14\)00153.../references](http://www.bpgastro.com/article/S1521-6918(14)00153.../references) ▾ [翻译此页](#)

Advanced endoscopic imaging for **gastric** cancer assessment: New insights with ....  
**Magnifying narrow-band imaging** versus **magnifying** white-light imaging for the differential diagnosis of **gastric small** depressive lesions: a prospective **study**. .... M., Meroni, E.  
**Signet ring cell carcinoma** of the **stomach**: correlation between ...

### Prevention of gastrointestinal cancer by surveillance ...

[www.ncbi.nlm.nih.gov](http://www.ncbi.nlm.nih.gov) > ... > [Literature](#) > [PubMed Central \(PMC\)](#) - [翻译此页](#)

作者: R Lambert - 2010 - 被引用次数: 1 - [相关文章](#)

2010年6月10日 - Squamous **cell cancer** is much more common than adenocarcinoma. .... as in the **Narrow Band Imaging** (NBI) or FICE techniques [20–26]. .... poorly differentiated **intra-mucosal** carcinoma with **signet ring** cells; - well .... **Narrow-band imaging** in the **diagnosis** of colorectal mucosal lesions: a **pilot study**.



网页

图片

新闻

视频

更多 ▾

搜索工具

找到约 1,440 条结果 (用时 0.89 秒)

### Definition and Staging of Early Esophageal, Gastric and ...

[www.ghrnet.org/index.php/JT/article/view/775/889](http://www.ghrnet.org/index.php/JT/article/view/775/889) ▾ 翻译此页

作者: N Eleftheriadis - 2014 - 相关文章

2014年7月18日 - Accurate **diagnosis** of gastrointestinal (GI) cancer in early stages, endoscopically ... with high-resolution, **magnification** endoscopy and **narrow band imaging** (NBI) .... In **stomach**, no risk of lymph node metastases was found for **gastric** m3, sm1 ... **Signet ring cell carcinoma** and poorly differentiated carcinoma ...

### Endoscopic features of early-stage signet-ring-cell ...

[www.ncbi.nlm.nih.gov](http://www.ncbi.nlm.nih.gov) > ... > Literature > PubMed Central (PMC) - 翻译此页

作者: C Phalanusitthepha - 2015

2015年6月25日 - Keywords: **Signet ring** cells, Early **gastric** cancer, **Magnification** ... Early **diagnosis** of **signet ring cell carcinoma** is therefore critical to ... **magnifying** endoscope and **narrow band imaging** (NBI) technology may ... **No** statistical tests were performed. ... Our **study** is limited by its retrospective design and the **small** ...

### Intramucosal Signet Ring Cell Gastric Cancer Diagnosed 15 ...

[www.hindawi.com/journals/crim/2015/479625/](http://www.hindawi.com/journals/crim/2015/479625/) ▾ 翻译此页

作者: K Taniuchi - 2015

2015年6月8日 - The size and shape of **intramucosal signet ring gastric cancer** in this case ... than other forms of **gastric cancer** [5]; however, recent **studies** from Asia ...

[网页](#)[图片](#)[新闻](#)[视频](#)[更多 ▾](#)[搜索工具](#)

找到约 1,500 条结果 (用时 0.68 秒)

### Definition and Staging of Early Esophageal, Gastric and ...

[www.ghrnet.org/index.php/JT/article/view/775/889](http://www.ghrnet.org/index.php/JT/article/view/775/889) ▾ 翻译此页

作者: N Eleftheriadis - 2014 - [相关文章](#)

2014年7月18日 - Accurate **diagnosis** of gastrointestinal (GI) cancer in early stages, endoscopically ... with high-resolution, **magnification** endoscopy and **narrow band imaging** (NBI) .... In **stomach**, no risk of lymph node metastases was found for **gastric** m3, sm1 ... **Signet ring cell carcinoma** and poorly differentiated carcinoma ...

### Endoscopic features of early-stage signet-ring-cell ...

[www.ncbi.nlm.nih.gov](http://www.ncbi.nlm.nih.gov) > ... > Literature > PubMed Central (PMC) - 翻译此页

作者: C Phalanusitthepha - 2015

2015年6月25日 - Keywords: **Signet ring** cells, Early **gastric** cancer, **Magnification** ... Early **diagnosis** of **signet ring cell carcinoma** is therefore critical to ... **magnifying** endoscope and **narrow band imaging** (NBI) technology may ... **No** statistical tests were performed. ... Our **study** is limited by its retrospective design and the **small**...

### Intramucosal Signet Ring Cell Gastric Cancer Diagnosed 15 ...

[www.hindawi.com/journals/crim/2015/479625/](http://www.hindawi.com/journals/crim/2015/479625/) ▾ 翻译此页

作者: K Taniuchi - 2015

2015年6月8日 - The size and shape of **intramucosal signet ring gastric cancer** in this case ... than other forms of **gastric cancer** [5]; however, recent **studies** from Asia ... Additionally, **image**-enhanced EGD using the **narrow-band** light method did **not** ... The **tumor cells** showed **signet ring cell** components (low **magnification** ...

### Usefulness of Magnifying Endoscopy with Narrow-Band ...

[www.hindawi.com/journals/grp/2013/217695/](http://www.hindawi.com/journals/grp/2013/217695/) ▾ 翻译此页

作者: D Kikuchi - 2013 - 被引用次数: 10 - [相关文章](#)

2012年12月10日 - In early **gastric** cancer, depth of tumor invasion and tumor margin are **Magnifying** endoscopy with the **narrow-band imaging** (ME-NBI) is a ... The primary