



27934-Review

Quotes Included
Bibliography Included

0%
SIMILAR

Match Overview



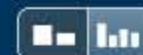

1

Name of Journal: *World Journal of Gastrointestinal Pathophysiology*

ESPS Manuscript NO: 27934

Manuscript Type: Original Article

Retrospective Study

Microscopic colitis in patients with mild duodenal damage: A new clinical and pathological entity ("Lymphocytic Enterocolitis")?

Gabriele Antonio Bonagura, Davide Giuseppe Ribaldone, Sharmila Fagoonee, Nicoletta Sapone, Gian Paolo Caviglia, Giorgio Maria Saracco, Marco Astegiano, Rinaldo Pellicano

Abstract

AIM: To evaluate the potential association between mild duodenal damage and

There are no matching sources for this report

[全部](#)[新闻](#)[图片](#)[视频](#)[更多 ▾](#)[搜索工具](#)

找到约 199 条结果 (用时 0.62 秒)

Modern Pathology - Histopathological Features of the Terminal Ileum ...

www.nature.com > [Journal home](#) > [Archive](#) > [Original Articles](#) ▾ [翻译此页](#)

作者: V Padmanabhan - 2003 - 被引用次数: 47 - [相关文章](#)

Collagenous colitis, ileal villous atrophy, Lymphocytic colitis, Terminal ileum ... colitis (1, 3, 4, 5, 6, 7) consist of a spectrum of related clinicopathological **entities**. ... **Duodenal** biopsies were available for review in eight **patients** (four with ... Another showed **mild damage** to the surface epithelium but without villous blunting.

The Differential Diagnosis of Colitis in Endoscopic Biopsy Specimens ...

www.archivesofpathology.org > ... > [August 2012](#) ▾ [翻译此页](#)

作者: LA Cerilli - 2012 - 被引用次数: 11 - [相关文章](#)

2012年7月31日 - Presented at the **New** Frontiers in **Pathology**: An Update for Practicing ... surface epithelium for the changes of lymphocytic colitis (LC) or **collagenous colitis** (CC). ... If the **patient's** symptoms persist, then (from a **clinical** perspective) it may be difficult Surface epithelial **damage** and increased lamina propria ...

[PDF] The Differential Diagnosis of Colitis in Endoscopic Biopsy Specimens

https://www.seap.es/c/document_library/get_file?uuid=207744b6-5c36... ▾ [翻译此页](#)

damage the bowel through direct mucosal invasion, others produce toxins, ... **Patients** with **collagenous colitis** (CC) present with a history of chronic watery ... There is considerable overlap of both the **clinical** and **pathologic** features of ... **lymphocytic enterocolitis**, although some authors have raised the possibility that these.

Histopathological Features of the Terminal Ileum in Lymphocytic and ...

https://www.researchgate.net/.../10895668_Histopathological_Features_of_th... - [翻译此页](#)

Article in **Modern Pathology** 16(2):115-9 - February 2003 with 21 Reads ... Seven of 14 **patients** with **collagenous colitis** and 14 of 18 **patients** with ... colitis and in three cases of **collagenous colitis** and

[全部](#)[新闻](#)[图片](#)[视频](#)[更多 ▾](#)[搜索工具](#)

找到约 198 条结果 (用时 0.60 秒)

Modern Pathology - Histopathological Features of the Terminal Ileum ...

www.nature.com > [Journal home](#) > [Archive](#) > [Original Articles](#) ▾ [翻译此页](#)

作者: V Padmanabhan - 2003 - 被引用次数: 47 - [相关文章](#)

Collagenous colitis, ileal villous atrophy, Lymphocytic colitis, Terminal ileum ..., colitis (1, 3, 4, 5, 6, 7) consist of a spectrum of related clinicopathological **entities**. ... **Duodenal** biopsies were available for review in eight **patients** (four with ... Another showed **mild damage** to the surface epithelium but without villous blunting.

The Differential Diagnosis of Colitis in Endoscopic Biopsy Specimens ...

www.archivesofpathology.org > ... > August 2012 ▾ [翻译此页](#)

作者: LA Cerilli - 2012 - 被引用次数: 11 - [相关文章](#)

2012年7月31日 - Presented at the **New** Frontiers in **Pathology**: An Update for Practicing ... surface epithelium for the changes of lymphocytic colitis (LC) or **collagenous colitis** (CC). ... If the **patient's** symptoms persist, then (from a **clinical** perspective) it may be difficult Surface epithelial **damage** and increased lamina propria ...

[PDF] The Differential Diagnosis of Colitis in Endoscopic Biopsy Specimens

https://www.seap.es/c/document_library/get_file?uuid=207744b6-5c36... ▾ [翻译此页](#)

damage the bowel through direct mucosal invasion, others produce toxins. ... **Patients** with **collagenous colitis** (CC) present with a history of chronic watery ... There is considerable overlap of both the **clinical** and **pathologic** features of ... **lymphocytic enterocolitis**, although some authors have raised the possibility that these.

Histopathological Features of the Terminal Ileum in Lymphocytic and ...

https://www.researchgate.net/.../10895668_Histopathological_Features_of_th... - [翻译此页](#)

Article in **Modern Pathology** 16(2):115-9 - February 2003 with 21 Reads ... Seven of 14 **patients** with **collagenous colitis** and 14 of 18 **patients** with ... colitis and in three cases of **collagenous colitis** and

[全部](#)[新闻](#)[图片](#)[地图](#)[更多 ▾](#)[搜索工具](#)

找到约 206 条结果 (用时 0.64 秒)

Modern Pathology - Histopathological Features of the Terminal Ileum ...

www.nature.com > [Journal home](#) > [Archive](#) > [Original Articles](#) ▾ [翻译此页](#)

作者: V Padmanabhan - 2003 - 被引用次数: 48 - 相关文章

Collagenous colitis, ileal villous atrophy, Lymphocytic colitis, Terminal ileum ... colitis (1, 3, 4, 5, 6, 7) consist of a spectrum of related clinicopathological entities. ... Duodenal biopsies were available for review in eight patients (four with ... Another showed mild damage to the surface epithelium but without villous blunting.

Histopathological Features of the Terminal Ileum in Lymphocytic and ...

https://www.researchgate.net/.../10895668_Histopathological_Features_of_th... - [翻译此页](#)

Article in Modern Pathology 16(2):115-9 · February 2003 with 21 Reads ... Seven of 14 patients with collagenous colitis and 14 of 18 patients with ... colitis and in three cases of collagenous colitis and epithelial damage with ... logical entities. Academy of Pathologists meeting in New Orleans, Louisiana, in March. 2000.

The Differential Diagnosis of Colitis in Endoscopic Biopsy Specimens ...

www.archivesofpathology.org > ... > August 2012 ▾ [翻译此页](#)

作者: LA Cerilli - 2012 - 被引用次数: 11 - 相关文章

2012年7月31日 - Presented at the New Frontiers in Pathology: An Update for Practicing ... surface epithelium for the changes of lymphocytic colitis (LC) or collagenous colitis (CC). ... If the patient's symptoms persist, then (from a clinical perspective) it may be difficult Surface epithelial damage and increased lamina propria ...

[PDF] The Differential Diagnosis of Colitis in Endoscopic Biopsy Specimens

https://www.seap.es/c/document_library/get_file?uuid=207744b6-5c36... ▾ [翻译此页](#)

damage the bowel through direct mucosal invasion, others produce toxins, ... Patients with collagenous colitis (CC) present with a history of chronic watery ... There is considerable overlap of both the clinical and pathologic features of lymphocytic enterocolitis although some authors have raised the possibility