0 WÛ

World Journal of **Gastrointestinal** Oncology

Submit a Manuscript: https://www.f6publishing.com

World J Gastrointest Oncol 2024 February 15; 16(2): 563-570

DOI: 10.4251/wjgo.v16.i2.563

ISSN 1948-5204 (online)

CASE REPORT

Early adenocarcinoma mixed with a neuroendocrine carcinoma component arising in the gastroesophageal junction: A case report

Yu-Qing Cheng, Geng-Fang Wang, Xiao-Li Zhou, Min Lin, Xin-Wen Zhang, Qin Huang

Specialty type: Oncology

Provenance and peer review: Unsolicited article; Externally peer reviewed.

Peer-review model: Single blind

Peer-review report's scientific quality classification

Grade A (Excellent): 0 Grade B (Very good): 0 Grade C (Good): C Grade D (Fair): 0 Grade E (Poor): 0

P-Reviewer: Ullah K, Pakistan

Received: November 7, 2023 Peer-review started: November 7, 2023

First decision: December 4, 2023 Revised: December 9, 2023 Accepted: January 4, 2024 Article in press: January 4, 2024 Published online: February 15, 2024



Yu-Qing Cheng, Geng-Fang Wang, Xiao-Li Zhou, Xin-Wen Zhang, Qin Huang, Department of Pathology, The Affiliated Changzhou No. 2 People's Hospital of Nanjing Medical University, Changzhou 213164, Jiangsu Province, China

Min Lin, Gastroenterology Center, The Affiliated Changzhou No. 2 People's Hospital of Nanjing Medical University, Changzhou 213164, Jiangsu Province, China

Xin-Wen Zhang, Graduate School, Dalian Medical University, Dalian 116044, Liaoning Province, China

Qin Huang, Department of Pathology, Beth Israel Deaconess Medical Center and Harvard Medical School, Boston, MA 02215, United States

Corresponding author: Qin Huang, MD, PhD, Chief Doctor, Department of Pathology, the Affiliated Changzhou No. 2 People's Hospital of Nanjing Medical University, No. 68 Gehu Road, Wujin District, Changzhou 213164, Jiangsu Province, China. qinhuang0122@gmail.com

Abstract

BACKGROUND

Early adenocarcinoma mixed with a neuroendocrine carcinoma (NEC) component arising in the gastroesophageal junctional (GEJ) region is rare and even rarer in young patients. Here, we report such a case in a 29-year-old Chinese man.

CASE SUMMARY

This patient presented to our hospital with a 3-mo history of dysphagia and regurgitation. Upper endoscopy revealed an elevated nodule in the distal esophagus 1.6 cm above the GEJ line, without Barrett's esophagus or involvement of the gastric cardia. The nodule was completely resected by endoscopic submucosal dissection (ESD). Pathological examination confirmed diagnosis of intramucosal adenocarcinoma mixed with an NEC component, measuring 1.5 cm. Immunohistochemically, both adenocarcinoma and NEC components were positive for P53 with a Ki67 index of 90%; NEC was positive for synaptophysin and chromogranin. Next-generation sequencing of 196 genes demonstrated a novel germline mutation of the ERCC3 gene in the DNA repair pathway and a germline mutation of the RNF43 gene, a common gastric cancer driver gene, in addition to pathogenic somatic mutations in P53 and CHEK2 genes. The patient was alive without evidence of the disease 36 mo after ESD.

CONCLUSION



WJGO | https://www.wjgnet.com

Early adenocarcinoma with an NEC component arising in the distal esophageal side of the GEJ region showed evidence of gastric origin.

Key Words: Adenocarcinoma; Neuroendocrine carcinoma; Gastroesophageal junction; Next generation sequencing; Case report

©The Author(s) 2024. Published by Baishideng Publishing Group Inc. All rights reserved.

Core Tip: We report a 29-year-old man with a 1.5-cm intramucosal adenocarcinoma with a neuroendocrine carcinoma component, which arose in the columnar-lined esophagus within 1.6 cm above the gastroesophageal junction (GEJ), without Barrett's esophagus. Next-generation sequencing revealed a novel germline mutation of the ERCC3 gene in the DNA repair pathway of gastric cancer and a germline mutation of the RNF43 gene as a tumor suppressor in gastric cancer. Our findings suggest this early-onset GEJ carcinoma originated from gastric cardiac mucosa with genetic abnormalities involved in the DNA repair pathway.

Citation: Cheng YQ, Wang GF, Zhou XL, Lin M, Zhang XW, Huang Q. Early adenocarcinoma mixed with a neuroendocrine carcinoma component arising in the gastroesophageal junction: A case report. World J Gastrointest Oncol 2024; 16(2): 563-570 URL: https://www.wjgnet.com/1948-5204/full/v16/i2/563.htm DOI: https://dx.doi.org/10.4251/wjgo.v16.i2.563

INTRODUCTION

Esophageal carcinoma is the eighth most frequently occurring cancer and the sixth leading cause of cancer-related deaths worldwide[1]. In China, esophageal carcinoma remains a major health risk, ranking the fifth in cancer incidence and the fourth in cancer mortality[1]. However, the histological type of esophageal carcinoma varies geographically. For instance, esophageal adenocarcinoma (EAC) is predominant in North America and Europe, where the incidence increases steadily [2-4]. In China, however, esophageal squamous cell carcinoma remains the most prevalent[1], whereas EAC accounts for only 1%-4% of esophageal carcinomas[5-7], among which, < 1% occur in patients aged < 40 years[8]. In Chinese patients, most gastroesophageal junctional (GEJ) carcinomas represent the proximal extension of gastric cardiac cancers, unlike those in the patients from western countries[9], where GEJ adenocarcinoma is largely classified as part of EAC. In this case report, we analyzed the histopathological and genetic characteristics of an adenocarcinoma mixed with a neuroendocrine carcinoma (NEC) component arising on the distal esophageal side of the GEJ in a 29-year-old man.

CASE PRESENTATION

Chief complaints

A previously healthy 29-year-old man complained of dysphagia and gastroesophageal reflux symptoms for 3 mo.

History of present illness

A previously healthy 29-year-old man complained of dysphagia and gastroesophageal reflux symptoms for 3 mo.

History of past illness

The patient denied any specific personal past medical history. He denied alcohol or tobacco abuse. He had no history of Barrett's esophagus.

Personal and family history

The patient denied a family history of cancer.

Physical examination

All vital signs were stable and physical examination revealed no notable abnormalities. His body mass index was 20.22 kg/m^2 .

Laboratory examinations

Preoperative serum tumor markers, such as a-fetoprotein, neuron-specific enolase, carcinoembryonic antigen, carbohydrate antigen (CA)19-9, CA724 and CA50, were all within normal limits. Helicobacter pylori (H. pylori) testing (13C urea breath test) was negative.



WJGO | https://www.wjgnet.com

Imaging examinations

Endoscopic ultrasonography demonstrated a hypoechoic nodule without the sign of submucosal invasion. Neither distant metastasis nor lymph node involvement was seen on the thoracoabdominal enhanced computed tomography.

Endoscopic examinations

Esophagogastroduodenoscopy in our hospital revealed an elevated small nodular lesion on the esophageal side of the GEJ line without involvement of the proximal gastric cardia under white-light endoscopy (Figure 1). The lesion was surrounded by a short stretch of salmon-red columnar metaplastic esophageal mucosa at a maximum distance of 1.6 cm above the GEJ line. The rest of the esophageal mucosa was unremarkable. No evidence of Barrett's esophagus in the distal esophagus was noted. Preoperative narrow-band imaging endoscopy showed dilatation and irregular meandering of blood vessels in the lesion along with a demarcation line separating the neoplastic and non-neoplastic mucosae.

Histopathological examinations

A biopsy of the lesion was performed and diagnosed histopathologically as high-grade glandular dysplasia. After preoperative routine workups, this lesion was completely resected by endoscopic submucosal dissection (ESD). In the ESD resected specimen, a type 0-IIa + IIc lesion measured 11 mm 6 mm grossly. Microscopically, the entire tumor arose in the columnar-lined esophagus (15 mm maximum length), which was confirmed by the presence of submucosal esophageal glands (Figure 2A). The tumor was poorly differentiated in most parts, with only a minor component of moderately differentiated adenocarcinoma (Figure 2B). A small portion of the tumor < 0.1 cm exhibited nuclear features of neuroendocrine differentiation (Figure 2C), including sheets and nests of smaller cells with hyperchromatic nuclei, powdery chromatin patterns, and scant cytoplasm (Figure 2D). No necrosis was noted. The mitotic rate was 4/highpower field. A few dysplastic glands with goblet cells were identified in the adjacent benign metaplastic mucosa (Figure 2E). In the distal part of the specimen, benign gastric cardiac mucosa with a maximum length of 4 mm showed mild chronic inflammation, but no evidence of atrophy or intestinal metaplasia. By routine immunohistochemistry, caudal type homeobox 2 was weakly positive for moderately differentiated adenocarcinoma, but negative for the poorly differentiated adenocarcinoma component (Figure 2F). In contrast, mucin 5AC was diffusely positive for poorly differentiated adenocarcinoma, but only focally positive for moderately differentiated adenocarcinoma (Figure 2G). Chromogranin and synaptophysin were diffusely positive for the cells with neuroendocrine features, but negative for adenocarcinoma (Figure 2H). The Ki-67 proliferative index was approximately 90% for both adenocarcinoma and NEC components (Figure 2I). p53 immunostaining was strongly positive in both components (Figure 2I). The tumor retained nuclear expression of MLH1, PMS2, MSH2, and MSH6. The carcinoma was HER2-negative with a score of 1⁺. The tumor invaded only muscularis mucosae without the evidence of submucosal, gastric cardiac, lymphovascular, and perineural invasion. Both the lateral and vertical margins of resection were free of dysplasia and carcinoma.

Molecular pathology examinations

Tumor genetic analysis by next-generation sequencing (NGS) was performed using a 196-gene panel (Genenseeq Technology, 196-cancer-relevant-gene, Nanjing, China) on the Illumina MiSeq platform. NGS data analysis identified 12 genetic mutations; two of which were germline mutations. The novel germline mutation at ERCC3 c.2333A>G was identified, which is in the DNA repair pathway of gastric cancer. The scores of the SIFT and PolyPhen-2 analyses were 0.426 and 0.034, respectively, and predicted the impact of the amino acid substitution of lysine as tolerated and benign. Another germline mutation at RNF43 c.434G>A was also identified. In somatic mutations, pathogenic mutations in TP53 and CHEK2 genes were discovered with allele frequencies of 10.43% and 1.38%, respectively. Other somatic mutations in FANCD2, PALB2, ROS1, PIK3CA, RAD51B, PTEN and BRCA2 genes were found with allele frequencies < 3% (Table 1).

FINAL DIAGNOSIS

The patient was diagnosed with intramucosal poorly differentiated tubular adenocarcinoma mixed with a minor (<1%) NEC component.

TREATMENT

En bloc resection of the lesion along with the GEJ was achieved with ESD.

OUTCOME AND FOLLOW-UP

The postoperative course was uneventful. Follow-up esophagogastroduodenoscopy was conducted at 6, 12, 24 and 35 mo after ESD with negative results. A repeated ¹³C urea breath test at 33 mo after ESD remained negative. Routine computed topography was repeated at 6, 12 and 24 mo after ESD with unremarkable findings. The patient was alive without evidence of the disease 36 mo after ESD resection.



Table 1 Mutations found in early adenocarcinoma mixed with a neuroendocrine carcinoma component by next-generation sequencing analysis

Gene name	Mutation type	Reference allele	Observed allele	cDNA changed	Amino acid change	Variant type	Exon	Clinical significance	Allele frequency (%)
ERCC3	Germline	Т	С	c.2333A>G	p.K778R	Missense	15	Uncertain significance	50.56
RNF43	Germline	С	Т	c.434G>A	p.R145Q	Missense	4	Likely benign	44.79
TP53	Somatic	С	Т	c.853G>A	p.E285K	Missense	8	Pathogenic/likely pathogenic	10.43
ERCC3	Somatic	G	А	c.377C>T	p.A126V	Missense	3	Uncertain significance	2.24
FANCD2	Somatic	G	А	c.4297G>A	p.E1433K	Missense	44	Uncertain significance	1.42
CHEK2	Somatic	G	А	c.538C>T	p.R180*	Stop gained	4	Pathogenic	1.38
PALB2	Somatic	С	Т	c.2986G>A	p.E996K	Missense	9	Uncertain significance	1.33
ROS1	Somatic	С	Т	c.4252G>A	p.V1418I	Missense	26	Uncertain significance	1.30
PIK3CA	Somatic	G	А	c.436G>A	p.V146I	Missense	2	Uncertain significance	1.24
RAD51B	Somatic	G	А	c.140G>A	p.R47Q	Missense	3	Uncertain significance	1.16
PTEN	Somatic	G	А	c.698G>A	p.R233Q	Missense	7	Uncertain significance	1.12
BRCA2	Somatic	С	А	c.2557C>A	p.Q853K	Missense	11	Likely benign	1.06

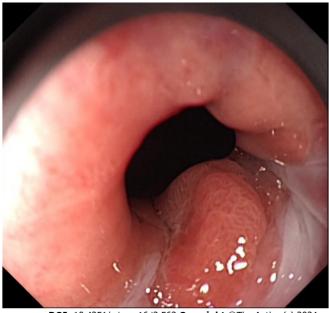

DOI: 10.4251/wjgo.v16.i2.563 Copyright ©The Author(s) 2024.

Figure 1 A representative upper endoscopic image of a tumor in the gastroesophageal junction. An elevated mucosal lesion was found endoscopically in the distal esophageal side of the gastroesophageal junction. The metaplastic columnar epithelium extended focally in the distal esophagus above the gastroesophageal junction.

DISCUSSION

GEJ carcinoma in China is also known as gastric cardiac carcinoma, and not associated with EAC, which is rare in China [9]. A previous study of 5401 esophageal cancers in an endemic region of China identified only 217 (4%) cases of EAC, with the youngest patient aged 44 years[6]. Another study identified EAC in only 2% of 204 resection cases of distal esophageal carcinomas in China[5]. In general, EAC rarely occurs in patients < 40 years, even in western countries. According to two studies in American patients[10,11], young patients with EAC under the age of 40 years accounted for 5%, among which only two of 1146 patients were in their second decade of life. The pathogenesis mechanisms of this cancer in young patients remain unknown.

Baishideng® WJGO | https://www.wjgnet.com

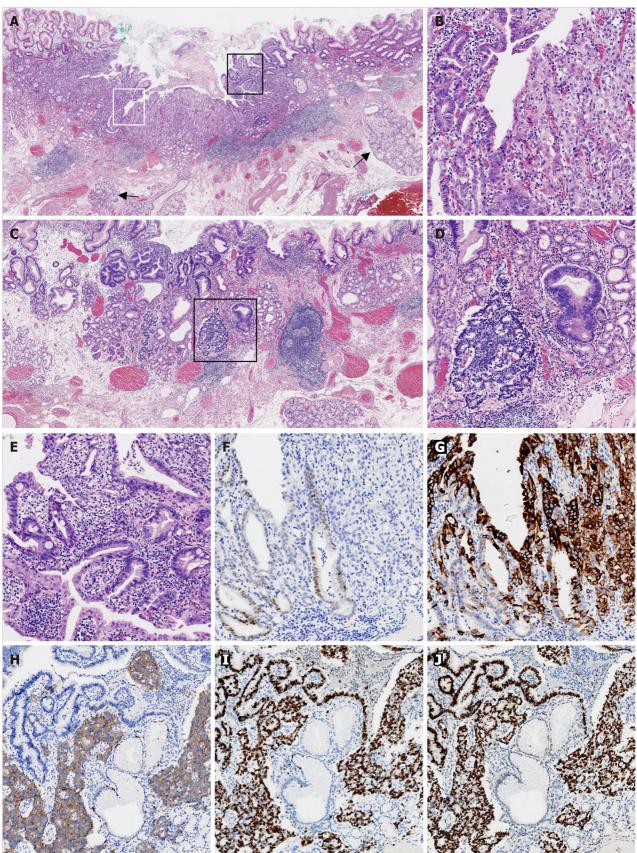

DOI: 10.4251/wjgo.v16.i2.563 Copyright ©The Author(s) 2024.

Figure 2 Histological findings of poorly differentiated adenocarcinoma mixed with a neuroendocrine carcinoma component. A: Submucosal esophageal glands (arrow) were observed, indicating the distal esophageal location (× 20); B: The area defined by the white rectangle in Figure 2A was enlarged and showed the mixture of moderately (left) and poorly (right) differentiated adenocarcinomas (× 100); C: Adenocarcinoma with a neuroendocrine carcinoma (NEC) component arose in the cardiac mucosa (× 20); D: The area in the black rectangle in Figure 2C exhibited a mixture of adenocarcinoma (right) with NEC (left; × 100); E: The area defined by the black rectangle in Figure 2A was enlarged and demonstrated glandular dysplasia with goblet cells (× 100); F: CDX2 was weakly

Jaishideng® WJGO | https://www.wjgnet.com

immunoreactive in moderately differentiated adenocarcinoma and immunonegative in poorly differentiated adenocarcinoma (× 100); G: Mucin 5AC was diffusely immunopositive in poorly differentiated adenocarcinoma and focally immunopositive in moderately differentiated adenocarcinoma (× 100); H: Synaptophysin was diffusely immunopositive in NEC, but immunonegative in adenocarcinoma (× 100); I: The Ki-67 proliferative index was approximately 90% for both the adenocarcinoma and NEC components (x 100); J: p53 was diffusely immunopositive for the adenocarcinoma and NEC components (x 100). All controls stains were adequate.

In Chinese patients, the epicenters of carcinomas that involve the GEJ are most frequently located in the proximal stomach, rather than in the distal esophagus [9]. Moreover, long segment columnar-lined esophagus is rare in Chinese patients, unlike in western patients [6,9,12]. The vast majority of GEJ tumor resection cases with intestinal metaplasia in Chinese patients are the extension of intestinal metaplasia from the adjacent gastric cardia because of the continuity of cardiac mucosa from the gastric cardia to the distal esophagus up to 1.6 cm above the GEJ line [5,13]. In the present case, the tumor was entirely located on the distal esophageal side of the GEJ line without invading the gastric cardia. The adjacent benign mucosa was cardiac mucosa with intestinal metaplasia and focal dysplasia, suggesting the origin of this mixed carcinoma in cardiac mucosa, rather than a proximal extension of *H. pylori* gastric carditis, which are commonly seen in Chinese patients.

Similar to histological variants in proximal gastric carcinoma (gastric cardiac carcinoma), GEJ carcinomas in Chinese patients also vary widely in histology, including NEC[5,9]. The mixed NEC component in the present case was small in size, with a high Ki-67 index and strong p53 immunoreactivity, showing TP53 gene missense mutation revealed by NGS analysis, which supports the diagnosis of NEC, but not grade 3 neuroendocrine tumor. In our young patient, the tumor arose in cardiac glands, as described previously [14-17], which is unusual, since esophageal NEC is more commonly mixed with squamous cell carcinoma in Chinese patients^[18], rather than EAC in American patients^[19]. Although there were reports of esophageal carcinoma with mixed adenocarcinoma and NEC components, without the evidence of background columnar-lined esophagus, it might be due to the possibility of destruction of columnar-lined esophagus by advanced large tumors[20,21].

To the best of our knowledge, the present case is the first report of an early-onset early GEJ adenocarcinoma mixed with a small NEC component, with NGS analysis in 196 genes. Somatic mutations of *RNF43*, which encodes an E3 ubiquitin ligase that negatively regulates Wnt signaling, are frequently revealed in gastric carcinomas, but not in esophageal carcinomas[22,23]. EAC also shows lower APC gene mutation rates than gastric carcinomas, suggesting a less prominent role of Wnt/ β -catenin in EAC tumorigenesis[24]. The germline mutation in the RNF43 gene in our case supports the origin of gastric cardiac mucosa. The association between ERCC3 gene, which encodes an ATP-dependent DNA helicase that functions in nucleotide excision repair, and drug resistance in human gastric cancer cells has been reported[25]. Similar ERCC3 gene mutation has also been reported to be associated with ovarian cancer[26]. One of the two pathogenic somatic mutated genes in our case was P53, a well-known driver gene in gastric cancer and EAC[22]. It is of note that the other pathogenic somatic mutation was identified in the CHEK2 gene; an important gene involved in the DNA homologous recombination repair pathway. CHEK2 was reported as a driver mutation in both EAC and gastric cancer[27]. NGS analysis in our case also exhibited somatic mutations in FANCD2, PALB2 and RAD51B genes, which are associated with the DNA homologous recombination repair pathway[28]. The molecular profile of the current case indicates that the genetic abnormalities involved in the DNA repair pathway may play a significant role in tumorigenesis of early-onset GEJ carcinoma of gastric origin.

The incidence of EAC and GEJ in young patients is increasing[29]. These young patients were reported to have a poor prognosis because of advanced stages at initial diagnosis and difficulty in early diagnosis[11,29]. The results from our case illustrate the importance of early diagnosis in young patients with clinical complaints of dysphagia and gastroesophageal reflux symptoms, which should be taken seriously for the possibility of malignancy, and upper endoscopy may help make an appropriate diagnosis. Once the biopsy diagnosis of early carcinoma without nodal and distant metastases is confirmed after routine work-up, ESD appears to be the subsequent step of choice for both diagnosis with staging and treatment with curative intent.

CONCLUSION

We reported a rare case of GEJ adenocarcinoma mixed with an NEC component with gastric origin in a young adult. Further studies in more cases are required to elucidate the underlying molecular tumorigenesis mechanisms in earlyonset GEJ carcinoma.

ACKNOWLEDGEMENTS

The authors wish to thank Mr. Yuan Zhou and Mr. Xiaoping Liu of Changzhou Beagle Medical laboratory for their assistance in Next Generation Sequencing data interpretation.

WJGO | https://www.wjgnet.com

FOOTNOTES

Author contributions: Cheng Y and Wang G analyzed the data and wrote the manuscript. Zhou X and Lin M gathered and evaluated the clinicopathological data. Zhang X helped gather the clinicopathological data. Huang Q conceptualized, reviewed and modified the manuscript.

Supported by Changzhou High-level Medical Talents Training Project of the Health Commission of the Changzhou City, No. 2022CZBJ079; and Changzhou Sci&Tech Program, No. CE20235064.

Informed consent statement: Informed written consent was obtained from the patient for the publication of this report and any accompanying images.

Conflict-of-interest statement: All the authors report having no relevant conflicts of interest for this article.

CARE Checklist (2016) statement: The authors have read the CARE Checklist (2016), and the manuscript was prepared and revised according to the CARE Checklist (2016).

Open-Access: This article is an open-access article that was selected by an in-house editor and fully peer-reviewed by external reviewers. It is distributed in accordance with the Creative Commons Attribution NonCommercial (CC BY-NC 4.0) license, which permits others to distribute, remix, adapt, build upon this work non-commercially, and license their derivative works on different terms, provided the original work is properly cited and the use is non-commercial. See: https://creativecommons.org/Licenses/by-nc/4.0/

Country/Territory of origin: China

ORCID number: Yu-Qing Cheng 0000-0003-1806-9893; Geng-Fang Wang 0000-0002-4127-6965; Xiao-Li Zhou 0000-0003-4580-825X; Min Lin 0009-0000-5123-3582; Xin-Wen Zhang 0009-0006-0335-8456; Qin Huang 0000-0003-2452-9884.

S-Editor: Lin C L-Editor: A P-Editor: Zhang XD

REFERENCES

- International Agency for Research on Cancer. Cancer Today. [cited 5 November 2022]. Available from: https://gco.iarc.fr/today
- Blot WJ, Devesa SS, Kneller RW, Fraumeni JF Jr. Rising incidence of adenocarcinoma of the esophagus and gastric cardia. JAMA 1991; 265: 2 1287-1289 [PMID: 1995976]
- Wang S, Zheng R, Arnold M, Abnet C, Zeng H, Zhang S, Chen R, Sun K, Li L, An L, Bray F, Wei W, He J. Global and national trends in the 3 age-specific sex ratio of esophageal cancer and gastric cancer by subtype. Int J Cancer 2022; 151: 1447-1461 [PMID: 35678331 DOI: 10.1002/ijc.34158]
- Dubecz A, Solymosi N, Stadlhuber RJ, Schweigert M, Stein HJ, Peters JH. Does the Incidence of Adenocarcinoma of the Esophagus and 4 Gastric Cardia Continue to Rise in the Twenty-First Century?-a SEER Database Analysis. J Gastrointest Surg 2013 [PMID: 24234242 DOI: 10.1007/s11605-013-2345-8
- Huang Q, Shi J, Sun Q, Fan X, Feng A, Wu H, Zhou Q, Yu C, Mashimo H, Lauwers GY. Distal esophageal carcinomas in Chinese patients 5 vary widely in histopathology, but adenocarcinomas remain rare. Hum Pathol 2012; 43: 2138-2148 [PMID: 22658274 DOI: 10.1016/j.humpath.2012.02.018
- Liu S, Dai JY, Yao L, Li X, Reid B, Self S, Ma J, Chang Y, Feng S, Tapsoba Jde D, Sun X. Esophageal Adenocarcinoma and Its Rare 6 Association with Barrett's Esophagus in Henan, China. PLoS One 2014; 9: e110348 [PMID: 25333822 DOI: 10.1371/journal.pone.0110348]
- Huang J, Koulaouzidis A, Marlicz W, Lok V, Chu C, Ngai CH, Zhang L, Chen P, Wang S, Yuan J, Lao XQ, Tse SLA, Xu W, Zheng ZJ, Xie SH, Wong MCS. Global Burden, Risk Factors, and Trends of Esophageal Cancer: An Analysis of Cancer Registries from 48 Countries. Cancers (Basel) 2021; 13 [PMID: 33466239 DOI: 10.3390/cancers13010141]
- Lam AK, Kumarasinghe MP. Digestive system tumours. In: WHO Classification of Tumours. Lyon: International Agency for Research on 8 Cancer, 2019: 104-109
- Huang Q, Fan X, Agoston AT, Feng A, Yu H, Lauwers G, Zhang L, Odze RD. Comparison of gastro-oesophageal junction carcinomas in 9 Chinese versus American patients. Histopathology 2011; 59: 188-197 [PMID: 21884197 DOI: 10.1111/j.1365-2559.2011.03924.x]
- 10 Oezcelik A, Ayazi S, DeMeester SR, Zehetner J, Abate E, Dunn J, Grant KS, Lipham JC, Hagen JA, DeMeester TR. Adenocarcinoma of the esophagus in the young. J Gastrointest Surg 2013; 17: 1032-1035 [PMID: 23564309 DOI: 10.1007/s11605-013-2177-6]
- Boys JA, Oh DS, Lewis JS, DeMeester SR, Hagen JA. Esophageal Adenocarcinoma in Patients Younger than 40 Years: A Two-Decade Experience at a Public and Private Hospital. Am Surg 2015; 81: 974-978 [PMID: 26463292]
- 12 Chen X, Zhu LR, Hou XH. The characteristics of Barrett's esophagus: an analysis of 4120 cases in China. Dis Esophagus 2009; 22: 348-353 [PMID: 19191861 DOI: 10.1111/j.1442-2050.2008.00924.x]
- Sun Q, Huang Q, Feng AN, Fan XS, Wu HY, Mashimo H, Zhou Q, Chen J, Lauwers GY. Columnar-lined esophagus in Chinese patients with 13 proximal gastric carcinomas. J Dig Dis 2013; 14: 22-28 [PMID: 23134360 DOI: 10.1111/1751-2980.12007]
- Kaneko Y, Saito S, Takahashi K, Kanamaru R, Hosoya Y, Yamaguchi H, Kitayama J, Niki T, Lefor AK, Sata N. Neuroendocrine carcinoma 14 of the esophagus with an adenocarcinoma component. Clin J Gastroenterol 2019; 12: 534-538 [PMID: 31134449 DOI: 10.1007/s12328-019-00995-7
- 15 Doi S, Matsumoto S, Wakatsuki K, Migita K, Ito M, Kunishige T, Nakade H, Hatakeyama K, Ohbayashi C, Sho M. A neuroendocrine



carcinoma with a well-differentiated adenocarcinoma component arising in Barrett's esophagus: a case report and literature review. *Surg Case Rep* 2018; **4**: 103 [PMID: 30159830 DOI: 10.1186/s40792-018-0511-7]

- 16 Miyaguchi K, Kawasaki T, Tashima T, Ryozawa S. Mixed neuroendocrine-non-neuroendocrine neoplasm arising from long-segment Barrett's esophagus showing exceptionally aggressive clinical behavior. *Cancer Rep (Hoboken)* 2022; 5: e1644 [PMID: 35801304 DOI: 10.1002/cnr2.1644]
- 17 Kawazoe T, Saeki H, Edahiro K, Korehisa S, Taniguchi D, Kudou K, Nakanishi R, Kubo N, Ando K, Nakashima Y, Oki E, Fujiwara M, Oda Y, Maehara Y. A case of mixed adenoneuroendocrine carcinoma (MANEC) arising in Barrett's esophagus: literature and review. Surg Case Rep 2018; 4: 45 [PMID: 29740725 DOI: 10.1186/s40792-018-0454-z]
- 18 Huang Q, Wu H, Nie L, Shi J, Lebenthal A, Chen J, Sun Q, Yang J, Huang L, Ye Q. Primary high-grade neuroendocrine carcinoma of the esophagus: a clinicopathologic and immunohistochemical study of 42 resection cases. *Am J Surg Pathol* 2013; **37**: 467-483 [PMID: 23426118 DOI: 10.1097/PAS.0b013e31826d2639]
- 19 Maru DM, Khurana H, Rashid A, Correa AM, Anandasabapathy S, Krishnan S, Komaki R, Ajani JA, Swisher SG, Hofstetter WL. Retrospective study of clinicopathologic features and prognosis of high-grade neuroendocrine carcinoma of the esophagus. *Am J Surg Pathol* 2008; 32: 1404-1411 [PMID: 18670347 DOI: 10.1097/PAS.0b013e31816bf41f]
- Mendoza-Moreno F, Díez-Gago MR, Mínguez-García J, Tallón-Iglesias B, Zarzosa-Hernández G, Fernández S, Solana-Maoño M, Argüello-De-Andrés JM. Mixed Adenoneuroendocrine Carcinoma of the Esophagus: A Case Report and Review of the Literature. *Niger J Surg* 2018; 24: 131-134 [PMID: 30283226 DOI: 10.4103/njs.NJS_43_17]
- 21 Juanmartiñena JF, Fernández-Urién I, Córdoba A, Miranda C, Borda A. Mixed adenoneuroendocrine carcinoma (MANEC) of the gastroesophageal junction: a case report and review of the literature. *Rev Esp Enferm Dig* 2017; 109: 160-162 [PMID: 26999428 DOI: 10.17235/reed.2016.4315/2016]
- 22 Cancer Genome Atlas Research Network. Comprehensive molecular characterization of gastric adenocarcinoma. *Nature* 2014; **513**: 202-209 [PMID: 25079317 DOI: 10.1038/nature13480]
- 23 Dulak AM, Stojanov P, Peng S, Lawrence MS, Fox C, Stewart C, Bandla S, Imamura Y, Schumacher SE, Shefler E, McKenna A, Carter SL, Cibulskis K, Sivachenko A, Saksena G, Voet D, Ramos AH, Auclair D, Thompson K, Sougnez C, Onofrio RC, Guiducci C, Beroukhim R, Zhou Z, Lin L, Lin J, Reddy R, Chang A, Landrenau R, Pennathur A, Ogino S, Luketich JD, Golub TR, Gabriel SB, Lander ES, Beer DG, Godfrey TE, Getz G, Bass AJ. Exome and whole-genome sequencing of esophageal adenocarcinoma identifies recurrent driver events and mutational complexity. *Nat Genet* 2013; 45: 478-486 [PMID: 23525077 DOI: 10.1038/ng.2591]
- Cancer Genome Atlas Research Network; Analysis Working Group: Asan University; BC Cancer Agency; Brigham and Women's 24 Hospital; Broad Institute; Brown University; Case Western Reserve University; Dana-Farber Cancer Institute; Duke University; Greater Poland Cancer Centre; Harvard Medical School; Institute for Systems Biology; KU Leuven; Mayo Clinic; Memorial Sloan Kettering Cancer Center; National Cancer Institute; Nationwide Children's Hospital; Stanford University; University of Alabama; University of Michigan; University of North Carolina; University of Pittsburgh; University of Rochester; University of Southern California; University of Texas MD Anderson Cancer Center; University of Washington; Van Andel Research Institute; Vanderbilt University; Washington University; Genome Sequencing Center: Broad Institute; Washington University in St. Louis; Genome Characterization Centers: BC Cancer Agency; Broad Institute; Harvard Medical School; Sidney Kimmel Comprehensive Cancer Center at Johns Hopkins University; University of North Carolina; University of Southern California Epigenome Center; University of Texas MD Anderson Cancer Center; Van Andel Research Institute; Genome Data Analysis Centers: Broad Institute; Brown University:; Harvard Medical School; Institute for Systems Biology; Memorial Sloan Kettering Cancer Center; University of California Santa Cruz; University of Texas MD Anderson Cancer Center; Biospecimen Core Resource: International Genomics Consortium; Research Institute at Nationwide Children's Hospital; Tissue Source Sites: Analytic Biologic Services; Asan Medical Center; Asterand Bioscience; Barretos Cancer Hospital; BioreclamationIVT; Botkin Municipal Clinic; Chonnam National University Medical School; Christiana Care Health System; Cureline; Duke University; Emory University; Erasmus University; Indiana University School of Medicine; Institute of Oncology of Moldova; International Genomics Consortium; Invidumed; Israelitisches Krankenhaus Hamburg; Keimyung University School of Medicine; Memorial Sloan Kettering Cancer Center; National Cancer Center Goyang; Ontario Tumour Bank; Peter MacCallum Cancer Centre; Pusan National University Medical School; Ribeirão Preto Medical School; St. Joseph's Hospital & Medical Center; St. Petersburg Academic University; Tayside Tissue Bank; University of Dundee; University of Kansas Medical Center; University of Michigan; University of North Carolina at Chapel Hill; University of Pittsburgh School of Medicine; University of Texas MD Anderson Cancer Center; Disease Working Group: Duke University; Memorial Sloan Kettering Cancer Center; National Cancer Institute; University of Texas MD Anderson Cancer Center; Yonsei University College of Medicine; Data Coordination Center: CSRA Inc; Project Team: National Institutes of Health. Integrated genomic characterization of oesophageal carcinoma. Nature 2017; 541: 169-175 [PMID: 28052061 DOI: 10.1038/nature20805]
- Li M, Gao M, Xie X, Zhang Y, Ning J, Liu P, Gu K. MicroRNA-200c reverses drug resistance of human gastric cancer cells by targeting regulation of the NER-ERCC3/4 pathway. Oncol Lett 2019; 18: 145-152 [PMID: 31289483 DOI: 10.3892/ol.2019.10304]
- 26 Stradella A, Del Valle J, Rofes P, Vargas-Parra G, Salinas M, González S, Montes E, López-Doriga A, Gómez C, de Cid R, Darder E, Teulé A, Solanes A, Munté E, Capellà G, Pineda M, Feliubadaló L, Brunet J, Lázaro C. ERCC3, a new ovarian cancer susceptibility gene? *Eur J Cancer* 2020; 141: 1-8 [PMID: 33125943 DOI: 10.1016/j.ejca.2020.09.023]
- 27 Hu N, Kadota M, Liu H, Abnet CC, Su H, Wu H, Freedman ND, Yang HH, Wang C, Yan C, Wang L, Gere S, Hutchinson A, Song G, Wang Y, Ding T, Qiao YL, Koshiol J, Dawsey SM, Giffen C, Goldstein AM, Taylor PR, Lee MP. Genomic Landscape of Somatic Alterations in Esophageal Squamous Cell Carcinoma and Gastric Cancer. *Cancer Res* 2016; **76**: 1714-1723 [PMID: 26857264 DOI: 10.1158/0008-5472.CAN-15-0338]
- 28 Ngoi NYL, Tan DSP. The role of homologous recombination deficiency testing in ovarian cancer and its clinical implications: do we need it? ESMO Open 2021; 6: 100144 [PMID: 34015643 DOI: 10.1016/j.esmoop.2021.100144]
- 29 Codipilly DC, Sawas T, Dhaliwal L, Johnson ML, Lansing R, Wang KK, Leggett CL, Katzka DA, Iyer PG. Epidemiology and Outcomes of Young-Onset Esophageal Adenocarcinoma: An Analysis from a Population-Based Database. *Cancer Epidemiol Biomarkers Prev* 2021; 30: 142-149 [PMID: 33328255 DOI: 10.1158/1055-9965.EPI-20-0944]

Zaisbideng® WJGO | https://www.wjgnet.com



Published by Baishideng Publishing Group Inc 7041 Koll Center Parkway, Suite 160, Pleasanton, CA 94566, USA Telephone: +1-925-3991568 E-mail: office@baishideng.com Help Desk: https://www.f6publishing.com/helpdesk https://www.wjgnet.com

