



Case Control Study

Impact of Alcian blue and periodic acid Schiff expression on the prognosis of gastric signet ring cell carcinoma

Juan Lin, Zhu-Feng Chen, Guo-Dong Guo, Xin Chen

Specialty type: Oncology

Provenance and peer review:

Unsolicited article; Externally peer reviewed.

Peer-review model: Single blind

Peer-review report's scientific quality classification

Grade A (Excellent): 0

Grade B (Very good): 0

Grade C (Good): C, C

Grade D (Fair): 0

Grade E (Poor): 0

P-Reviewer: Adam CA, Romania

Received: November 27, 2023

Peer-review started: November 27, 2023

First decision: December 18, 2023

Revised: December 27, 2023

Accepted: February 6, 2024

Article in press: February 6, 2024

Published online: March 15, 2024



Juan Lin, Zhu-Feng Chen, Guo-Dong Guo, Xin Chen, Shengli Clinical Medical College, Fujian Medical University, Fuzhou 350001, Fujian Province, China

Juan Lin, Guo-Dong Guo, Xin Chen, Department of Pathology, Fujian Provincial Hospital, Fuzhou 350001, Fujian Province, China

Zhu-Feng Chen, Department of Internal Medicine, Fujian Provincial Hospital, Fuzhou 350001, Fujian Province, China

Corresponding author: Xin Chen, MBBS, Chief Doctor, Department of Pathology, Fujian Provincial Hospital, No. 134 East Street, Fuzhou 350001, Fujian Province, China.
cxcl210@fjmu.edu.cn

Abstract

BACKGROUND

The Alcian blue (AB) and periodic acid Schiff (PAS) stains are representative mucus markers in gastric signet ring cell carcinoma (SRCC). They are low-cost special staining methods used to detect acidic mucus and neutral mucus, respectively. However, the clinical importance of the special combined AB and PAS stain is unclear.

AIM

To investigate AB expression, PAS expression and the AB-to-PAS (A/P) ratio in gastric SRCC patients and to assess patient prognosis.

METHODS

Paraffin-embedded sections from 83 patients with gastric SRCC were stained with AB and PAS, and signet ring cell positivity was assessed quantitatively. Immunohistochemical staining for Ki67, protein 53 (P53) and human epidermal growth factor receptor 2 (HER2) was performed simultaneously. The cancer-specific survival (CSS) rate was estimated *via* Kaplan-Meier analysis. Cox proportional hazards models were used for univariate and multivariate survival analyses.

RESULTS

Kaplan-Meier survival analysis revealed that the 3-year CSS rate was significantly greater in the high-PAS-expression subgroup than in the low-PAS-expression subgroup ($P < 0.001$). The 3-year CSS rate in the $A/P \leq 0.5$ group was significantly greater than that in the $A/P > 0.5$ group ($P = 0.042$). Univariate Cox regression

analysis revealed that the factors affecting prognosis included tumor diameter, lymph node metastasis, vessel carcinoma embolus, tumor stage, the A/P ratio and the expression of Ki67, P53 and the PAS. Cox multivariate regression analysis confirmed that low PAS expression [hazard ratio (HR) = 3.809, 95% confidence interval (CI): 1.563-9.283, $P = 0.003$] and large tumor diameter (HR = 2.761, 95%CI: 1.086-7.020, $P = 0.033$) were independent risk factors for poor prognosis.

CONCLUSION

A/P > 0.5 is potentially a risk factor for prognosis, and low PAS expression is an independent risk factor in the prognosis of gastric SRCC. PAS expression and the A/P ratio could help in predicting the clinical prognosis of patients with SRCC.

Key Words: Alcian blue; Periodic acid-Schiff; Prognosis; Gastric; Signet ring cell carcinoma

©The Author(s) 2024. Published by Baishideng Publishing Group Inc. All rights reserved.

Core Tip: Through retrospective analysis of 83 patients with gastric signet ring cell carcinoma (SRCC) and paraffin-embedded sections from 83 patients were stained with Alcian blue (AB), periodic acid Schiff (PAS), Ki67, protein 53, and human epidermal growth factor receptor 2, we confirmed that AB to PAS (A/P) ratio > 0.5 is a potential risk factor for the prognosis and low PAS expression is an independent risk factor for the prognosis of gastric SRCC. PAS expression and A/P ratio could help in predicting the clinical prognosis of SRCC patients. However, our study had a limited sample size this and further follow-up studies are still needed.

Citation: Lin J, Chen ZF, Guo GD, Chen X. Impact of Alcian blue and periodic acid Schiff expression on the prognosis of gastric signet ring cell carcinoma. *World J Gastrointest Oncol* 2024; 16(3): 687-698

URL: <https://www.wjgnet.com/1948-5204/full/v16/i3/687.htm>

DOI: <https://dx.doi.org/10.4251/wjgo.v16.i3.687>

INTRODUCTION

Gastric cancer is the fifth most common cancer and the third leading cause of cancer death globally[1]. According to epidemiological statistics, there were approximately 1.033 million new cases of signet ring cell carcinoma (SRCC) and 783000 deaths globally in 2018[2]. The incidence rate of SRCC was 14.4% (192/1330) of the gastric adenocarcinoma cases in our hospital from 2015 to 2022. According to the 3rd edition of the World Health Organization (WHO), more than 50% of gastric SRCC tumors are composed of signet ring cells. The tumor cells were categorized into five types based on their cellular features: Classical (showing a typical signet ring appearance with abundant intracytoplasmic mucin that pushed the nucleus to the periphery), histiocytoid (cells with central nuclei resembling histiocytes), eosinophilic (cells with deeply eosinophilic cytoplasm containing abundant minute granules positive for neutral mucin), small cell (cells with little or no mucin) and anaplastic (cells with little or no mucin) types[3]. Since 2010, the 4th edition of the WHO has included the term “poorly cohesive carcinoma”, which refers to classical SRCC and four other subtypes[4]. However, the term poorly cohesive carcinoma has not been widely used[5]; therefore, in our research, the definition of gastric SRCC was based on the 3rd edition of the WHO.

SRCC is usually regarded as having a poor prognosis and being more aggressive. It has been reported that the SRCC subtype is an independent risk factor for poor prognosis in gastric cancer patients, and the 5-year and 10-year survival rates of gastric SRCC patients are significantly lower than those of patients with other types of gastric adenocarcinoma (5-year survival rate: 19.2% vs 25.8%; 10-year survival rate: 16.0% vs 22.1%)[6]. However, there are also reports with varying opinions regarding the survival outcomes of patients with different stages of gastric SRCC[7,8].

It is well known that signet ring cells can be stained blue-green by Alcian blue (AB) combined with acidic mucus and stained red by periodic acid-Schiff (PAS) combined with neutral mucus[3]. PAS is a staining method used to detect polysaccharides, such as glycogen, glycoproteins, glycolipids and mucin. Gomori[9] demonstrated that the carbon chain of polysaccharides is actually broken between C2 and C3, leading to the formation of aldehydes, which can be demonstrated by reaction with Schiff's and Fuchsin sulfurous acid. This reaction results in the formation of intense red compounds. The AB dyes dissolved in 3% acetic acid to make a pH = 2.5 solution are copper phthalocyanines with a variety of cationic side chains, and they are useful for staining carbohydrate polyanions[10]. The cationic groups of AB are easily removed under very mild conditions, producing insoluble blue/bluish-green pigments[11]. This reaction enhances the sensitivity of detecting anions in acidic mucus. Previous researchers have explored the value of the AB and PAS staining reactions in tumor diagnosis and prognosis[12,13]. However, the clinical importance of special AB combined with PAS staining in treating gastric SRCC is unclear and controversial. To determine the possible mechanisms underlying the tumorigenesis and heterogeneity of gastric SRCC at the cellular level, we examined the expression of neutral mucin and acid mucin in tumor cells from each patient. Our study was designed to predict the prognosis of gastric SRCC by mucus expression and to preliminarily explore the possible impact of different pondus hydrogenii

strains of cell mucus on tumor development.

MATERIALS AND METHODS

Patients and data collection

The clinical records of 93 patients diagnosed with gastric SRCC (according to the third edition of the WHO) in our hospital from January 2015 to February 2020 were reviewed. Four patients lost to follow-up after one month were excluded; 4 patients aged older than eighty years and 2 patients with other systemic malignancies were excluded. Finally, 83 patients were enrolled in our study. The detailed patient selection flowchart is shown in [Figure 1](#). Fifty-four of these patients underwent distal gastrectomy, 25 underwent total gastrectomy, and 4 underwent endoscopic submucosal dissection. The follow-up time or survival time for each patient was calculated from the time of pathological diagnosis. The endpoint event was defined as death from cancer. None of the patients had received any preoperative radiotherapy or chemotherapy. The clinicopathological parameters of the patients are provided in the [Supplementary material](#).

Detection of PAS and AB

After routine deparaffinization and dehydration, the slides were rinsed in distilled water: (1) For PAS staining, sections were incubated in 1% periodic acid solution for 10 min and then subjected to Schiff's reagent for 20 min; and (2) For AB staining, sections were immersed in a 3% acetic acid solution for 3 min followed by incubation in AB solution (pH = 2.5) for 30 min at room temperature. Nuclear staining with hematoxylin was performed for 30 s. After dehydration and transparentization, the samples were mounted with neutral gum. The neutral mucus material was red after PAS staining. Red- and purplish red-stained cells were considered positive. In AB-positive stained signet ring cells, the mucus had a light bluish-green to deep bluish-green color. The nuclei of the cells were blue. The positive controls used for PAS and AB were antral epithelium and colonic epithelium tissues, respectively.

Two qualified pathologists independently assessed the AB and PAS reaction products in all patients by counting one thousand tumor cells on each slide. The results were recorded as the percentage of tumor cells showing AB or PAS positivity. We took the average of the two percentages for each patient. The high AB or PAS expression groups comprised those patients with proportion of AB- or PAS-positive signet ring cells > 50%, and the low AB or PAS expression groups comprised those patients with the corresponding proportions ≤ 50%.

When calculating the AB to PAS (A/P) ratio, we replaced negative expression with AB and PAS staining results, with a positive expression result of 1%. The difference in the expression ratio between the AB and PAS could be calculated without affecting the grouping of the positive expression data.

Detection of immunohistochemistry

The sections were subjected to immunohistochemical staining using Ki67 (dilution 1:800), protein 53 (P53) (dilution 1:500), and human epidermal growth factor receptor 2 (HER2) (dilution 1:1000) antibodies. Antigen retrieval was achieved by incubating the sections in citrate (pH = 6.0) with microwave heating for 10 min. The sections were then placed in 0.3% H₂O₂ in ethanol for 20 min to block endogenous peroxidase activity. The slides were incubated overnight at 4 °C and then incubated with horseradish peroxidase-conjugated secondary antibody for 30 min. The sections were developed in diaminobenzidine solution and counterstained with hematoxylin. The slices were washed with phosphate buffered saline during each step. Materials were purchased from Fuzhou Maixin Biotech Co. For positive controls for Ki67 and P53, chronic tonsillitis and colonic carcinoma tissue were used. HER2-negative and -positive control tissues were obtained from breast cancer tissues (negative, positive 1+, positive 3+) *via* the tissue microarray technique.

Assessment of Ki67, P53 and HER2 immunoreactivity

For Ki67 assessment, tiny yellowish, tan or brown particles indicated a positive signal. For P53 assessment, the intensity (color) of P53 staining was graded as 0 (colorless), 1 (yellow), 2 (tan), or 3 (brown), and the percentage of positive cells was scored as 0 (0%), 1 (1%-10%), 2 (11%-50%), 3 (51%-75%), or 4 (> 75%), respectively, for each core. A product of staining intensity and percentage of positive cells > 3 was considered to indicate positive staining, and a product ≤ 3 was considered to indicate negative staining. For HER2 assessment, patients were scored in accordance with the HER2 scoring system for gastric cancer[14]. Two qualified pathologists independently assessed the immunoreactivity of Ki67, P53, and HER2.

Statistical evaluation

All the statistical analyses were conducted using SPSS software (version 23.0; SPSS, Chicago). The patients' clinicopathological characteristics were analyzed using the χ^2 test or Fisher's exact test for categorical variables. Univariate Cox regression analysis was used to screen potential prognostic risk factors. Subsequently, independent risk factors were further screened by multivariate Cox regression analysis (Method: Forward: LR). The hazard ratio (HR) and 95% confidence interval (CI) were also reported for each risk factor. For survival analysis, the survival rate was calculated by the Kaplan-Meier method, and the log-rank method was used to compare the survival rates between the different groups. $P < 0.05$ was considered to indicate statistical significance.

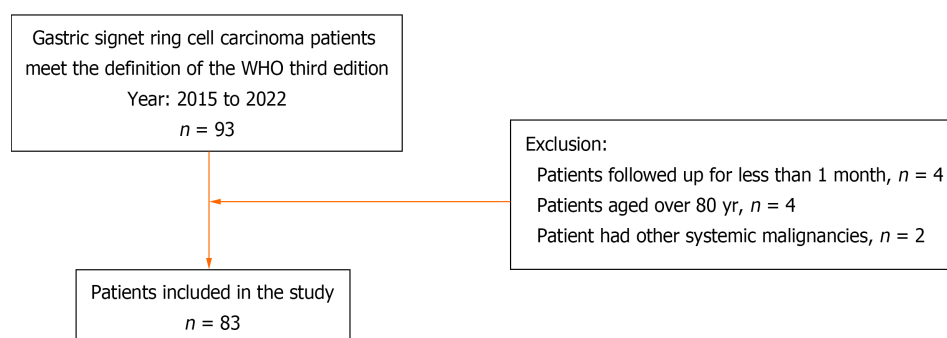

Figure 1 Flowchart of the patients included in our study with gastric signet ring cell carcinoma. WHO: World Health Organization.

RESULTS

Clinicopathologic and histologic features of SRCC patients

The 83 patients at diagnosis ranged from 24 to 76 years old, with a median age of 39.7 years. Among them, 32 (38.55%) were males and 51 (61.45%) were females. The median ages for males and females were 56.1 and 48.6 years, respectively. The mean postoperative follow-up was 34 months (range: 21–61). There were 21 (25.3%) patients at the early stage and 62 (74.7%) at the advanced stage. By tumor diameter, 43 (51.8%) patients were ≤ 3 cm, 40 (48.2%) were > 3 cm, 33 (39.8%) patients had no vessel carcinoma embolus, 50 (60.2%) had vessel carcinoma embolus, 33 (39.8%) patients had no lymph node metastasis, and 50 (60.2%) patients had lymph node metastasis. K67 and P53 were stained in the nucleus, and HER2 was stained in the cytomembrane (Figure 2). The percentages of P53- and HER2-positive patients were 62.7% and 24.10%, respectively. The percentage of Ki67-positive cells $> 50\%$ was 25.3%. PAS was used to stain the signet ring cells as prominent purplish red/red, and AB was used to stain the tumor cells blueish-green (Figure 3). PAS staining revealed that 33 (39.8%) patients in the low-grade group had $\leq 50\%$ PAS-positive cells, 50 (60.2%) had $> 50\%$ PAS-positive cells, and only 4 patients in the low-grade group had no PAS-positive material. With regard to the response of signet ring cells to AB staining, 48 patients had $> 50\%$ AB-positive cells, 20 patients had $\leq 50\%$ AB-positive cells, and 15 patients were negative. The patients' clinicopathological parameters at the time of diagnosis are shown in Table 1.

Kaplan-Meier survival curves

The 3-year cancer-specific survival (CSS) rate of all gastric SRCC patients was 73.7% (Figure 4A). Among the 21 patients with early-stage disease, the 3-year CSS rate was 100%. Among the 62 patients with advanced-stage disease, the 3-year CSS rate was 63.7%. Kaplan-Meier survival curves revealed that patients with a tumor diameter > 3 cm had significantly poorer CSS than did those with a tumor diameter ≤ 3 cm (Figure 4B, $P = 0.001$). The degree of PAS expression tended to correlate with prognosis, and the 3-year CSS rates in the high PAS expression group and low PAS expression group were 86.8% and 54.0%, respectively (Figure 4C, $P < 0.001$). Even when considering only advanced cancers, there was still a significant difference in prognosis between the two groups, and the 3-year CSS rates were 78.2% and 49.1%, respectively (Figure 4D, $P = 0.003$). AB expression was not significantly associated with patient survival. Among the 83 patients with gastric SRCC, the A/P ratio ranged from 0.11 to 5.00. After all patients were assigned to two groups according to the A/P ratio, the median survival durations were 48 and 30 months for patients with $A/P \leq 0.5$ and > 0.5 , respectively. For the 36 patients with $A/P \leq 0.5$, the 3-year CSS rate was 85.8%. For the 47 patients with $A/P > 0.5$, the 3-year CSS rate was 67.8%. Kaplan-Meier survival curves revealed that an $A/P \leq 0.5$ was strongly correlated with a better prognosis (Figure 5A, $P = 0.042$). When the patients categorized into three groups, the median survival times of the 36, 40 and 7 patients with $A/P \leq 0.5$, $0.5 < A/P \leq 1$ and $A/P > 1$ were 48, 31 and 29 months, respectively. For patients with $A/P \leq 0.5$, $0.5 < A/P \leq 1$, and $A/P > 1$, the 3-year CSS rates were 85.8%, 60.5%, and 53.6%, respectively. Among the patients in the three groups, the A/P ratio tended to correlate with prognosis: The lower the A/P ratio, the better the survival. However, statistical significance was not apparent (Figure 5B, $P = 0.067$).

PAS expression and the A/P ratio correlated with the clinicopathologic features of patients

Kaplan-Meier survival curves revealed that high PAS expression and an $A/P \leq 0.5$ were significantly correlated with a better prognosis. Therefore, we analyzed the relationships between these two indicators and mucus and clinicopathologic features to further explore their prognostic value in gastric SRCC. Fifty patients exhibited metastasis to the lymph nodes; 22 (66.7%) had low PAS expression, and 28 (56.0%) had high PAS expression. Among the other 33 patients with no evidence of metastasis, 11 (33.3%) had low PAS expression, and 22 (44.0%) had high PAS expression. However, in the group with low PAS expression, the number of patients with lymph node metastasis was twice that of patients without metastasis, and no significant difference was observed between lymph node metastasis and PAS expression ($P = 0.331$). Three (9.1%) of the 21 patients at the early stage and 30 (90.9%) of the 62 patients at the advanced stage had significantly lower PAS expression ($P = 0.006$). The relative expression of Ki67 and p53 was lower in the high PAS expression group than in the low PAS expression group. However, the difference was not significant ($P > 0.05$). Moreover, there were no significant differences in any clinicopathologic features or A/P ratios. The patient clinicopathological parameters and the degree of PAS expression at the time of diagnosis are shown in Table 1.

Table 1 Correlation between periodic acid Schiff expression and clinicopathologic features (*n* = 83), *n* (%)

Factors	Total	PAS		<i>P</i> value
	<i>n</i> = 83	≤ 50% positive	> 50% positive	
Age (yr)				0.583
≤ 60	63 (75.9)	24 (72.7)	39 (78.0)	
> 60	20 (24.1)	9 (27.3)	11 (22.0)	
Gender				0.898
Male	32 (38.6)	13 (39.4)	19 (38.0)	
Female	51 (61.4)	20 (60.6)	31 (62.0)	
Tumor diameter				0.347
≤ 3	43 (51.8)	15 (45.5)	28 (56.0)	
> 3	40 (48.2)	18 (54.5)	22 (44.0)	
Vessel carcinoma embolus				0.608
No	33 (39.8)	12 (36.4)	21 (42.0)	
Yes	50 (60.2)	21 (63.6)	29 (58.0)	
Lymph node metastasis				0.331
Negative	33 (39.8)	11 (33.3)	22 (44.0)	
Positive	50 (60.2)	22 (66.7)	28 (56.0)	
Tumor stage				0.006
Early	21 (25.3)	3 (9.1)	18 (36.0)	
Advanced	62 (74.7)	30 (90.9)	32 (64.0)	
Ki67				0.394
≤ 50%	62 (74.7)	23 (69.7)	39 (78.0)	
> 50%	21 (25.3)	10 (30.3)	11 (22.0)	
P53				0.281
Negative	31 (37.3)	10 (30.3)	21 (42.0)	
Positive	52 (62.7)	23 (69.7)	29 (58.0)	
HER2				0.283
Negative	63 (75.9)	23 (69.7)	40 (80.0)	
Positive	20 (24.1)	10 (30.3)	10 (20.0)	

P < 0.05 is considered statistically significant. HER2: Human epidermal growth factor receptor 2; P53: Protein 53; PAS: Periodic acid-Schiff.

Univariate and multivariate Cox regression analyses based on clinicopathologic parameters

Univariate Cox regression analysis revealed that large tumor diameter (HR = 4.428, 95%CI: 1.750-11.199, *P* = 0.002), vessel carcinoma embolus (HR = 3.634, 95%CI: 1.351-9.775, *P* = 0.011), lymph node metastasis (HR = 3.006, 95%CI: 1.120-8.066, *P* = 0.029), advanced tumor stage (HR = 42.232, 95%CI: 1.201-1485.160, *P* = 0.039), > 50% positive expression of Ki67 (HR = 2.254, 95%CI: 0.984-5.165, *P* = 0.055), positive expression of P53 (HR = 2.532, 95%CI: 0.995-6.443, *P* = 0.051), low PAS expression (HR = 5.284, 95%CI: 2.164-12.905, *P* < 0.001) and A/P > 0.5 group (HR = 1.402, 95%CI: 1.028-1.910, *P* = 0.033) were potential independent risk factors. After multivariate Cox regression analysis, low PAS expression (HR = 3.809, 95%CI: 1.563-9.283, *P* = 0.003) and large tumor diameter (HR = 2.761, 95%CI: 1.086-7.020, *P* = 0.033) emerged as independent risk factors for prognosis. Univariate and multivariate Cox regression analyses based on the clinicopathologic parameters of the gastric SRCC patients are shown in [Table 2](#).

DISCUSSION

According to our study, gastric SRCC exhibits different clinicopathological features compared with other types of gastric

Table 2 Univariate and multivariate Cox regression analysis based on clinicopathologic parameters for 83 signet ring cell carcinoma patients

	Univariate analysis			Multivariate analysis		
	HR	95%CI	P value	HR	95%CI	P value
Age (yr)						
≤ 60	1					
> 60	1.461	0.624-3.418	0.382			
Gender						
Male	1					
Female	0.865	0.384-1.949	0.727			
Tumor diameter						
≤ 3	1			1		
> 3	4.428	1.750-11.199	0.002	2.761	1.086-7.020	0.033
Venous tumor emboli						
No	1					
Yes	3.634	1.351-9.775	0.011			
Lymph node metastasis						
No	1					
Yes	3.006	1.120-8.066	0.029			
Tumor stage						
Early	1			1		
Advanced	42.232	1.201-1485.160	0.039	159858	0.000-2.26E+153	0.945
Ki67						
≤ 50%	1					
> 50%	2.254	0.984-5.165	0.055			
P53						
Negative	1					
Positive	2.532	0.995-6.443	0.051			
HER2						
Negative	1					
Positive	1.232	0.487-3.114	0.659			
PAS						
> 50%	1			1		
≤ 50%	5.284	2.164-12.905	0	3.809	0.108-0.640	0.003
AB						
≤ 50%	1					
> 50%	0.985	0.970-3.114	1.002			
A/P						
≤ 50%	1					
> 0.5	1.402	1.028-1.910	0.033			

$P < 0.05$ is considered statistically significant. AB: Alcian blue; A/P: Alcian blue to periodic acid Schiff ratio; CI: Confidence interval; HR: Hazard ratio; PAS: Periodic acid-Schiff.

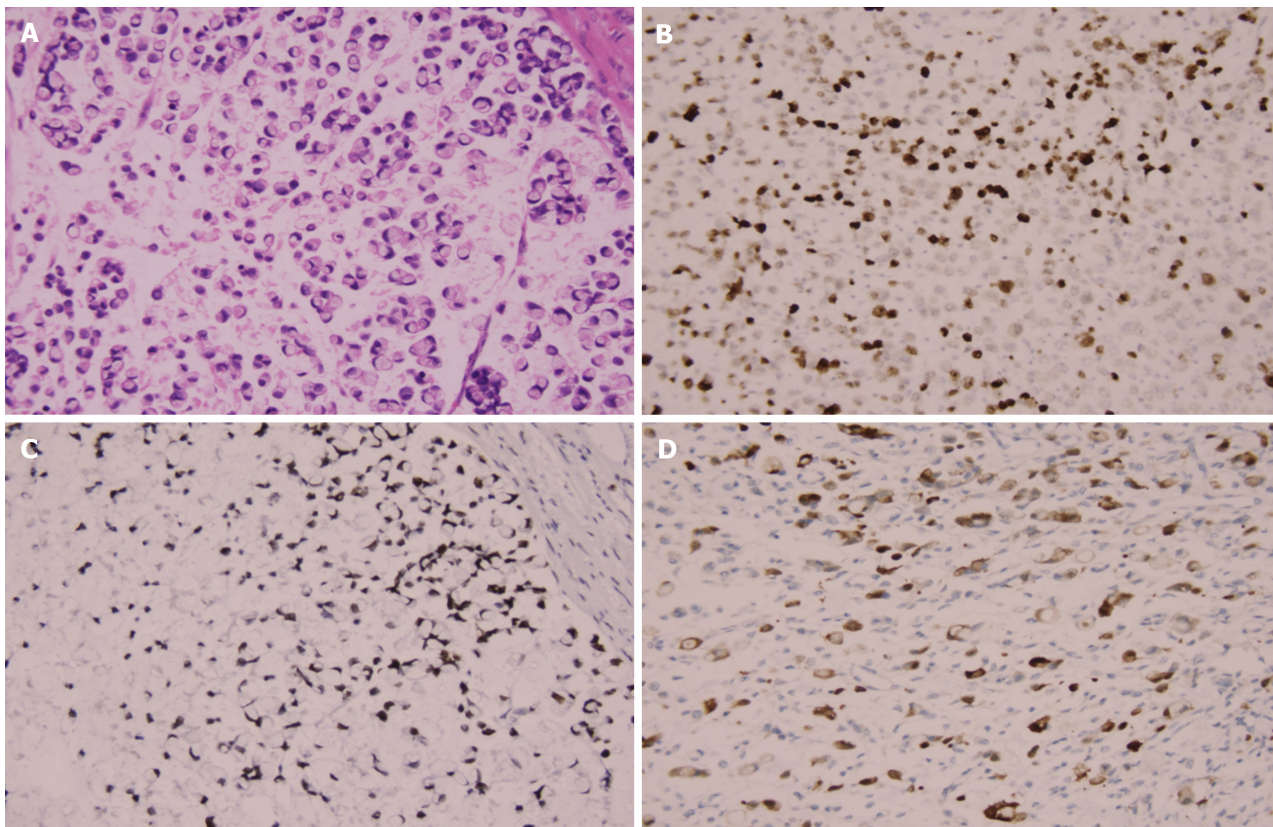

Figure 2 Immunohistochemical and hematoxylin-eosin staining of gastric signet ring cells. A: Classical signet ring cells stained by hematoxylin-eosin; B: Ki67-positive signet ring cells; C: Protein 53-positive signet ring cells; D: Human epidermal growth factor receptor 2-positive signet ring cells.

adenocarcinoma; for example, it occurs more frequently in females and develops at a relatively younger age. This finding was similar to related reports from previous studies[15,16], although the exact cause was not yet clear. It has been proposed that the cancerization of SRCC might be influenced by sex hormones, especially estrogen receptor (ER). However, there was no evidence that ER played a key role[17]. Due to the differences in epidemiology, the risk factors leading to the cancerization of SRCC are still controversial. Previous studies suggested that E-cadherin, which is encoded by the *CDH1* gene and leads to loss of cell contact by disruption of adherent junctions, may be involved in SRCC initiation, and *CDH1* mutations seem to be the most frequent abnormality leading to SRCC[18,19]. Its specific pathogenic mechanisms are unclear because of poor understanding of its etiology; however, one of the prominent processes at the cellular level involves the accumulation of different amounts of mucin within the cytoplasm. We analyzed the expression and ratio of acidic mucus to neutral mucus in tumor cells by performing AB and PAS special staining. We attempted to clarify the correlation between mucus in signet ring cells and patient prognosis by AB and PAS special staining methods.

Several studies have suggested that gastric SRCC has a better prognosis than other types of gastric adenocarcinoma at an early stage, but the survival outcome of patients with advanced-stage disease is still controversial[16,20-23]. According to our present analysis of the prognosis of 83 SRCC patients, the 3-year CSS rate was 73.7%, and that of patients with advanced-stage disease was 63.7%. These results are not widely divergent from those of previous studies on the prognosis of gastric SRCC[24]. Lymph node metastasis has been reported to be an independent prognostic risk factor for gastric SRCC[25]. Our study showed that lymph node metastasis significantly affects patient prognosis but was not an independent risk factor according to multivariate Cox analysis. This may be related to our insufficient sample size. Tumor diameter was an independent prognostic risk factor for gastric SRCC in our study. However, several studies have reported that tumor diameter is not associated with poor outcome[22,26]. These controversial results may be related to the depth of invasion and require further confirmation.

Ki67 (encoded by the *MKI67* gene) is a proliferation marker protein correlated with poor differentiation and worse biological behaviors[27,28]. *P53* gene alterations are missense mutations, most of which lead to the synthesis of a mutant protein and thus massive overexpression of the protein product[29]. Both of these factors were confirmed to be potential biomarkers for predicting the prognosis of gastric cancer[30-32]. In our study, Kaplan-Meier analysis revealed that Ki67 and *P53* expression significantly affected patient prognosis ($\chi^2 = 3.932$, $P = 0.047$; $\chi^2 = 4.093$, $P = 0.043$). The higher the expression of Ki67 and *P53*, the poorer the prognosis. HER2 belongs to the human epidermal receptor family[33]. Upon HER2 dimerization among the receptors of the family, downstream tyrosine kinase signaling cascades are activated, thus triggering cell proliferation, migration and invasion[34]. It has also been proven to be associated with the prognosis of gastric SRCC[35], but our research did not support this view.

Gastric SRCC with pure classical signet ring cells is relatively rare and is usually present in the early stage and limited to the intramucosal layer. Its morphology is often lost when tumors develop and transform into the other 4 types of tumors, especially in invasive areas[36]. We observed cell morphology and found that the loss of cell morphology was

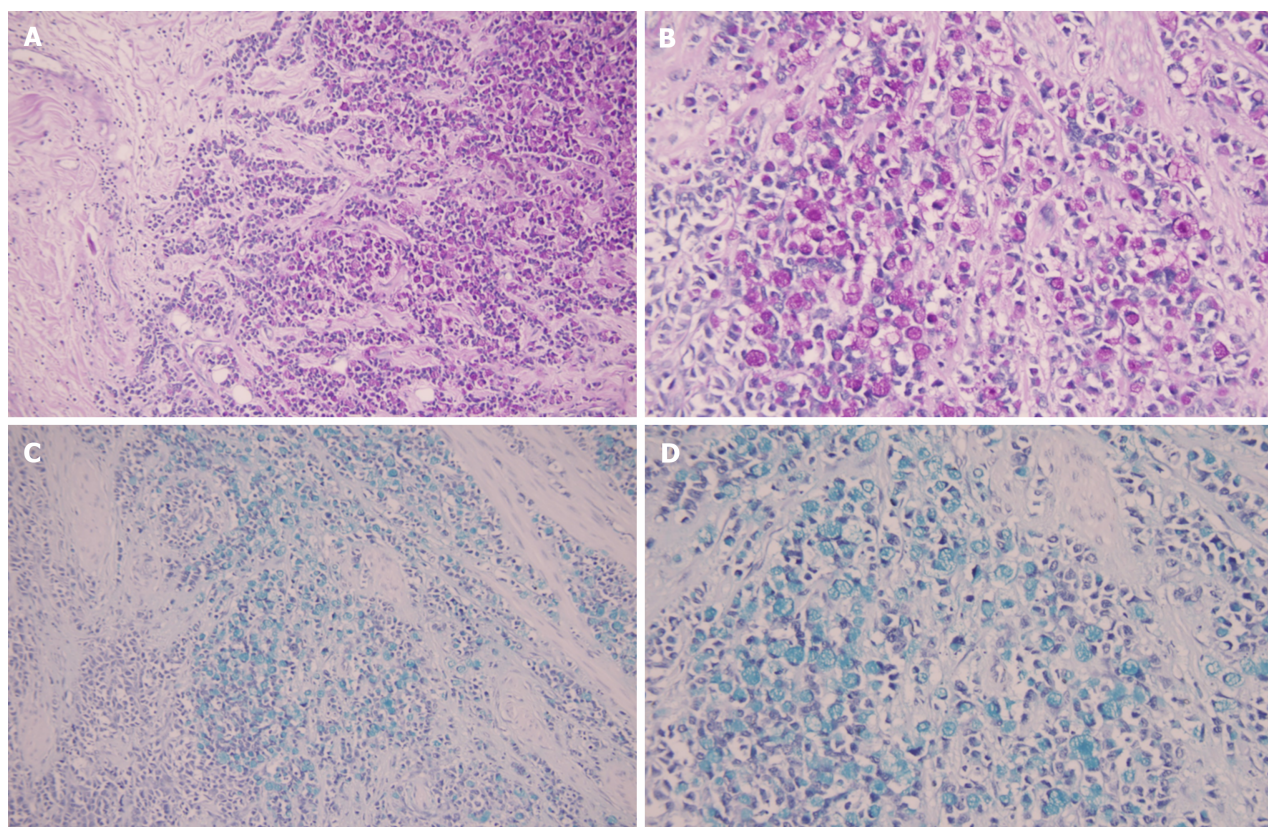

Figure 3 Alcian blue and periodic acid-Schiff staining showing positivity for signet ring cells. A and B: Periodic acid-Schiff-positive signet ring cells were stained prominently purplish red; C and D: Alcian blue-positive signet ring cells were stained bluish green.

mainly manifested by a reduction in the amount of mucus in the cytoplasm, and the number of PAS- or AB-positive cells decreased correspondingly. The intracytoplasmic mucus content differs among the five different subtypes of signet ring cells, and the accumulation of mucins results in either large, small, or even absent vacuoles. In other words, the loss of morphological differentiation of typical signet ring cells decreases or even abolishes PAS or AB expression. This result was consistent with previous research[12,25]. We analyzed the correlation between mucus content and prognosis by detecting PAS and AB expression in different types of signet ring cells and confirmed that low PAS expression was an independent risk factor for poor prognosis and that AB expression was not significantly associated with patient survival. However, there is also a different opinion that PAS and AB staining of signet ring cells reflects the character and degree of maturity of mucous granules, and PAS-positive tumor cells are more active and more immature than AB-positive cells are [37]. Takenoshita *et al*[13] indicated that alterations in the properties of mucin occur during the progression of signet ring cells based on reactions to PAS and AB staining. Our research, which demonstrated that the A/P ratio is related to the survival of SRCC patients (a lower A/P ratio is associated with a worse prognosis), was consistent with previous findings. Therefore, mucin in the cytoplasm could play an important role in cancer progression. The amount of AB- and PAS-positive materials in mucus varies between different subtypes of signet ring cells[13,38,39]. We found that the expression of neutral mucus is closely related to patient prognosis. The lower the neutral mucus concentration is, the worse the prognosis. The presence of acidic mucus is not directly related to prognosis. However, our study suggested that as the ratio of acidic mucus to neutral mucus in signet ring cells increases, the survival rate of patients significantly decreases. We speculated that when tumor cells differentiate in a more malignant direction, the intracytoplasmic mucin ionizes more anions, leading to acidification. Then, the isoelectric point of the cytoplasm changes, and the material moves to the acid side to bind to additional AB dye, which is basic. Therefore, these patients had a greater A/P ratio. We preliminarily confirmed that the different concentrations and pH values of intracytoplasmic mucus could play a role in tumor cell differentiation and progression and affect patient prognosis.

There are several limitations to our study. First, our study was a single-center, retrospective study with a limited sample size. Second, we had a shorter follow-up period. In addition, other unknown physiological and pathophysiological factors may also have inevitable impacts on patient prognosis; however, these factors were not included in the present study. Despite these limitations, we verified that low PAS expression is an independent risk factor for prognosis and that an A/P > 0.5 was potentially correlated with poor outcome in SRCC patients.

CONCLUSION

This study demonstrated that low PAS expression was an independent risk factor for poor prognosis and that A/P > 0.5

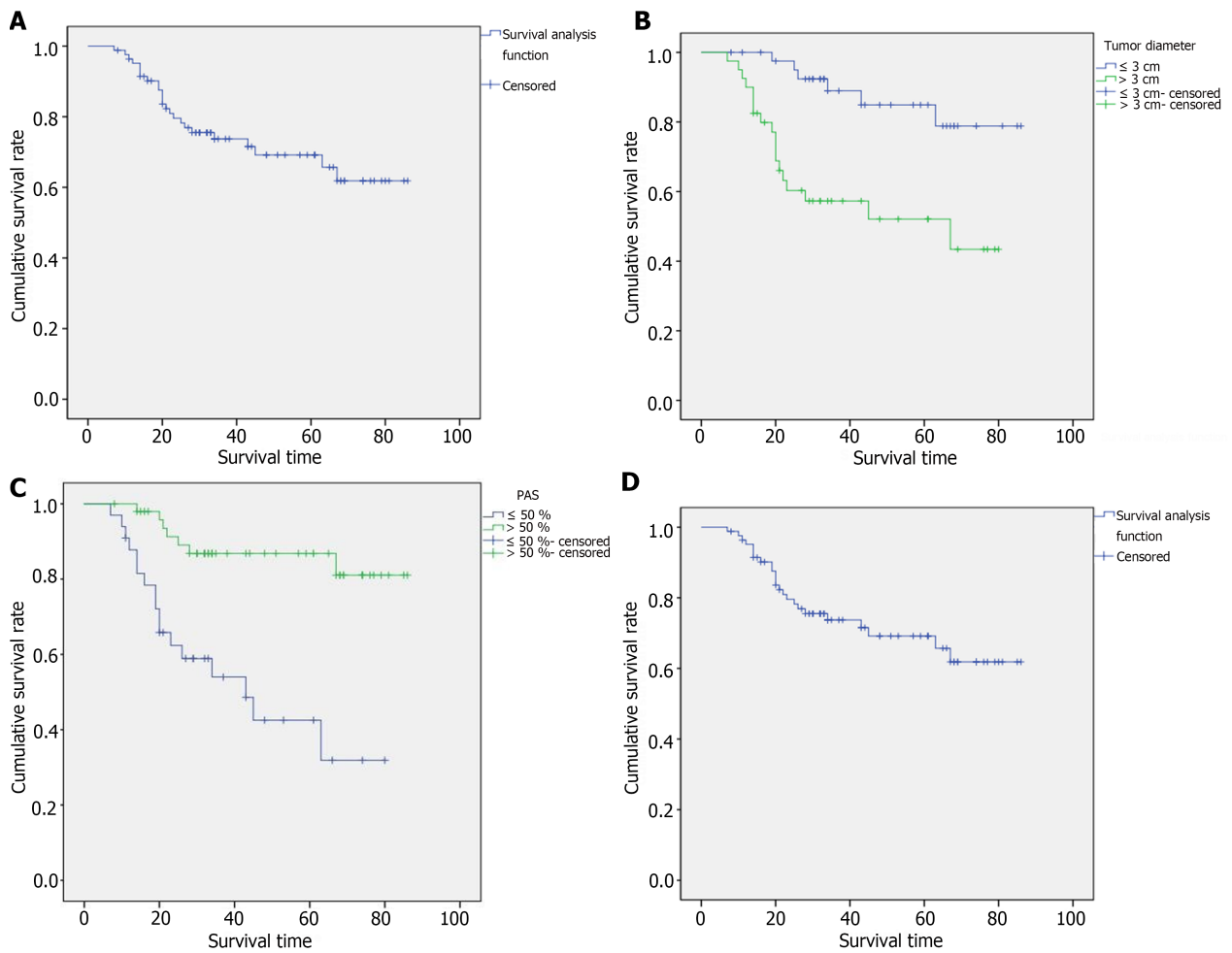

Figure 4 Cancer-specific survival in the different groups. A: 3-year cancer-specific survival (CSS) of all patients with gastric signet ring cell carcinoma (SRCC); B: 3-year CSS of all patients grouped according to tumor diameter ($P = 0.002$); C: 3-year CSS of all patients grouped according to the degree of periodic acid-Schiff (PAS) expression ($P = 0.000$); D: 3-year CSS of patients with SRCC in an advanced stage grouped according to the degree of PAS expression ($P = 0.003$). PAS: Periodic acid-Schiff.

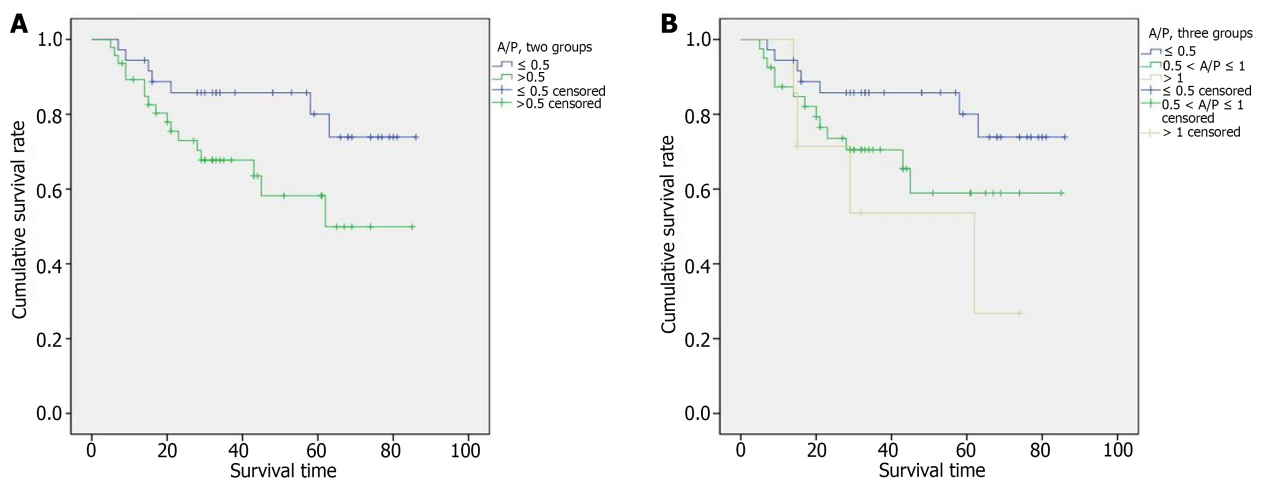

Figure 5 Cancer-specific survival of patients in different groups according to the alcian blue-to-periodic acid Schiff ratio. A: 3-year cancer-specific survival (CSS) of patients with signet ring cell carcinoma grouped according to alcian blue-to-periodic acid Schiff ratio (A/P) divided into two groups ($P = 0.042$); B: 3-year CSS of patients grouped according to A/P divided into three groups ($P = 0.067$). A/P: Alcian blue-to-periodic acid Schiff ratio.

was potentially a risk factor for poor prognosis. The PAS and A/P ratio can be used to evaluate the prognosis of patients with gastric SRCC. PAS and AB staining is helpful for determining the prognosis of gastric SRCC patients, and the cost of these methods is low.

ARTICLE HIGHLIGHTS

Research background

There were few studies on the prognosis of patients with gastric signet ring cell carcinoma (SRCC) and the clinical significance in gastric SRCC of the combined Alcian blue (AB) and periodic acid Schiff (PAS) is unclear and controversial.

Research motivation

To explore the prognostic predictors in patients with gastric SRCC.

Research objectives

This study aimed to investigate the AB expression, PAS expression and AB to PAS ratio (A/P) in gastric SRCC and assess the prognosis.

Research methods

A total of 83 patients with gastric SRCC were selected for retrospective analysis and their paraffin-embedded sections were stained by AB and PAS, Ki67, protein 53 (P53) and human epidermal growth factor receptor 2. Kaplan-Meier analysis and Cox proportional-hazard models were used for statistical analyses.

Research results

The 3-year cancer-specific survival rate showed that: (1) High PAS expression group was significantly higher than that of low PAS expression group ($P < 0.001$); and (2) $A/P \leq 0.5$ group was significantly higher than $A/P > 0.5$ group ($P = 0.042$). Univariate Cox regression analysis showed that the factors affecting prognosis included tumor diameter, lymph node metastasis, vessel carcinoma embolus, tumor stage, A/P ratio and the expression of Ki67, P53 and PAS. Multivariate Cox regression analysis conformed that low PAS expression and large tumor diameter were independent risk factors for prognosis.

Research conclusions

$A/P > 0.5$ is a potential risk factor for the prognosis and low PAS expression is an independent risk factor for the prognosis of gastric SRCC. PAS expression and A/P ratio could help in predicting the clinical prognosis of SRCC patients.

Research perspectives

AB and PAS stains can be routinely used for SRCC diagnosis to help determine prognosis.

FOOTNOTES

Co-first authors: Juan Lin and Zhu-Feng Chen.

Author contributions: Lin J, Chen ZF, Guo GD, and Chen X contributed to this study; Lin J, Chen ZF, and Chen X contributed to the conception and design of this study; Guo GD collected data; Chen ZF performed the statistical analysis; Lin J conducted the test operations, then drafted and wrote the manuscript; Chen X supervised the entire study; and all authors read and approved the final manuscript.

Supported by the Startup Fund for Scientific Research of Fujian Medical University, No. 2020QH1170.

Institutional review board statement: This study involving human participants was approved by the Ethics Committee of Fujian Provincial Hospital. Approved ID number K2022-09-063.

Informed consent statement: Participants gave informed consent to participate in the study before taking part.

Conflict-of-interest statement: All the authors report no relevant conflicts of interest for this article.

Data sharing statement: No additional data are available.

STROBE statement: The authors have read the STROBE Statement-checklist of items, and the manuscript was prepared and revised according to the STROBE Statement-checklist of items.

Open-Access: This article is an open-access article that was selected by an in-house editor and fully peer-reviewed by external reviewers. It is distributed in accordance with the Creative Commons Attribution NonCommercial (CC BY-NC 4.0) license, which permits others to

distribute, remix, adapt, build upon this work non-commercially, and license their derivative works on different terms, provided the original work is properly cited and the use is non-commercial. See: <https://creativecommons.org/licenses/by-nc/4.0/>

Country/Territory of origin: China

ORCID number: Juan Lin 0009-0006-9907-1221; Zhu-Feng Chen 0000-0002-5910-159X; Guo-Dong Guo 0009-0002-8390-9190; Xin Chen 0009-0004-6943-7312.

S-Editor: Wang JJ

L-Editor: A

P-Editor: Cai YX

REFERENCES

- Smyth EC, Nilsson M, Grabsch HI, van Grieken NC, Lordick F. Gastric cancer. *Lancet* 2020; **396**: 635-648 [PMID: 32861308 DOI: 10.1016/S0140-6736(20)31288-5]
- Bray F, Ferlay J, Soerjomataram I, Siegel RL, Torre LA, Jemal A. Global cancer statistics 2018: GLOBOCAN estimates of incidence and mortality worldwide for 36 cancers in 185 countries. *CA Cancer J Clin* 2018; **68**: 394-424 [PMID: 30207593 DOI: 10.3322/caac.21492]
- Fenoglio-Preiser C, Carneiro F, Correa P. Gastric carcinoma. In: Hamilton SR, Aaltonen LA. Pathology and genetics: tumors of the digestive system (WHO classification of tumor pathology). Lyon: IAP IRAC Press, 2000: 39-52
- Mariette C, Carneiro F, Grabsch HI, van der Post RS, Allum W, de Manzoni G; European Chapter of International Gastric Cancer Association. Correction to: Consensus on the pathological definition and classification of poorly cohesive gastric carcinoma. *Gastric Cancer* 2019; **22**: 421 [PMID: 30631987 DOI: 10.1007/s10120-019-00925-z]
- Karnaukhov NS, Khomeriki SG, Derizhanova IS, Mantsov AA, Izrailov RE, Tsvirkun VV, Khatkov IE. [Poorly cohesive gastric carcinoma. Validity of using the term; translation variants]. *Arkiv Patol* 2021; **83**: 69-72 [PMID: 34278764 DOI: 10.17116/patol20218304169]
- Benesch MGK, Mathieson A. Epidemiology of Signet Ring Cell Adenocarcinomas. *Cancers (Basel)* 2020; **12** [PMID: 32545410 DOI: 10.3390/cancers12061544]
- Kim YH, Park JH, Park CK, Kim JH, Lee SK, Lee YC, Noh SH, Kim H. Histologic purity of signet ring cell carcinoma is a favorable risk factor for lymph node metastasis in poorly cohesive, submucosa-invasive early gastric carcinoma. *Gastric Cancer* 2017; **20**: 583-590 [PMID: 27663439 DOI: 10.1007/s10120-016-0645-x]
- Kim BS, Oh ST, Yook JH, Kim BS. Signet ring cell type and other histologic types: differing clinical course and prognosis in T1 gastric cancer. *Surgery* 2014; **155**: 1030-1035 [PMID: 24792508 DOI: 10.1016/j.surg.2013.08.016]
- Gomori G. The periodic-acid Schiff stain. *Am J Clin Pathol* 1952; **22**: 277-281 [PMID: 14902736 DOI: 10.1093/ajcp/22.3_ts.277]
- Fagan C, Dapson RW, Horobin RW, Kiernan JA. Revised tests and standards for Biological Stain Commission certification of alcian blue dyes. *Biotech Histochem* 2020; **95**: 333-340 [PMID: 32022609 DOI: 10.1080/10520295.2019.1699163]
- Scott JE. Alcian blue. Now you see it, now you don't. *Eur J Oral Sci* 1996; **104**: 2-9 [PMID: 8653492 DOI: 10.1111/j.1600-0722.1996.tb00038.x]
- Kerckhoffs KGP, Liu DHW, Saragoni L, van der Post RS, Langer R, Bencivenga M, Iglesias M, Gallo G, Hewitt LC, Fazzi GE, Vos AM, Renaud F, Yoshikawa T, Oshima T, Tomezzoli A, de Manzoni G, Arai T, Kushima R, Carneiro F, Grabsch HI. Mucin expression in gastric- and gastro-oesophageal signet-ring cell cancer: results from a comprehensive literature review and a large cohort study of Caucasian and Asian gastric cancer. *Gastric Cancer* 2020; **23**: 765-779 [PMID: 32488651 DOI: 10.1007/s10120-020-01086-0]
- Takenoshita S, Hashizume T, Katoh R, Koitabashi H, Nagamachi Y. Mucin production and subsequent interstitial fibrosis in gastric-cancer with signet-ring cells. *Oncol Rep* 1994; **1**: 537-541 [PMID: 21607399 DOI: 10.3892/or.1.3.537]
- Bang YJ, Van Cutsem E, Feyereislova A, Chung HC, Shen L, Sawaki A, Lordick F, Ohtsu A, Omuro Y, Satoh T, Aprile G, Kulikov E, Hill J, Lehle M, Rüschoff J, Kang YK; ToGA Trial Investigators. Trastuzumab in combination with chemotherapy versus chemotherapy alone for treatment of HER2-positive advanced gastric or gastro-oesophageal junction cancer (ToGA): a phase 3, open-label, randomised controlled trial. *Lancet* 2010; **376**: 687-697 [PMID: 20728210 DOI: 10.1016/S0140-6736(10)61121-X]
- Postlewait LM, Squires MH 3rd, Kooby DA, Poultides GA, Weber SM, Bloomston M, Fields RC, Pawlik TM, Votanopoulos KI, Schmidt CR, Ejaz A, Acher AW, Worhunsky DJ, Saunders N, Swords D, Jin LX, Cho CS, Winslow ER, Cardona K, Staley CA, Maithel SK. The Prognostic Value of Signet-Ring Cell Histology in Resected Gastric Adenocarcinoma. *Ann Surg Oncol* 2015; **22** Suppl 3: S832-S839 [PMID: 26156656 DOI: 10.1245/s10434-015-4724-8]
- Franko J, Le VH, Tee MC, Lin M, Sedinkin J, Raman S, Frankova D. Signet ring cell carcinoma of the gastrointestinal tract: National trends on treatment effects and prognostic outcomes. *Cancer Treat Res Commun* 2021; **29**: 100475 [PMID: 34655861 DOI: 10.1016/j.ctarc.2021.100475]
- Matsuyama S, Ohkura Y, Eguchi H, Kobayashi Y, Akagi K, Uchida K, Nakachi K, Gustafsson JA, Hayashi S. Estrogen receptor beta is expressed in human stomach adenocarcinoma. *J Cancer Res Clin Oncol* 2002; **128**: 319-324 [PMID: 12073050 DOI: 10.1007/s00432-002-0336-3]
- Humar B, Blair V, Charlton A, More H, Martin I, Guilford P. E-cadherin deficiency initiates gastric signet-ring cell carcinoma in mice and man. *Cancer Res* 2009; **69**: 2050-2056 [PMID: 19223545 DOI: 10.1158/0008-5472.CAN-08-2457]
- Machado JC, Oliveira C, Carvalho R, Soares P, Bex G, Caldas C, Seruca R, Carneiro F, Sobrinho-Simões M. E-cadherin gene (CDH1) promoter methylation as the second hit in sporadic diffuse gastric carcinoma. *Oncogene* 2001; **20**: 1525-1528 [PMID: 11313896 DOI: 10.1038/sj.onc.1204234]
- Bamboate ZM, Tang LH, Vinuela E, Kuk D, Gonen M, Shah MA, Brennan MF, Coit DG, Strong VE. Stage-stratified prognosis of signet ring cell histology in patients undergoing curative resection for gastric adenocarcinoma. *Ann Surg Oncol* 2014; **21**: 1678-1685 [PMID: 24394986 DOI: 10.1245/s10434-013-3466-8]
- Taghavi S, Jayarajan SN, Davey A, Willis AI. Prognostic significance of signet ring gastric cancer. *J Clin Oncol* 2012; **30**: 3493-3498 [PMID: 22544444 DOI: 10.1200/JCO.2011.39.2500]

- 22927530 DOI: [10.1200/JCO.2012.42.6635](https://doi.org/10.1200/JCO.2012.42.6635)]
- 22 **Liu X**, Cai H, Sheng W, Yu L, Long Z, Shi Y, Wang Y. Clinicopathological Characteristics and Survival Outcomes of Primary Signet Ring Cell Carcinoma in the Stomach: Retrospective Analysis of Single Center Database. *PLoS One* 2015; **10**: e0144420 [PMID: [26642199](https://pubmed.ncbi.nlm.nih.gov/26642199/) DOI: [10.1371/journal.pone.0144420](https://doi.org/10.1371/journal.pone.0144420)]
- 23 **Zaafouri H**, Jouini R, Khedhiri N, Khanchel F, Cherif M, Mesbahi M, Daghmouri A, Mahmoudi W, Akremi S, Sabbah M, Benzarti Y, Hadded D, Gargouri D, Bader MB, Maamer AB. Comparison between signet-ring cell carcinoma and non-signet-ring cell carcinoma of the stomach: clinicopathological parameters, epidemiological data, outcome, and prognosis-a cohort study of 123 patients from a non-endemic country. *World J Surg Oncol* 2022; **20**: 238 [PMID: [35858903](https://pubmed.ncbi.nlm.nih.gov/35858903/) DOI: [10.1186/s12957-022-02699-8](https://doi.org/10.1186/s12957-022-02699-8)]
- 24 **Kim DY**, Park YK, Joo JK, Ryu SY, Kim YJ, Kim SK, Lee JH. Clinicopathological characteristics of signet ring cell carcinoma of the stomach. *ANZ J Surg* 2004; **74**: 1060-1064 [PMID: [15574148](https://pubmed.ncbi.nlm.nih.gov/15574148/) DOI: [10.1111/j.1445-1433.2004.03268.x](https://doi.org/10.1111/j.1445-1433.2004.03268.x)]
- 25 **Fujiyoshi Y**, Eimoto T. Chromogranin A expression correlates with tumour cell type and prognosis in signet ring cell carcinoma of the stomach. *Histopathology* 2008; **52**: 305-313 [PMID: [18269581](https://pubmed.ncbi.nlm.nih.gov/18269581/) DOI: [10.1111/j.1365-2559.2007.02950.x](https://doi.org/10.1111/j.1365-2559.2007.02950.x)]
- 26 **Yokota T**, Kunii Y, Teshima S, Yamada Y, Saito T, Kikuchi S, Yamauchi H. Signet ring cell carcinoma of the stomach: a clinicopathological comparison with the other histological types. *Tohoku J Exp Med* 1998; **186**: 121-130 [PMID: [10223615](https://pubmed.ncbi.nlm.nih.gov/10223615/) DOI: [10.1620/tjem.186.121](https://doi.org/10.1620/tjem.186.121)]
- 27 **Zeng M**, Zhou J, Wen L, Zhu Y, Luo Y, Wang W. The relationship between the expression of Ki-67 and the prognosis of osteosarcoma. *BMC Cancer* 2021; **21**: 210 [PMID: [33648449](https://pubmed.ncbi.nlm.nih.gov/33648449/) DOI: [10.1186/s12885-021-07880-y](https://doi.org/10.1186/s12885-021-07880-y)]
- 28 **Wei L**, Shi C, Zhang Y. Expression of miR-34a and Ki67 in nasopharyngeal carcinoma and the relationship with clinicopathological features and prognosis. *Oncol Lett* 2020; **19**: 1273-1280 [PMID: [31966057](https://pubmed.ncbi.nlm.nih.gov/31966057/) DOI: [10.3892/ol.2019.11217](https://doi.org/10.3892/ol.2019.11217)]
- 29 **Davidoff AM**, Humphrey PA, Iglehart JD, Marks JR. Genetic basis for p53 overexpression in human breast cancer. *Proc Natl Acad Sci U S A* 1991; **88**: 5006-5010 [PMID: [2052583](https://pubmed.ncbi.nlm.nih.gov/2052583/) DOI: [10.1073/pnas.88.11.5006](https://doi.org/10.1073/pnas.88.11.5006)]
- 30 **Go SI**, Ko GH, Lee WS, Lee JH, Jeong SH, Lee YJ, Hong SC, Ha WS. The Use of CD44 Variant 9 and Ki-67 Combination Can Predicts Prognosis Better Than Their Single Use in Early Gastric Cancer. *Cancer Res Treat* 2019; **51**: 1411-1419 [PMID: [30913874](https://pubmed.ncbi.nlm.nih.gov/30913874/) DOI: [10.4143/crt.2018.663](https://doi.org/10.4143/crt.2018.663)]
- 31 **Wu CW**, Lin YY, Chen GD, Chi CW, Carbone DP, Chen JY. Serum anti-p53 antibodies in gastric adenocarcinoma patients are associated with poor prognosis, lymph node metastasis and poorly differentiated nuclear grade. *Br J Cancer* 1999; **80**: 483-488 [PMID: [10408857](https://pubmed.ncbi.nlm.nih.gov/10408857/) DOI: [10.1038/sj.bjc.6690382](https://doi.org/10.1038/sj.bjc.6690382)]
- 32 **Sumiyoshi Y**, Kakeji Y, Egashira A, Mizokami K, Orita H, Maehara Y. Overexpression of hypoxia-inducible factor 1alpha and p53 is a marker for an unfavorable prognosis in gastric cancer. *Clin Cancer Res* 2006; **12**: 5112-5117 [PMID: [16951228](https://pubmed.ncbi.nlm.nih.gov/16951228/) DOI: [10.1158/1078-0432.CCR-05-2382](https://doi.org/10.1158/1078-0432.CCR-05-2382)]
- 33 **Li F**, Meng G, Tan B, Chen Z, Ji Q, Wang X, Liu C, Niu S, Li Y, Liu Y. Relationship between HER2 expression and tumor interstitial angiogenesis in primary gastric cancer and its effect on prognosis. *Pathol Res Pract* 2021; **217**: 153280 [PMID: [33253925](https://pubmed.ncbi.nlm.nih.gov/33253925/) DOI: [10.1016/j.prp.2020.153280](https://doi.org/10.1016/j.prp.2020.153280)]
- 34 **Hayes DF**. HER2 and Breast Cancer - A Phenomenal Success Story. *N Engl J Med* 2019; **381**: 1284-1286 [PMID: [31502769](https://pubmed.ncbi.nlm.nih.gov/31502769/) DOI: [10.1056/NEJMeibr1909386](https://doi.org/10.1056/NEJMeibr1909386)]
- 35 **Qiu MZ**, Li Q, Wang ZQ, Liu TS, Liu Q, Wei XL, Jin Y, Wang DS, Ren C, Bai L, Zhang DS, Wang FH, Li YH, Xu RH. HER2-positive patients receiving trastuzumab treatment have a comparable prognosis with HER2-negative advanced gastric cancer patients: a prospective cohort observation. *Int J Cancer* 2014; **134**: 2468-2477 [PMID: [24155030](https://pubmed.ncbi.nlm.nih.gov/24155030/) DOI: [10.1002/ijc.28559](https://doi.org/10.1002/ijc.28559)]
- 36 **Arai T**. Where does signet-ring cell carcinoma come from and where does it go? *Gastric Cancer* 2019; **22**: 651-652 [PMID: [30963318](https://pubmed.ncbi.nlm.nih.gov/30963318/) DOI: [10.1007/s10120-019-00960-w](https://doi.org/10.1007/s10120-019-00960-w)]
- 37 **Yamashiro K**, Suzuki H, Nagayo T. Electron microscopic study of signet-ring cells in diffuse carcinoma of the human stomach. *Virchows Arch A Pathol Anat Histol* 1977; **374**: 275-284 [PMID: [196391](https://pubmed.ncbi.nlm.nih.gov/196391/) DOI: [10.1007/BF00432651](https://doi.org/10.1007/BF00432651)]
- 38 **Bakkelund K**, Fossmark R, Nordrum I, Waldum H. Signet ring cells in gastric carcinomas are derived from neuroendocrine cells. *J Histochem Cytochem* 2006; **54**: 615-621 [PMID: [16344325](https://pubmed.ncbi.nlm.nih.gov/16344325/) DOI: [10.1369/jhc.5A6806.2005](https://doi.org/10.1369/jhc.5A6806.2005)]
- 39 **Santini D**, Bazzocchi F, Mazzoleni G, Ricci M, Viti G, Marrano D, Martinelli G. Signet-ring cells in advanced gastric cancer. A clinical, pathological and histochemical study. *Acta Pathol Microbiol Immunol Scand A* 1987; **95**: 225-231 [PMID: [2820188](https://pubmed.ncbi.nlm.nih.gov/2820188/) DOI: [10.1111/j.1699-0463.1987.tb00035_95a.x](https://doi.org/10.1111/j.1699-0463.1987.tb00035_95a.x)]



Published by **Baishideng Publishing Group Inc**
7041 Koll Center Parkway, Suite 160, Pleasanton, CA 94566, USA

Telephone: +1-925-3991568

E-mail: office@baishideng.com

Help Desk: <https://www.f6publishing.com/helpdesk>

<https://www.wjgnet.com>

