Supplementary material



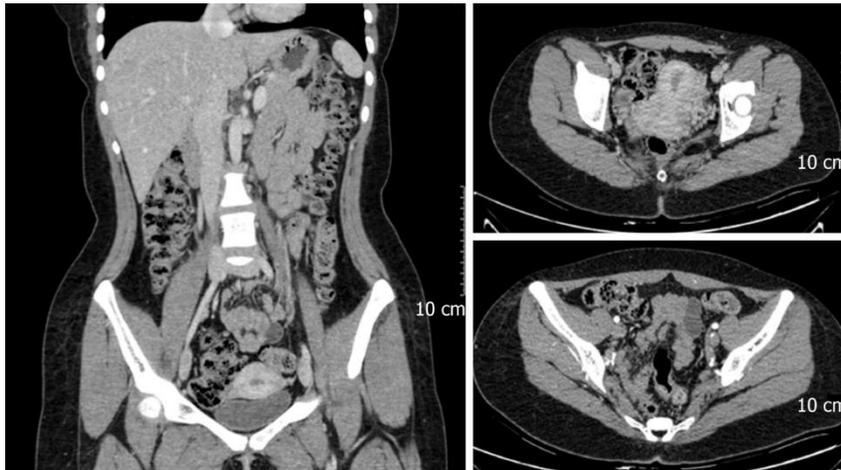

DOI: 10.12998/wjcc.v0.i0.0000 Copyright ©The Author(s) 2023.

Supplementary figure 1 The enhanced computed tomography examination. The enhanced Computed tomography examination revealed no abnormalities in the abdominal organs and other regions, so this case was considered a primary tumor in the abdominal wall.



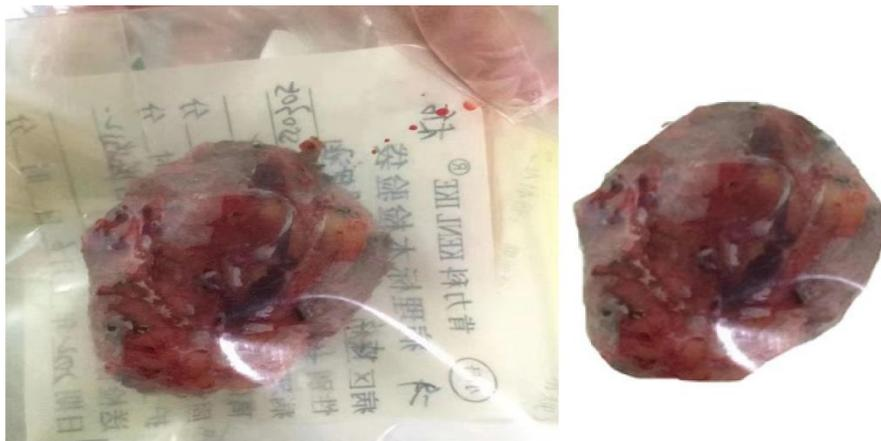

DOI: 10.12998/wjcc.v0.i0.0000 Copyright ©The Author(s) 2023.

Supplementary figure 2 The resected tumor tissue. The cut surface of the tumor was greyish-red and greyish-yellow in colour, soft to medium in quality, with visible necrosis in some areas (about 10%).